









**WITHDRAWN**  
WRIGHT STATE UNIVERSITY LIBRARIES

*W.H. Finley*







THE

STUDENT'S GUIDE

TO

DISEASES OF THE EYE.

BY

EDWARD NETTLESHIP, F.R.C.S.,

OPHTHALMIC SURGEON TO ST. THOMAS'S HOSPITAL.

WITH EIGHTY-NINE ILLUSTRATIONS.



PHILADELPHIA:  
HENRY C. LEA.  
1880.



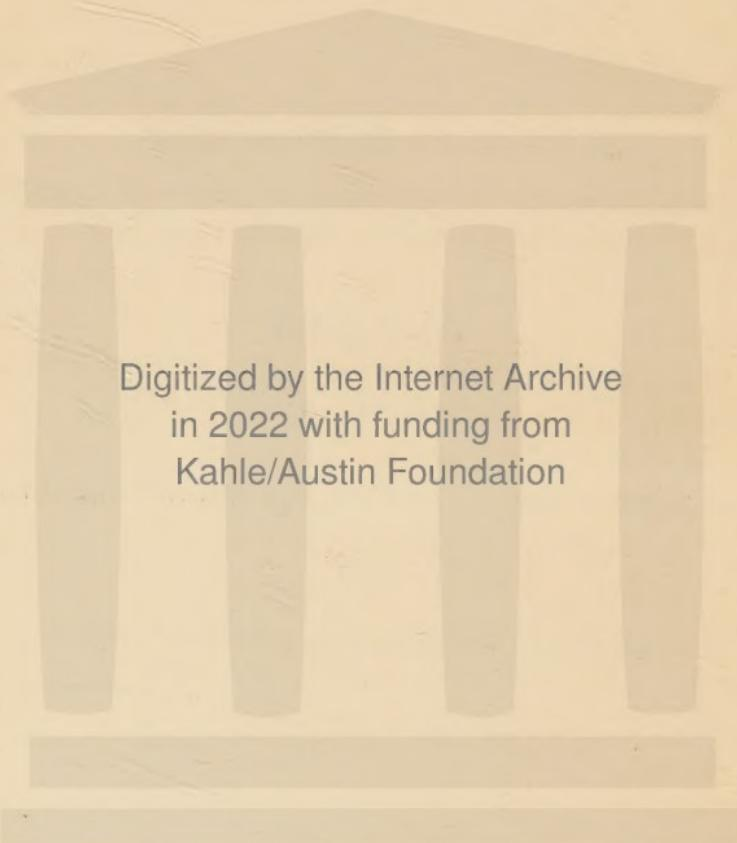

Digitized by the Internet Archive  
in 2022 with funding from  
Kahle/Austin Foundation

## PREFACE.

---

THE aim of this little book is to supply students with the information they most need on diseases of the eye during their hospital course. It was apparent from the beginning that the task would be a difficult one, all the more as several excellent manuals, covering nearly the same ground, are already before the public. That no one of them singly appeared exactly to cover the ground most important for the beginner in clinical ophthalmology encouraged me to attempt the present work.

The scope of the work has precluded frequent reference to authors, those named being chiefly such as have made recent additions to our knowledge in this country. I am greatly indebted to Dr. Gowers, Dr. Barlow, and other friends for much information, and for many valuable suggestions. My best thanks are due to Mr. A. D. Davidson for his kind assistance in reading the sheets for the press.

4, WIMPOLE STREET ;  
*October, 1879.*

The following are the standard works of which most use has been made; but many original papers and smaller treatises have also been consulted:

Soelberg Wells, 'Treatise on Diseases of the Eye.'

Stellwag, 'Treatise on Diseases of the Eye.'

Graefe and Saemisch, 'Handbuch der Augenheilkunde,' particularly the volumes on Diseases of the Conjunctiva (Saemisch); Diseases of the Retina and Optic nerve (Leber); Glaucoma (Schmidt); and the Relation of General Diseases to diseases of the Eye (Förster).

Wecker and Landolt, 'Traité complet d'Ophthalmologie,' vol. i. 1879.

Wecker, 'Chirurgie Oculaire,' 1879.

Donders, 'Anomalies of Accommodation and Refraction of the Eye' (New Sydenham Society's Translation).

Liebreich, 'Atlas d'Ophthalmoscopie.'

Magnus, 'Atlas Ophthalmoscopischer.'

Pagenstecher and Genth, 'Atlas of the Pathological Anatomy of the Eyeball.'

Poncet, 'Anatomie Pathologique de l'Oeil,' in Perrin and Poncet's Atlas, 1879.

Schreiber, 'Veränderungen des Augenhintergrundes bei internen Erkrankungen,' 1878.

Gowers, 'Manual and Atlas of Medical Ophthalmoscopy,' 1879.

Clifford Allbutt, 'The Ophthalmoscope in Diseases of the Nervous System and Kidneys.'

# CONTENTS.

---

## PART I.—MEANS OF DIAGNOSIS.

### CHAPTER I.

#### LEADING SYMPTOMS.

	PAGE
Aid derived from the following symptoms :—(A) External irritation or inflammation ; photophobia ; swelling of lids : discharge ; inflammatory symptoms with defective sight. (B) Defective sight alone. (C) Squint, ptosis or other paralysis, prominence of eyes, or other disfigurement. (D) Pain.	
List of Abbreviations. . . . .	13-16

### CHAPTER II.

#### EXTERNAL EXAMINATION OF THE EYE.

Examination of :—(1) Surface of cornea ; (2) Tension of eye ; (3) Mobility of eye ; (4) Squint or strabismus ; (5) Diplopia ; (6) Protrusion and enlargement of eye ; (7) External bloodvessels of eye ; (8) Color of iris ; (9) Pupils ; (10) Field of vision ; (11) The numeration of spectacle lenses ; (12) Acuteness of sight ; (13) Accommodation and relative accommodation ; (14) Apparent size of objects ; (15) Color perception ; (16) Action of prismatic glasses . . . . .	17-34
--	-------

## CHAPTER III.

## EXAMINATION OF THE EYE BY ARTIFICIAL LIGHT.

PAGE

(1) Focal or "oblique" illumination.	
(2) Ophthalmoscopic examination ; Use of the ophthalmoscope ; Indirect examination ; Direct examination.	
Appearances of optic disk ; <i>lamina cribrosa</i> , physiological pit : —of choroid :—of retina ; vessels, yellow spot, <i>fovea centralis</i> .	
Examination of vitreous ; Determination of refraction ; Examination of fine details by direct method . . . . .	35-52

## PART II.—CLINICAL DIVISION.

## CHAPTER IV.

## DISEASES OF THE EYELIDS.

Ophthalmia tarsi ; Styte ; Meibomian cysts ; Horns and Warty formations ; Molluscum contagiosum ; Milium ; Xanthesasma ; Pediculus pubis ; Ulcers ; Rodent cancer ; Tertiary syphilis ; Lupus ; Chancre ; Congenital ptosis ; Epicanthus . . . . .	53-60
--	-------

## CHAPTER V.

## DISEASES OF THE LACHRYMAL APPARATUS.

Diseases of lachrymal gland.

Epiphora, stillicidium lachrymarum, and lachrymation.

Epiphora from disease of punctum and canaliculus.

Primary and secondary disease of lachrymal sac.

Mucocele and Lachrymal abscess.

Stricture of nasal duct . . . . . 60-66

## CHAPTER VI.

## DISEASES OF THE CONJUNCTIVA.

PAGE

Ophthalmia; Purulent and Gonorrhœal ophthalmia; Catarhal ophthalmia and other mild forms; Membranous and diphtheritic ophthalmia; Atropine irritation; Granular ophthalmia; Pannus; Distichiasis and trichiasis; Organic entropion . . . . .	66-81
--	-------

## CHAPTER VII.

## DISEASES OF THE CORNEA.

Ulcers and simple inflammation.

Appearances of the cornea in disease:—"Steamy" and "ground-glass" cornea; Infiltration; Swelling; Ulceration; Nebula and leucoma.

Symptoms in Ulceration:—Photophobia; Congestion; Pain.

Clinical types of ulcer; Central ulcer of children; Facetting ulcer; Phlyctenular affections; Phlyctenular, or recurrent vascular, ulcer; Marginal keratitis; Serpiginous ulcer; Abscess and suppurating ulcer; Hypopyon; Onyx.

Conical cornea . . . . .	81-95
--------------------------	-------

## CHAPTER VIII.

## DIFFUSE KERATITIS.

Syphilitic keratitis.

Other forms of keratitis:—*Keratitis punctata*; Corneal changes in glaucoma; Calcareous film; Arcus senilis; Inflammatory arcus; Opacity from use of lead lotion; Staining from the use of nitrate of silver . . . . . 95-105

## CHAPTER IX.

## IRITIS.

Symptoms:—Muddiness; Synechiae; Discoloration; Corneal haze; Lymph nodules; Hypopyon; Ciliary congestion; Pain.

	PAGE
Results of iritis.	
Causes ; Syphilis; Rheumatism; Gout; Smallpox;	
Injuries; Sympathetic disease; Other causes.	
Congenital irideremia; Coloboma; Persistent pupillary membrane . . . . .	105-114

## CHAPTER X.

### DISEASES OF THE CILIARY REGION.

Episcleritis: Cyclo-keratitis and allied diseases; “*Idiopathic phthisis bulbi*;” Traumatic cyclitis.

Sympathetic affections:—Sympathetic irritation; Sympathetic inflammation or ophthalmritis . . . . . 115-126

## CHAPTER XI.

### INJURIES.

#### A. Of the parts around the eyeball.

Contusions and concussions:—Black eye; Ecchymosis from fracture of orbit; Emphysema of orbit; Ptosis; Orbital cellulitis and abscess.

Wounds of the eyelids. Deep wounds of orbit. Foreign bodies in orbit; Gunshot wounds of orbit.

#### B. Injuries of the eyeball.

Contusion and concussion injuries:—Rupture; Intraocular hemorrhage; Detachment of iris; Dislocation of lens; Detachment of retina; Rupture of choroid; Mydriasis and cycloplegia; Rarer results.

Surface wounds of eyeball:—Abrasion and foreign body on cornea; Foreign body on conjunctiva.

Burns and scalds; Lime burn; Serious results of severe burns.

Penetrating wounds of eyeball:—Less severe cases. Severe cases; Traumatic cataract; Cyclitis; Foreign body in eye.

Treatment:—Rule for excision of the wounded eye 127-139

## CHAPTER XII.

## CATARACT.

	PAGE
Definition :—Senile changes in lens.	
General cataract :—Nuclear and cortical, each may be hard (senile) or soft (juvenile); Congenital; Concussion; Traumatic.	
Partial cataract :—Lamellar; Pyramidal; Posterior polar.	
Primary and secondary cataract.	
Diagnosis and prognosis of cataract.	
Treatment.—Extraction; Solution; Discission or absorption; Suction.	
Accidents after extraction :—Suppuration of cornea; Iritis; Prolapse of iris. Secondary operations. Sight after removal of cataract.	
Treatment of lamellar cataract . . . . .	139-155

## CHAPTER XIII.

## DISEASES OF THE CHOROID.

Participation of retina.

Appearances in health and in disease :—Atrophy; Pigment in choroid and retina; Exudations, syphilitic, tubercular; Rupture: “Colloid” change; Hemorrhages; “Atheromatous” disease.

Clinical forms of disease :—Choroiditis disseminata; Syphilitic choroiditis; Myopic changes; Other changes at central region; Isolated spots of disease; Anomalous cases.

Coloboma; Albinism . . . . . 156-169

## CHAPTER XIV.

## DISEASES OF THE RETINA.

Appearances in health :—Bloodvessels, yellow spot, and “halo” around it; Opaque nerve fibres.

Appearances in disease :—Congestion; Retinitis, (1)

	PAGE
diffuse, (2) localized with white spots, (3) single patch caused by choroiditis ; Hemorrhage ; Pigmentation ; Atrophy ; Disk in atrophy of retina ; Detachment.	
Clinical forms of disease :—Syphilitic retinitis ; Albulminuric ; Hemorrhagic ; Retinitis apoplectica and large single hemorrhages ; Embolism ; Retinitis pigmentosa. Functional diseases :—Night-blindness ; Snow-blindness ; Hyperæsthesia retinæ ; Color-blindness . . . .	170-194

## CHAPTER XV.

## DISEASES OF THE VITREOUS.

Usually secondary.

Examination for opacities ; Cholesterine ; Blood ; Cysticercus.	
---	--

Conditions causing disease of vitreous :—Myopia ; Blows and wounds ; Spontaneous hemorrhage ; Cyclitis, choroiditis, and retinitis ; Glaucoma . . . . .	195-199
---	---------

## CHAPTER XVI.

## GLAUCOMA.

Primary and secondary.

Primary glaucoma :—Chronic, or <i>glaucoma simplex</i> ; Subacute ; Acute ; <i>glaucoma fulminans</i> ; Absolute.	
---	--

Ophthalmoscopic changes ; Cupping of disk.

Symptoms explained : Etiology ; Local causes ; General and diathetic causes ; Treatment ; Prognosis.	
--	--

Secondary glaucoma ; Conditions causing it . . . .	199-217
--	---------

## CHAPTER XVII.

## DISEASES OF THE OPTIC NERVE.

Relation between changes in Disk, disease of Optic Nerve, and affection of Sight.

Pathological changes in optic nerve.

Appearances of optic disk in disease :—Inflammation, optic neuritis, papillitis, or choked disk ; Atrophy after papillitis.	
---	--

	PAGE
Etiology of papillitis ; Papillo-retinitis ; Retro-bulbar neuritis ; Syphilis causing papillitis. The pupils in neuritis.	
Atrophy of disk :—Appearances and causes ; Clinical aspects ; State of sight, field of vision, and color perception ; Double atrophy ; Single atrophy.	
Amblyopia.—Clinical forms. Single :—from suppression ; from defective images ; from peripheral neuritis. Double :—Tobacco amblyopia ; anomalous cases.	
Malingering . . . . .	217-236

## CHAPTER XVIII.

## TUMORS AND NEW GROWTHS.

A.—Of the eyelids ( <i>see also Chapter IV</i> ).—Nævus ; Dermoid cyst ; Warty growth.	
B.—Of the conjunctiva and front of the eyeball.—Cauliflower wart ; Lupus ; Syphilitic infiltration of lid ; Pinguecula ; Pterygium ; Dermoid tumor ; Episcleritis simulating tumor ; Epithelioma ; Sarcoma ; Fibro-fatty growth ; Cystic tumors.	
C.—Orbital tumors.—Tumors encroaching on the orbit from other parts :—Distension of frontal sinus ; Ivory exostosis. Pulsating tumors ; Fluctuating and cystic tumors. Solid tumors limited to orbit.—Periosteal tumors ; Lachrymal gland ; Tumor of optic nerve ; Other forms ; Syphilitic nodes.	
D.—Intraocular tumors.—Glioma of retina, and cases simulating glioma ; Sarcoma of choroid. Tumors of iris :—Sarcoma ; Sebaceous tumor ; Cysts . . . . .	236-248

## CHAPTER XIX.

## ERRORS OF REFRACTION AND ACCOMMODATION.

Emmetropia ; Ametropia ; Accommodation.

Myopia—Tests for. Changes in : Posterior staphyloma and crescent ; Insufficiency of internal recti ; Other complications. Causes. Treatment : Measurement of degree ; Spectacles ; Tenotomy . . . . .	248-261
---	---------

	PAGE
Hypermetropia.—Symptoms : Accommodative asthenopia ; Convergent strabismus. Treatment of hypermetropia : Measurement of degree ; Spectacles ; Treatment of the strabismus . . . . .	261-269
Astigmatism.—Regular and irregular ; Seat ; Focal interval ; Cylindrical lenses ; Forms of regular astigmatism ; Detection and Measurement ; Spectacles . . . . .	269-278
Unequal refraction in the two eyes.	
Presbyopia :—Rate of progress ; Treatment . . . . .	278-280

## CHAPTER XX.

## STRABISMUS AND PARALYSIS.

Definition of strabismus ; Diplopia ; True and false image ; Homonymous and crossed diplopia ; Suppression of false image.

Strabismus from Over-action ; from Disuse ; from Weakness following tenotomy ; from Paralysis.

Paralysis of Sixth nerve (external rectus) ; of Fourth nerve (superior oblique) ; of Third nerve ; Giddiness in paralytic strabismus ; Primary and secondary strabismus.

Paralysis of Internal muscles of eye :—Iris alone ; Ciliary muscle alone ; Both Iris and Ciliary muscle (ophthalmoplegia interna).

Causes of external ocular paralyses :—Syphilitic growths ; Meningitis ; Tumors ; Rheumatism. Causes of internal ocular paralyses.

Nystagmus . . . . .      281-294

## CHAPTER XXI.

## OPERATIONS.

## A. On the eyelids.

Epilation ; Eversion of lid ; Meibomian cyst ; Inspection of cornea ; Spasmodic entropion ; Organic entropion ; Ptosis ; Division of canthus ; Canthoplasty.

## B. On the lachrymal apparatus.

Lachrymal abscess ; Distension of frontal sinus ; Slitting canaliculus ; Stricture of nasal duct, (1) Probing, (2) Incision ; Abscess of lachrymal gland.

	PAGE
C. For strabismus.	
Tenotomy :—Critchett's; Liebreich's; Readjustment.	
D. Excision and Abscission.	
E. On the cornea.	
Foreign body; Paracentesis; Corneal section (Sae-misch's operation); Conical cornea.	
F. On the iris.	
Iridectomy :—for artificial pupil; for glaucoma; Iridodesis; Iridotomy (iritomy).	
Sclerotomy.	
G. For cataract.	
Extraction :—Graefe's "modified linear;" Corneal section (Liebreich, Lebrun); Short flap; Old flap. Treatment after extraction. Secondary operations.	
Solution (needle operation); Suction; Treatment after solution and suction . . . . .	294-329

---

### PART III.—DISEASES OF THE EYE IN RELATION TO GENERAL DISEASES.

#### CHAPTER XXII.

##### A. GENERAL DISEASES.

Eye diseases caused by :—Syphilis, acquired and inherited, and diseases of optic nerve in relation to syphilis; Small-pox; Scarlet fever, typhus, etc.; Diphtheria; Measles; Chicken-pox and whooping-cough; Malarial fevers; Relapsing fever; Epidemic, cerebro-spinal Meningitis; Purpura and scurvy; Lead poisoning; Alcohol; Tobacco; Quinine; Kidney disease; Diabetes; Leucocythaemia; Pernicious anaemia; Heart disease; Tuberculosis; Rheumatism and gonorrhœal rheumatism; Gout, personal and inherited; Struma; Entozoa.

##### B. LOCAL DISEASE AT A DISTANCE FROM THE EYE.

Eye symptoms caused by :—Megrism; Neuralgia; Hysteria. Disease of brain; Cerebral tumor; Syphilitic disease;

	PAGE
Meningitis ; Cerebritis ; Hydrocephalus ; Convulsions. Disease of spinal cord ; General paralysis of insane. Motor disorders of eyes in cerebral and spinal disease.	
 <b>C. THE EYE SHARING IN A LOCAL DISEASE OF THE NEIGHBORING PARTS.</b>	
Eye symptoms caused by :—Herpes zoster of fifth nerve ; Paralysis of fifth nerve, of facial, and of sympathetic ; Ex- ophthalmic goitre ; Erysipelas and orbital cellulitis	331-352
Formulæ, etc. . . . .	353-358
Index . . . . .	359

## LIST OF ILLUSTRATIONS.

---

FIG.	PAGE
1. Diagram of the vessels of the front of the eyeball . . . . .	23
2. Injected human eye showing the actual number of vessels . . . . .	24
3. Field of vision . . . . .	27
4. Visual angle . . . . .	32
5. Magnified inverted image viewed by the eye . . . . .	38
6. Indirect ophthalmoscopic examination . . . . .	42
7. Examination of virtual erect image . . . . .	48
8. Ophthalmoscopic appearance of healthy disk . . . . .	51
9. Vertical section of healthy optic disk . . . . .	52
10. Granular lower lid (after Eble) . . . . .	75
11. Granular upper lid, with scarring . . . . .	78
12. Section showing layer of new and vascular tissue between epithelium and cornea . . . . .	79
13. Pannus affecting upper half of cornea . . . . .	80
14. Phlyctenular ulcer of the cornea . . . . .	86
15. Hypopyon . . . . .	88
16. Onyx . . . . .	89
17. Diffuse keratitis . . . . .	96
18. Syphilitic keratitis . . . . .	97
19. Salmon-patch in keratitis . . . . .	98
20. Marginal keratitis . . . . .	98
21. Keratitis punctata . . . . .	102
22. Vessels of human iris . . . . .	107
23. Posterior synechiae . . . . .	108
24. Spots of pigment and lymph . . . . .	108
25. Anterior staphyloma . . . . .	118
26. Coredialysis (after Lawson) . . . . .	131
27. Pyramidal cataract . . . . .	142
28. Magnified section of a pyramidal cataract . . . . .	143
29. Nuclear cataract . . . . .	146

FIG.		PAGE
30.	Cortical cataract . . . . .	146
31.	Posterior polar cataract . . . . .	147
32.	Lamellar cataract . . . . .	148
33.	Vertical section of naturally injected human choroid . . . . .	158
34.	Artificially injected human choroid . . . . .	159
35.	Atrophy after syphilitic choroiditis . . . . .	160
36.	Atrophy after choroiditis (Magnus) . . . . .	161
37.	Minute exudations of choroid in syphilitic choroiditis . . . . .	162
38.	Section of miliary tubercle . . . . .	162
39.	Partial atrophy after syphilitic choroiditis . . . . .	163
40.	Bloodvessels of human retina at the yellow spot . . . . .	171
41.	Pigment in the retina . . . . .	176
42.	Section of eye with partial detachment of retina . . . . .	178
43.	Ophthalmoscopic appearance of detached retina (after Wecker and Jaeger) . . . . .	178
44.	Section of a very deep glaucoma cup . . . . .	205
45.	Section of less advanced glaucoma cup . . . . .	206
46.	Ophthalmoscopic appearance of deep cupping of the disk in glaucoma (altered from Liebreich) . . . . .	206
47.	Ophthalmoscopic appearance of severe papillitis (after Hughlings Jackson) . . . . .	220
48.	Section of the swollen disk in papillitis . . . . .	222
49.	Normal vision . . . . .	248
50.	Conjugate focus of crystalline lens behind the retina . . . . .	249
51.	Accommodation; conjugate focus on the retina . . . . .	250
52.	Elongated eyeball; myopia . . . . .	251
53.	Section of a highly myopic eyeball . . . . .	253
54.	Myopic crescent or small posterior staphyloma (Wecker and Jaeger) . . . . .	255
55.	Large posterior staphyloma (Liebreich) . . . . .	256
56.	Correction of myopia by a concave lens . . . . .	258
57.	Hypermetropia . . . . .	261
58.	Hypermetropia corrected by accommodation . . . . .	262
59.	Section of a highly hypermetropic eye . . . . .	262
60.	Astigmatism . . . . .	272
61.	Erect image of disk in Astigmatism with meridian of greatest refraction nearly vertical (Wecker and Jaeger) . . . . .	273
62.	The same disk, seen by the indirect method (Wecker and Jaeger) . . . . .	274
63.	Position of the double images in diplopia . . . . .	282

## LIST OF ILLUSTRATIONS.

xix

FIG.		PAGE
64.	Position of double images in divergent strabismus . . . . .	283
65.	Chart showing position of double images . . . . .	288
66.	Desmarres' lid elevator . . . . .	295
67.	Entropion forceps . . . . .	296
68.	Snellen's lid clamp . . . . .	297
69.	Canalculus director . . . . .	300
70.	Bowman's canalculus knife . . . . .	300
71.	Liebreich's knife for canalculus and nasal duct . . . . .	300
72.	Stop-spring speculum . . . . .	302
73.	Strabismus scissors . . . . .	303
74.	Fixation forceps ; the teeth shown in section at the end . . . . .	303
75.	Strabismus hook . . . . .	303
76.	Corneal spud . . . . .	310
77.	Broad needle . . . . .	310
78.	Paracentesis needle and probe mounted on same handle . . . . .	311
79.	Iris forceps . . . . .	316
80.	Iridectomy scissors . . . . .	316
81.	Bent triangular keratome . . . . .	316
82.	Diagrammatic section of ciliary region . . . . .	319
83.	Graefe's cataract knife . . . . .	320
84.	Cataract spoon . . . . .	320
85.	Cystotome and curette . . . . .	320
86.	Paths of incisions for extraction of cataract . . . . .	323
87.	The same sections seen in profile . . . . .	323
88.	Beer's cataract knife . . . . .	324
89.	Cataract needle . . . . .	327



# DISEASES OF THE EYE.

---

## PART I.

### MEANS OF DIAGNOSIS.

---

#### CHAPTER I.

##### LEADING SYMPTOMS.

A PATIENT who seeks advice about his eyes will generally lay stress upon (A) some external inflammatory or irritative symptoms; (B) defective sight alone; (C) a squint or some other disfigurement, or inability to open or shut the lids: (D) pain may be the chief or only symptom.

(A.) There are symptoms of *external irritation or inflammation*.—(1) There is *watering, photophobia, or swelling of the lids*, with or without redness of the eye, and defective sight. Examine the lids for ophthalmia tarsi, styes, irregular growth of the lashes, meibomian and other tumors. Look at the inner surface of the lower lids; if there be thickening and redness, evert and examine also the upper lid (for granular disease). Examine the surface of the eyeball carefully as to degree and character of congestion, whether local or general, affecting the exposed or only the covered parts, due to superficial, tortuous, bright red vessels (conjunctivitis), or to deeper, straighter, pink or purplish vessels (ulcers of cornea, iritis, cyclitis). Spots or pustules with local congestion are present (phlyctenular ophthalmia). The cornea shows one

or more spots or patches of opacity (*see Abrasions, foreign bodies and ulcers of cornea*), or is hazy all over (*keratitis*), or shows a number of minute dots at its lower part (*keratitis punctata*). The chief symptom is persistent watering of one eye—lachrymal obstruction, &c., slight soreness, blinking, a little watery or gummy discharge, and inability to use the eyes for long or to bear bright light or strong wind (*hypermetropia, myopia, asthenopia*).

(2.) The chief symptom is *discharge with congestion* of the eye and lids (*see Ophthalmia*); or spasmodic closure of the lids and photophobia (*see Corneal Diseases*).

(3.) *Defect of sight* is especially complained of, with more or less inflammatory signs and with or without severe pain. Examine the cornea for ulcers and other haziness; the pupil for size, mobility, and clearness; and the iris for color and general appearance (*iritis glaucoma*). Feel the tension and ascertain roughly the condition of the visual field and note accurately the near and distant sight. Inquire as to injury.

(B.) The complaint is of *defective sight in one or both eyes without other symptoms*. Such symptoms, whether symmetrical or unilateral, may indicate an error of refraction or accommodation, or opacity of some of the media, or diseases of the choroid, retina, or optic nerve.

Ascertain whether one or both eyes are affected; the duration of the defect; and under what circumstances as regards the distance of objects and brightness of light it is most observed. Remember that defect of one eye often remains undiscovered for years until attention is accidentally drawn to it. Is the failure of sight related to bad health or to pain in the head? (*albuminuric retinitis, optic neuritis, or atrophy, megrim*). Take the near and distant vision, examine the transparency of the cornea, lens (*see cataract*), and vitreous, the color and appearance of the irides and the size, shape, and mobility of the pupils, and try the tension of the eyes.

If the media are clear, the iris and pupil healthy, and the ophthalmoscopic appearances natural, examine the refraction and accommodation (hypermetropia, myopia, presbyopia, paralysis of accommodation). Remember that presbyopia with hypermetropia causes great defect both for distant and near objects. If opacity of vitreous or lens be suspected or proved, or if the defect of sight be not remedied by glasses, it is usually best at once to dilate the pupil with atropine and make a more thorough ophthalmoscopic examination. It is necessary to examine the fundus carefully by the erect image in all doubtful cases. If the disk appears markedly oval either before or after the use of atropine, astigmatism is suspected. As to atropine, it is, as a rule, far better to use it (to the extent of dilating the pupil) than by examining with a small pupil to run the risk of overlooking small but important changes in the lens, vitreous, or fundus. The necessity for its use will depend very much on the skill of the observer and on how much time he can spend over the case; for the larger the pupil the more easily and quickly is the fundus explored. When the sight is pretty good the patient should always be warned that the atropine will dilate the pupil and make the sight dim for a day or two. When there are changes in the optic disk or reason to suspect disease of the optic nerve, the color perception should be tested. If the complaint is of double vision, ascertain whether it is binocular or monocular by closing one eye; monocular diplopia or polyopia is rare, and is recognized by the persistence of the symptom when one eye is closed.

(c.) There is a squint or some other disfigurement or inability to open the lids (ptosis), or to close them (paralysis of facial nerve); or defective movement of the globe in one or other direction; or prominence of one or both eyes (proptosis, Basedow's disease); or the eyelids are swollen but not inflamed (emphysema, orbital tumors). In myopia the eyes

are often prominent, and if the myopia is one-sided, this appearance may be unsymmetrical.

(D.) *Pain* is the chief or only symptom complained of. Note whether it is referred to the eyeball or to the forehead or temple, etc.; whether periodic and unrelated to use of the eyes (neuralgia), or irregular in onset and related to health (megrism), or distinctly related to use of the eyes (see myopia, hypermetropia, asthenopia). Is there tenderness on pressure over the supraorbital notch? Test the sight carefully and make a careful ophthalmoscopic examination in all cases; atropine, as a rule, will not be needed.

The following abbreviations will be used:—

T.	Tension of the eyeball.		
M.	Myopia.		tween strong light and shade when the eye is alternately covered and exposed.
H.	Hypermetropia.	r.	Punctum remotum or far point.
H. m.	Manifest hypermetropia.	'.	Sign for a foot.
H. l.	Latent hypermetropia.	''.	Sign for an inch.
Pr.	Presbyopia.	D.	Dioptric, the unit in the metrical system of measuring lenses. A dioptric (1 D.) is a lens whose focal length is one mètre.
As.	Astigmatism.	y. s.	Yellow spot of the retina.
A.	Accommodation.		
V.	Acuteness of vision.		
p.	Punctum proximum or near point.		
p. l.	Perception of light; perception of the difference be-		

## CHAPTER II.

## EXTERNAL EXAMINATION OF THE EYE.

(1.) To detect *irregularity of the corneal surface*, make the patient follow some object, *e. g.*, the uplifted finger, moved slowly in different directions, and watch the reflection of the window from the cornea; it will be suddenly broken by any irregularity, such as a small abrasion.

(2.) To estimate the *tension of the eyeball* (T.) the patient looks steadily down, and gently closes the eyelids. The observer makes light alternate pressure on the globe through the upper lid with one finger of each hand, as in trying for fluctuation, but much more delicately, and placing the fingers much nearer together. The finger tips are placed very near together, and as far back over the sclerotic as possible. The pressure must be gentle, and be directed vertically *downwards, not backwards*. It is best for each observer to keep to one pair of fingers, not to use the index at one time and the middle finger at another. Patient and observer should always be in the same relative position, and the best is for both to stand and face one another. Always compare the tension of the two eyes. Be sure that the second eye does not move (roll upwards) during examination, for if this occur a wrong estimate of the tension may be formed. Some test both eyes at once with two fingers of each hand. Normal tension is expressed by T. n.; the degrees of increase and decrease being indicated by the + or — sign, followed by the figure 1, 2, or 3. Thus T. + 1 means decided increase; T. + 2, much increased, but sclerotic can still be indented; T. + 3, eye very hard, cannot be indented by moderate pres-

sure; T.—1—2—3 indicate successive degrees of lowered tension. A note of interrogation (T.? + or ?—) for doubtful cases, and T. n. for the normal, give nine degrees, which may be usefully distinguished. Equally good observers often differ in regard to the minor changes of tension. Apart from variations in delicacy of touch it is to be remembered that eyes deeply set in the orbits are more difficult to test, and that T. in a few cases really does change at short intervals, *e. g.*, within half an hour. Thickening and stiffness of the sclerotic alters the apparent tension; the eye may really be less distended than in health (*i. e.*, T. be —), and yet the want of flexibility of the sclerotic may give an opposite impression. When an old blind eye contains bone it feels like wood covered with washleather.

(3.) The *mobility of the eyeball* may be impaired in any direction, all directions, and in any degree up to absolute fixity. Commonly only one eye is affected. First direct the patient with both eyes open to look strongly, or follow some upheld object; moved in each of the four cardinal directions (up, down, right, left); and next to look at an object (finger or pencil) in the middle line and rather below the horizontal, which is gradually approached from 2' to about 6'' to test the convergence power. Of course, in each position we must notice both eyes; thus, when the patient looks to his right we have to note the outward movement of his right and the inward movement of his left. The fixed marks for inward and outward movements are the inner and outer canthi, and as the apparent freedom of movement judged in this way varies a little in different people, symmetrical movements of the two eyes of the same patient should always be compared. In looking strongly outwards, the corneal margin usually reaches, or very nearly reaches, the outer canthus, and the inner margin the inner canthus in inward movement. In children and stupid people the movements are often defective unless some patience is used

in the examination. In very myopic patients the eyes move somewhat less freely in all directions. The upward movements are estimated by observing the position of the cornea in relation to the border of the lower lid. The upper lid is a less trustworthy guide, since there may be some ptosis or other cause of inequality between the two sides.

(4.) *Squint or strabismus* exists if the visual axes are not both directed to the object of attention, *i. e.*, if the rays falling on the yellow spot of one eye do not proceed from the same object as those which fall on the yellow spot of the other. A squint may be the result either of overaction, or of weakness or paralysis of a muscle: the internal rectus by excessive contraction often causes convergent squint; all other forms, whether convergent or not, result from actual defect of nervous or muscular power.

When a squint is well marked there is no difficulty in identifying the squinting eye as the one which is not directed towards any object held up to the patient's attention. In most cases the patient always squints with the same eye, but in a few he will use either indifferently (alternating squint). Nor is there often any doubt as to whether the squint is internal (convergent) or external (divergent), *i. e.*, whether the axis of the squinting eye crosses that of its fellow between the patient and the object of his regard, or crosses it beyond this object or even positively diverges from it. Upward or downward squint, though less common, is quite as evident. To prove beyond doubt which is the squinting eye direct the patient to look at a pencil held up in the middle line at about 18" from his face, and with a card or piece of ground glass cover the apparently sound, or working eye; the squinting eye will at once move and look at the pencil, proving that it had previously been misdirected. If the sound eye be watched behind the screen it will be seen to squint as soon as the defective eye "fixes" the object; this is known as the "secondary" squint, and its direction is the same as that of

the "primary" or original squint. Thus, if the "primary" squint is convergent, the secondary will also be convergent. In squint from overaction or from mere disuse of one muscle, the secondary and primary deviations are equal. But in a paralytic case (*e. g.*, paralysis of the left external rectus, causing convergent squint of the left eye), the secondary much exceeds the primary squint; for, in order (when the right eye is covered) to move the left eye outwards into the position necessary for fixing the object, a greater *effort* is required than if the sixth nerve were sound; and the same effort being unconsciously transmitted to the healthy right internal rectus, results in a larger movement. In every case of squint it is necessary to test the mobility of the eyes, and to note whether the squint is constant or only occasional.

(5.) *Diplopia (double sight)* is almost always caused by a squint, but in many of the most troublesome cases this is so slight as to cause no perceptible deviation of the faulty eye. Diplopia is almost always binocular, disappearing when one eye is covered; but it is occasionally monocular, the patient seeing double with one eye. The latter symptom should be carefully tested before acceptance, and when verified it should lead to examination of the lens and retina, and for nervous symptoms.

To find out what defect of movement is causing binocular diplopia, take the patient into a dark room, and standing at a distance of about 6-8', ask him to follow with his eyes the motion of a candle placed successively in different positions, and to describe the relative places of the double images in each position. Ascertain which of the two images belongs to each eye by placing before one eye a strongly colored glass, and asking which flame is colored, or by covering one eye and asking which image disappears. In many cases the image formed in the deviating eye (the "false" image) is less bright or distinct, and this difference gives a valuable means of distinguishing the sound

from the affected eye ; but the patient does not always notice any such difference between the two images, and it is then not always easy to be sure which eye is at fault. The patient's replies should be recorded on a diagram such as is shown in the chapter on Strabismus ; the radii may of course be increased for intermediate positions. The false image is marked by the dotted line, the true one by the full line. We have thus a graphic representation of the candle as it appears to the patient, and can deduce from the apparent position of the false image what movements of the corresponding eye are at fault, and, consequently, which muscle or muscles are defective. It is *essential that the patient should not move his head* during the examination, and that he be throughout at the same distance from the candle. Remember that, in the extreme lateral movements, the nose interferes and eclipses one image. When the double images are very wide apart the patient sometimes fails to notice the false image.

For practical purposes it is often enough in a case of diplopia to ask in which directions the double sight is most troublesome, and how the images appear in respect to height, lateral separation, and apparent distance from the patient.

(6.) *Protrusion of the eye (proptosis) and enlargement.*—When unequal the relative prominence of the two eyes is best ascertained by seating the patient in a chair, standing behind him, and comparing the summits of the two cornea with each other, and with the bridge of the nose. The appearance of prominence or recession, as seen from the front, depends very much on the quantity of sclerotic exposed ; thus, slight ptosis gives a sunken appearance to the eyes, and in slight cases of Graves' disease the proptosis seems to increase when the upper lids are spasmodically raised. It is to be remembered that real prominence of the eye may depend on enlargement of the eyeball (myopia, staphyloma, intraocular tumor), as well as on its protraction, and that if only one eye is myopic, the appearance will be unsymmetrical.

In hypermetropia where the eye is too short, and in paralysis of the cervical sympathetic, the eye often looks sunken. Lastly, decided proptosis may follow tenotomy or paralysis of one or more orbital muscles.

(7.) Information derived from *the bloodvessels visible on the surface of the eyeball*.—Three systems of vessels have to be considered in disease, all, owing to their small size, being very imperfectly recognizable in health (Figs. 1 and 2). (1) The *vessels proper to the conjunctiva (posterior conjunctival vessels)*, in which it is not important to distinguish between arteries and veins. (2) The *anterior ciliary vessels*, lying in the subconjunctival tissue, and which, by their perforating branches, supply the sclerotic, iris, and ciliary body, and receive blood from Schlemm's canal and the ciliary body: the perforating branches of the *arteries* are seen in health as several rather large tortuous vessels, which stop short about  $\frac{1}{2}''$  or  $\frac{1}{8}''$  from the corneal margin; their episcleral non-perforating branches are very small and numerous, invisible in health, but when distended forming a pink zone of fine, nearly straight, very closely-set vessels round the cornea ("ciliary congestion," "circum-corneal zone," see Iritis and Diseases of Cornea); the perforating *veins* are very small, but more numerous than the arteries, and their episcleral twigs form a closely-meshed network. (3) The vessels proper to the margin of the cornea, and immediately adjacent zone of conjunctiva (*anterior conjunctival vessels* and their *loop-plexus on the corneal border*, Fig. 1, l); by these numerous vessels, which are really offshoots of the anterior ciliary, the two former systems anastomose.

Speaking generally, congestion composed of tortuous bright (brick-red) vessels (System 1), which move with the conjunctiva when it is slid over the globe, and which is least intense just around the cornea, indicates a pure conjunctivitis (ophthalmia), and will usually be accompanied by muco-purulent or purulent discharge. (2) A zone of pink conges-

tion surrounding the cornea, and formed by small, straight, parallel vessels closely set, radiating from the cornea, and not

Fig. 1.

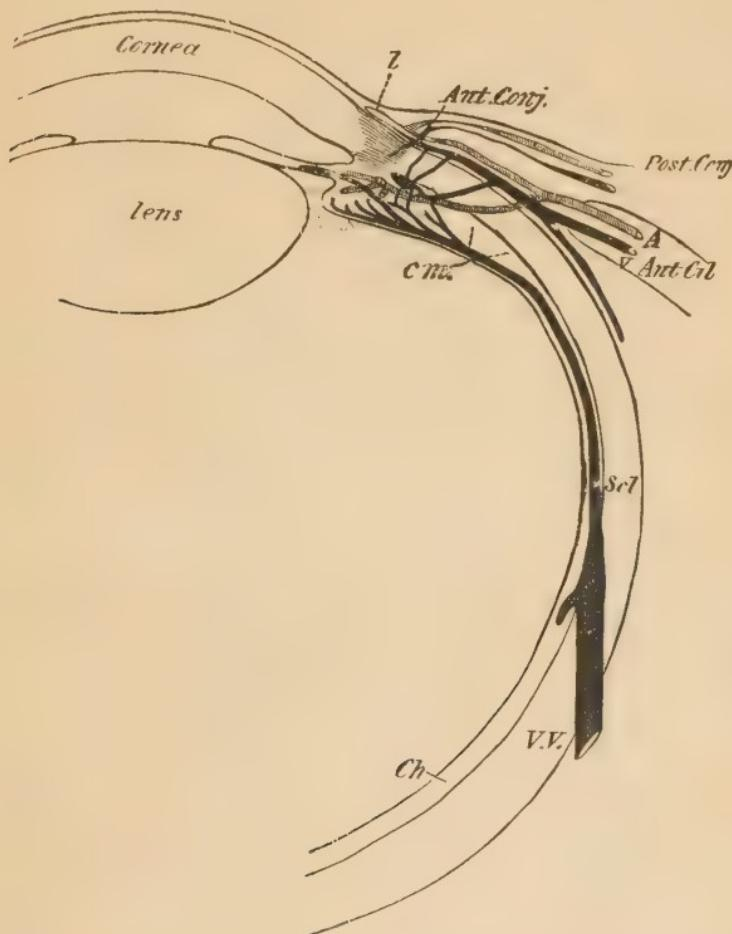

Diagram of the vessels of the front of the eyeball. *c. m.* Ciliary muscles. *Ch.* Choroid. *Sel.* Sclerotic. *V. V.* Vena vorticosa. *l.* Marginal loop-plexus of cornea. *Ant.* and *Post. Conj.*, anterior and posterior conjunctival vessels. *Ant. Cil. A.* and *V.*, anterior ciliary arteries and veins; their episcleral branches are represented too large. (Simplified and altered from Leber.)

moving with the conjunctiva (anterior ciliary *arterial* twigs), points to irritation or inflammation of cornea (foreign body, ulcer, diffuse keratitis), or to iritis. A similarly placed zone

of dark or dusky color, and finally reticulated (episcleral *venus plexus*) often points to glaucoma, but is frequent in other conditions, especially in old people. Congestion in

Fig. 2



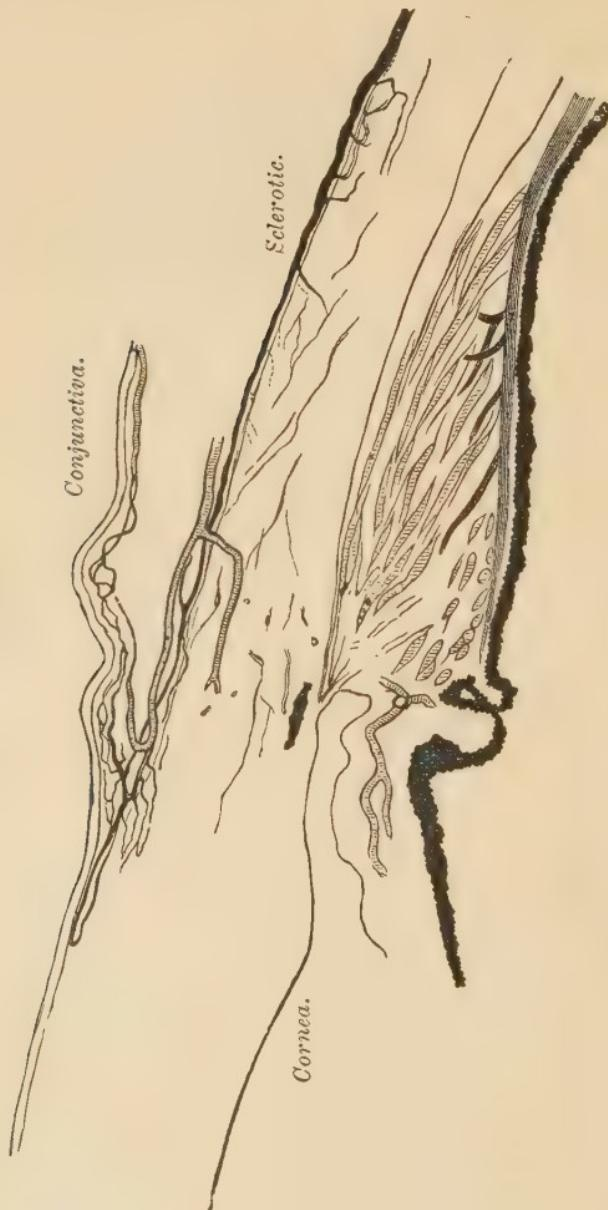

(More highly magnified) is from a section of this region in an injected human eye showing the actual number of vessels. The muscular bundles of the ciliary muscle are obliquely shaded.

the same region, more deeply seated, and of a peculiar lilac tint, especially if unequal in different parts of the zone, shows cyclitis. (3) Congestion in the same zone, and also composed of small vessels, but superficially placed, bright red, and often encroaching a little on the cornea (*anterior conjunctival vessels* and *loop-plexus of cornea*), usually shows a tendency to the relapsing forms of superficial corneal ulceration (phlyctenular affections). It is only necessary to add that in the severe forms of any acute disease of the front of the eye these types of congestion are often mixed and but imperfectly distinguishable, but that much information is often derived from attention to the leading forms described. Localized or fasciculated congestion generally points to phlyctenular disease.

(8.) Note the *color of the iris*, and compare it with that of the fellow eye. In some persons the irides, although healthy, are of different colors in the two eyes, one blue or gray, the other brown or greenish; and sometimes one iris shows large patches of lighter or darker color than its fellow (piebald). But if the iris of an inflamed eye is greenish while its fellow is blue, we should suspect iritis, and if the iris of a defective eye be different from its fellow, signs of former iritis should be sought.

(9.) *The pupils* are to be examined as to (1) equality, (2) size in ordinary light, (3) mobility, (4) shape. Under mobility we should note first the behavior of each pupil separately to light and shade, with both eyes open, and again with each alternately closed; second, the behavior of both pupils when shaded and lighted together; third, their behavior in relation to accommodation and convergence; and, lastly, the effect of atropine in cases needing it. The pupils in health should be round and equal, and should be opposite to, or a little to the inner side of, the centre of the cornea. When one eye is shaded its pupil should dilate considerably, and the other to a less extent, and when again exposed it

should contract briskly. The pupils are often large and inactive in amaurotic patients, in glaucoma, and in paralysis of the third nerve, but the last is seldom symmetrical. They may be too large but still active in myopia and in conditions of defective nerve tone. Wide dilatation of one or both pupils, with dimness of sight of a few days' duration, and without ophthalmoscopic signs of disease, is usually traceable to the use of atropine or belladonna either by accident or on purpose. The pupils are smaller and less active in old age, but unusual smallness and inactivity at any age should excite suspicion of spinal or cerebral disease, unless posterior synechiae are present (past iritis). When very small the pupil is seldom quite circular; and, again, when dilated from old disease it is often oval, and usually in the vertical direction; it is rare to see a pupil oval horizontally. The pupil may remain motionless when shaded or brightly lighted either from iritic adhesions, paralysis of its muscular fibres, or glaucoma; and, lastly, from loss of reflex stimulus from the retina of its own eye if this be blind (disease of optic nerve, detached retina, etc.), the iris itself being healthy. In the last-named case the pupil of the blind eye will act concomitantly with that of the other (healthy) eye, since stimulation of one retina excites reflex action of both irides. The pupils should dilate when the ciliary muscle and internal recti are relaxed (gazing into the distance), and contract during accommodation and convergence (looking at an object distant a few inches). The dilatation effected by atropine is often less in old than in young people. In comparing the two pupils take care that both are equally well lit; marked inequality is rare, excepting from disease or from widely different refraction in the two eyes. When very active pupils are suddenly exposed after being shaded they often oscillate for a few seconds before settling, and finally remain a little larger than at the first moment of exposure. The pupils are smaller whenever the iris is congested, whether

this be a merely local condition (*e. g.*, in abrasion of cornea), or form part of a more general congestion, as in typhus fever<sup>1</sup> and in plethoric conditions, or be caused by venous obstruction, as in mitral regurgitation and bronchitis. They are large in anaemia, and in cases where the systemic arteries are badly filled, such as aortic insufficiency,<sup>2</sup> and during rigors.

Fig. 3.



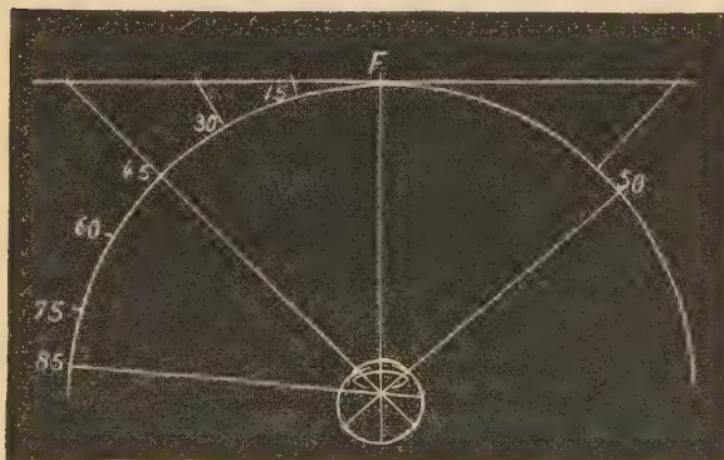

Field of vision, projected up to  $45^{\circ}$  on to a flat surface two feet square.  
F, fixation spot.

(10.) *The field of vision* is the surface from which, at a given distance, light reaches the retina, the eye being at rest (Fig. 3). If each part of the field is equidistant from the part of the retina to which it corresponds, the field will

<sup>1</sup> The small pupil of typhus and the frequently large pupil of typhoid are ascribed by Murchison to the differences in the vascularity of the iris (as a part of the whole eyeball) in the two diseases. 'Continued Fevers,' 541.

<sup>2</sup> See an article on 'The Indications afforded by the Pupil,' 'Medical Examiner,' March 2, 1879. Argyll Robertson, however, doubts the influence of changes of vascularity of the iris on the size of the pupil. 'Edin. Med. Journ.,' 1869, 703.

form the inner surface of a hemisphere turned towards the eye; it may, however, be projected on to a flat surface, and for many clinical purposes this is quite accurate enough. For roughly testing the field, *e.g.*, in a case of chronic glaucoma, or of atrophy of optic nerve, or of hemiopia, the following is generally enough: place the patient with his back to the window; let him cover one eye, and fix his gaze steadily upon the centre of your face or nose at a distance of 18" or 2'. Then hold up your hands with the fingers spread out in a plane with your face, and ascertain the greatest distance at which they are visible in various directions—up, down, in, out, and diagonally. Of course it is essential that the patient should look steadily at one's face, and not allow his eye to wander after the moving fingers.

A more accurate method is to make the patient gaze, with one eye closed, at a white mark (the fixation spot) on a large black board (a distance of 1' is generally chosen), and to move a piece of white chalk set in a long black handle from various parts of the periphery towards the fixation spot, until the patient exclaims that he sees something white. If a mark be made on the board at each of about eight such peripheral points, a line joining them will give with fair accuracy the boundary of the visual field.

By having a flat board 2' square, divided into circles at distances corresponding to equidistant spaces on the true (hemispherical) field (Fig. 3), greater precision is attained up to about  $45^{\circ}$ ; but beyond that distance accurate maps of the field can be made only by means of an accurate instrument, the perimeter, which consists essentially of an arc marked in degrees, and movable around a central pivot on which the patient fixes his gaze. The visual field in health is not circular, but forms an oval with the small end upwards and inwards. From the fixation point it extends  $90^{\circ}$  or more in the outward direction, but only about  $55^{\circ}$  in the

inward, inward-downward, and inward-upward, and  $45^\circ$  in the upward meridian.

(11.) *Numeration of spectacle lenses.*—Two systems of numbering are in use. In the first, which has till lately been universal, the unit taken was a lens of  $1''$  focal length. As all the lenses in ordinary use are weaker than this, their relative strengths can be expressed only by using fractions. Thus, a lens of  $2''$  focus is half as strong as the unit, and is therefore expressed as  $\frac{1}{2}$ ; a lens of  $10''$  focus is  $\frac{1}{10}$ ; of  $20''$  focus  $\frac{1}{20}$ ; and so on. The inconvenience of using fractions is considerable, and further, as the length of the inch is not the same in all countries, a glass of the same *number* has a somewhat different focal length according as it is made by the Paris, English, or German inch. The *inch scale* for numbering lenses is, therefore, giving place to the *metrical scale*. In this scale the unit is a lens of 1 metre focal length, and for convenience it is called a *Dioptric* (D). A lens of double this strength, or half a metre focal length, is 2 dioptres (2 D), a lens of ten times the strength, or one-tenth of a metre focus, is 10 D, and so on. The weakest lenses are .25, .5, and .75 D, and in the higher powers intermediate numbers differing by .5 or .25 D are also introduced. The universal adoption of this system will lead to much greater uniformity in the manufacture of spectacles, and to the avoidance of some trouble in adding and subtracting fractions. If it is desired to convert one system into the other, this can be done provided that we know what inch was used in making the lens whose equivalent is required in Dioptries. The metre is equal to about 37 Paris and 39 English or German inches; a lens of 36 Paris inches (No. 36 or  $\frac{1}{36}$  old scale), or of 40 English or German inches (No. 40 or  $\frac{1}{40}$ ), is very nearly the equivalent of 1 D. A lens of 6 Paris inches ( $\frac{1}{6} = \frac{6}{36}$ ) will therefore be equal to 6 D; a lens of 18 Paris inches ( $\frac{1}{18} = \frac{2}{36}$ ) = 2 D, etc. A lens of 4 D =  $\frac{4}{36} = \frac{1}{9}$ , or a lens of 9 Paris inches, etc.

(12.) *Testing the acuteness of sight.*—By acuteness of sight (V. or S.) is meant the power of distinguishing *form*, and the standard taken as normal is the power of distinguishing square letters which subtend an angle of 5 minutes, and whose limbs, which are of uniform thickness, are seen separately under an angle of 1 minute (Snellen's Test Types). As commonly used the term refers only to the centre of the visual field, the peripheral parts of the retina having only a very imperfect power of distinguishing form and size. Rays forming so small an angle are very nearly parallel, and are united on the retina without any effort of accommodation. These types are made of various sizes, each size being numbered according to the distance (either in feet or metres), at which it subtends a visual angle of 5 minutes. Thus, No. XX subtends this angle at 20', No. X at 10', No. II at 2'. Numerically, acuteness of vision is expressed by a fraction, of which the denominator is the number of the type, and the numerator the greatest distance at which it can be read; if No. XX is read at 20' V. =  $\frac{2}{20}$ , or 1 or unity, *i.e.*, normal; if only No. L can be read at 20' V. =  $\frac{2}{50}$ ; if only CC, then V. =  $\frac{2}{100}$ . Any distance more than about 6' may be selected for this test, *i.e.*, No. VI read at 6', or No. X at 10', generally show the same acuteness as XX read at 20'. But at shorter distances the accommodation comes into play, and other fallacies are introduced, and hence  $\frac{2}{2}$  is not the same as  $\frac{2}{20}$ . It is, therefore, best to record the fractions unreduced so that the distance at which the test was used may be known. For testing near vision, indeed, Snellen's types are thought by many to be practically inferior to those of Jaeger and others, in which the letters have the form and proportions found in ordinary type.

(13.) *Accommodation (A.)* is tested clinically by measuring the nearest point (*punctum proximum*, or *p.*), and the furthest (*punctum remotum*, or *r.*) of distinct vision for the

smallest readable type (Snellen's or Jaeger's  $1\frac{1}{2}$  or 1). The *amplitude* or *range* of accommodation is expressed by the number of the convex lens which can be substituted for A, and this can always be found by the formula  $\frac{1}{p} - \frac{1}{r}$ . Thus, No.  $1\frac{1}{2}$  of Snellen's types is read at  $5''$  (p.) and at  $18''$  (r.); in the latter position it is seen under an angle of 5 minutes, *i. e.*, without effort of accommodation, and may be considered as infinitely distant; hence  $\frac{1}{p} - \frac{1}{r} = \frac{1}{5} - \frac{1}{8} = \frac{1}{6}$ ; in other words, the accommodation is equal to a lens of  $5''$  focal length. The *region* of accommodation is the space in which it is available; thus, in a case of myopia  $p. = 3''$ ,  $r. = 7\frac{1}{2}''$ ; accommodation is exerted within that space because beyond  $7\frac{1}{2}''$  no objects are seen distinctly, but its *amplitude* is as great as in the former case, since  $\frac{1}{3} - \frac{1}{7\frac{1}{2}} = \frac{1}{6}$ .

*Relative accommodation.*—With every degree of convergence of the optic axes a certain definite quantity of accommodation is involuntarily associated; this quantity, however, is capable of increase and of decrease within certain limits without alteration of convergence. Thus, although in converging the optic axis to a point  $12''$  off, we also involuntarily accommodate our crystalline lens so as to gain clear vision at that distance (*i. e.*, we use accommodation equal to a lens of  $12''$  focal length), it is possible on the one hand to use somewhat less accommodation, and on the other to exert considerably more than  $\frac{1}{12}$ , without changing the position of the eyes. The part which, being held in reserve, can be used without increasing the convergence of the eyes, is the *positive*, and the part which, being in use, can be relaxed without altering the convergence, is the *negative* part of the relative accommodation. In order to maintain accommodation for long at a given distance, the positive part of the relative accommodation must be tolerably great.

(14.) *The apparent size* of an object depends, in the first place, on the size of its *retinal image*. In Fig. 4, if *ob* is an object, *n*, the optical centre of the eye at which the axial

rays cross one another and  $Im$ , the retinal image, it is evident that the size of  $Im$  will vary with the size of the angle,  $v$ , formed by lines drawn from the extremities of the object to  $n$ . This is the *visual angle*. It is clear that a smaller

Fig. 4.



Visual angle.

object placed nearer to the eye or a larger one placed further off may subtend the same angle as  $ob$ , and therefore have a retinal image of the same size. There are, however, other factors contributing to our estimate of the size of objects, especially contrast of size and shade, estimation of distance, and effort of accommodation.

A white object on a black ground looks larger than a black object of the same size on a white ground. The further off an object appears to be, the larger does it seem to our judgment to be. The greater the accommodative *effort* used, independently of the distance of the object, the smaller does it appear to be; thus, patients whose eyes are partly under the influence of atropine, and presbyopic persons whose glasses are too weak, complain that near objects looked at intently presently get much smaller; whilst when one eye is under the action of eserine (causing spasm of the accommodation) objects appear larger than they do at the same dis-

tance to the other eye. Prisms with their bases towards the temples seem to diminish objects seen through them by necessitating excessive convergence of the eyes. The reverse occurs if they be turned with their bases towards the nose.

(15.) *Color perception* is best examined by testing the power of discriminating between various colors without naming them. The best test-objects are a series of skeins of colored wool, or, for pocket use, smaller strips of colored paper, or, better, of colored stuffs.<sup>1</sup> A color-blind person will at once expose his defect by placing side by side as similar, certain colors, usually mixed tints, which to the normal eye appear quite different. The set of wools which I use has been selected as nearly as possible according to the directions given by Dr. Holmgren, of Upsala, in his recent work on the subject.<sup>2</sup> In acquired color-blindness (from atrophy of the optic nerves), the patient, if well trained in colors, may be asked to name the colors, and his defect will generally in this way be correctly found; but in congenital color-blindness the confusion test, without naming the colors, is far safer because, in the first place, such a patient has often learnt to distinguish correctly between many common colored objects by the difference of *shade* (*i. e.*, differences in the quantity of white light which they reflect), and hence may escape detection unless tested with many different colors, some of which containing equal quantities of white will look to him exactly alike; secondly, though such persons often use the names for colors freely, the words do not convey to them the same meaning as to others, and hopeless confusion results from an examination so made.

The spectroscope may also be used for testing color-blindness, but I have not found it of much clinical use.

<sup>1</sup> A set of colored stuffs of convenient size for the pocket can be obtained of Mr. Hawksley, 300 Oxford Street.

<sup>2</sup> 'De la Cécité des Couleurs,' etc., 1877.

(16.) *Prisms* are occasionally useful in examining feigning patients, for the correction of diplopia from slight strabismus, for estimating the strength of the internal and external recti, and other purposes.

When light passes through a prism it is bent towards its base (thick end), and on entering the eye appears to have come in this altered direction. Thus, if a prism be held before the right eye, with its base towards the nose, rays from an object in the middle line after traversing the glass will be deviated inwards, and will seem to the right eye to have come from a point somewhere to the right of the actual object. If both eyes are open, the first effect will be double vision, because the prism throws the image in the right eye to the inner side of the yellow spot ; but the eye will immediately make a compensating movement outwards until the image is again on the yellow spot and single vision regained. If the prism used be so strong that the greatest effort of the external rectus cannot move the eye sufficiently outwards, the diplopia will remain. The internal rectus can overcome a much stronger prism (base outwards) than the external (base inwards), whilst the superior and inferior recti are still less able to cause compensatory movements (base downwards or upwards); and in endeavoring to cause diplopia in an examination for malingering it is best to use a rather weak prism (about  $6^{\circ}$  or  $8^{\circ}$ ) with its base up or down.

## CHAPTER III.

## EXAMINATION OF THE EYE BY ARTIFICIAL LIGHT.

THIS includes (1) examination by focal or oblique light ; (2) examination by the ophthalmoscope.

(1.) Examination by *focal* or *oblique illumination* is meant the inspection of the anterior parts of the eye with the light of a lamp concentrated by means of a convex lens. It is used for the examination of opacities of the cornea, changes in the appearance of the iris, especially as regards its vascularity, irregularities of the pupil and pigment and membrane in its area (iritic adhesions), and, lastly, opacities of the lens. Such an examination is to be made by routine in every case before using the ophthalmoscope. We require a somewhat darkened room, a convex lens of two or three inches focal length (one of the large ophthalmoscope lenses), and a bright naked lamp-flame.

The patient is seated with his face towards the light, which is at about 2' distance. The lens, held between the finger and thumb, is used like a burning-glass, being placed at about its own focal length from the patient's cornea and in the line of the light, so as to throw a bright pencil of light on the front of the eye at an angle with the observer's line of sight. Thus all the superficial media and structures of the eye can be successively examined under strong illumination, the lens being brought rather nearer or removed a little further, so that its focus falls as desired on the cornea, the iris, or the anterior or posterior surface of the crystalline lens. By varying the position of the light and of the patient's eye,

making him look up, down, and to each side, we can thoroughly examine all parts of the corneal surface, of the iris, of the pupillary area (*i. e.*, the anterior capsule of the lens), and of the lens substance. By throwing the light at a very acute angle on the cornea or lens opacities become much more visible than if it be thrown almost perpendicularly.

For complete exploration of all parts of the crystalline lens the pupil must be dilated with atropine, but careful examination without atropine will generally enable us to detect opacities lying in or near the axis of the lens even if quite deeply seated. In examining the posterior pole of the lens the light must be thrown almost perpendicularly into the pupil, and the observer must place his eye as nearly in the same direction as is possible without intercepting the incident light.

Opacities of the cornea and lens appear white or whitish-yellow by focal light. Tumors and large opacities in the vitreous, hemorrhagic or other, may be seen by this method if seated close behind the lens. Minute foreign bodies in the cornea will often be seen by focal light when invisible, because covered by hazy epithelium, in daylight. Lastly, by using a second lens in the other hand the parts illuminated can be magnified, and much additional information gained. The habitual use of a magnifying-glass for inspecting the front of the eye cannot be too much recommended.

#### (2.) *Ophthalmoscopic examination.*

The ophthalmoscope enables us to see the parts of the eye behind the crystalline lens by making the observer's eye virtually the object by which the observed eye is lighted up. Rays of light entering the pupil in a given direction are partly reflected back by the choroid and retina, and on emerging from the pupil again take the same or very nearly the same course that they had on entering. Hence the eye

of the observer if so placed as to receive these returning rays must also be so placed as to cut off the entering rays; as, therefore, no light will enter in this direction, none will return to the observer's eye. Hence the pupil generally looks black. Although with a large pupil it is possible for the observer to receive some of the returning rays without intercepting the entering light, and in this way to see the pupil of a fiery red instead of black; still for any useful examination the observer's eye must, as already stated, be in the central path of the entering (and emerging) rays. This end is gained by looking through a small hole in a mirror, by which light is reflected into the patient's pupil, and this perforated mirror is the ophthalmoscope.

In order to see the parts at the back of the eye distinctly we may proceed in one of two ways.

A. *The indirect method* of examination, by which a clear, real, inverted image of the fundus somewhat magnified, is formed in the air between the patient and the observer.

The following simple experiment will show how this is effected: Take two convex lenses of about 2" focal length each. (1) Hold one in the left hand, and look through it with one eye closed at this print, holding it as far as possible from the page; the print will, of course, be magnified, and its position unchanged; (2) take the second lens in the right hand, and, removing your head a few inches back, hold it at about its own focal length in front of the first; you will then see an inverted image of the print slightly magnified, though less so than when seen through the first lens. You will notice that in order to see this inverted image clearly you have to make an effort, and that you cannot see this image and the print on the page clearly at the same moment; this is because the inverted image (*im*, Fig. 5) is in the air between the eye and the second lens, and more accommoda-

tion is necessary for seeing it clearly than for the object (*ob*). The fundus of the eye thus seen is magnified about four diameters, if the eye be normal. It is larger in II and smaller

Fig. 5.



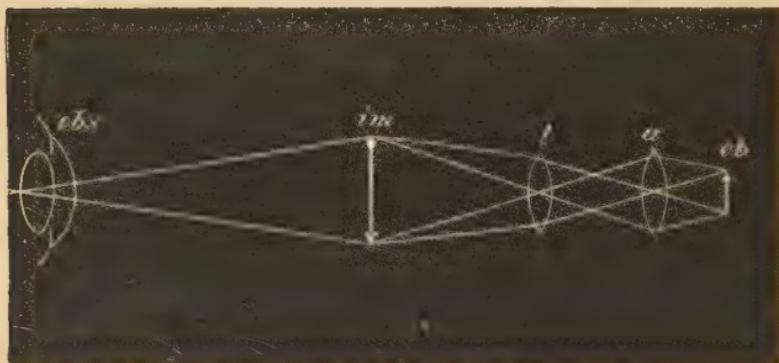

*ob* is the object. *a.* The first lens. *l.* The second lens. *im.* The magnified inverted image viewed by the eye, *obs.*

in *m.* Lastly, if the observer's head be moved slightly from side to side the image will appear to move in the opposite direction.

**b.** *The direct method* of examination, by which a virtual, erect image is seen more magnified than in the former method and behind the patient's eye.

The conditions are the same as those under which a magnified image of any object is seen through a convex lens, as in the following experiment: (1) Take a convex lens of, say,  $2\frac{1}{2}''$  focal length, and hold it at any distance from this page not greater than  $2\frac{1}{2}''$ , and place your eye close to the lens. The print will be magnified and seen in its true position, *i. e.*, "erect." The enlargement will be greater the greater the distance of the lens from the page up to  $2\frac{1}{2}''$ . Any further increase of distance will make it impossible to see the print clearly. The image is a "virtual" one, because it is the image which would be formed if the rays which enter

the eye in a diverging direction could be prolonged backwards until they met behind the lens (Fig. 7). If the lens is placed just at its focal length from the paper the image will be seen clearly only during complete relaxation of the accommodation; if it is nearer to the page, either the accommodation must be used in proportion to the distance, or the observer must withdraw his head to a distance from the lens. Again, if, keeping the lens quite still, the observer withdraw his head, the image will appear to increase in size, but the field of view will be lessened, and this change will be greater the nearer the lens is to its focal distance from the paper; if it is almost exactly at its principal focal distance, only a very small part of the print will be seen when the head is withdrawn, but this part will be very highly magnified. Lastly, if the head be moved a little from side to side the image will appear to move in the same direction.

When the eye is properly formed the retina is placed almost exactly at the principal focus of the lens-system of the eye,<sup>1</sup> so that when the accommodation is fully relaxed, *i. e.*, when the eye is adjusted for rays of light from distant objects which are practically parallel, a clear image of such object is formed on the layer of rods and cones of the retina.

A clear image of the fundus can be obtained in such an eye just as in the second experiment above described, when the distance of the lens from the paper was equal to or less than its focal length; the conditions being that the eyes, both of the patient and observer, must be adjusted for infinite distance, *i. e.*, for parallel rays; in other words, that the accommodation of both must be relaxed.

In order to use the ophthalmoscope<sup>2</sup> it is first necessary to

<sup>1</sup> About 22.25 mm. from the front of the cornea and 15 mm. from the posterior surface of the crystalline lens.

<sup>2</sup> Liebreich's "small" ophthalmoscope is the most convenient of the inexpensive forms for ordinary use. The sight-hole should be 2 mm. in diameter and its outline smooth, and it need not be per-

learn to manage the mirror and light. (1.) Seat the patient in a darkened room and place a lamp with a large steady flame from an argand burner, on a level with his eyes, a few inches from his head, and about in a line with his ear. The lamp may be on either side, but is usually placed on his left, and it is better to keep to the same side until practice has given steadiness to the various little combined movements which are necessary. (2.) Sit down in front of the patient with his face fronting yours, feature to feature. It will be found most convenient for the observer's face to be a little higher than that of the patient. (3.) Take the mirror of the ophthalmoscope (without any lens in the clip behind, and without the large lens) in your left hand for examining the patient's left eye (and *vice versa* for his right eye), hold it, mirror towards the patient, close to your own eye, and with the sight-tube placed so that (with your other eye closed) you see the patient through it. Now rotate the mirror slightly towards the lamp until the light reflected from the flame is thrown on to the patient's eye, and open your other eye. (4.) You will so far have seen nothing except the front of the eye, unless the patient's eye is under atropine. He will be sure to look at the centre of the mirror, and his pupil will look either black or very dull red. (5.) Now tell him to look steadily a little to one side into vacancy, or at an object on the other side of the room. The pupillary area will now become red; bright fiery red if the pupil is rather large; a duller red if the pupil is very small or the patient be of dark complexion. In one position when the eye under examination looks a little inwards the red will change to a yellowish or whitish color, and this indicates the position of

forated. The two large lenses serve very well for trying the experiments described in the text. But when expense is not a great object the student will be well repaid by at once buying one of the "refraction ophthalmoscopes" mentioned at p. 50.

the optic disk. (6.) Learn to keep the light steadily on the pupil during slow movements backwards and forwards and from side to side (taking care that the patient keeps his eye all the time in the same position, and does not follow the movements of the mirror); the test of its steadiness will be that the pupil remains of a good red color in all positions. Up to this point the examination may be made without atropine; and so far no details of the fundus will have been seen, only a uniform red glare, unless the patient be either myopic or considerably hypermetropic.

In order to see the details of the fundus it is best to begin by learning *the indirect method* (Fig. 6), for though rather less easy than the direct it is more generally useful.

Having learned to keep the light reflected steadily into the patient's pupil, take the mirror without any lens in the clip behind it (unless you are either hypermetropic or myopic, in which case you should either wear the glasses you commonly use for reading, or place one of the small lenses supplied with the ophthalmoscope, and of about the same focal length, in the clip behind the mirror) in one hand, and one of the large convex ocular lenses in the other. Always, if possible, have the pupil dilated with atropine, for by this means you learn to see the fundus much more quickly and easily. Apply the mirror with your right hand to your right eye, holding the lens in your left hand, for the patient's right eye, and reverse everything for his left eye; but the position of the light need not be changed. The hand which carries the lens should be steadied by resting the little or ring finger against the patient's eyebrow or temple.

It is best to begin by looking for the optic disk, which is one of the most important and easily seen parts. To bring it into view the patient must look a little inwards, with the eye under examination, *e. g.*, if his right eye is under examination, he must direct it to the observer's right ear, or look

Fig. 6.



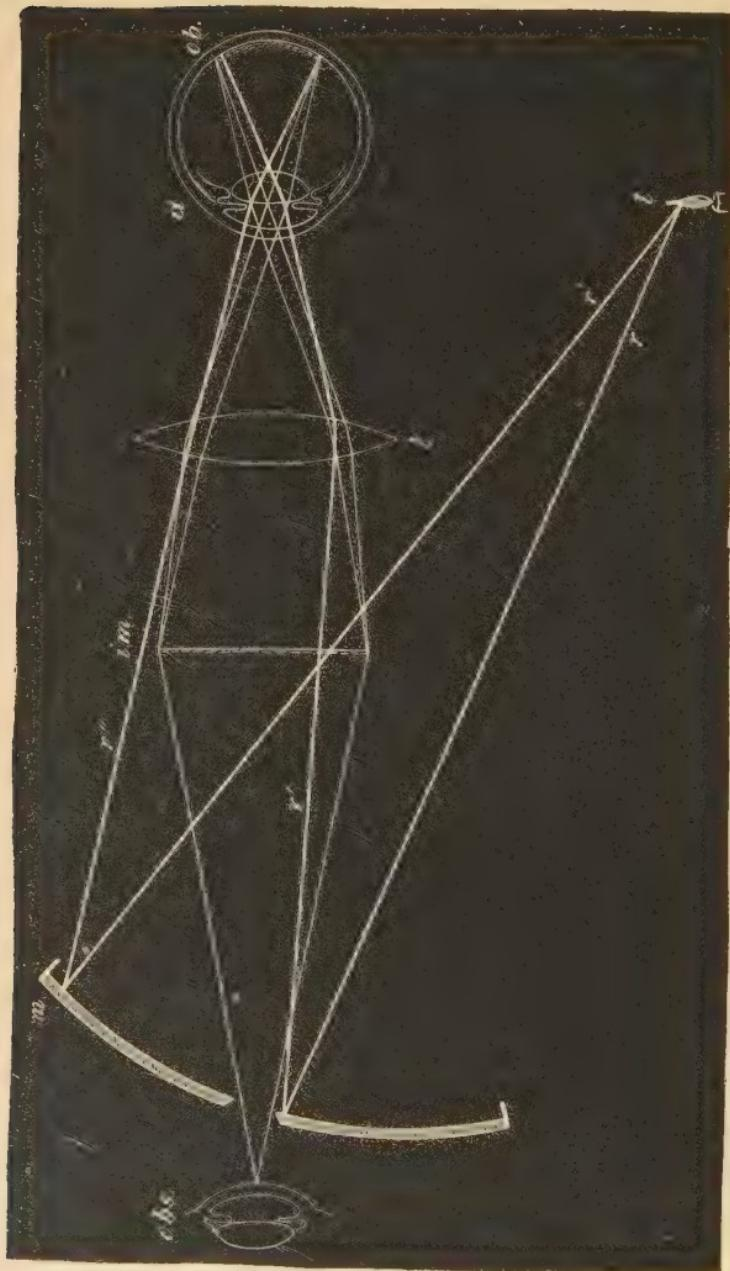

In direct ophthalmoscopic examination. Lettering as for Fig. 5. In addition, the thick lines,  $r'r''$  rays from the lamp, are reflected from the mirror  $m$ , in the directions  $r'r''$ , traverse the lens  $L$ , and are focused in front of the retina  $ob$ , on which they therefore throw a diffused light. From the fundus thus lighted, pencils of rays (shown by thin lines) are given off, which emerge from the eye parallel and form a clear inverted image,  $im$ , at the focus of the lens  $L'$ ; this image is viewed through the sight-hole by the observer  $obs$ . The distance between  $ob8$  and  $im$  is about  $1.2'$ , and from  $im$  to  $ob$  about  $3'$ .

at the little finger of his mirror hand. Take care that the patient turns his eye, not his head, in the required direction. The lens should be held about 2"–3", and the observer and mirror be about 18" from the patient's eye; the image of the fundus being formed in the air about  $2\frac{1}{2}$ " in front of the large lens will thus be situated about 12" from the observer.

The bright red glare of the fundus will be obvious enough; but most beginners find more or less difficulty in adjusting the distance of their head and accommodation, so as to see the aerial image clearly. The head must be slowly moved a little further or nearer to the patient, and at the same time an attempt made to adjust the eyes (for they should both be open) for a point between the observer and the lens. Several sittings are sometimes necessary before the image of the optic disk, or even of any retinal vessels, can be clearly seen.

The optic disk—ending of the optic nerve in the eye above the lamina cribrosa, optic papilla (Figs. 8 and 9)—is seen as a round object, of much lighter color than the fiery red of the surrounding fundus, and from its centre numerous blood-vessels radiate, chiefly in an upward and downward direction. As soon as it can be easily seen the student must pass on to the study of the most important details of the disk itself and of the other parts of the fundus, some of which will be given here and others will be found in the chapters on the diseases of the choroid and retina, and on the errors of refraction.

The disk, as a whole, is of a grayish pink with admixture of yellow. It is nearly circular, but seldom perfectly so, being often apparently oval or slightly irregular. Two different colors are noticeable—a central spot or patch, whiter than the rest, and sometimes stippled with several grayish dots (*lamina cribrosa*), and into which most of the blood-vessels dip; and a surrounding part of pink or grayish pink. In many eyes the apparent boundary of the disk is formed by a narrow line of lighter color, which represents the border

of the sclerotic. The bloodvessels consist of several large trunks and a varying number of small twigs; the large trunks emerge from the central white part of the disk, and often bifurcate once or twice on its area; the small twigs emerge from various parts of the disk, or are branches of the large trunks.

Variations are numerous. The color of the disk appears paler or darker according to the color of the surrounding choroid, the brightness of the light used, and the patient's age and state of health. A curved line of dark pigment often bounds a part of the circumference of the disk and has no pathological meaning. The central white patch varies greatly in size, position, and distinctness; it may be so small as hardly to be perceptible, or very large; may shade off gradually or be abruptly defined; may be central or eccentric; when large it generally shows a grayish stippling or mottling. This white patch represents a depression of corresponding position and size, the *physiological cup* or *pit* (compare Figs. 8 and 9) formed by the nerve-fibres radiating from the centre of the disk on all sides towards the retina, like the tentacles of an open sea anemone, and through it the chief bloodvessels pass on their way between the nerve and the retina. This depression is generally shaped like a funnel or a dimple, with gradually sloping sides (Fig. 9); but sometimes the sides are steep, or even overhanging; in other eyes it is wide or shallow, and enlarged towards the outer side of the disk. The physiological pit is whiter than the rest of the disk, because the grayish-pink nerve-fibres are absent at this part, and we can therefore see down to the opaque, white, fibrous tissue which, under the name of lamina cribrosa, forms the floor of the whole disk (Fig. 9). Its frequently stippled appearance is caused by the holes in this lamina, through which the bundles of nerve-fibres pass on their way to the retina, the holes appearing darker because filled by non-medullated nerve-fibres, which reflect but little light. ^

Appearances of the other parts of the fundus.—The groundwork is of a bright fiery red (the choroid), which in average eyes is pretty uniform, but in persons of very light or very dark complexion shows a closely-set tortuous pattern of red bands (vessels) separated by interspaces either of lighter or of darker color (for further details *see Diseases of Choroid*).

Upon this red ground the vessels of the retina are seen dividing and subdividing dichotomously. It will be noticed that the principal trunks pass nearly upwards and downwards, but that no large branches go to the part apparently inwards from the disk; that the whole number of visible retinal vessels is comparatively small, large spaces intervening between them; that they become progressively smaller as they recede from the optic disk; and that they never anastomose with each other. Special attention must be given to the part apparently to the inner (nasal) side of the optic disk (really to its outer, temporal side) which is the region of most accurate vision, the yellow spot. This region is skirted by large vessels from which numerous twigs are given off to it, but no vessels cross its centre (*see Diseases of Retina*). The yellow spot, *y. s.* (macula lutea, or shortly "macula") is seen when the patient looks straight at the ophthalmoscope; it will be noticed that the choroidal red is darker at this part, and that no retinal vessels pass across its centre, but that numerous fine twigs radiate to and from it. In many eyes nothing but these indefinite characters mark the yellow spot. But in some, especially in dark eyes and young patients, a very minute bright dot occupies the very centre, and is encircled by an ill-bounded dark area, round which again a characteristic shifting white halo is seen. The minute dot is the *fovea centralis*, the thinnest part of the retina. The peripheral parts of the fundus are explored by telling the patient to look successively up, down, and to each side without moving his head. To see the extreme periphery the

observer must move his head as well as the patient his eye. Towards the periphery the choroidal trunk vessels are often plainly visible when none were distinguishable at the more central parts.

The vessels of the retina are easily distinguished from those of the choroid by their course and mode of branching, and by the small size of all except the main trunks, but especially by their greater sharpness of outline and clearness of tint, and by the presence of a light streak along the centre of each,<sup>1</sup> which gives them an appearance of roundness, very different from the flat band-like look of the choroidal vessels. They are easily divisible into two sets—a darker, larger, somewhat tortuous set—the veins; and a lighter, brighter red, smaller, and usually straighter set—the arteries, the diameter of corresponding branches being about as 3 to 2. They run pretty accurately in pairs.

The indirect method of examination is most generally useful, because it gives a large field of view, under a comparatively low magnifying power (about three to five diameters). The general characters and distribution of any morbid changes are better appreciated by this means than if we begin with the direct method, in which the field of view is smaller and the magnifying power much greater. It has also the great advantage of being equally applicable in all states of refraction in the patient, whereas the erect image can be obtained in myopia only by the aid of a suitable concave lens placed behind the mirror, and found experimentally. In the inverted image the inversion is such that what appears to be upper is lower, and what appears to be on the R. is really on the L.

The *direct method*, i. e., examination by the mirror alone, or with the addition of a lens in the clip behind it, but without the intervention of the large lens.

<sup>1</sup> Not accurately shown in Fig. 8.

By this method the parts are seen in their true position (Fig. 7), and it is hence often called examination of the "erect" or "upright" image; as will be seen, however, the latter terms are not strictly convertible with "direct examination." It is used (1) to detect opacities in the vitreous humour and detachments of the retina. (2) To ascertain the condition of the patient's refraction, *i. e.*, the relation of his retina to the focal distance of his lens system. (3) For the minute examination of the fundus (highly magnified, virtual, erect image, Fig. 8).

(1.) To examine the vitreous humour. The patient is to move his eye freely in different directions whilst the light is reflected into the eye from a distance of a foot or more (for details see diseases of vitreous). Detachments of the retina are seen in the same way. Opacities in the vitreous and folds of detached retina are seen in the erect position, and usually at a considerable distance from the eye, because they are situated far within the focal length of the lens system, and are therefore seen under the conditions mentioned at p. 39.

(2.) To ascertain the kind of refraction. If when using the mirror alone at a good distance (2' or 18") from the patient's eye we see some of the retinal vessels clearly and easily, the eye is either myopic or hypermetropic. If, when the observer's head is moved slightly from side to side, the vessels seem to move in the same direction, the image seen is a virtual one, and the eye is hypermetropic; but if the vessels seem to move in the contrary direction the eye is myopic. This image in myopia is, indeed, formed and seen in the same way as the inverted image seen by the "indirect" method of examination, but excepting in the highest degrees of myopia it is too large and too far from the patient to be available for detailed examination. In the low degrees of myopia it is formed so far in front of the patient's eye that it will be visible only when the observer is distant perhaps

Fig. 7.



Examination of virtual erect image. Lettering as in Fig. 6. The rays  $r'$  entering the eye divergent would be focussed behind the retina, as at  $f$ , and hence illuminate the fundus diffusely. The returning pencils (thin lines) are parallel or divergent (according as the eye is normal or hypermetropic) on leaving the eye, and appear to the observer to proceed from a highly magnified erect image,  $im'$ , behind the eye. It is seen that only the lamp-rays which strike close to the sight-hole are available.

3' or 4'; whilst if the eye is of normal refraction or slightly hypermetropic the erect image will not be easily seen at so great a distance as 18'' or 2' (compare p. 38).

The above tests only reveal qualitatively the presence of either myopia or hypermetropia, but by a modification of the method, the exact quantity of any error of refraction, *e. g.*, hypermetropia, can be determined with great accuracy (*determination of the refraction by the ophthalmoscope*). With normal refraction, *i. e.*, when with accommodation relaxed parallel rays are focussed on the retina, the erect image can be seen only if the observer be very close to the patient and also completely relax his own accommodation. In the experiment described at p. 38 with a convex lens, when the head is withdrawn from the lens the magnifying power appears to increase, and the field of view and illumination rapidly diminish. The same occurs with the eye, but in a much greater degree, and hence in emmetropia no useful view can be gained at any considerable distance from the eye.

In hypermetropia, where the retina is within the focus of the lens system, the erect image is seen close to the patient's eye only by an effort of accommodation in the observer, just as in the same experiment when the lens was within its focal length from the page. And as in that experiment the print was also seen easily, even when the head was withdrawn, so in hypermetropia the erect image is seen at a distance as well as close to the patient.

If now the observer, instead of increasing the convexity of his crystalline, place a convex lens of equivalent power behind his ophthalmoscope mirror, this lens will be a measure of the patient's hypermetropia, *i. e.*, it will be the lens which, when the patient's accommodation is in abeyance, will be needed to bring parallel rays to a focus on his retina. If a higher lens be used, the result will be the same as when in the experiment the convex lens was removed beyond its

focal length from the print ; the fundus will be more or less blurred.

Hence to measure the hypermetropia (1) the accommodation of both patient and observer must be fully relaxed (usually by atropine in the patient and by voluntary effort in the surgeon). (2) The observer must go as close as possible to the patient ; (3) he must then place convex lenses behind his mirror, beginning at the weakest and increasing the strength till the highest is reached with which the details of the optic disk can be seen with perfect clearness. By practice the distance between the corneæ of the patient and observer can be reduced to about  $\frac{1}{2}''$ . For this purpose the light must always be on the side under examination, in order to avoid much rotation of the mirror. The right eye must examine the right, and *vice versa*.

In the same way, though with less accuracy in the high degrees, myopia can be measured by means of concave lenses ; the lowest lens with which an erect image is obtained being the measure of the myopia.

Astigmatism may also be measured with considerable accuracy by this method; the refraction being estimated first in one and then in the other of the two chief meridians by means of corresponding retinal vessels (*see* Astigmatism).

This application of the direct method needs much practice, and for convenience the necessary lenses, which are very numerous, are placed in a thin metal disk, which can be revolved behind the mirror so as to bring each lens in succession opposite the sight-hole. There are many forms of these "refraction ophthalmoscopes," varying in minor details of construction.<sup>1</sup>

<sup>1</sup> Several very useful forms from thirty shillings upwards are sold by Pillischer, New Bond Street. More expensive ones of American or French design, and more delicate workmanship, are to be had of Krohne & Sesemann, Duke Street, and of Weiss & Co., Strand.

(3.) The erect image is very valuable, on account of the high magnifying power, for the examination of the finer details of the fundus in diseases of the choroid, retina, and optic disk. In health the disk by this method is seen less sharply defined because more magnified; both the disk and the retina often show a faint radiating striation (the nerve-fibres); the *lamina cribrosa* is often more brilliantly white;

Fig. 8.



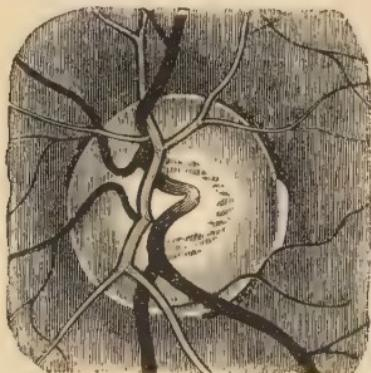

Ophthalmoscopic appearance of healthy disk as seen in the erect image. Dark vessels, veins; double contoured vessels, arteries.  $\times 15$  diameters (after Jaeger).

and the pigment epithelium can be recognized as a fine uniform dark stippling.

If the refraction is normal or hypermetropic no lens is needed behind the mirror; if myopic, a concave lens must be placed in the clip behind the mirror, of sufficient strength to give a good clear, erect image. The observer must come as near as possible to the patient. Three concaves, — 24, — 12, and — 6, and two convexes, + 12 and + 8, are supplied to fit into the clip behind the mirror of Liebreich's ophthalmoscope, and they suffice for the purpose under consideration in all except very myopic or extremely hypermetropic patients.

By reference to Fig. 7 it will be seen that only those rays

are useful which strike near the centre of the mirror, none others entering the patient's pupil; hence, if the aperture in

Fig. 9.



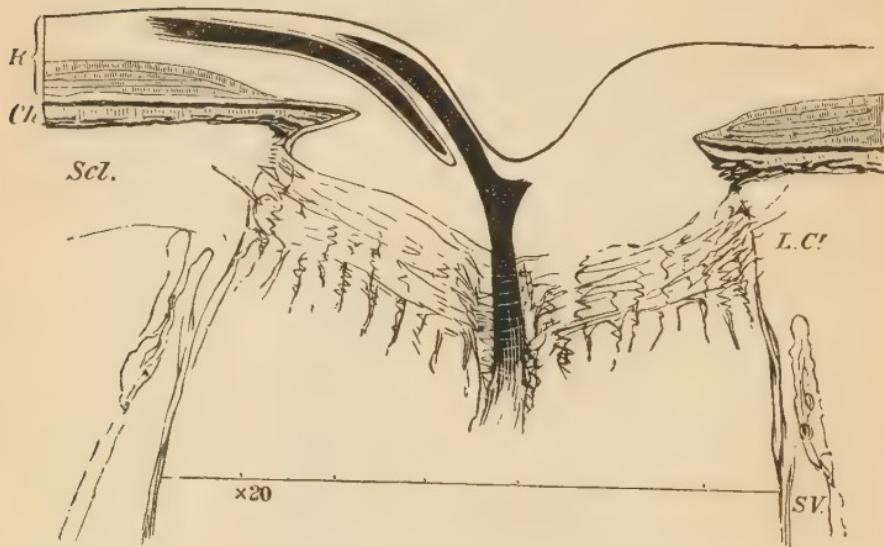

Vertical section of healthy optic disk, etc.  $\times$  about 20. *R.* Retina, outer layers shaded, nerve-fibre layer clear. *Ch.* Choroid. *Sel.* Sclerotic. *L. Cr.* Lamina cribrosa. *S. V.* Subvaginal space between outer and inner sheath of optic nerve. The central vein and a main division of the central artery are seen in the nerve and disk.

the mirror be too large the fundus will not be well lighted, and it should not be much larger than 2 mm. If much smaller than that the image has a fictitious clearness which in certain cases would be misleading.

The details by this method are seen in their real position; the upper part of the image corresponds to the upper part of the fundus, and the right to the right; the image is erect. It is also much more magnified than by the indirect method, the enlargement in the emmetropic eye being about fourteen diameters.

## PART II.

### CLINICAL DIVISION.

---

#### CHAPTER IV.

##### DISEASES OF THE EYELIDS.

THE border of the lid which contains the meibomian glands, the follicles of the eyelashes, and certain modified sweat-glands and sebaceous glands, is often the seat of troublesome disease. Being half skin and half mucous membrane, it is more susceptible than the drier and harder skin to irritation by external causes ; being a free border, its circulation is terminal, and therefore especially liable to stagnation. Its numerous and deeply-reaching glandular structures, therefore, furnish an apt seat for chronic inflammatory changes.

*Ophthalmia tarsi* (blepharitis, tinea tarsi, sycosis tarsi) includes all cases in which the border of the eyelid is the seat of subacute or chronic inflammation. There are several types. Generally, neither the skin nor the conjunctiva are so much altered as the parts between them. It may affect both lids or only one, and the whole length or only a part.

In the commonest and most troublesome form the glands and eyelash follicles are the principal seat of the disease. The symptoms are firm thickening and dusky congestion of the border region, with exudation of sticky secretion from

its edge, gluing the lashes together into little pencils. In early or very mild cases the lashes are simply overgrown and look coarse. But generally the disease progresses; little excoriations and ulcers covered by scab form along the free border, and often minute pustules appear; the thickening increases; the lashes are loosened, and the parts become so vascular as to bleed freely when they are pulled out. After months or years of varying activity some or all of the hair-follicles are altered in size and direction, or quite obliterated; and stunted, or misplaced, or deficient lashes, are the result; as the thickening gradually disappears, little lines or thin seams of scar are observed just within the edge of the lid, which is often slightly everted by their contraction. The resulting exposure of the marginal conjunctiva, together with the deficiency of lashes, gives a peculiarly raw and bald appearance, to which the term lippitudo is given. Epiphora, from eversion, from tumefaction, or from narrowing of the puncta, is a common result in such bad cases. Often, however, the disease leads to nothing worse than the permanent loss of a certain number of the lashes.

In another type the changes are quite superficial, the patient being liable, perhaps through life, to soreness of the borders of the lids, which are red, and show little crusts and scales at the roots of the lashes, marginal eczema, the growth of the lashes not being interfered with. In such people the eyes look weak or tender; the condition is worse in windy weather, or after long spells of work or exposure to heat or dust. Minute pustules may form around the roots of the lashes.

Ophthalmia tarsi generally begins in childhood, and an attack of measles is the commonest exciting cause. It seldom becomes severe or persistent unless there are both neglect of cleanliness and a sluggish circulation; the patients are generally anaemic, and often scrofulous, and in such children the condition is often the result of some more

general ophthalmia. In adults severe sycosis of the eyelids may accompany sycosis of the beard, but, as a rule, no special tendency to disease of the skin is observed.

*Treatment.*—When the inflammatory symptoms are severe nothing has such a marked effect as pulling out all the lashes. Cases of a few weeks' standing may be cured by one or two such epilations, together with local remedies, and in old cases it gives great relief in the relapses which are so common. Local applications are always needed (1) for the removal of the scabs, (2) to subdue the inflammatory symptoms. The first object is gained by the use of a weak alkaline lotion, with which the lids are to be carefully soaked for a quarter of an hour night and morning; it is best to use it warm, and the addition of a little tar solution adds to its usefulness. A weak mercurial ointment is to be applied along the edges of the lid after each bathing. This plan of treatment is efficient if the mother will take pains. Another plan, which may be combined with the above, consists in painting the border of the lid with nitrate of silver, in strong solution or in the use of weak silver lotion; but it is not necessary except in severe cases. In old cases with much epiphora the canaliculus is to be slit up. The patients generally need a long course of iron.

*A stye* is the result of acute suppurative inflammation of one of the glands in the margin of the lid. Owing to the close texture of the tarsus and the vascularity of the parts the pain and swelling are often disproportionately severe; the patient is sometimes frightened by the great swelling of the whole lid which precedes the suppuration. The matter generally points along the border of the lid—sometimes actually around one of the eyelashes; but if a meibomian gland deep in the lid is involved, it will point on the conjunctival or sometimes on the skin surface.

Styes almost always show some derangement of health.

Over-use of the eyes, especially if hypermetropic, is the exciting cause in some cases; exposure to cold wind in others. Styes are very apt to occur one after another in successive crops for several weeks.

*Treatment.*—A stye may sometimes be cut short if seen quite early by the vigorous use of an antiphlogistic lotion. A little later the attack may be shortened by thrusting a fine point of nitrate of silver into the orifice of the gland if this can be identified, the corresponding eyelash being first drawn out. But often poulticing gives most relief until the stye points, when it should be opened. The health always needs attending to, and a purgative iron mixture often suits better than anything else.

Some persons are subject to very small pustules or styes much more superficial than the above, and less closely associated with derangement of health.

A meibomian gland is often the seat of chronic overgrowth, a little tumor in the substance of the lid being the result (*meibomian cyst, chalazion*). In a few weeks or months the growth becomes as large as a pea or bean, and is noticed as a hemispherical swelling beneath the skin. It generally causes thinning of the tissues toward the conjunctiva, and is recognized by a bluish patch on the inner surface of the lid. As the deeper part of the gland is generally affected, there is seldom any swelling of the border of the lid; and when seated close to the border, as sometimes happens, the tumor is usually smaller. The skin is freely movable over the tumor, but occasionally the growth pushes forwards and adhesion occurs; but even then it is easily distinguished from a sebaceous cyst by the firmness of its deep attachment. During its course the meibomian tumor often inflames and sometimes suppurates, and in such a case it will become a “stye” if near the border. The same tumor may inflame several times, and finally suppurate and shrink. Like styes

these tumors are apt to continue forming one after another. They are much commoner in young adults than earlier or later; they are now and then seen in infants. Patients as often apply for the disfigurement as for any discomfort which these little growths occasion.

*Treatment.*—The cyst is to be removed from the *inner surface* of the lid; in the rare cases where it points forwards the incision must be in the skin; they never recur. The tumor generally consists of a very soft pinkish, somewhat gelatinous mass, or of a gruelly fluid, or may be puriform (*see Operations*).

Small yellow dots are sometimes seen on the inner surface of the lids, due to little cheesy collections in the follicles of meibomian glands, and causing irritation by their hardness. They should be picked out with the point of a knife.

Warty formations are not very common on the border of the lid, and are of little consequence excepting in elderly people, when they should be looked upon with suspicion as the possible starting-points of rodent cancer. A small fleshy, yellowish-red, flattened growth is sometimes met with just upon the tarsal border, causing some irritation; it should be pared off.

Small cutaneous horns are occasionally seen on the skin of the eyelids; they should be snipped off.

*Molluscum contagiosum* comes under the notice of the ophthalmic surgeon, because the eyelids are so often its seat. One or more little rounded prominences are seen in the skin, varying from the size of a mustard-seed to a cherry, but usually not larger than a sweet pea; at first hemispherical, afterwards becoming constricted at the base, and always showing a small dimpled orifice at the top, which may be plugged by dried sebaceous matter. The skin is tightly stretched, thinned, and adherent. The larger specimens some-

times inflame, and may then, without due care, be mistaken. Each molluscum must be removed, the white lobulated enlarged sebaceous gland which forms the growth being squeezed out through the incision made by a knife or scissors.

The form of acne of the eyelids called *milium* scarcely needs mention here, since patients do not come to us for it. The same is almost as true of *xanthelasma*, which appears as one or more yellow patches like pieces of washleather in the skin, varying from mere dots to the size of a kidney-bean, quite soft in texture, and only a very little raised. They are commonest near the inner canthus, and unless symmetrical are usually on the left side. They are never seen in young people; their subjects have usually been liable to become often very dark around the eyes when out of health. The patches are due to infiltration of the deeper parts of the skin by groups of cells loaded with yellow fat. The frequency of xanthelasma in the eyelids is, perhaps, related to the normal presence of certain peculiar granular cells, some of which contain pigment, in the skin of these parts.

The *pediculus pubis* (crab louse), if it happens to reach the eyelashes, will flourish there. The lice themselves cling close to the border of the lid, and look like little dirty scabs. The eggs are darkish, and may also be mistaken for bits of dirt. The absence of inflammation and the rather peculiar appearances will lead, in cases of doubt, to the use of a magnifying glass, which will settle the question at once.

*Ulcers on the eyelids* may be malignant, or lupous, or syphilitic, and in the last case the sore may be either a chancre or a tertiary ulcer.

*Rodent cancer* (rodent ulcer, flat epithelial cancer) is by far the commonest form of carcinoma affecting the eyelids, although cases are occasionally seen of which both the clinical and pathological characters are those of ordinary epithelioma. The peculiarities of rodent cancer are, that it is very slow, that ulceration almost keeps pace with the new growth,

and that it does not cause infection of lymphatics. It seldom begins before, generally not until considerably after, middle life, and its course often extends over many years. Beginning as a "pimple" or "wart," it gradually spreads, but some years may elapse before it is as large as a sixpence. When first seen we generally find a shallow ulcer involving the border of the lid, covered by thin scab, bounded by a raised sinuous edge, which is nodular and very hard, but neither inflamed nor tender. Slowly extending both in area and depth, it attacks all tissues alike, finally destroying the eyeball and opening into the nose. In a few very chronic cases the disease remains quite superficial, and cicatrization may occur at some parts of the ulcerated surface. Now and then a considerable nodule of growth forms in the skin before ulceration begins.

The diagnosis is generally quite easy. A long-standing ulcer of the eyelids in an adult is nearly certain to be rodent cancer. *Tertiary syphilitic ulcers* are much less chronic, more inflamed and punched out, and devoid of the very peculiar hard edge of rodent ulcer, and they are very uncommon. *Lupus* seldom occurs so late in life as rodent cancer, presents more inflammation and much less hardness, and is often accompanied by lupus elsewhere on the cutaneous or mucous surfaces. Lupus is seldom difficult to distinguish on the eyelids from tertiary syphilis, the latter being more acute, more dusky, and showing more loss of substance, with none of the little ill-defined soft tubercles seen in lupus.

When *chancres* occur on the eyelid the induration and swelling are always very marked, the surface being abraded and moist, but very little ulcerated; the glands in front of the ear and behind the jaw become much enlarged. The same glands enlarge, either with or without suppuration, in lupus of the lid and in many inflammatory conditions.

*Treatment of rodent cancer.*—Early removal by the knife is of great importance, and probably the more so in propor-

tion to the youth of the patient. Chloride of zinc paste or the actual cautery are necessary in addition to the knife in bad cases. The disease is very apt to return locally. Even in very advanced cases, where complete removal is impossible, the patient may be made much more comfortable, and life probably prolonged by vigorous and repeated treatment.

*Congenital ptosis* is not a very uncommon affection. It is seldom symmetrical, is stated to have been present at birth, and its causation is obscure. It sometimes diminishes markedly in the first few years of life, and this, taken with the fact that we never see it in grown-up persons, make it probable that gradual spontaneous recovery is the rule. It is customary to remove an elliptical piece of skin from the lid for its alleviation, and the result, though often disappointing, is not injurious unless a very large piece be excised.

*Epicanthus* is a rare condition, in which a fold of skin between the inner end of the brow and the side of the nose stretches across and hides the inner canthus. If it does not disappear as the child's nose develops, an operation (removal of a piece of skin from the bridge of the nose) is indicated.

---

## CHAPTER V.

### DISEASES OF THE LACHRYMAL APPARATUS

May be divided into those which affect the secreting apparatus—the lachrymal gland and its ducts; and those in which the drainage arrangements situated at the opposite side of the orbit are at fault—the puncta, canaliculi, lachrymal sac, and nasal duct. In the great majority of cases the fault lies entirely in the drainage system.

(1.) The *lachrymal gland* may be the seat of acute or of chronic inflammation, and in either case an abscess may be the result. In chronic cases the enlarged gland is distinctly felt projecting, and can generally be recognized by its well-defined and lobulated border; but in such cases the enlargement cannot always be distinguished from that caused by a morbid growth in the gland or corresponding part of the orbit. In acute inflammation there are the usual signs, local heat, tenderness, and pain, with swelling which may obscure the boundaries of the gland. In all cases, if the enlargement is great, the eyeball is displaced, and the oculo-palpebral fold of conjunctiva in front of the gland is pushed downwards, so as to project more or less between the lid and the eye. When an abscess forms it may sometimes be opened from the conjunctiva, but more often it points to the skin, through which the incision must then be made (*see Operations*). If the abscess be allowed to break spontaneously through the skin a troublesome fistula may be the result.

A little abscess sometimes forms in one of the separate lobules, forming the anterior part of the gland, the main body of the gland (the "superior lachrymal gland") remaining free. There is limited swelling and tenderness of the deep lid structures at the upper outer angle, not passing back beneath the orbital rim; the yellow head of the abscess may be seen pointing through the conjunctiva, near the oculo-palpebral fold above the tarsal cartilage, a position which serves to distinguish this abscess from a suppurating meibomian cyst. Inflammation of the lachrymal gland, whether acute or chronic, is commoner in children than adults, and, I believe, in women than in men.

Cystic distension of one or more of the gland ducts is now and then seen in the form of a bluish semitransparent swelling (*Dacryops*), just beneath the conjunctiva of the lid at the upper-outer part. Functional diseases of the gland are rare; a few cases of epiphora, in which the symptom is sub-

ject to variations, and where there is no obstruction in the drainage system, are, perhaps, instances of hypersecretion. No change appears to have been noticed in cases of paralysis of the cervical sympathetic nerve.

The flow of tears over the edge of the lid on to the cheek has been called *epiphora* when it is the result of over-action in the gland, the term *stillicidium lachrymarum* being used when the same symptom is caused by obstruction to the out-flow. No useful purpose is served by keeping the two names, and only the former will be used. *Lachrymation* is a convenient term for the increased flow which accompanies superficial inflammation of the eyeball.

(2.) *The drainage system* may be at fault in any part from the puncta to the lower end of the nasal duct.

The slightest change in the position of the lower punctum causes epiphora. In health the punctum is directed backwards against the eye; if it looks upwards or forwards the tears do not all reach it, and some of the secretion will then flow over a lower part of the lid. In paralysis of the facial nerve the patient sometimes comes to us for epiphora; the symptom is caused partly by loss of the compressing and sucking action effected by winking, partly by a slight falling of the lid away from the eye, and a consequent change in the position of the punctum. These patients sometimes notice the "watery eye" before they discover the other symptoms. The various chronic diseases of the border of the lids (ophthalmia tarsi), and also granular disease of the conjunctiva (granular lids), are fertile sources of (1) tumefaction with narrowing, (2) cicatricial stricture, of the puncta and of the canaliculi; and in both cases the puncta are displaced as well as constricted. Narrowing, even to complete obliteration, of the puncta, may occur in children as the result of former

inflammation, of which all traces have long since passed away. Wounds by which the canaliculi are cut across generally cause their obliteration, epiphora being the result.

In all the above cases the epiphora is accompanied by a visible change in the size or position of the punctum, none of the symptoms of inflammation or stricture in the lachrymal sac or nasal duct being present. Simple division of the canaliculus will cure, or at least relieve, the watering of all these cases (*see Operations*), but it is seldom necessary in the epiphora of facial paralysis.

Epiphora not explained by any of the above changes is in most cases caused by stricture of the nasal duct, with or without diseases of the lachrymal sac.

*Primary disease of the sac*, excepting as the result of a morbid growth, is not common; most diseases of the sac are due either to retention of secretion by stricture of the duct below, or, more rarely, to participation of its mucous membrane in some chronic inflammation, which affects the conjunctiva or the Schneiderian membrane.

*Stricture of the nasal duct* is generally caused by chronic thickening of the mucous and submucous tissues lining the canal, but in a large number of cases no cause can be assigned why this change should take place; it is commonest after middle life. In some cases the change evidently forms a part of chronic disease of the neighboring mucous membranes. In another group the stricture is the result of periostitis or of necrosis, and of these changes syphilis (either acquired or inherited), scarlet fever, and smallpox are the commonest causes. Injuries to the nose account for a certain number of cases.

The stricture may be seated at any part of the duct, but the upper end, where there is often a natural narrowing, is the commonest spot. It may be fibrous and firm, or soft and due to thickening of the mucous membrane alone.

Stricture of the nasal duct by preventing the escape of

tears from the lachrymal sac leads to its distension, to chronic thickening of its lining membrane, and increased secretion of mucus. The mucus may be clear or turbid. A point is reached at length when the distension can be seen as a little swelling under the skin at the inner canthus (*mukocele* or *chronic dacryo-cystitis*). This swelling can generally be dispersed by pressure with the finger, the mucus and tears either regurgitating through the canalculus or being forced through the stricture down into the nose. In cases of old standing the mucous membrane is often much thickened, and the swelling cannot then be entirely dispersed by pressure.

A mucocele is always very apt to inflame and suppurate, the result being a *lachrymal abscess*. Most cases of lachrymal abscess, indeed, have been preceded by mucocele. The formation of this abscess gives rise to great pain and tense, brawny, dusky swelling, which extends for a considerable distance around the sac, and is sometimes mistaken for erysipelas. The matter always points a little below the tendo palpebrarum; for this reason, and because the pus often burrows in front of the sac, forming little pouches in the cellular tissue, the abscess should be open through the skin, not by slitting the canalculus.<sup>1</sup> The incision is to be nearly vertical, but curving a little outwards. It is always well to examine for bare bone at the same time. If the abscess be allowed to break a fistula is very likely to form. When the parts have quieted down the former condition of mucocele will be reproduced, and another abscess may form at any time unless free permanent exit be given for the secretion.

*Treatment.*—The object aimed at is the permanent dilatation of the stricture, but whether this can be gained or not a free opening should always be made into the sac from the canalculus, that retained secretion may be often and easily squeezed out. The diligent and long use of astringent lotions

<sup>1</sup> But some surgeons prefer the latter position.

to the conjunctiva is also useful, particularly in soft strictures, some of the lotion reaching the sac duct.

Dilatation by probing (*see Operations*) is the ordinary and best treatment for all strictures, whether there be mucocele or not, the rule being to use the largest probe that will pass readily. The probing is repeated every few days or less often according to the duration of its effect, and often needs to be continued for weeks or months. When, as is common, the stricture is tough, and its dilatation difficult, it often contracts again; and it is then customary to divide the stricture by thrusting a strong-backed, narrow knife down the duct. It must be confessed, however, that in a considerable proportion of cases, whether the stricture be soft or firm, the results of all treatment are very discouraging, and that the benefit obtained is not always worth the pain and inconvenience. In cases where the stricture is quite soft and the obstruction due rather to general thickening of the mucous membrane and over secretion of mucus than to submucous thickening, the occasional passage of a very large probe is useful, or washing out the duct with astringents by means of a specially constructed syringe is sometimes practised. In cases of long standing, where all other treatment has failed and the lachrymal sac is much thickened, its complete obliteration by the actual cautery gives great relief, or extirpation of the lachrymal gland may be practised. For refractory children and for patients who cannot be seen often, a style of silver or lead, passed in exactly the same way as a probe, but worn constantly for many weeks, is sometimes very useful; but it may slip into the sac out of reach unless furnished with a bend or head so large as to be somewhat unsightly. Neither probes nor styles should be used until the inflammatory thickening and tenderness following a lachrymal abscess have subsided.

Suppuration of the lachrymal sac, on one or both sides, sometimes takes place in new-born infants without apparent

cause; if there is much redness the abscess should be opened, but the suppuration is sometimes chronic and will cease under the use of astringent lotions. Some cases of epiphora, with contracted punctum in older children, may be the consequences of this infantile suppuration. Cases in which the sac or duct is obliterated by injury can seldom be relieved.

---

## CHAPTER VI.

### DISEASES OF THE CONJUNCTIVA

May be divided into those which from the outset are general and affect the whole membrane, ocular and palpebral alike, and of which the various forms of contagious ophthalmia are examples; and those which primarily affect either the ocular or the palpebral part alone. *The term "ophthalmia" includes all inflammations of the conjunctiva, and should not be applied to any other diseases.*

#### GENERAL DISEASES.

The conjunctiva, like the urethra, is subject to purulent inflammation, and, like the respiratory mucous membrane, is liable to the muco-purulent, and to the membranous or diphtheritic forms of disease. All cases in which there is yellow discharge are in greater or less degree contagious. The congestion, which forms a part of conjunctivitis, is much influenced by age; the younger the patient the less is the congestion in proportion to the discharge, a fact which is to be borne in mind in examining patients at both ends of the scale.

*Purulent ophthalmia* (*O. neo-natorum*, Gonorrhæal *O.*, Blenorhœa of the conjunctiva) is generally due to contagion from the same disease, or from an acute or chronic discharge from the urethra or vagina, whether gonorrhæal or not. Muco-purulent ophthalmia when quickly passed on from one to another under conditions of health favorable to suppuration (*e. g.*, weakness after acute exanthems) may be intensified into the purulent form. Gonorrhœa has been experimentally produced by inoculation with pus from purulent ophthalmia. Some animals are subject to purulent ophthalmia, but it is said that the discharge from the human disease, and even from gonorrhœa, gives no result on the conjunctiva of rabbits. Like gonorrhœa, purulent ophthalmia may occur more than once, and varies greatly in severity in different persons. The quality of the infecting discharge no doubt has much influence, severe forms being generally caused by discharge from a recent or severe source of infection; but chronic discharge may give rise to a severe attack. The health of the recipient and the previous condition of the eyelids exert an important influence; if the lids are granular, slight causes—for example, trivial blows—sometimes bring on severe purulent ophthalmia.

The disease sets in from twelve to about forty-eight hours after inoculation; in infants the third day after birth is almost invariably given as the date when discharge was first noticed. Itchiness and slight redness of conjunctiva soon pass on to intense congestion with chemosis of conjunctiva, tense inflammatory swelling of the lids, great pain, and discharge. The discharge at first is serous, or like turbid whey, but soon becomes more profuse and uniformly creamy (purulent), and yellow, or even slightly greenish. Dark abrupt ecchymoses are often present.

The lids are always swollen, hot, and red, and in bad cases very tense and dusky. The upper lid hangs down over the lower, and is often so stiff that it cannot be completely everted.

The conjunctiva is succulent and easily bleeds. The disease if untreated declines spontaneously, and the discharge almost ceases in about six weeks, the palpebral conjunctiva being left thick, relaxed, and more or less granular.

Cicatricial changes, identical with, but less severe than, those resulting from chronic granular lids, and analogous to what occurs in stricture of the urethra, sometimes follow; in others a leathery thickening of the ocular conjunctiva is noticed.

There is a great risk to the cornea in this disease, chiefly from strangulation of the vessels, but also from the influence of the discharge. If within the first two or three days the cornea becomes hazy and dull, like the eye of a dead fish, there is great risk that total or extensive sloughing will occur. In milder cases almost transparent ulcers may form near the margin, and, quickly eating into the cornea, sometimes cause perforation. In many of the slighter cases, such as are seen in infants, no corneal damage occurs. Either one or both eyes may be attacked: in adults one eye often escapes; in infants, where the inoculation occurs during birth, both eyes almost always suffer.

*Treatment.*—If only one eye is affected, and the patient old enough to obey orders, the sound eye must be sealed up with pad and bandage covered by collodion, or, much better, with the shield introduced by Dr. Buller, which consists of a piece of macintosh about  $4\frac{1}{2}$  in. square, with a watch glass fastened into a hole in the centre, through which the patient can see; this is fixed by broad pieces of strapping to the nose, forehead, and cheek, its lower-outer angle being left open for ventilation; particular attention is to be paid to the fastening on the nose. All concerned are to be warned as to the risk of contagion and the means of conveyance. The essential curative measures are—(1) frequent removal of the discharge by the free use of water. Every hour, day and night, or in adults every two hours, the discharge is removed with soft

bits of moistened rag or cotton wool, the lids being gently opened, and a stream of water allowed to trickle freely in; or a syringe or irrigation apparatus may be used. In adults, where the swelling is often extreme and very brawny, we may increase the congestion and irritability by interfering oftener than every two hours. (2) The frequent anointing of the lids with a simple ointment. (3) The use of astringent or caustic lotions or drops to stay the formation of pus, and to be used from every hour to every two or three hours, according to the case and the nature and strength of the solution. The lotion may be alum (eight or ten grains to the ounce), or sulphate of zinc and alum, used very freely every hour or two, or corrosive sublimate (one-eighth or one-quarter of a grain), or chloride of zinc (two grains, with just enough dilute hydrochloric acid to make a clear solution), used freely every two or three hours, or nitrate of silver (two grains), four or six times a day. Many surgeons greatly prefer the last to all others. (4) Strong solutions of nitrate of silver, or the mitigated solid nitrate, are of great service in shortening the attack and lessening the risks, and should be used in all severe cases unless specially contraindicated. A ten- or twenty-grain solution is brushed freely over the conjunctiva of the lids everted as well as possible, and freed from discharge. If the mitigated stick is used more care is needed; and to prevent too great an effect, it is to be washed off with water after waiting about fifteen seconds. These strong applications must be made by the surgeon. The pain caused by them is lessened and the beneficial effect increased by free bathing with cold or iced water afterwards. The application is not to be repeated until the discharge, which will be markedly lessened for some hours, has begun to increase again, and is seldom needful or justifiable more than once a day. (5) Local cold by iced water or thin iced compresses; in severe cases to be used almost constantly, in milder cases for frequent periods of half an hour. This plan, but little

adopted in our hospital practice, is very highly spoken of as most efficacious, if efficiently carried out, but if only half done it is to say the least useless. (6) In the early stage, in adults, several leeches to the temple will give relief, or, if the swelling be very intense, we may divide the outer canthus with scissors or knife, and thus both bleed and relax the parts at the same time. Scarification of the palpebral conjunctiva and radial incisions in the ocular conjunctiva are sometimes very useful. (7) Hot fomentations are sometimes better than cold, the heat perhaps acting as a counter-irritant to the conjunctiva by increasing the congestion of the skin and simultaneously relieving its tension.

The following additional precautions are important: Strong nitrate of silver applications are unsafe in the earliest stage, before free discharge has set in, and also in cases where, even later in the disease, there is much hard brawny swelling of the ocular conjunctiva and comparatively little discharge; cases, in fact, approaching the condition known as diphtheritic ophthalmia. In these either very cold or very hot applications, leeches, cleanliness, and weak lotions, should be chiefly relied upon. Purulent ophthalmia is generally worse in adults than in infants. The ice and leeching treatment are seldom advisable for infants. It is of extreme importance to begin treatment very early, for the cornea is often irreparably damaged within two or three days. The patients, if adults, are often in feeble health, and need supporting treatment. Ulceration of the cornea does not contraindicate the use of strong nitrate of silver if the discharge is abundant. Treatment must be continued so long as there is any discharge or the conjunctiva of the lids remains fleshy, for a relapse of purulent discharge often takes place if remedies are discontinued too soon.

*Muco-purulent ophthalmia.*—The commonest and best characterized of the acute ophthalmiae is the so-called *catar-*

*rhal ophthalmia.* The name is a bad one, for neither does the disease form part of a general catarrh of the respiratory tract, nor does it show the tendency to relapse so characteristic of catarrh, nor does it seem to be caused by cold. This ophthalmia attains its height very quickly, almost always attacks both eyes, and spontaneous recovery takes place in about a fortnight. There is great congestion, much gritty pain, which often prevents sleep, spasm of the lids, free muco-purulent discharge, and, in many cases, ecchymotic or thrombotic patches in the conjunctiva. The lids are somewhat swollen and red, but never tense, and the cornea seldom suffers.

This disease is very contagious, far more so than purulent ophthalmia, for which it is now and then mistaken.

It varies much in severity, even in different members of the same household who catch it almost at the same time, but attacks all ages indifferently. It is, I believe, commonest in warm weather, or perhaps at the change from cold to warm. It is rare to find that the patient has suffered from the disease before. Any mild astringent lotion will cut it short.

Troublesome *ophthalmia, with muco-purulent discharge,* is common in children *after exanthemata*, especially measles. It runs a far less definite course than the preceding disease, shows but little tendency to spontaneous cure, and is very often complicated with phlyctenular ulcers of the cornea and sycosis and excoriations of the eyelids; the patients are frequently strumous. The discharge is seldom so abundant as in the disease just considered. The treatment is often troublesome, and many changes have to be tried; weak astringents or weak alkaline lotions of soda or borax, with the use of the yellow ointment, both to the skin and conjunctiva; sometimes calomel dusted into the eye or weak nitrate of silver lotions will be the best local means; atropine often increases the irritation. Of course careful attention to health

is necessary. The patients should not be confined to the house, but, with a large shade over both eyes, should take plenty of exercise in fine weather. The eyes should not be bandaged.

Some forms of acute conjunctivitis, with little or no discharge, are seen both in children and adults, which do not conform to the above types, and are of comparatively slight importance. Many such appear to depend on changes of weather or exposure to cold, and are complicated with phlyctenulae. A few are distinctly rheumatic. The conjunctiva is involved more or less in herpes zoster of the ophthalmic division of the fifth nerve in erysipelas of the face, and in the early stage of measles. Slight degrees of chronic conjunctivitis are set up by many continuous local irritants, dust, smoke, cold wind, etc., and by the strain attending the use of the eyes without glasses in cases of hypermetropia. Mention must be made of the not very common cases in children, where an ophthalmia appears to form part of an impetiginous or herpetic eruption on the face, with which it is simultaneous. These differ from the ordinary instances in which the lids, cheek, and lining membrane of the nose are irritated into an eruption by tears and discharge from a pre-existing conjunctivitis.

Muco-purulent ophthalmia of any kind, becomes a very important affair if it breaks out in schools or armies, etc., where granular disease of the eyelids is prevalent (see p. 74).

*Membranous and diphtheritic ophthalmia.*—In a few cases of ophthalmia, either purulent or muco-purulent, the discharge adheres to the conjunctiva in the form of a membrane (*membranous or croupous ophthalmia*). Still more rarely, in addition to adherent membrane on the surface, the whole depth of the thickened conjunctiva is stiffened by solid exudation, which much impairs the mobility both of the lids and eyeball, and by compressing the vessels prevents the forma-

tion of free discharge, and places the nutrition of the cornea in great peril. It is to the latter cases that the term "diphtheritic" is limited by most authors; but we find many connecting links between the two types above defined, and between each of them and the ordinary purulent and mucopurulent cases.

It is of much consequence in practice, both for prognosis and treatment, to recognize the presence of membranous discharge and of solid infiltration in any case of ophthalmia; the liability to severe corneal damage being much increased by both these conditions, and especially by the latter. When membrane is present, it may cover the whole inside of the lids, or it may occur in separate or in confluent patches; it often begins at the border of the lid, and is seldom found on the ocular conjunctiva. It can be peeled off, and the conjunctiva beneath bleeds freely, unless infiltrated and solid; in the latter case the membrane is more adherent, and the conjunctiva is of a palish color, and scarcely bleeds when exposed. The firmer the membrane, or the greater the solid infiltration, the less is there of purulent discharge, though the natural tendency in most cases is for the solid products, whether membrane or deep infiltration, to pass after some days into a stage of liquefaction, with free purulent secretion. In rare cases the membrane forms and re-forms for months. As regards cause, (1) very rarely the process creeps up to the conjunctiva from the nose in cases of primary diphtheria, or it may be caused by inoculation of the conjunctiva with membrane; whilst in a few the ophthalmia forms the first symptom of general diphtheria or of masked or anomalous scarlet fever. (2) Much more commonly it is part of a diphtheritic type of inflammation following some acute illness. (3) It may be caused by the over-use of caustics in ordinary purulent ophthalmia (p. 70). (4) It may be due to contagion, either from a similar case or from a purulent ophthalmia, or a gonorrhœa, the membranous or diphtheritic

type depending on some peculiarity in the health or tissues of the recipient. Membranous and diphtheritic ophthalmia are seen most often in children from two to eight years old, sometimes in young infants, and less commonly in adults. The worst cases are much commoner in North Germany than in other parts of Europe.

In treatment the cardinal point is not to use nitrate of silver in any form when there is much solid infiltration of the conjunctiva and but scanty discharge. The agents to be relied upon are (1) either ice or hot fomentations; ice, if it can be used continuously and well; fomentations, to encourage liquid exudations and determination to the skin if the cold treatment cannot be carried out, or fails to make any impression on the case; (2) leeches, if the patient's state will bear them; (3) great cleanliness. The presence of membrane is no bar to the use of caustics, provided that the conjunctiva is succulent, red, and bleeds easily.

The use of atropine sometimes gives rise to a peculiar irritation and inflammation of the conjunctiva and skin of the lids—*atropine irritation*. The conjunctiva is reddened, and on the lids it becomes thickened, and even granular. The skin is reddened, somewhat shining, though lax, and whilst not losing its wrinkles, it becomes glazed and slightly excoriated. This effect of atropine is commonest in old people. Some persons are very susceptible and cannot bear even a drop or two without suffering in some degree. Daturine is to be used instead of atropine, unless it be safe to disuse all mydratics for a few days. An ointment containing some lead and zinc should be applied to the lids, and an astringent zinc lotion to the conjunctiva; in other cases glycerine to the skin is better than anything, and sometimes a bread poultice gives most relief.

*Granular ophthalmia* (trachoma) is a very important malady, characterized by slowly progressive changes in the

conjunctiva of the eyelids, during which it becomes thickened, vascular, and roughened by firm elevations, instead of being pale, thin, and smooth. The change usually begins in the follicular structures of the conjunctiva of the lower lid, extending to the papillæ and the submucous tissue of both lids at a later period, and giving rise to the growth of much organized new tissue in the deep parts of the conjunctiva. This tissue is afterwards partly absorbed and partly converted into dense tendinous scar tissue, which by very slow shrinking often gives rise to much trouble. It is important to remember that the conjunctiva in this disease does not ulcerate, and that the prominences are not "granulations" in the pathological sense.

The disease is at first shown by the presence, on the lower lid, of a number of rounded, pale, semitransparent bodies like little grains of boiled sago, or sometimes looking like vesicles; these are the so-called "vesicular," or sago-grain, or "follicular" granulations (Fig. 10). Many, if not all of them

Fig. 10.



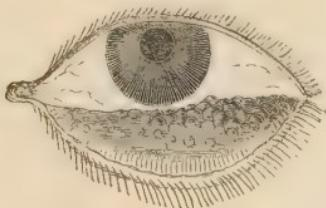

Granular lower lid (after Eble).

are lymphatic follicles. They are, to a certain but varying degree, normal structures, and are seen in greater or less numbers, especially on the lower lids, in many young persons with slight ophthalmia who never afterwards suffer from true granular lids. Such mild cases in which no parts deeper than the follicles and papillæ are affected, and in which recovery takes place without cicatricial changes, are by some distinguished authors placed, under the name of *conjunctivi-*

*tis follicularis*, in a separate category from the granular disease. The latter disease is held on this hypothesis to depend on a different morbid process, the growths or "granulations" bearing no relation to lymph follicles. But the frequent coincidence of both the changes in the same case, the fact that both admittedly occur under the same general conditions, and that in a given case the distinctions between "follicles" and "granulations" often cannot be made until it is known whether or not cicatricial changes will occur, certainly much lessen the clinical value of what may, or may not, turn out to be a real pathological difference.

Granular disease is important chiefly because it greatly increases the susceptibility of the conjunctiva to take on acute inflammation and to produce contagious discharge, makes it less amenable to treatment, and very liable to relapses of ophthalmia for many years. Indeed, so vulnerable is the conjunctiva in this state that it is rare in ordinary practice to see granular lids of long standing without the history of an acute ophthalmia at some previous time, though many such may be seen in crowded schools, etc.

Chronic granular disease is the result (1) of prolonged overcrowding, or rather of long residence in badly ventilated and damp rooms, and hence it is seen in the greatest perfection in workhouse schools, reformatories, jails, and barracks; (2) a generally low state of health, no doubt, increases the susceptibility to it; (3) it is, *cæteris paribus*, commonest and most quickly produced in children; (4) certain races are peculiarly likely to suffer, *e. g.*, the Irish, the Jews, and some other Eastern races, and some of the German and French races. The Irish and Jews carry it with them all over the world, and transmit the liability to their descendants wherever they live. Negroes in America are said to be almost exempt; (5) damp and low-lying climates are more productive of it than others, and possibly what are now race tendencies may be the expression of climatal conditions acting on

the same race through many generations. When accompanied by discharge the disease is contagious, but not otherwise. It is generally held that the discharge from a case of trachoma is specific, *i. e.*, that it will give rise by contagion, not only to acute ophthalmia, but to the true granular disease. Owing to numerous fallacies this point is a very difficult one to decide.

Those who practise in the army, especially in India or Malta, or who have charge of such institutions as pauper schools, will find that in practise the causes of the chronic granular state are inextricably mixed up with all kinds of facilities for contagion, and that it will be necessary to fight against two enemies—the causes of spontaneous granular disease, and the sources of contagious discharge. The former is to be combated by improved hygienic conditions, especially by free ventilation, dry air, abundant open-air exercise, and improving the general vigor. The sources of contagion are endless, especially since, as has been stated, granular patients are liable to many relapses of muco-purulent discharge from almost any slight irritation. Frequent inspection of all the eyes, and rigid separation of all who show any discharge or are known as especially subject to relapses; such arrangements for washing as will prevent the use in common of the towels and water; and extreme care against the introduction of contagious cases from without, are the chief preventive measures. Extra precautions will be needed in time of war or famine, or when measles or scarlet fever are prevalent, or while marching in hot, sandy, or windy districts.

The *curative treatment* when discharge is present does not differ from that of the acute ophthalmiae already given. The use of strong astringents (solid sulphate of copper) or caustics (nitrate of silver in strong solutions, or in the mitigated solid pencil), however, is generally needed in order to make much impression on the granular state of the lids. The lids, being thoroughly everted, are touched with one or other applica-

tion, and this is repeated daily, or three times a week or less often, according to experience. Some practise is required before we can decide on the needful frequency for each case. By careful treatment on this principle most patients may be kept comfortably free from active symptoms, many relapses prevented, the duration of the disease shortened, and the risks of secondary damage to the cornea greatly lessened. Do what we will, however, granular disease when well formed is most tedious, and fastens many risks and disabilities on the patient for years to come.

For routine treatment on a large scale nothing is so effectual as nitrate of silver, either a ten- or twenty-grain solution, or the mitigated solid point. But silver has the disadvantage of sometimes permanently staining the conjunctiva after long use, and in very chronic cases I think either sulphate of copper or lapis divinus is to be preferred, especially as the patient may often be taught to evert his own lids and use it himself. The solid mitigated nitrate of silver needs washing off with water at first (p. 69), but in old cases it is often better not to do so.

*Results of granular disease.*—The friction of the granulations on the upper lid (*a*, Fig. 11), especially in cases of

Fig. 11.

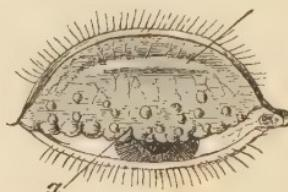

Granular upper lid, with scarring.

long standing where some scarring is present (*b*), often causes haziness of the cornea partly from ulceration, but mainly by the growth of a layer of new and very vascular tissue just beneath the epithelium (*pannus*) (Fig. 12). In later periods

the conjunctiva and deeper tissues are shortened and puckered by the scar following absorption of the "granulations;"

Fig. 12.



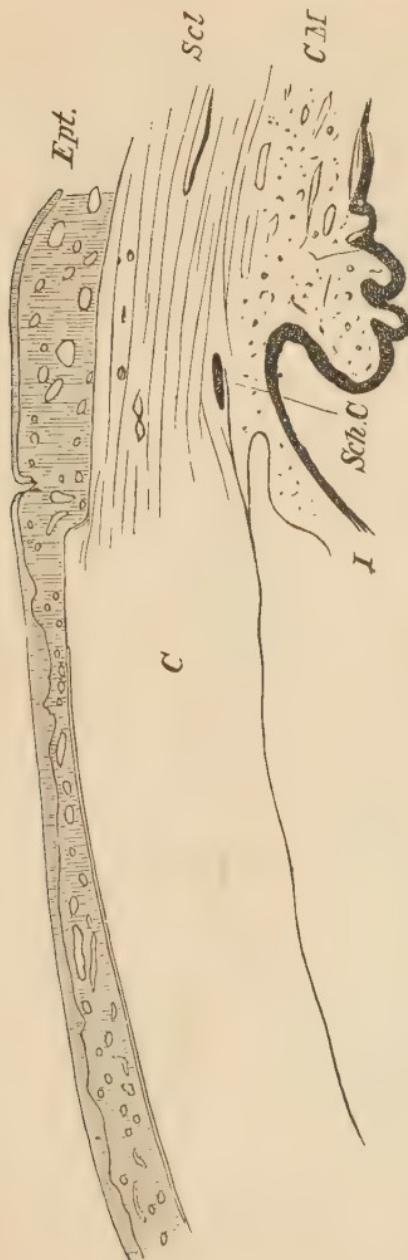

Section showing layer of new and vascular tissue (*pannus*) between epithelium (*Ept.*) and cornea (*C*). *Scl.* sclerotic;  
*C. M.* ciliary muscle; *Sch. C.* Schlemm's canal; *I.* iris.

this leads to distortion of the border of the lid and to misdirection of the eyelashes, so that some or all of them turn more or less inwards and rub against the cornea—*distichiasis*, *trichiasis*, *entropion*; and these are often combined with pannus. Pannus begins beneath the upper lid, its vessels are superficial and continuous with those of the conjunctiva, and are distributed in relation to the parts covered by the lid, not in reference to the structure of the cornea (Fig. 13). The proper corneal tissue suffers but little except where ulceration occurs, but when the vascularity is extreme the cornea may soften and bulge even without ulcerating.

Fig. 13.



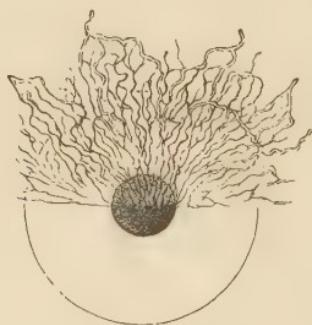

Pannus affecting upper half of cornea.

Pannus disappears when the granular lid or the displacement of lashes is cured. Very severe and universal pannus is sometimes best treated by artificial inoculation with purulent ophthalmia, the inflammation being followed by obliteration of vessels and clearing of the cornea; but this treatment needs great judgment and caution. Removal of a zone of conjunctiva and subconjunctival tissue (syndectomy, peritomy) from around the cornea is free from risk and sometimes very beneficial in old cases which, though severe, are not bad enough for inoculation. In old cases of granular disease, even where no complications have arisen, the upper lids often

droop from extension and relaxation of the thickened conjunctiva, the patient acquiring a heavy sleepy look.

For the cure of the displaced lashes and incurved eyelid we may (1) simply advise repeated epilation with forceps, (2) extirpate all the lashes by cutting out the follicles with a narrow strip of the marginal tissues of the lid (*see Operations*), or (3) by various operations we may attempt to restore the parts to their proper positions. Many of the numerous operations for restoring the lashes to their normal direction fail to give permanent relief for various reasons, but especially because the contraction of the scar continues, and the original state of things is sooner or later reproduced.

---

## CHAPTER VII.

### DISEASES OF THE CORNEA.

#### *Ulcers and non-specific inflammatory diseases.*

INFLAMMATION of the cornea may be circumscribed or diffuse, and may implicate either the proper corneal tissue or the epithelium on one or other of its surfaces. It may be a local process leading to formation of pus, or to ulceration ; or the expression of a constitutional disease, such as inherited syphilis ; or it may form part, and perhaps only a minor part, of disease involving also the deeper parts of the eyeball, the iris (kerato-iritis), or ciliary body (cyclokeratitis), for example.

The different varieties of corneal ulceration and suppurative inflammation are among the commonest, and practically

most important, of eye diseases. The fact that the cornea, although a fibrous structure, is further removed from the bloodvessels than almost any other tissue, places its nutrition in particular danger in all diseased states when the circulation is feeble or the nutritive quality of the blood below par; lastly, the surface of the cornea is so delicate, and the importance of its perfect transparency so great, that slight injuries and external irritations are of more moment here than in other parts of the body.

When inflamed the cornea always loses its transparency. If only the anterior epithelium is involved, the surface loses its polish and looks like clear glass which has been breathed upon—"steamy," or finely pitted, and this loss of polish is seen in many states of disease.

Thickening of the epithelium, and still more, exudation into the corneal tissue, gives a white or grayish or yellowish tint to the part. If the corneal tissue is opalescent, while the surface is at the same time "steamy," the term "ground glass" gives a good idea of the appearance, though to make the simile correct the glass ought to be milky throughout as well as ground on the surface. Rapid suppurative inflammation is preceded by a stage of diffused opalescence, and the latter change is therefore a very dangerous sign in such diseases as purulent ophthalmia, or severe burns, or paralysis of the fifth nerve.

Before describing the most important types of corneal ulcer, it is convenient to mention the principal symptoms and appearances attendant on ulceration of the cornea in general. An ulcer of the cornea is preceded by a stage of infiltration, and the inflamed spot is generally a little raised. After the centre of the spot has broken down into an ulcer, some infiltration remains at its base and edges, the quantity and color of which help us to judge of the probable course of the disease. When the ulcer heals it leaves a hazy or opaque spot (*leucoma* if dense, *nebula* if faint), which is slight and

often disappears entirely if superficial, but will be in part permanent if resulting from a deep ulcer. These opacities are likely to clear, *cæteris paribus*, in proportion to the youth of the patient. Time also is a very important element, nebulae often continuing to clear solely for years. Lastly, local stimulation aids in the removal of the opacities, one of the best applications being the ointment of yellow oxide of mercury. Some ulcers have scarcely any infiltration, and these for the most part heal slowly and with permanent loss of substance. Such permanent loss of substance, whether with or without opacity, is shown by the presence of a facet or flattened spot on the cornea at the seat of the former ulcer. Such facets, even though quite clear, will if they are placed opposite to the pupil, interfere with sight more than a nebula which occupies the same position, but is unattended by alteration of the curvature of the cornea. It is obvious that corneal opacities must be most serious when placed over the pupil.

The chief *symptoms* of corneal ulcerations are (1) *Photophobia*, or at least spasm of the orbicularis, blepharospasm (for it is not always clear whether the centripetal irritation which leads to the closure of the lids, starts from the retina or from the branches of the fifth nerve in the cornea and conjunctiva); (2) *Congestion*; (3) *Pain*. All three symptoms vary extremely in degree in different cases. As a broad rule, subject to many exceptions, we may say that intolerance of light is stronger in children than in adults, greater in cases of superficial than of deep ulceration, more intense in persons who are strumous and irritable than in those whose tissues are healthy and tone good. Photophobia should always lead to a careful inspection of the cornea, and we shall then sometimes be surprised to find how slight a change gives rise to this symptom in its severest form. The degree of congestion differs according to the seat and cause of the ulcer and with the patient's age, being usually greatest in

adults. The vessels implicated are very much the same, so far as external examination goes, as in iritis, viz., the small branches beneath the conjunctiva in the ciliary region, the *ciliary zone* (p. 22), but in many cases there is congestion of the conjunctival vessels as well. In some forms of marginal ulcer, only the vessels which feed the diseased part show any material change. Great pain often attends the earlier stages of corneal abscess and is common in many acute ulcers; as a symptom, it of course always needs careful attention; it is generally relieved by the same local measures as are best for the disease itself.

#### TYPES OF CORNEAL ULCERATION.

(1.) One of the simplest forms is the *small central ulcer* often seen in young children. A little grayish-white spot is seen at or near the centre of the cornea, at first elevated and bluntly conical, afterwards showing a minute shallow crater; the congestion and photophobia varying, but often slight. The ulcer is usually single, but is apt to recur in the same or the other eye. The infiltration in many of these cases extends quite into the corneal tissue, and the residual opacity often remains for a long time if not permanently. The patients are almost always badly fed little children. In most cases the ulcer quickly heals, but now and then the infiltration passes into an abscess or a spreading suppurating ulcer.

(2.) In other cases, less common than the above, one or more central ulcers occur and pass through a much more chronic course, and though attended with little infiltration, lead to loss of tissue, so that when the healing process is finished a shallow depression or a flat facet is left with perhaps scarcely any loss of transparency. They occur in older children, and some of the best examples are seen in anaemic or in strumous patients, with granular lids.

(3.) *Phlyctenular ophthalmia* and *phlyctenular ulcers* of cornea (phlyctenulae, herpes corneæ, pustular ophthalmia, marginal keratitis). The formation of little papules or pustules in or near the corneal margin is exceedingly common, either as an independent event or as a complication of some already existing ophthalmia. Although there are many varieties and degrees of phlyctenular inflammation in respect alike to the seat, the extent, and the course of the disease, the following features are common to all. They show great tendency to recur during several years; they are seldom seen in very young children, and comparatively seldom after middle life; they occur so often in strumous subjects that we are justified in strongly suspecting serofulous tendencies in all who suffer much from them; ophthalmia tarsi is often seen in the same patients; the first attack of phlyctenular disease often follows closely after an acute exanthem, and especially after measles; they are much under the influence of climate.

A little elevated spot, commonly about the size of a small mustard seed, is seen either on the white of the eye near the cornea, or upon, or just within, the corneal border. It is preceded and accompanied by localized congestion. Its apex is sometimes as yellow as the head of an acne pustule, but more commonly it is abraded, flat, and whitish. Pustules at a little distance from the cornea, although generally larger than those seated on the corneal border, occasion less photophobia, and are more easily cured. Pustules at the corneal border, though often very small, commonly give rise to troublesome and sometimes to very severe photophobia; they are troublesome in proportion rather to their number than their size; if very numerous they run together and form an elevated ring around the cornea, and their cure is then often most tedious.

A pustule is always liable, even when it has begun on the conjunctiva, to extend as a superficial ulcer on to the cornea, though it never extends in the opposite direction over the

sclerotic. Such a *phlyctenular ulcer*, if it does not stop near the corneal border, will make, in an almost radial direction, for the centre, carrying with it a leash of vessels which lie upon the track of opacity left in the wake of the ulcer (Fig. 14). Finally, the ulceration stops, the vessels dwindle

Fig. 14.



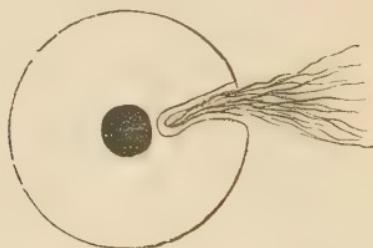

and disappear, and the path of opacity clears up more or less. The term "recurrent vascular ulcer" is given by some to these ulcers when they are solitary; they are often, however, multiple as well as recurrent, and the cornea may then finally show a thin and irregular network of superficial vessels on a patchy, uneven, hazy surface, the so-called "*phlyctenular pannus*."

A well-defined variety of phlyctenular inflammation, aptly called *marginal keratitis*, is shown in slight degrees in the form of a slight granular-looking swelling all around the edge of the cornea. Vessels soon form, and if the process continues the cornea is encroached on by a densely vascular superficially ulcerated, and yet somewhat thickened zone. In slight degrees this marginal abrasion and thickening is common enough; severe cases are rare and very serious, leading finally to implication of perhaps the greater part of the cornea. It often begins crescentically above and below, as in Fig. 20.

In another variety a single pustule at the border of the cornea ulcerates deeply, becomes surrounded by swollen

infiltrated tissue, and may perforate; such cases are seen in weakly women and strumous children.

In very rare cases, what appears to be an ordinary conjunctival pustule persists, grows deeply, and may even perforate the sclerotic in the form of an ulcer; or it may infiltrate the sclerotic and the ciliary body beneath, forming a soft, semi-suppurating tumor, whence the inflammation is likely to spread to the vitreous and destroy the eye. Stopping short of these extreme results, such a case forms one type of episcleritis.

The corneal changes produced by the friction of granular lids have been considered under that subject. The pannus of granular lids can usually be distinguished from the phlyctenular pannus already mentioned as sometimes following repeated vascular ulcers, by the greater uniformity and closeness of its vessels, and by its being worst under the upper lid (Fig. 13). Any doubt is settled by evertting the lid. But it must be borne in mind that ulceration of the cornea often occurs as a complication of trachomatous pannus (p. 78).

(4.) A troublesome and dangerous form of disease, seen for the most part in the senile period of life, is the *serpiginous ulcer*. It is often comparatively chronic. There is much congestion, and often much pain and photophobia. With these symptoms we find either a marginal trough or ditch-like ulcer, with crescentic borders, or a more central ulcer with nearly circular outline, and varying amount of infiltration of its walls. If the ulcer has lasted some little time one of its borders, the outer, if the ulcer be marginal, will be partly healed and bevelled off, the floor of the ulcer sloping downwards to its inner boundary, which will be sharply cut, or even over-hanging.

Slight cases of this kind, taken early, generally give little trouble, especially if the infiltration is but slight. But such an ulcer, if neglected, is very likely to increase in all dimensions, to become complicated with iritis and hypopyon, and

to lead to perforation of the cornea ; or to spread slowly over the whole cornea, leaving a densely opaque scar in its wake. In either event the eye is much damaged, if not destroyed.

(5.) *Abscess of the cornea* and *acute suppurating ulceration* are common diseases. Abscess may occur at any age, but the greater number of cases are seen in elderly or senile people, and abrasion or some slight injury by a foreign body is not an uncommon cause, especially if near the centre of the cornea. The little gray central ulcers of young children (p. 84) occasionally go on to abscess. It will very often be noticed that the subjects of this form of disease, as well as of the serpiginous ulceration just described, are either senile or under-fed, or if vigorous and full-blooded that they show signs of being damaged by drink. Abscess of the cornea is attended by great pain and congestion, and the case often comes under care pretty early, though often not till the cornea has given way, either in front of or behind the little collection. The spot itself is small, but the whole cornea often becomes more or less hazy, and the purulent infiltration may at a later period spread and involve almost its whole substance.

*Hypopyon* signifies a collection of pus or puro-lymph at the lowest part of the anterior chamber; its upper boundary

Fig. 15.

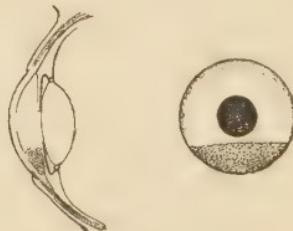

Hypopyon, seen from the front, and in section, to show that the pus is behind the cornea.

is usually but not always level (Fig. 15). It may occur with any rapid form of ulcer, accompanied by purulent infil-

tration of the surrounding cornea, whether the ulceration be deep or not, or with corneal abscess, and with any corneal ulcer, chronic or acute, in which iritis supervenes. The pus is derived either from an abscess breaking through the posterior surface of the cornea, or from suppurative action in the layer of epithelium covering Descemet's membrane, or from the surface of the iris, for it is often observed that when the iris inflames in connection with corneal ulceration the iritis is of the same (suppurative) type as the corneal disease. It is to be noted, lastly, that simple iritis now and then gives rise to hypopyon (*see Rheumatic Iritis*).

Fig. 16.



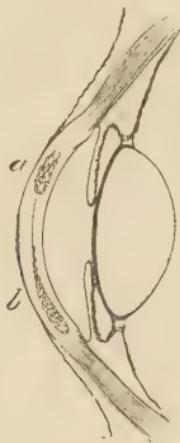

Onyx.

In many cases of severe suppuration (*a*, Fig. 16) the pus sinks down between the lamellæ of the cornea (*b*). To this condition the term *onyx* is applied, and should be limited, though it is sometimes used in other senses; the word is not of much use, and may very well be discarded. It is not always easy to say whether the pus is in the anterior chamber (hypopyon) or in the cornea just in front of the same part (onyx), especially as both conditions are often present together. Hypopyon, when liquid, will change its position

if the patient lies down, but as it is more often gelatinous or fibrinous, this test loses much of its value. Oblique illumination will sometimes show the cornea clear in front of an hypopyon. The diameter of the anterior chamber being a little greater than the apparent diameter of the clear cornea, a very small hypopyon is almost hidden behind the overlapping edge of the sclerotic, and may escape detection.

### *Treatment of ulcers of the cornea.*

The general principles of local treatment applicable in various degrees to the different types of ulceration are :—

(1.) To secure rest by bandaging the eye or shading both eyes, and thus to minimize the movement of the lids over the ulcerated surface; and to soothe local pain by atropine. (2.) To relieve the tension of the ulcerated surface, and so favor healing. Atropine is believed to owe part at least of its good effect in ulcers of the cornea to its asserted power of lessening the tension of the eye. In severer cases this aid is more definitely gained by operative means, which at the same time evacuate an abscess if present. (3.) In suppurating cases, to induce granulation instead of suppuration, and absorption of pus already effused. Hot fomentations to the eyelid, often repeated, attain this end better than anything else in a large number of cases. (4.) Stimulation of the surface of the ulcer when it has begun to heal, especially if it is indolent, gives most excellent results. The best stimulants are calomel, yellow oxide of mercury, and nitrate of silver. (5.) Counter-irritation by a seton in the temple is of very great use in some chronic irritable ulcers. (6.) When ulcers are caused by granular lids the treatment of the granular disease is more important than that of the ulceration, unless the latter be of a threatening character.

The choice of one or the other of the above plans of local treatment is easy enough in a large proportion of cases; in

others a good deal of judgment is needed; while in a certain number it is impossible to say with any certainty what will be found most beneficial.

Ulcers of the cornea are so often a sign of bad health that we ought never to neglect such means as may be called for to improve the general condition.

Treating the matter clinically we shall find that the plan of local stimulation is most suitable for a large majority of the cases as they first come under notice, including phlyctenular cases, chronic superficial ulcers of various kinds, and even for many recent ulcers if not threatening suppuration. As a general rule, it is not applicable when there is much photophobia, but some well-marked exceptions to this rule are found, especially in old-standing cases. The most convenient remedy is the ointment of amorphous yellow oxide of mercury, in the proportion of from 1 to 3 grains to the drachm, and of this a piece about as large as a hemp-seed is to be put inside the eyelids once a day. If smarting continues more than about half an hour, or if the eye becomes distinctly more irritable after a few days' use, the ointment must be weakened or discontinued. Calomel flicked into the eye daily or less often is also an admirable remedy in the same cases. Nitrate of silver in the form of solid mitigated stick is useful if carefully applied to large conjunctival pustules, and occasionally to indolent corneal ulcers; its use, however, needs some practice, and it is seldom really necessary. Solutions of from 5 to 10 grains to the ounce are used by some surgeons instead of the yellow ointment, but require more skill and judgment. This remedy is particularly useful in old vascular ulcers and when there is sticky discharge.

Local stimulation combined with the soothing treatment by atropine gives good results in some cases where there is much photophobia and yet only superficial change. When in doubt it is best to depend for a few days on atropine, used often enough to cause wide dilatation of the pupil.

Severe photophobia, in young children especially, is sometimes beneficially treated by a free division of the outer canthus, by which the spasm is rendered impossible for a time, and remedies can be more efficiently used. In all cases of corneal disease attended with intolerance of light the patient is to wear a large shade over both eyes; a little patch over one eye does not relieve photophobia. Many a child is kept within doors to the injury of its health who, if supplied with a suitable shade, would go out daily without the least detriment to its eyes.

In chronic and relapsing cases, with photophobia and irritability, where other methods have had a fair trial, a seton in the temple generally gives the best results, and this whether there is much congestion of the eye or not. A double thread of thick silk is used, and at least three-quarters of an inch of skin included between the punctures, which are placed among the hair or behind the ear, so that the resulting scar may be hidden; it is to be moved daily, and if acting badly may be dressed with savin ointment. The seton should be worn at least six weeks. Severe inflammation, and even abscess, is sometimes set up within a few days of the insertion of the thread, and in very rare cases severe bleeding has occurred some days after, from ulceration of the coats of an arterial branch. To avoid wounding the artery in inserting the seton in the temple, the skin is to be held well away from the head.

Very severe recent phlyctenular cases are often very difficult to influence, and remain practically "blind" with spasm of the lids for weeks. There is seldom any great risk, provided that we thoroughly examine the cornea at intervals of a few days, and they generally in the end make a very good recovery. Calomel dusted on the cornea sometimes helps more than any other local measure, and change of air, especially to the seaside, frequently effects a more rapid cure than any plan.

Cases for which the stimulating treatment is suitable seldom need the eye to be bandaged, though, as mentioned, they often need a shade.

The remaining methods of treatment—protective bandaging, atropine, hot fomentations, and operative measures—are reserved for the more serious forms of ulceration, the serpiginous ulcer, acute suppurating ulcers, and abscess, and generally for all ulcers where hypopyon is either present or threatened, or where an ulcer is deep and threatens to perforate. The compress used for this purpose consists of a pad of cotton-wool and a single turn of bandage, tied at the back of the head. A piece of linen rag, or of lint, may be placed between the skin and the cotton-wool. Such a compress is most grateful in the irritation caused by a corneal abrasion or after a foreign body has been removed, a drop or two of atropine being used if there be much congestion or threatened iritis.

In these severe cases atropine is to be used regularly three or four times a day, on the ground that iritis, if not present, is very likely to occur; it also acts beneficially in soothing pain, and, perhaps, in diminishing congestion. Hot fomentations are used in the same cases. I generally direct that the compress be removed every two hours, or, sometimes, every hour, and the lids fomented for fifteen or twenty minutes with a belladonna lotion (one drachm of extract to the pint) made as hot as can be borne. Provided that atropine is used, there is no actual need for the belladonna; hot water or poppy-head fomentation is as good. But it is a good routine to employ the belladonna, for the atropine is not always used properly. A large number of cases of acute suppurating ulcer, and of serpiginous ulcer, and of abscess, will make quick recovery under this treatment, combined with the administration of bark and ammonia, and ether, or quinine. Even a considerable hypopyon will often be quickly absorbed.

But in some the ulceration increases, or the hypopyon, if present, enlarges. The hypopyon in such a case is to be evacuated by an incision close to the margin of the cornea. Many surgeons prefer at the same time to make an iridectomy, but the real effect of removing a piece of the iris on the progress of the inflammation is doubtful. I incline to think that a paracentesis with a broad needle, repeated if the hypopyon re-form in a few days, is all that is needed. Another method is to evacuate the aqueous by cutting across the whole width of the ulcer, and by opening the wound daily with a probe to keep the cornea flaccid until healing is well-established; this method was intended by its author (Saemisch), especially for the serpiginous ulcers. In corneal abscess a similar incision is often made across the inflamed spot into the anterior chamber.

In all these operations the hypopyon, if present, will escape through the incision, and after all of them the anterior chamber will leak for a time, the length of which varies partly with the size of the incision. Very probably iridectomy is often so beneficial because the incision which is necessary does not close so soon as a mere puncture; I have several times seen the best results from a wound made with a keratome, as for iridectomy, but without the removal of any iris. When an ulcer is just about to perforate, as shown by protrusion of its thin transparent floor, puncture with a needle through the spot will aid the healing.

Very good results are seen from the use of cold evaporating lotions in some cases, chiefly, I think, in irritable superficial ulcers, with much congestion and spasm of lids.

*Conical cornea.*—In this condition the central part of the cornea very slowly bulges forwards, forming a bluntly conical curve. The focal length of the affected part of the cornea is thereby shortened, so that the eye becomes myopic, not by increase of its length but by increase of the refractive power of one of its media. The curvature, however, is seldom

uniform, and hence irregular astigmatism generally complicates the myopia.

The disease, which is rare, occurs chiefly in young adults, especially women, and is generally dated from some illness or failure of general health; and it appears to be due to defective nutrition of that part of the cornea which is furthest from the bloodvessels. In advanced cases the protrusion of the cornea is very evident, whether viewed from the front or from the side, but slight degrees are less easily distinguished from ordinary myopic astigmatism. In high degrees the apex of the cone may become nebulous. The disease may progress to a high degree, or stop before great damage has been done. Concave glasses alone are of little use, but in combination with a narrow slit or small central hole, in a screen by which the peripheral rays are cut off, benefit may be gained in the slighter cases. In advanced cases operation is needed (*see Operations*).

---

## CHAPTER VIII.

### DIFFUSE KERATITIS.

*Syphilitic keratitis (interstitial, parenchymatous, or strumous keratitis).*

In this disease the cornea throughout its whole structure undergoes a chronic inflammation, showing no tendency either to the formation of pus or to ulceration, the inflammatory products being, after several months, slowly absorbed either wholly or in great part, and the transparency of the cornea restored in proportion.

The visible changes in the cornea are usually preceded for a few days by some ciliary congestion and watering of the

eye, and during this interval no diagnosis can be given. Then a faint cloudiness is seen in one or more large patches, and the surface, if carefully looked at, is found to be "steamy" (p. 82). These nebulous areas may be in any part of the cornea. In from about two to four weeks the whole cornea has usually passed into a condition of white haziness with steamy surface, of which the term "ground glass" gives the best idea. Even now, however, careful inspection, especially by focal light, will show that the opacity is by no means uniform, that it shows many whiter spots or large denser "clouds" scattered among the general "mist;"

Fig. 17.



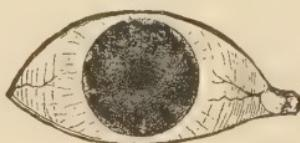

in very severe cases the whole cornea is quite opaque and the iris entirely hidden; but, as a rule, the iris and pupil can be seen, though very imperfectly (Fig. 17). In many cases iritis takes place, and posterior synechiæ are formed. In the course of the keratitis bloodvessels are often formed in the layers of the cornea (Fig. 18). They are developed from branches of the ciliary vessels (Figs. 1 and 2); they are small and thickly set in patches, and, being covered by a certain thickness of hazy cornea, their bright scarlet is toned down to a dull reddish-pink color, the "salmon-patch" of Hutchinson. The separate vessels can be seen only if magnified, when we see that the trunks passing in from the border divide at acute angles into very numerous twigs, lying close to each other and taking a nearly straight course towards the centre (Fig. 19). These salmon-patches are of no constant shape, but when small are crescentic, and tend when large to the sector-shape. In another type the vascu-

Fig. 18.

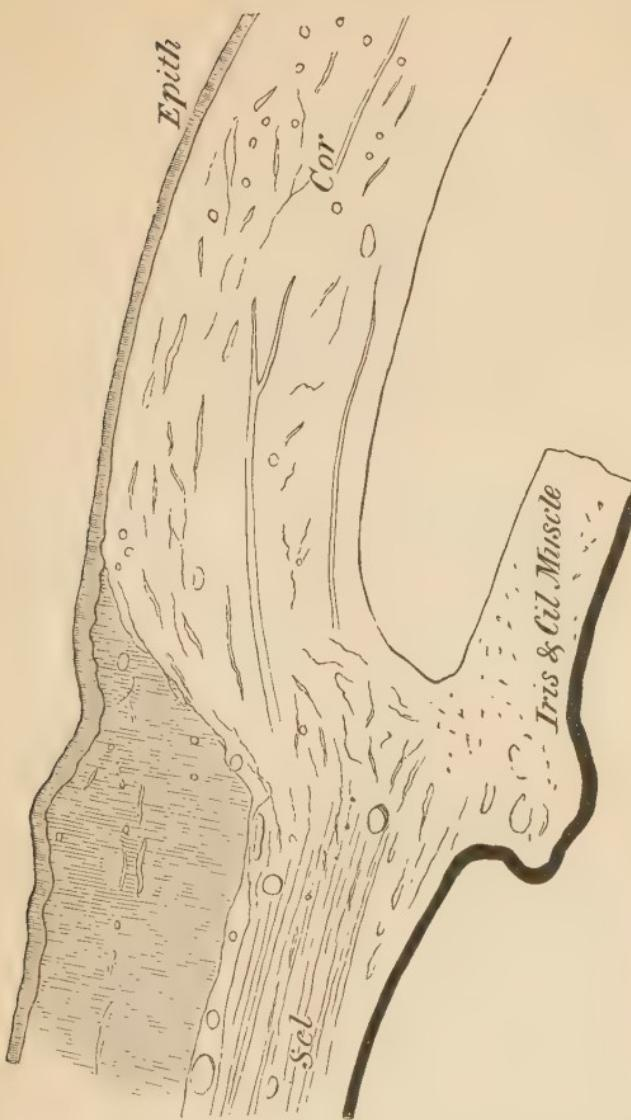

Thickening of cornea and formation of vessels in its layers in syphilitic keratitis. Subconjunctival tissue thickened.

larity begins as a narrow fringe of looped vessels continuous with the superficial loop-plexus of the corneal margin (Fig. 20, compare Figs. 1 and 2), and gradually extending from above and below towards the centre. The vessels in these cases are more superficial, and the

corneal tissue in which they lie is always swollen by infiltration; they are described as "marginal keratitis" by

Fig. 19.



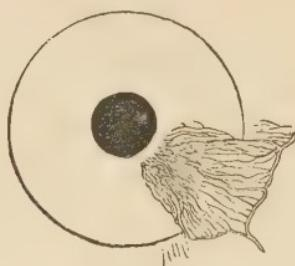

some authors (compare p. 86). Nearly all the worst cases of this kind occur in syphilitic subjects, but I believe that some of these patients are at the same time strumous. In extreme cases of either type the whole cornea becomes vascular, or all excepting, perhaps, a central island.

Fig. 20.



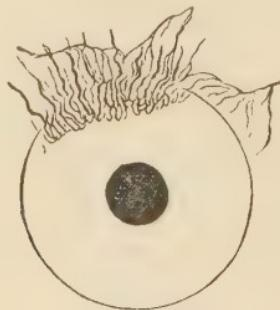

The degree of congestion of the eyeball, as well as the subjective symptoms, differ very much; as a general rule there is but moderate photophobia and pain, but when the ciliary congestion is great these symptoms are sometimes very severe and protracted.

The attack can be shortened and its severity lessened by treatment, especially by mercury; but the disease is always

slow, and from six to twelve months may be taken as a fair average for its duration from beginning to end. In very bad cases with excessively dense opacity improvement sometimes continues for several years, and a very unexpected degree of sight is ultimately restored. Perfect recovery of transparency is less common, even in moderate cases, than is sometimes supposed, but the slight degree of haziness which so often remains does not much affect the sight. The epithelium regains its smoothness before the cornea becomes transparent; but at a late stage of a severe case some irregularities of surface and a few straggling vessels are sometimes seen, and the diagnosis may not at the first glance be quite easy.

Syphilitic keratitis is almost always symmetrical, though an interval of a few weeks commonly separates its onset in the two eyes; rarely the interval is several months, or even longer. It generally occurs between about the ages of 6 and 15; sometimes as early as  $2\frac{1}{2}$  or 3 years, and very rarely as late as 25 or 30. When it occurs at a very early age the attack is generally mild. Relapses of greater or less severity are common. Not only does iritis occur with tolerable frequency, but we occasionally meet with deep-seated inflammation in the ciliary region, giving rise either to secondary glaucoma or to stretching and elongation of the globe in the ciliary zone, or to softening and shrinking of the eyeball.<sup>1</sup> Dots of opacity are sometimes found on the back of the cornea early in the case and before the cornea itself is much altered (p. 102); sometimes, too, the interstitial exudation is much more dense at the lower part of the cornea than elsewhere. Syphilitic keratitis in strumous children often presents more irritability and photophobia and more conjunctival

<sup>1</sup> Patches of old choroiditis are often found after the corneæ have cleared. Probably in most of these the active stage of the choroiditis took place long before the keratitis set in.

congestion than in others; but it is very seldom that ulceration occurs, and although in the worst cases the cornea becomes softened and yellowish, and for a time seems likely to give way, actual perforation and staphylomatous bulging are amongst the rarest events. In a very few cases, pannus from granular disease coexists with syphilitic keratitis.

*Treatment.*—A long but mild course of mercury exerts an undoubtedly good effect. It is customary to give iodide of potassium also, and it probably has some influence. If, as is often the case, the patients are very anæmic, iron, or the syrup of the iodide of iron, is sometimes a more useful adjunct to the mercury than iodide of potassium. Locally the use of atropine is advisable as a routine practice until the disease has reached its height, on the ground that iritis may be present. In cases attended by severe and prolonged photophobia and ciliary congestion setons in the temples may give relief, and iridectomy is sometimes followed by rapid improvement; but the cases in which this operation is needed or justifiable are not numerous. When all inflammatory symptoms have subsided, the use of the yellow ointment or of calomel appears to aid the absorption of the residual opacity.

The form of keratitis above described is caused by *inherited* syphilis. In a few very rare cases it has been seen as the result of secondary *acquired* syphilis. Other cases of diffuse keratitis occur in which syphilis has no share, but they are seldom symmetrical, nor do they occur early in life. That diffuse chronic keratitis affecting both eyes of children and adolescents is, when well characterized, almost invariably the result of hereditary syphilis is proved by abundant evidence. A very large proportion of its subjects show in their own persons some of the other well-known signs of hereditary syphilis in the teeth, skin, ears (deafness), physiognomy, mouth, or bones. When the patients themselves show no other signs, careful questioning will often elicit the history of infantile syphilis in the patient or in some brothers or

sisters, or of acquired syphilis in one or other parent. That this keratitis stands in no causal relation to struma is clear, because the ordinary signs of struma are not found oftener in its victims than in a corresponding number of children in ordinary health, because persons who are decidedly strumous do not suffer from this keratitis more often than others, because the forms of eye disease which are universally recognized as "strumous" (ophthalmia tarsi, phlyctenular disease, and relapsing ulcers of cornea) very seldom accompany this diffuse keratitis, and, further, because when such a coincidence exists, the case is noticed to differ from the ordinary type of interstitial keratitis by the addition of certain "strumous" symptoms, *e. g.*, superficial vascularity, unusual irritability, and tendency to ulceration.

#### *Other forms of keratitis.*

Inflammation of the cornea forms a more or less conspicuous feature in several diseases where the primary or principal seat of mischief is in some other part of the eye. It is important for purposes of diagnosis to compare these *secondary or complicating forms of keratitis* with the primary diseases of the cornea described in this and the preceding chapters.

In cases of iritis, the lower half of the cornea often becomes steamy, and its tissue more or less hazy. In other cases a number of small separate opaque dots are seen on the posterior elastic lamina (Descemet's membrane), often so minute as to need a hand lens for their detection. In other cases a few large dots only are present, or a mixture of large and small. They are sharply defined, the large ones looking very like minute drops of cold tallow, the smallest like grains of grayish sand; in cases of long standing they may become either very white or highly pigmented. They are generally arranged in a triangle, with its apex towards the centre and its base at the lower margin of the cornea, and the smallest

dots are commonly nearest the centre (Fig. 21), but in some cases (sympathetic ophthalmitis especially) the dots are scattered over the whole area. They are of course difficult to

Fig. 21.



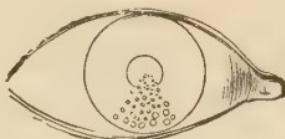

detect in proportion as the cornea in front of them has lost its transparency.

The term *keratitis punctata* is used to express this accumulation of dots on the back of the cornea, and by some authors is made to include also small spots with hazy outlines, which lie in the cornea proper, and are sometimes seen in the same or in other cases. The condition is almost without exception secondary to some form of iritis or of inflammation of the choroid and vitreous. But a few cases are seen, chiefly in young adults, where the corneal dots form the principal if not the sole change. The number of these cases diminishes, however, in proportion to the care with which other lesions are sought.

It is now and then difficult to say whether the iritis or keratitis in a mixed case has been the initial lesion ; but when this doubt arises the cornea has generally been the starting point ; and with care we are seldom at a loss to decide whether the case is one of syphilitic keratitis with iritis, or of cyclitis with corneal mischief and iritis, or of primary iritis with an unusual degree of corneal haze (*see Cyclitis and Iritis*).

Slight loss of transparency of the cornea occurs in most cases of *glaucoma*. The earliest change is a fine uniform steaminess of the epithelium. In very severe acute cases the cornea itself becomes hazy throughout, though never in a high degree. The same occurs in chronic cases of long

standing with great increase of tension, but the epithelial "steaminess" often then gives place to a coarser "pitting," with little depressions and elevations, especially on the part which is ordinarily uncovered by the lids.

A peculiar and rare form of corneal disease is the *transverse calcareous film*, an elongated patch of light gray opacity, looking when magnified like very fine sand, placed beneath the epithelium and running almost horizontally across the cornea. It consists of minute crystals, chiefly calcareous, is seen in elderly or prematurely senile persons, and probably stands in some relation to the uric-acid diathesis.

*Arcus senilis* is caused by fatty degeneration of the corneal tissue just within its margin. It generally begins beneath the upper lid, and next appears beneath the lower, forming two narrow, white or yellowish crescents, the horns of which finally meet at the sides of the cornea; it always begins and remains most intense on a line slightly within the sclero-corneal junction, and the degeneration is most marked in the superficial layers of the cornea beneath the anterior elastic lamina: in other words, the change is greatest at the part most influenced by the marginal bloodvessels. Its presence is not found to interfere with the union of a wound carried through the diseased tract. Nevertheless, its occurrence chiefly at advanced ages, and its frequent coexistence with fatty degeneration, not only in distant parts of the body, but in the bloodvessels and muscles of the eyeball, mark it as an essentially senile change.

Less regular forms of arcus are seen as the result of prolonged or relapsing inflammations near the corneal border, whether ulcerative or not. It is generally easy to distinguish such an arcus, because the opacity is more patchy and its outline less regular than in the primary form; when arcus is seen unusually early in life it is generally of this inflammatory kind, for simple arcus is comparatively rare below forty.

Opacity of a very characteristic kind is likely to follow the use of a lotion containing *lead* when the surface of the cornea is abraded. An insoluble, densely opaque and very white film of lead salts is precipitated on the ulcerated surface, and adheres very firmly to it. Such an opacity when once seen can scarcely be mistaken; it is sharply defined, and as white as white paint. If precipitated on a deep and much inflamed ulcer, the film of tissue to which it adheres is often thrown off, but in the common cases, where the corneal disease has been a superficial abrasion or ulcer, the lead adheres very firmly, and can only be scraped off imperfectly, and with great difficulty. But even in these cases the layer is probably after a time thrown off or worn off, if we may judge by the fact that nearly all the lead opacities which come under notice are comparatively new. The practical lesson is, of course, never to use a lead lotion for the eye when there is the least suspicion that the corneal surface is broken. Powdered acetate of lead rubbed into the conjunctiva (a treatment sometimes used for granular lids) is, I believe, not attended by risk of corneal opacity, even though there be ulceration; the lead is precipitated at once, and adheres for weeks to the surface of the granular conjunctiva, any superfluous salt being washed away with water immediately after the powder has been applied.

The prolonged use of *nitrate of silver*, whether in a weak or strong form, is sometimes followed by a dull (brownish-green) permanent discoloration of the conjunctiva, and even the cornea may become slightly stained.

## CHAPTER IX.

## IRITIS.

INFLAMMATION of the iris may be caused by a specific blood disease, as syphilis; or may be the expression of a tendency to relapses of inflammation in certain tissues under the influence largely of climate and weather, rheumatic iritis; or may occur with ulcers of the cornea, or in the course of an inflammation set up by local causes in the cornea, as after corneal abrasions and operation wounds, particularly for extraction of cataract; finally, iritis forms a very important part of the grave and peculiar disease known as sympathetic ophthalmitis.

Acute iritis, from whatever cause, is shown by a change in the color of the iris, by indistinctness of its texture ("muddiness"), by diminution of its mobility, and by the existence of adhesions (*posterior synechiae*) between its posterior (uveal) surface and the capsule of the lens; there is, besides, in most cases, a certain dulness of the whole iris and pupil, caused partly by slight corneal changes (p. 101), partly by muddiness of the aqueous humor. The eyeball is congested and sight is almost always defective. There may or may not be pain, photophobia, and lachrymation.

The congestion is often nearly confined to a zone of about one-twelfth or one-eighth of an inch wide, which surrounds the cornea, its color being pink (not raw red), the vessels small, taking a radial or nearly straight course, and lying beneath the conjunctiva (ciliary congestion). These are the episcleral branches of the anterior ciliary arteries (pp. 25 and

83). Quite the same congestion is seen in many other conditions, *e. g.*, corneal ulceration; whilst on the other hand, in some cases of iritis, the superficial (conjunctival) vessels are congested also, especially in their anterior division, which is chiefly an offshoot of the ciliary system (Figs. 1 and 2). We therefore never diagnose iritis from the character of the congestion alone; but iritis being proved by the other symptoms (see below), the kind and degree of congestion help us to judge of its severity.

The altered color of the iris is explained by its congestion, and by the effusion of lymph and serum into its substance; a blue or gray iris becomes greenish, whilst a rich brown one is but little changed. The inflammatory swelling of the iris also accounts both for blurring (muddiness) of its beautifully reticulated structure and for the sluggishness of movement caused by stiffness of its tissue, noticed in the early period. After a few days lymph is thrown out at one or more spots on the posterior surface, which, by adhering to the lens capsule, still further hampers its movements; and most cases do not come to notice till some such synechiæ have formed. The quantity of solid exudation, both on the hinder surface and into the structure of the iris, is open to much variation, and is usually greatest in syphilitic iritis, when distinct nodules of pink or yellowish color are sometimes seen projecting from the front surface. In rare cases pus is thrown out by the iris into the aqueous, and, sinking down, forms a hypopyon. Lastly, firm adhesions to the lens capsule may be present without much evidence of exudation into the structure of the iris. All these exudative changes are most abundant at the inner ring of the iris, where its capillary vessels are far the most numerous (Fig. 22).

The dulness and apparent discoloration of the iris are also due, in part, to turbidity of the aqueous from suspension in it of pus or blood-corpuscles, either of which may form a distinct deposit at the lowest part of the anterior chamber

(hypopyon, hyphæma). Sometimes the slightly turbid fluid coagulates into a gelatinous mass, which almost fills the chamber.

Fig. 22.



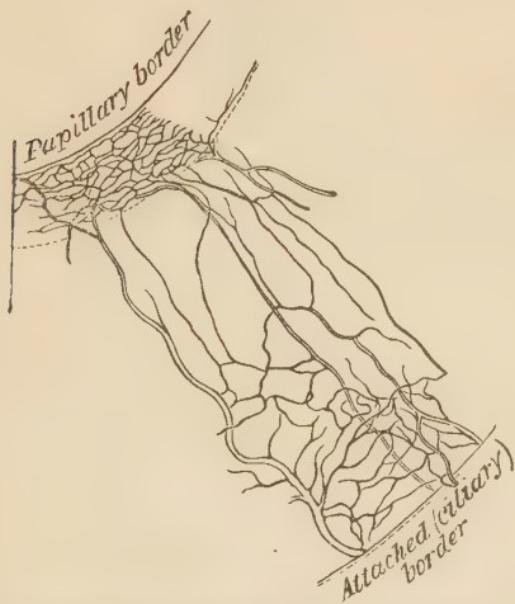

Vessels of human iris; capillaries most numerous at pupillary border, and next at ciliary border.

The tension of the eyeball is often a little increased in acute iritis ; rarely it is considerably diminished, but in such cases there are generally other peculiarities.

The condition of the pupil alone is diagnostic in all except very mild or incipient cases of iritis. It will be sluggish or quite inactive, and not quite round ; it will also be rather smaller than its fellow (supposing the iritis to be one-sided), because the surface of the iris is increased (and the pupil, therefore, encroached on) whenever its vessels are distended (p. 26). Atropine will cause it to dilate between the synechiæ. These synechiæ, being fixed, appear as angular projections when the iris on each side of them has retreated. If there be only one adhesion it will merely notch the pupil at one spot ; if

they be numerous the pupil will be crenated or irregular (Fig. 23). If the whole capillary ring, or still more, if the

Fig. 23.



Posterior synechiæ causing irregularity of pupil.

entire posterior surface of the iris be adherent, scarcely any dilatation will be effected : the former condition is called annular or circular synechiæ and its result is "*exclusion*" of the pupil; the latter is known as *total posterior synechiæ*. If the synechiæ are new and the lymph soft the repeated use of atropine will cause them to give way, and the pupil will become round, but even then some of the uveal pigment, which is easily separable from the posterior surface of the iris, will remain behind on the lens capsule, glued to it by a little lymph (Fig. 24); and the presence of one or more

Fig. 24.



Spots of pigment and lymph at seat of former adhesions.

such spots of brown pigment on the capsule is always as good proof of present or of past iritis as the existence of the synechiæ themselves. The pupillary area itself is often blurred or even quite obscured by lymph, which spreads over it from the iris, and will then be grayish or yellowish according to the quantity. The iris may be inflamed without any lymph being effused from its hinder surface, and then the pupil, though sluggish and acting imperfectly to atropine, being, perhaps, rather oval and never dilating widely, will present

no angular extensions, nor any adhesion of separate pigment to the lens, but it will be always discolored (serous iritis); iritis of this kind often occurs with ulceration of the cornea. When exudation into the pupil becomes organized a dense white membrane, or a delicate film, often however presenting one or more little clear holes, is formed over the pupil ("occlusion" of the pupil).

Pain referred to the eyeball and to the parts supplied by the first, and sometimes by the second, division of the fifth nerve is a common accompaniment of iritis, especially in the early period of the attack. It is a very variable symptom, and gives no clue to the amount of structural change going on in the parts, being sometimes quite an insignificant feature in a case where much lymph is thrown out. The pain is seldom constant, but comes on at regular or irregular intervals daily, and is described as shooting or throbbing or aching. It is commonly referred to the temple or forehead, as well as to the eyeball, but sometimes to the side of the nose and to the upper teeth. Photophobia and watering of the eye are generally proportionate to the pain.

The duration of acute severe iritis varies from a few days to many weeks. The defect of sight is proportionate to the haziness of the cornea, aqueous, and pupillary space, and in some cases is increased by changes in the vitreous. In some cases, iritis sets in very gradually, causing no marked congestion or pain, but slowly giving rise to the formation of tough adhesions, and often to the growth of a thin membrane over the pupillary area. In some of these the iris becomes thickened and tough, and its large vessels undergo much dilatation, and in others keratitis punctata occurs (see Cyclitis, p. 119; diseases of cornea, p. 101; and sympathetic ophthalmitis, p. 123). As would be expected, there are all degrees of acuteness and severity.

*Results of iritis.*—Such of the results as are permanent need separate notice. Reference has been made to the

adhesions, which are often permanent, and to the spots of uveal pigment on the lens capsule, which are always so. Either of these conditions tells a tale of past iritis, which is often a valuable aid to diagnosis. A blue iris which has undergone inflammation may remain permanently greenish.

When the pupil is "excluded" or "occluded," the remainder of the iris being free, fluid is apt to collect in the posterior chamber, and by bulging the iris forwards, and diminishing the depth of the anterior chamber, excepting at its centre, to give to the pupil a funnel shape. If such bulging be partial, or be divided by bands of tough membrane, a cystic appearance is given. *Secondary glaucoma* is likely to follow, and the tension of the globe should, therefore, be carefully noted whenever this bulging is present. "Total posterior synechia" always shows a severe iritis, though often one of chronic course; it often signifies deep-seated disease, and may be complicated by secondary opacity of the lens (cataract). Relapses of iritis are believed to be induced by the presence of synechiae, even when there is no protrusion of the iris by fluid; but their influence in this way has probably been much overrated.

The following are the most important points as to the causes of iritis and the chief clinical differences between the several forms.

*Constitutional causes.*—*Syphilis.*—The iritis is acute; there is a great tendency to effusion of lymph and formation of vascular nodules (plastic iritis), and the nodules, when very large, may even suppurate. The disease is very often symmetrical, but want of symmetry and absence of lymph nodules, are common. It occurs only in secondary syphilis (either acquired or inherited), and seldom relapses. It is to be carefully distinguished from the iritis complicating syphilitic keratitis (p. 97).

*Rheumatism* is the cause of most cases of relapsing unsymmetrical iritis; there is little tendency to effusion of

lymph, and nodules are never formed, but there is sometimes fluid hypopyon (p. 88); the congestion and pain are often more severe than in syphilitic iritis. A single attack is very rarely symmetrical, though both eyes commonly suffer by turns. It relapses at intervals of months or years. Even repeated attacks sometimes result in but little damage to sight. *Gout* is apparently a cause of some cases of both acute and insidious chronic iritis. It is perhaps doubtful whether the gout or the chronic rheumatism to which many of the same patients are liable is the cause of the iritis. In its tendency to relapse and to affect only one eye at a time gouty resembles rheumatic iritis. The children of gouty parents are occasionally liable to a very insidious and destructive form of chronic iritis, with disease of the vitreous (see Chapter on Etiology), keratitis punctata, and glaucoma. *Smallpox* is occasionally followed by simple acute iritis.

A few cases of symmetrical, chronic, progressive iritis, complicated with choroiditis, disease of vitreous and secondary cataract, are seen, for which it is at present impossible to assign any cause either general or local. They are chiefly seen in young adults, and, I think, oftenest in women.

*Sympathetic iritis*.—See Sympathetic Ophthalmitis.

*Local causes*.—*Injuries*.—Perforating wounds of the eyeball are often followed by iritis, particularly if the wound be irregular and contused, and complicated with wound of the lens. Perforating wounds are more likely to be followed by iritis in old than in young persons. If the corneal wound suppurate or become much infiltrated the iritis is likely to be suppurative. Iritis may follow a wound of the lens capsule without wound of the iris, and with only a mere puncture of the cornea. Examples of all these forms of traumatic iritis are seen after the various operations for cataract. The iritis following extraction of senile cataract is often prolonged, attended by chemosis, much congestion, and the formation of tough membrane behind the iris. It will be described in

more detail under "Cataract." Iritis may follow superficial wounds, or abrasions of the cornea, or direct blows on the eye. It is also a frequent accompaniment of ulcers of the cornea especially when deep, or complicated with hypopyon, or occurring in elderly persons. It is of great importance in every case of iritis where the question of injury comes in, to ascertain whether or not there has been a perforating wound. Iritis may be secondary to deep-seated disease or tumor in the eye.

*Treatment.*—(1.) In every case where iritis is present atropine is to be used often and continuously, in order to break down adhesions which have formed, and to allow any lymph subsequently thrown out to be situated outside the area of the ordinary pupil. A strong solution (four grains of sulphate of atropine to one ounce of distilled water) is to be dropped into the conjunctival sac every two hours in the early period. In many cases the synechiæ are, when first seen, already so tough that the atropine has no effect on them; but even then it may still prevent new ones forming on the same circle. Moreover, the pupil when kept as widely dilated as possible is less likely to be covered over by lymph or organized membrane from the iris than if contracted. Atropine also undoubtedly relieves the pain and congestion in iritis.

(2.) If there is severe pain with much congestion three or four leeches should at once be applied to the temple, to the malar eminence, or to the side of the nose; some surgeons prefer the septum nasi. They may be repeated daily in the same or a smaller number with advantage for several days, if the symptoms are severe; or after one leeching repeated blistering may be substituted. Some surgeons use opiates instead of, or in addition to, leeches.

(3.) The further treatment must depend mainly on the cause of the disease, into which careful inquiry should always be made. If the iritis be syphilitic, treatment for secondary

syphilis is proper, mercury being given to very slight salivation for several months, even though all the active eye symptoms quickly pass off. The rheumatic and gouty varieties are less definitely under the influence of internal remedies; iodide of potassium, alkalies, and colchicum certainly appear to exert a good effect in some cases; when the pain is severe tincture of aconite is sometimes markedly useful; mercury is seldom needed, but in protracted and severe cases may sometimes be used with advantage.

(4.) Rest of the eyes is a very important curative measure. Many a case is lengthened out and many a relapse after partial cure is brought on by the patient continuing at work, or beginning to use his eyes too soon. It is not in most cases necessary to remain in a perfectly dark room; to wear a shade in a room with the blinds down is generally enough, provided that no attempt is made to use the eyes. Work should not be resumed till at least a week after all congestion has gone off.

(5.) Avoidance of cold draughts of air on the eye and of all causes of "catching cold" is also very important. It is best to keep the eye warmly tied up with a large pad of cotton-wool especially in rheumatic iritis.

(6.) As a rule no stimulants are to be allowed, and the bowels to be kept well open. It is sometimes advisable to combine quinine with the mercury in syphilis, or to give it in addition to other remedies in rheumatic cases.

(7.) Iridectomy is needed for cases of severe iritis where judicious local and internal treatment have been carefully tried for some weeks without marked relief to the inflammatory symptoms, whether or not there be increased tension. It is chiefly in cases of constitutional origin, either syphilitic or rheumatic, that it is necessary, and in the iritis accompanying ulcers of the cornea. It is not applicable to sympathetic iritis, nor to iritis after cataract extraction, and comparatively seldom to other kinds of traumatic iritis.

In reference to iridectomy it is to be borne in mind that unless necessary it is injurious, by producing an enlarged and irregular pupil through which the patient will often not see so well as through the natural pupil, even though this be partially obstructed. The effect of the operation in staying and abating the inflammation is very marked in some cases, but in order to be sure that the effect is due to the operation we must have first tried fairly the other means of cure. Lastly, in regard to all methods of treatment we must bear in mind that acute iritis occurs in all degrees of severity, and that the mild cases often need little more than atropine, warmth, and rest, though more active medication is generally advisable on prophylactic grounds.

*Traumatic iritis*, especially in the early stage, is often best combated by continuous cold applied by means of pieces of lint wetted in iced water or on a block of ice and laid upon the lids; and by leeches. Cold is not applicable to any of the other forms of iritis.

*Congenital irideremia* (absence of iris) is occasionally seen, and is often associated with other congenital defects of the eye.

*Coloboma of the iris* (congenital cleft in the iris) gives the effect of a very regularly made iridectomy. It is always downwards or slightly down-in, and usually, but not always, symmetrical. There are many varieties in degree, and sometimes there is nothing more than a sort of line or seam in the iris. It may occur without coloboma of the choroid.

Persistent remains of the pupillary membrane have sometimes to be distinguished from iritic adhesions. They occur in the form of thin shreds or loops of tissue, resembling the iris in color, and attached to its *anterior* surface close to the pupillary border. They are longer and slenderer than posterior synechiæ, and are often quite unattached to the lens-capsule. In one remarkable case I saw well-marked remains of this membrane complicated with equally unequivocal iritic adhesions in acute iritis in a man.

## CHAPTER X.

## DISEASES OF THE CILIARY REGION.

THIS chapter is intended to include cases of which the ciliary body itself, or the corresponding part of the sclerotic, or the episcleral tissue is the sole seat, or at least the headquarters, of inflammation.

From the richness of its vascular and nervous supply and its nutritive relations to the parts in its neighborhood, we are not surprised to find that many of the morbid processes of this region show a strong tendency to spread, according to their precise position and depth, to the cornea, or iris, or vitreous, and by influencing the nutrition of the lens to cause secondary cataract.

Although alike on pathological and clinical grounds it is necessary to subdivide the class into groups, we may observe that in some of their more obvious and important characters all the diseases of this part show a general agreement; thus all of them are liable to relapse, and in all there is a marked tendency to patchiness, the morbid process being most intense in certain spots of the ciliary zone, or even occurring in quite discrete patches. It is convenient to make three principal clinical groups, the differences between which are accounted for to a great extent by the depth of the tissue chiefly implicated. The most superficial may be taken first.

(1.) *Episcleritis* is the name given to a large patch or patches of congestion, with some elevation of the conjunctiva, caused by thickening of the subjacent tissues, and situated in the ciliary region. The congestion generally

affects the conjunctival as well as the deeper vessels, and the yellowish color of the exudation tones the bright blood-red down to a more or less rusty tinge, which is especially striking at the centre of the patch. The thickening is greatest at the centre; it varies in amount, but seldom causes more than a low widely spread mound of swelling.

Episcleritis is most common in the exposed parts of the ciliary region, and especially near the outer canthus, but the patches may occur at any part of the circle; and exceptionally the inflammation is diffused over a much wider area than the ciliary zone, extending back out of view. No iritis occurs, but the iris may be a little discolored and the pupil sluggish. The patient often complains of much aching pain. The disease is subacute, reaching its acme in not less than two or three weeks, whilst often a much longer time is required before absorption is complete. Fresh patches are apt to spring up while old ones are declining, and so the disease may last for months; indeed, relapses sooner or later (in fresh spots) are the rule in this disease. It usually affects only one eye at a time, but both often suffer sooner or later. After the congestion and thickening have disappeared a patch of the underlying sclerotic, of rather smaller size, is generally seen to be dusky as if stained; it is doubtful whether such patches represent thinning of the sclerotic from atrophy, or only staining; it is but seldom that they show any tendency to protrude.

In rare cases the exudation is much more abundant, and a large hemispherical swelling is formed, which may even contain pus; such cases pass by gradations into conjunctival phlyctenulæ, and are generally seen in children (compare p. 83).

Episcleritis of the common type is seldom seen excepting in adults, and is commoner in men than in women. Not only is it commonest on the exposed parts of the globe, but inquiry often shows that the sufferer is, either from occupa-

tion or temperament, particularly liable to be affected by exposure to cold or to changes of temperature; some are decidedly rheumatic. Nearly similar patches are occasionally seen as the result of tertiary syphilis, acquired or inherited.

In the treatment protection by a warm bandage, rest of the eyes, local stimulation of the swelling by the yellow ointment, and the use of repeated blisters, are generally the most efficacious. Atropine is often useful in allaying the pain. Internal remedies seldom seem to exert much influence; iodide of potassium appears to do good in some cases, and quinine in others; tincture of aconite is sometimes given with apparent advantage.

(2.) *Cyclo-keratitis and cyclo-iritis* (serofulous scleritis, anterior staphyloma).—A very persistent and relapsing subacute inflammation, characterized by the congestion having a violet tinge (deep scleral congestion, p. 25), being abruptly limited to the ciliary zone, and affecting some parts of the zone more than others (tendency to patchiness). Early in the case there is a slight degree of bulging of the affected part, due partly to thickening; whilst patches of cloudy opacity, which may or may not ulcerate, appear in the cornea close to its margin. Later on iritis generally occurs. Pain and photophobia are prominent symptoms. After a varying interval, but seldom sooner than several weeks, all the symptoms recede. At the focus of greatest congestion, or it may be around the entire zone, the sclerotic is left of a dusky color sometimes interspersed with little yellowish patches representing imperfect absorption, and with permanent haziness of the most affected parts of the cornea. The disease is, however, almost certain to relapse sooner or later, and often a succession of fresh inflammatory foci follow each other without any intervals of real recovery, the whole process extending over many months. After each attack more haze of cornea and fresh iritic adhesions are left. The sclerotic, in bad cases of some years' standing, becomes much

stained, and bulges very considerably (ciliary or anterior staphyloma), and the cornea becomes both opaque and altered in curve; the eye is then useless, though but seldom liable to further active symptoms.

The characteristic appearance of an eye which has been moderately affected is the dusky color of the sclerotic and the notched or irregular boundary of the cornea, many of the opacities being continuous with the sclerotic (Fig. 25).

Fig. 25.



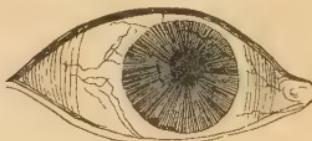

The disease does not occur in children, nor does it begin late in life; most of the patients are young or middle-aged adults, and a large majority women. It is not associated with any special diathesis or dyscrasia, but generally goes along with a feeble circulation and liability to "catch cold;" in some cases there is a definite family history of scrofula or of phthisis. The predisposed are more likely to suffer in cold weather, or after change to a colder or damper climate, and any cause of exhaustion, such as suckling, will greatly increase the liability.

*Treatment* is at best but palliative. Local stimulation by yellow ointment or calomel is very useful in some cases, particularly those which verge towards the phlyctenular type. In the early stages, especially when the congestion is very violet, and altogether subconjunctival, atropine often gives relief, and it is, of course, useful for the iritis. Repeated blistering is also to be tried, though not all cases are benefited by it. I have not seen much benefit from setons. Warm, dry applications to the lids are, as a rule, better than cold. Mercury, in small and long-continued doses, is cer-

tainly valuable when the patient is not anaemic and feeble, but it is to be combined with cod-liver oil and iron. Local protection from cold and bright light by "goggles" is very important during the attack and as a precaution against relapses in cold weather. There is no rule as to symmetry; both eyes often suffer sooner or later, but sometimes one escapes whilst the other is attacked repeatedly.

(3.) *Cyclitis with disease of vitreous and keratitis punctata* (chronic irido-choroiditis).—A small but important series of cases, in which, with congestion like that attending mild iritis, and with dulness of sight, but with little or no pain or photophobia, flocculi are found in the anterior part of the vitreous, or numerous small dots of deposit are formed on the posterior surface of the cornea (keratitis punctata, see Fig. 21), the aqueous is often discolored, and insidious iritis usually follows. Persistence and liability to relapse are features as marked here as in the other members of the cyclitic group, the final condition turning very much on the extent of the iritic adhesions, for when the synechiae are numerous and tough, and the iris much altered in structure, secondary glaucoma may arise or the pupil be blocked by iritic membrane. When seen quite early such a case will probably be diagnosed as "serous iritis" or as "ciliary congestion," unless carefully examined, the pupil being generally free in all parts, or showing, at most, one or two adhesions when atropine is used; glaucomatous symptoms, however, sometimes develop early in the disease, before iritic adhesions have formed. In a few cases the punctate deposits on the back of the cornea constitute almost the only objective change (simple keratitis punctata), but these are very rare.

The cases occur always in adolescents or young adults, and the disease is always sooner or later symmetrical. Many mild cases recover perfectly, and in others a good result is finally achieved. In respect to cause, there is strong reason

to believe that many of these cases are the result of gout in a previous generation, the patient himself never having had the disease (Hutchinson). The disease seems often to be excited in predisposed persons by prolonged overwork or anxiety, combined with underfeeding, or, what comes to the same thing, defective assimilation; the patients often describe themselves as, or are obviously, delicate. On the other hand, in some of the most distinctive cases, leading to secondary cataract and ultimately to shrinking of the eyes, the patient appears to be, from first to last, in good health, and free from any ascertainable morbid diathesis.

In the *treatment* prolonged use of atropine and complete, or at least relative, rest of the eyes, are the most important local measures. In certain cases iridectomy is necessary. Small doses of iodide of potassium and mercury appear to be useful in the earlier stages, given with proper precautions, and accompanied by iron, cod-liver oil, and sometimes quinine or bitters. In the worst cases, where the changes are very like those resulting from sympathetic ophthalmitis, no treatment seems to have much effect.

Cases of acute inflammation are occasionally seen in which most of the symptoms resemble those of acute iritis, but the iris is so little affected as to be evidently not the headquarters of the morbid action. The tension may be much reduced, whilst repeated and rapid variations, both in sight and objective symptoms, occur. The term "*idiopathic phthisis bulbi*" has been applied to some of these. Again, some cases of syphilitic inflammation, which are classed as syphilitic "iritis," might more correctly be called "cyclitis." In some cases of heredito-syphilitic keratitis there is much cyclitic complication (p. 98), and these are always difficult to treat.

Plastic or, more rarely, purulent inflammation of the ciliary body, following injury, is the usual starting-point of

the changes which set up sympathetic inflammation of the fellow eye; and the changes in the sympathizing eye generally begin also in the ciliary body quickly spreading forwards to the iris, and backwards to the choroid, vitreous, and retina.

The outset of traumatic cyclitis is signalized by ciliary congestion, pain, and marked tenderness to palpation; there is often lowered tension and iritis. If the lens is transparent a yellow or greenish reflection is, after a few days, often seen from behind it, and indicates the presence of lymph or pus spreading from the ciliary body into the vitreous.

#### SYMPATHETIC IRRITATION, AND SYMPATHETIC OPHTHALMITIS.

Certain morbid changes in one eye may set up functional disturbance and destructive inflammation in its fellow. The term *sympathetic irritation* is given to the former, and *sympathetic ophthalmitis* (or *ophthalmia*) to the latter, and it is very important to distinguish between them.

Although at present the exact nature of the process which causes sympathetic inflammation is unknown, and though its path has not been fully traced out, it is certain (1) that the change starts from the region most richly supplied by branches of the ciliary nerves (composed of fibres from the fifth, sympathetic, and third), viz., the ciliary body and iris; (2) that its first effects are nearly always seen in the same part of the sympathizing eye; (3) that in the exciting eye inflammatory or cicatricial changes are always present, such as are capable of setting up inflammation in the ciliary nerves; (4) that inflammatory changes have in some cases been found in the ciliary nerves of the exciting eye; (5) neither the optic nerves nor the bloodvessels are now believed to have any share in the transmission, and it is considered certain that the morbid influence must pass along

the ciliary nerves, perhaps as neuritis, ascending to some centre and thence descending to the other eye.

In a large majority of the cases where sympathetic mischief occurs it is set up by a perforating wound (either accidental or operative) in the ciliary region of the other eye. The ciliary region is the zone, about an eighth of an inch wide, surrounding the cornea. The risk attending a wound in this "dangerous zone" is increased if it be lacerated, or heal slowly, or if the iris or ciliary body are engaged between the lips of the sclerotic, or if the eye contain a foreign body; under all conditions, indeed, which make the occurrence of plastic or purulent cyclitis probable. But sympathetic disease may follow any form of spontaneous chronic or acute inflammation which leads to the formation of organized tissue on the ciliary body (plastic irido-cyclitis), or to shrinking of the eye and cicatricial pressure or traction on the ciliary nerves. It may be caused by purulent ophthalmritis; or by the irido-cyclitis which may follow dislocation of the lens, or occur during the growth of an intra-ocular tumor. A foreign body lodged in the eye, whether the wound be in the ciliary region or not, is always a possible source of sympathetic mischief; and a wound entirely corneal, if accompanied by a large anterior synechia and dragging on the ciliary body, may also be a cause.

*Symptoms in the exciting eye.*—The exciting eye generally shows ciliary congestion and photophobia, and often suffers neuralgic pain when it is causing sympathetic irritation. Well-marked symptoms of cyclitis (p. 121), with tenderness on pressure, may be present in an eye which is causing sympathetic ophthalmritis; but these symptoms may be so trivial that the patient overlooks them, and so transient as to have passed off before he is seen, and yet destructive changes be set up in the sympathizing eye. It is especially important to remember that the exciting eye need not be blind, the exciting change being localized in a small part of its anterior

portion, and that, under certain circumstances, it may in the end be the better eye of the two.

*Symptoms of sympathetic irritation in the sympathizing eye.*—The eye is, in common speech, “weak” or “irritable.” It is intolerant of light, and easily flushes up, and becomes watery if exposed to bright light or if much used; the accommodation is weakened or irritable, so that continued vision for near objects is painful or even impossible, and the ciliary muscle seems liable to give way suddenly for a short time, the patient complaining that near objects now and then suddenly become misty for a while. Temporary darkening of sight, indicating suspension of retinal function, is sometimes observed, whilst in other cases we find considerable lasting defect of sight with ophthalmoscopic changes, and the cause of which is obscure. Neuralgic pains referred to the eye and side of the head are also common. Such attacks may occur again and again in varying severity, lasting for days or weeks, and finally ceasing without ever passing on to structural change. They cease quickly on removal of the offending eye.

*Symptoms and course of sympathetic inflammation (ophthalmitis).*—The disease may arise out of an attack of “irritation,” but more commonly sets in without any such warning. It may be acute and severe, or so insidious as to escape the notice of the patient until well advanced. It is in all cases a prolonged and a relapsing disease, and when once started is self-maintaining, its course extending over many months or even a year or two. In mild cases a good recovery eventually takes place, but in a large majority the eye becomes practically, if not absolutely, blind. The disease is essentially an irido-cyclitis or irido-choroiditis, the external signs being those of iritis with rapid formation of tough and extensive synechiae. Its chief early peculiarities are a great tendency to dotted deposits on the back of the cornea (p. 102), a dusky tint of ciliary congestion with

marked engorgement of the large perforating vessels which pass through the sclerotic in the ciliary region (as in glaucoma), and to marked thickening and muddiness of the iris, the anterior chamber becoming shallow; we must add that there is frequently tenderness on pressure in the ciliary region. If the pupil allows of ophthalmoscopic examination we shall find the vitreous clouded by floating opacities, and there may be neuro-retinitis. In acute and severe cases the congestion is intense, there is severe pain and tenderness on pressure, and the iris, besides being thick, is changed in color to a peculiar buff or yellowish-brown, and shows numerous enlarged bloodvessels ("plastic" form). In cases of all degrees the tension is often increased, the eye becoming decidedly glaucomatous for a longer or shorter time. The lens often suffers, showing many small dotted opacities, and eventually becoming more or less completely opaque. In the worst cases the eye finally shrinks, but in many a permanently glaucomatous state is established with slight thinning and bulging of the sclerotic in front, total posterior synechia, and secondary cataract. In the mildest cases (the so-called "serous" form), the disease never goes beyond a chronic iritis with punctate keratitis and disease of the vitreous.

Sympathetic ophthalmitis generally begins about two or three months after the injury or other cause of mischief in the exciting eye, seldom sooner than three weeks, *i. e.*, not until time has elapsed for well-marked inflammatory changes to occur. Cases are on record at a much shorter interval, but they are excessively rare; on the other hand, the disease may set in at any length of time, even many years after the injury or other disease of the exciting eye, particularly if the latter has remained liable to attacks of irritation, or if it contain a foreign body, or if ossification of organized exudations in the choroid or ciliary body has taken place. It occurs at all ages, but children are considered to be more

liable than adults. Definite inflammatory symptoms are generally present in the exciting eye, but as already stated they are sometimes very slight. These symptoms in the exciting eye always precede by some days the commencement of structural disease in the sympathizing eye; the morbid process seems to take some days to reach the second eye.

*Treatment.*—By far the most important measure refers to prevention. When once inflammation has begun we can do comparatively little to modify its course. The clear recognition of this fact leads us to advise the excision of every eye which is at the same time useless and liable to cause sympathetic mischief, *i. e.*, of all eyes which are blind from disease of the anterior segment of the globe; and to give this advice most urgently when the blind eye is already tender or irritable, or is known to be liable to become so, when it has been lost by wound, and when it is probable that it may contain a foreign body. Any lost eye in which there are signs of past iritis, whether or not it has been injured, is best removed, especially if shrunken. But much judgment is needed if the damaged eye, though irritable and likely to cause mischief, still has more or less sight. Every attention must be paid to the exact position of the wound, the evidence as to its depth, the condition of the lens, the evidence of hemorrhage, and especially of that white or yellowish haziness (lymph) behind the lens which implies cyclitis. The interval since the injury and the condition of the wound, whether healed by immediate union, or with scarring or puckering or flattening, are very important points. *Irritation* of the fellow eye may set in a few days after the injury; but since *inflammation* very seldom begins sooner than two or three weeks, if we see the case early we may watch it for a little time. Complete and prolonged rest in a darkened room is a very important element in the prevention of sympathetic irritation and inflammation, and should always

be insisted on when we are trying to save an injured eye (compare pp. 114 and 138).

When sympathetic ophthalmitis has set in we can do comparatively little. **A.** *The exciting eye*, if quite blind or so seriously damaged as to be certainly for practical purposes useless, is to be excised at once, though the evidence of benefit from this course is slender. But if it retain any moderate amount of sight it is to be left and carefully treated, since it may in the end be the more useful of the two (p. 123). **B.** *The sympathizing eye.* The important measures are (1) atropine, used very often as for acute iritis; (2) absolute rest and exclusion of light by residence in a dark room and with a black bandage over the eyes; (3) repeated leeching if the symptoms are severe, or counter-irritation by blisters or by a seton in chronic cases. (4) Mercury is believed by some to be beneficial. Quinine is sometimes given. (5) No operation is permissible till the disease has come to a standstill; iridectomy, whilst there are active symptoms, is followed by closure of the gap with fresh lymph. The iris in bad cases often becomes very tough and adherent by its whole surface to the lens, the lens itself becoming opaque; in such cases removal of the lens and a large piece of iris by a special operation will finally be proper if the state of the eye in other respects makes it worth while.

The *prognosis* is, as will be gathered, very grave; even in the mildest cases when seen quite early we must be very cautious, for the disease often slowly progresses for many months.

*Sympathetic irritation*, on the other hand, is always, and as a rule promptly, cured by removal of the exciting eye; and, even if the symptoms do not subside immediately, no apprehension need be felt.

## CHAPTER XI.

## INJURIES.

INJURIES may be divided into those which affect the eyeball itself and those limited to the surrounding orbital structures. In each division a broad distinction is to be made between contusion and concussion injuries, and wounds.

**A. INJURIES OF PARTS AROUND THE EYEBALL.**

(1.) *Contusion and concussion injuries.*—*Ecchymosis* of the skin of the eyelids from direct blows (“black eye”) is to be distinguished from extravasation into the orbital cellular tissue following fracture of the roof or other part of the orbit. In ordinary “black eye” the ecchymosis is superficial, and, if it affect either the palpebral or ocular conjunctiva, does not pass far back. On the other hand, the orbital ecchymosis following fracture is deep-seated, often entirely beneath, rather than in, the skin and conjunctiva, and diminishes in density towards the front and borders of the lids; when considerable it may cause proptosis. The two forms may be combined when fracture is caused by direct violence to the orbit. Cold or iced compresses, or bathing, or an evaporating lotion hasten absorption, if treatment be wished for in ordinary “black eye.”

Blows about the inner canthus, causing fracture of the inner wall of the orbit into the nose, are often followed by *emphysema of the orbital cellular tissue*. It is to be presumed that this can occur only when the nasal mucous mem-

brane is perforated by the bone. The emphysema comes on quickly from "blowing the nose," and is shown by soft, whitish, doughy swelling of the lids, crepitating finely under the finger; the globe is more or less protruded, and its movements limited. It disappears in a few days if the lids be kept rather firmly bandaged.

*Partial ptosis* is an occasional result of blows upon the upper lid. It is generally accompanied by paralysis of accommodation and partial dilatation of the pupil, and it seldom lasts more than a few weeks.

But by far the most serious of the consequences which occasionally follow severe blows on the eye or the boundaries of the orbit, either immediately or after a considerable interval, are acute and chronic *orbital abscess* and *cellulitis*. Diffused acute inflammation of the cellular tissue is difficult to distinguish from acute orbital abscess, since in both there are the signs of deep inflammation, with displacement of the eye and limitation of its movements, chemosis of the conjunctiva, and brawny swelling and redness of the lids. An abscess will soon point towards some part of the eyelids, but even in cellulitis the swelling may be greater at some one part, and a feeling deceptively like fluctuation may be present.

Orbital abscess may be very chronic and simulate a solid tumor until the pus nears the surface; even then we may be dealing with some form of cystic tumor, until an exploratory incision sets the question at rest (compare p. 61). Abscess of the orbit, whether acute or chronic, is very often the result of injury which has given rise to periostitis, and a large surface of bone is often laid bare.

In acute cases an exploratory incision is to be made with a narrow straight knife, generally through the skin (but, if practicable, through the conjunctiva) as soon as fluctuation is detected. As the pus is often curdy, it is best not to use a grooved needle. In chronic cases of doubtful nature we may wait a little. It may be necessary to go deeply into

the orbit either with the knife, probe, or dressing forceps, before matter is reached. A drainage tube should be inserted if the abscess be deep.

The proptosis does not always disappear when an orbital abscess is opened, because there may be much thickening of the tissues. Sight may be injured or lost by stretching of, or pressure on, the optic nerve, and the cornea may become anaesthetic and may ulcerate from damage to the ciliary nerves, behind the globe.

(2.) *Incised and penetrating wound.*—Wounds of the *eyelids* need no special treatment, beyond very careful apposition by sutures, often aided by a small harelip pin, so as to secure primary union. Lacerated wounds of the ocular conjunctiva need a few fine sutures if extensive, and they seldom lead to any deformity.

Occasionally one of the recti tendons is divided or torn through, and it will then be proper to attempt its reunion by sutures.

*Penetrating wounds through the lids or conjunctiva*, which pass deeply into the orbit, may be much more serious than they appear at first sight, since the stab, or thrust, or fall on to the wounding body may have caused fracture of the orbit, and damage to the brain membranes, or a piece of the wounding instrument may have been broken off and lie imbedded in the roomy cavity of the orbit without at first exciting disturbance or causing displacement of the eye. Some most extraordinary cases are on record in which very large fragments of iron or other substances have lain in the orbit for a long time undetected. Again, the optic nerve may be torn or cut across without damage to the globe. Every wound of the eyelids or conjunctiva should therefore be carefully explored with the probe, and whenever possible, the instrument which caused the wound should be examined. When a foreign body is suspected, or known to be firmly imbedded, and is not removable through the original wound,

it is generally best to divide the outer canthus, and prolong the incision into the conjunctiva at or about the fornix, of the upper or lower lid according to circumstances, rather than to divide the lid itself. In other cases an incision through the skin, over the margin of the orbit, at the situation of the foreign body, will be preferable.

Single shot corns, imbedded and causing no symptoms, should not be interfered with unless they can be easily reached.

Wounds of the orbit, by gunshot or other explosions, when extensive and caused by numerous shots or fragments of sand, gravel, etc., driven into the tissues are serious, because the eyeball itself is often injured, and also because tetanus may occur.

#### B. INJURIES OF THE EYEBALL.

##### (1.) *Contusion and concussion injuries.*

*Rupture of the eye* is commonly the result of severe direct blows. The rent is nearly always in the sclerotic, a little behind or else close to the corneal margin, with which it is concentric; the cornea itself is but seldom rent by a blow. The rupture is usually large, involves all the tunics, and is followed by hemorrhage between the retina and choroid, and into the vitreous and anterior chambers, and often by escape of the lens and of some of the vitreous; sight is usually reduced to perception of light or of large objects. The lens may escape through a rent in the sclerotic, but be held down by the conjunctiva, if this be intact, and the rupture will then be hidden by a prominent, rounded swelling covered by conjunctiva. The diagnosis of ruptured eyeball is generally easy, even if the wound be more or less concealed. Shrinking of the eyeball, after more or less inflammation, is a common result, but occasionally some vision is restored. Immediate excision is often best, but when there is room

for hope we should always wait until the absorption of the blood in the anterior chamber allows the deeper parts to be seen. The treatment will be the same as for wounds of the eye (p. 139).

It may here be mentioned that copious hemorrhage accompanied by severe pain sometimes occurs between the choroid and sclerotic as the result of sudden diminution of tension, either by an operation, such as extraction of cataract or iridectomy, or by a glancing wound of the cornea. Eyes in which this occurs are for the most part already unsound and often glaucomatous.

Blows often cause internal damage without any rupture of the hard coats of the eye. The iris may be torn from its ciliary attachment (*coredialysis*), so that two pupils are formed (Fig. 26) or the lens be loosened or displaced by

Fig. 26.



After Lawson.

partial rupture of its suspensory ligament, so that the iris having lost its support will shake about with every movement (*tremulous iris*). Such results are likely to be attended with more or less bleeding into the anterior chamber and into the vitreous, and the real condition may be thus obscured for a time. The lens often becomes opaque afterwards. Detachment of the retina is often found after severe blows, followed by hemorrhage into the vitreous.

*Rupture of the choroid* may occur by *contrecoup*; or, short of rupture, hemorrhage from choroidal or retinal

vessels. These changes are found at the central part of the fundus, and very often almost exactly at the yellow spot, thus causing much damage to sight. The rents in the choroid appear, after the blood has cleared up, as lines or narrow bands of atrophy borrowed by pigment, and often slightly curved towards the disk (p. 163). Hemorrhages from the choroid into or beneath the retina, and without rupture, usually leave some pigment behind after absorption.

*Paralysis of the iris and ciliary muscle*, with partial and often irregular dilatation of the pupil, are sometimes the sole results of a blow on the eye. The defect of sight can be remedied by a convex lens. When uncomplicated these symptoms are seldom permanent.

Great defect of sight following a blow, and neither remedied by glasses nor accounted for by blood in the anterior chamber, will generally mean copious hemorrhage into the vitreous, with or without the other results above mentioned in the retina and choroid. The red blood may sometimes be seen by focal light, but often its presence can only be inferred from the opaque state of the vitreous. Probably in most of these cases the blood comes from the large veins of the ciliary body, but sometimes from the choroid or from the retina. The eyeball may or may not show external ecchymosis. The tension of the globe is to be noted; it is not often increased unless inflammation has set in or the eye was glaucomatous already, and in some cases it will be below par. The prognosis should be very guarded whenever there is reason to think, from the opaque state of the vitreous, that much bleeding has taken place, or when the iris is tremulous or partly detached, or if any rupture of the choroid can be made out. Blood in the anterior chamber is generally absorbed within about ten days, but in the vitreous this process is more tardy and less complete, permanent opacities often being left. The use of atropine, the frequent application of iced water or of an evaporating lotion to the lids, and

occasional leeching if there are inflammatory symptoms, will do all that is possible in the early periods. If the lens be loosened it is likely in time to become opaque, and it may at any time act as an irritating foreign body, and set up a glaucomatous inflammation, or cause sympathetic symptoms in the other eye. Now and then optic neuritis occurs in the injured eye as the immediate effect of the blow. Hemorrhage behind the choroid may account for some cases in which, after a blow, there is defect of sight without visible change; and it is thought that the mere concussion of the retina may explain some cases of permanent defect without visible change.

(2.) *Wounds.*—Surface scratches (*abrasions*) of the cornea cause much pain, watering and photophobia with ciliary congestion. They are often caused by a scratch by the finger nail of a baby in nursing. The abraded surface is often very small and shows no opacity; it is detected by watching the reflection of a window from the cornea (p. 17), whilst the patient slowly moves his eye. Now and then the eye remains irritable for long, or becomes again troublesome after an interval.

Minute fragments of metal or stone flying from tools, etc., may partly imbed themselves in the cornea (*foreign body on the cornea*), and give rise to varying degrees of irritability and pain. If not removed such a fragment is soon surrounded by a hazy zone of infiltration. Foreign bodies are easily seen unless either very small or covered up by mucus or epithelium. Examination by focal light (p. 36) will show the dark speck in a doubtful case, even when it is invisible by daylight.

The pupil is often rather smaller than its fellow, and the color of the iris a little altered, in cases of abrasion and of foreign body on the cornea, these changes indicating conges-

tion of the iris (p. 27). Actual iritis sometimes occurs, but not unless the corneal wound inflames and becomes infiltrated.

*Treatment.*—(For removal of foreign bodies, see Operations.) After surface injuries use a drop of castor oil to lubricate the cornea, and apply a pad of wadding and a single length of bandage tied behind the head. Atropine is required if there is much irritation or threatened iritis. If iritis with hypopyon arise the case will become one of hypopyon ulcer (pp. 87 and 93).

Foreign bodies sometimes adhere to the inner surface of the lids and scratch the cornea, and the lids must be everted, and examined whenever a patient with a corneal abrasion states that he has “something in his eye.”

Large bodies sometimes pass far back to the upper or lower conjunctival sulcus and lie undiscovered for weeks or months, causing only local inflammation and some thickening of the conjunctiva. The fact is to be borne in mind and search made if needful with a wire loop or blunt probe whenever the suspicion arises (compare p. 129).

3. *Burns, scalds, and injuries by caustics, etc.*—The conjunctiva and cornea are often damaged by strong alkalies or acids, and by splashes of molten metal. Lime, either quick or freshly slaked, is one of the commonest agents. The eyeball is not often scalded, the lids closing quickly enough to prevent entrance of the steam or hot water. In none of these cases is the full effect apparent for some days, and a cautious opinion should, therefore, always be given when the case is seen very early.

The effects of such accidents are manifested by (1) inflammation, with or without ulceration, of the cornea; (2) scarring and shortening of the conjunctiva, and in bad cases adhesion of its palpebral and ocular surfaces—*symblepharon*; (3) hypopyon and deep-seated inflammation (iritis and cyclitis) in severe cases.

The most superficial burns whiten and dry the conjunctival

surface, and in a few hours the epithelium is shed. When this desquamation affects the cornea a sharply outlined slightly depressed area is the result. The floor of this denuded space is clear if the damage be quite superficial and recent, but more or less opalescent, or even yellowish, if the case be a few days old and the burn be deep enough to cause destruction or inflammation of the true corneal tissue. When there is much opacity of cornea it does not completely clear, and considerable flattening of the cornea and neighboring sclerotic often occurs at the seat of deep and extensive burns. The conjunctival whitening is followed by mere desquamation and vascular reaction, or by ulceration and scarring, according to the depth of the damage.

*Treatment.*—In recent cases seen before reaction has begun a drop of castor oil once or twice a day, a few leeches to the temple, and the use of a cold evaporating lotion, or of iced water will sometimes prevent inflammation. If seen immediately after the accident, the conjunctival sac is to be carefully searched for fragments of whatever solid has caused the mischief, or washed with very weak acid or alkaline solution if a caustic of the opposite character have done the damage. If the inflammatory reaction is already present when the case comes to notice, treatment by compress, atropine, and hot fomentations, as recommended for hypopyon ulcers (p. 93), is most suitable. There is often much pain and chemosis. Prominent buttons of granulation sometimes form on the floor of a healing burn, and should be snipped off.

4. *Penetrating wounds and gunshot injuries.*—When a patient says that his eye is wounded, the first point is to make out all we can about the wounding body, and especially whether or not any fragment has been left within the eyeball. We next examine carefully the seat, extent and character of the wound, ascertain the interval since the injury, and test the sight of the eye.

*Treatment.*—Penetrating wounds are least serious when they implicate the cornea alone, or the sclerotic alone behind the ciliary region, *i.e.*, when situated at least  $\frac{1}{8}$  inch behind the cornea. Penetrating wounds of the cornea, without injury to the iris or lens, and without any prolapse of iris, are rare; they generally do very well, and if the case is not seen until two or three days after the injury, the wound will often have healed firmly enough to retain the aqueous, and it may be difficult to decide whether the whole thickness of the cornea was penetrated or not. Wounds of the sclerotic seldom unite without the interposition of a layer of lymph; if seen early they may sometimes, if there is reason to think that the eyeball is worth preserving, be advantageously treated by the introduction of one or two fine sutures, followed by constant application of ice.

But penetrating wounds usually are very serious to the injured eye: the iris is frequently lacerated and included in the track of the wound; the lens is punctured and becomes swollen and opaque from absorption of the aqueous humor (*traumatic cataract*), and liable in its swollen state to press on the ciliary processes and cause grave symptoms; extensive bleeding perhaps takes place into the vitreous; at a later period, plastic or purulent cyclitis may destroy the eye. The fellow eye is of course often in danger of sympathetic inflammation (p. 121). Every case has therefore to be judged from two points of view, the damage to the injured eye and the risk to the sound one, and the question of sacrificing or attempting to save the former is sometimes very difficult to decide.

Very large foreign bodies, such as pieces of glass, sometimes lie for long in the eye without causing much trouble; the large wound having given exit to the contents of the globe and been followed by rapid shrinking without inflammation.

(A.) In the two following cases the eye should be excised at once. (1.) If the wound, lying wholly or partly in the "dangerous region" (p. 122), is so large and so complicated with injury to deeper parts that no hope of useful sight remains. (2.) If, even though the wound is small, it lies in the dangerous region, and have already set up cyclitis. Cyclitis will be shown by intense ciliary congestion, tenderness and pain, very great defect of sight, and (if the lens be transparent) a yellow or greenish reflex from the vitreous.

(B.) There is a large class of cases in which the wound, though in the ciliary region, or involving the lens and iris through the cornea, is not of itself fatal to sight and has not as yet led to inflammation or to shrinking of the eye.

The first question will then be whether or not the eye contains a foreign body, and the second whether the lens is wounded. A foreign body, if lying on or imbedded in the iris, the lens being intact, should be removed, usually with the portion of iris to which it is attached. If it can be seen in the lens and the condition of the eye be otherwise favorable, a scoop extraction may be done in the hope of removing the fragments with the lens; in a few cases a powerful magnet has been employed for the extraction of chips of iron from the lens and iris, and may be occasionally useful in eyes otherwise worth saving. If it is certain that the foreign body has passed into the vitreous, whether through the lens or not, and whether by gunshot or not, it is scarcely ever worth while to attempt to save the eye. The body can of course seldom be seen, but a track of opacity through the lens with extensive hemorrhage into the vitreous, or even the latter alone, with conclusive history that the wound was made by a fragment or a shot, and not by an instrument or large body, is generally enough to settle the point in favor of excision.

(C.) There remain cases of wound without retention of foreign body in the eye; (1) the wound being in the danger-

ous region and complicated with traumatic cataract; (2) in the dangerous region without traumatic cataract; (3) with traumatic cataract, but the wound being corneal, and, therefore, out of the dangerous zone. In the first, and still more in the second of these, there will often be much difficulty in deciding what to do, it being presumed that the wounded eye shows no signs of severe internal inflammation (*cyclitis*). Some of the most difficult cases are those of group (2) of wounds by sharp instruments close to the corneal border, with considerable adhesion of the iris, or in which there is evidence that the track lies between the lens and the ciliary processes, the lens not being wounded, and useful sight remaining. If the patient is seen within two or three weeks of the injury, and the sound eye shows no irritation, we may safely watch the case for a few days. If decided sympathetic irritation (see p. 123) be present and do not yield after a few days' treatment, excision is advisable, even though the lens of the wounded eye is uninjured. I think that if we made a rule of excising every eye with wound in the ciliary region and traumatic cataract, whether or not it were causing sympathetic symptoms or were itself especially irritable, we should not be far wrong, for the prospect of regaining useful vision in the eye under such circumstances is but slight. In the third group, excision is justifiable only if severe iritis and *cyclitis* come on with threatened panophthalmitis, and this seldom occurs. The patient in all open cases must be warned, and must be seen every few days for many weeks.

When sympathetic ophthalmitis (p. 123) has set in before the patient asks advice, the rule for excision of the exciting (wounded) eye is different. It is then to be removed only if there is no reason to hope for restoration of useful sight in it; a moderate degree of subacute irido-cyclitis with or without traumatic cataract, and with sight proportionate to the state of the lens, is no indication for excision, since this eye

may very probably in the end be the better of the two (see p. 123).

The treatment of wounded eyes which are not excised is the same as for traumatic iritis, viz., atropine, rest, darkness, and local depletion and counter-irritation (compare p. 126). At the commencement the constant use of ice is a very important means for lessening the severity of the symptoms.

It is sometimes important to determine whether an eye which has been excised contains a foreign body. If nothing can be found in the blood or lymph, etc., by feeling with a probe or needle, it is best to crush up the soft parts carefully, little by little between finger and thumb, when the smallest particle is almost sure to be felt. If a shot has entered and left the eye, the counter-opening may, if recent, be found by a probe from the inside of the globe although no irregularity be noticeable on the outer surface of the sclerotic.

---

## CHAPTER XII.

### CATARACT.

CATARACT means opacity of the crystalline lens and is due to changes in the structure and composition of the lens fibres, the capsule not being materially altered. These changes seldom occur throughout the whole lens at once, but commence first in some part, *e. g.*, the centre (nucleus) or the superficial layers (cortex), whilst in some of the forms of partial cataract the disease remains permanently confined to some well-circumscribed part.

*Senile changes in the lens.*—With advancing age the lens, which is from birth firmest at the centre, becomes harder and flatter, its refractive power changes and its surface reflects more light, the nucleus acquires a yellowish color, and the substance of the lens becomes somewhat fluorescent. The result of all these changes is that at an advanced age the lens is often more easily visible than in early life, the pupil becoming grayish instead of quite black. This grayness of the pupil may easily be mistaken for cataract, but as it is compatible with almost the normal transparency, the fundus in such a case being seen without any appreciable blurring; such a mistake in diagnosis ought never to be made.

The consistence of a cataract depends more on the patient's age than on the position or character of the opacity. Below about thirty-five all cataracts are "soft." When more is known of the causes of generalized opacity of the lens we shall probably find that these are often the same at different time of life, and that the wide physical differences between cataracts depend less on variations in the cause than on the degree of natural hardness the lens possesses when the opacity sets in.

#### FORMS OF GENERAL CATARACT.

(1.) *Nuclear cataract.*—The opacity begins in and remains more dense at the centre (nucleus) of the lens, thinning off gradually in all directions towards the cortex (Fig. 29); the nucleus is not really opaque, but densely hazy like thick fog. The patients are generally old people in whom the nucleus is naturally very firm and yellowish; hence nuclear cataract is also usually senile and hard, to which we may add that it is often amber-colored or light brownish, or like a "peasoup" fog.

(2.) *Cortical cataract.*—The change begins in the superficial parts, and generally in the form of sharply defined lines or streaks, or triangular patches which point towards the axis

of the lens, and whose shape is dependent on the arrangement of the lens fibres (Fig. 30). They usually begin at the edge (equator) of the lens where they are hidden by the iris, but when large enough encroach on the pupil as whitish streaks or triangular patches. They affect both anterior and posterior surface of the lens, and the intervening parts may be quite clear. Sooner or later the nucleus also becomes hazy (mixed cataract), and the whole lens eventually gets opaque.

Almost all the large class known as "senile" or "hard" cataract are either nuclear from beginning to end, *i. e.*, formed by gradual extension of diffused opacity from the centre to the surface, or else of the mixed variety.

A few cataracts beginning at the nucleus, and many beginning at the cortex, are not senile in the sense of accompanying old age, and are, therefore, not hard. Some such are caused by diabetes, but in many it is impossible to say, excepting by a general reference to bad health or premature senility, why the lens should have become diseased. Many such are known as "soft" cataracts when complete. They generally form quickly in a few months. A few are congenital. Whether nuclear or cortical, they are whiter and more uniform looking than the slower cataracts of old age, and the cortex often shows a linear glisten like satin, or flaky appearance like crystallized spermaceti.

In some cortical cataracts we find only an immense number of very small dots or short streaks (dotted cortical cataract). Occasionally a single large wedge-shaped opacity will form at some part of the cortex and remain stationary and solitary for many years. Sometimes, though no opaque striæ are visible by focal illumination, one or more dark streaks are seen with the mirror which alter as it is differently inclined. These "flaws" in the lens are comparable in their optical effect to cracks in glass, and must always be looked on as the beginning of cataract.

## PARTIAL CATARACTS.

Three forms need special notice.

(1.) *Lamellar (zonular) cataract* is a peculiar and well-marked form in which the superficial laminæ and nucleus of the lens are clear, a layer or shell of opacity being formed between them (Fig. 32). It is probably formed during the first few months of life, or it may in some cases be congenital. The great majority of its subjects suffer from infantile convulsions. The size of the opaque lamella or shell, and, therefore, its depth from the surface of the lens, is subject to much variation, and it may be much smaller than is shown in Fig. 32. The opacity is often stationary for many years, sometimes, perhaps, for life; in other cases the little spicules which are often seen projecting towards the cortex increase in number and size, and the cataract eventually becomes general.

(2.) *Pyramidal cataract*.—A small, sharply-defined spot of chalky-white opacity is present in the middle of the pupil, looking as if it lay upon the capsule. When viewed sideways it seems to be superficially imbedded in the lens, and also sometimes stands forwards as a little nipple or pyramid (Fig. 27). It consists of the degenerated products of a

Fig. 27.



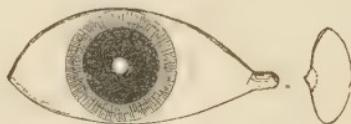

localized inflammation just beneath the lens capsule, with the addition of organized lymph derived from the iris and deposited on the front of the capsule, the capsule itself being puckered and folded (Fig. 28). It is always stationary, and never becomes general.

Pyramidal cataract is the result of central perforating

ulceration of the cornea in early life, and ophthalmia neonatorum is nearly always the cause of the ulceration. It is generally associated with central opacity of the cornea. The contact between the exposed part of the lens capsule and the

Fig. 28.



Magnified section of a pyramidal cataract. The parallel shading represents the thickness of the opacity, the double (black and white) outline is the capsule; on each side are the cortical lens fibres, many being broken up into globules beneath the opacity. Lying upon the puckered capsule over the opacity is a little fibrous tissue, the result of iritis.

inflamed cornea, which occurs when the aqueous has escaped through the hole in the ulcer, appears to set up the localized subcapsular inflammation. It has been suggested that the same change may occur without ulceration by the transmission of influence from the inflamed conjunctiva through the non-ulcerated cornea;<sup>1</sup> and it is probable that iritis in early life may cause similar subcapsular spots. The term anterior polar cataract is also applied to the pyramidal form and to some less common varieties which begin in the same part of the lens.

(3.) Cataract which afterwards becomes general may begin at the middle of the hinder surface of the lens (*posterior polar cataract*) (Fig. 31). There are many varieties, but in general the pole itself shows the most change, the opacity radiating outwards from it in more or less regular spokes, and appearing quite thin, a mere lamina. The color is grayish, yellowish, or even brown, as seen through the whole thickness of the lens. Sometimes the opacity is situated really just behind the capsule, *i. e.*, in the hyaloid

<sup>1</sup> Hutchinson.

membrane or front of the vitreous, but this cannot be proved during life.

Cataract beginning at the posterior pole is often a sign of disease of the vitreous depending on choroidal disease; it is common in the later stages of retinitis pigmentosa and of severe choroiditis, and in high degrees of myopia with disease of the vitreous. The prognosis, therefore, should always be guarded in a case of cataract where the principal part of the opacity is in this position.

When a cataract forms without known connection with other disease of the eye it is called primary. The term *secondary cataract* is used when it is the consequence of some local disease, such as severe iridocyclitis, glaucoma, detachment of the retina, or the growth of a tumor in the eye. The pyramidal cataract is strictly a secondary form, though not usually spoken of as such. Primary cataract is almost always symmetrical, though seldom synchronous in the two eyes; whilst secondary cataract, of course, may or may not be symmetrical.

The subjective symptoms of cataract depend solely on the obstruction and distortion of the entering light by the opacities. Objectively cataract is shown in advanced cases by the white or gray condition of the pupil at the plane of the iris; in earlier stages by whitish opacity in the lens when examined by focal illumination (p. 35) and by corresponding dark portions (lines, spots or patches) in the red pupil when examined by the ophthalmoscope mirror.

Both subjective and objective symptoms differ with the position and quantity of the opacity. When the whole lens is opaque the pupil is uniformly whitish; the opacity lies almost on a level with the iris, no space intervening, and, consequently, on examining by focal light we find that the iris casts no shadow on the opacity; the brightest light from the mirror will not penetrate the lens in quantity enough to illuminate the choroid, and hence no red reflex will be ob-

tained. Such a cataract is said to be mature or "ripe," and the affected eye will be in ordinary speech "blind." If both are equally affected, the patient will be unable to see any objects; but he will distinguish quite easily between light and shade when the eye is alternately covered and uncovered in ordinary daylight (Good perception of light, *p. l.*,) and will see the position of a candle flame.

*Diagnosis of immature and partial cataracts.*

The patient complains of gradual failure of sight, and we find the acuteness of vision (*p. 30*) impaired more or less (probably more in one eye than in the other). If he can still see moderate types the glasses appropriate for his age and refraction, though giving some help, do not remove the defect, whilst for distant objects vision is likely to be worse in proportion than for the near types. If, as is usual, he be presbyopic, he will be likely to choose over-strong spectacles, and to place objects too close to his eyes, so as to obtain larger retinal images, and thus compensate for want of clearness.

In nuclear cataract, as the central (axial) rays of light are most obstructed, sight is often better when the pupil is rather large, and such patients tell us that they see better in a dull light or with their back to the window, or when shading the eyes with the hand. In the cortical and more diffused forms this symptom is less marked or quite wanting.

On examining by focal light (after dilating the pupil with atropine) an *immature nuclear cataract* will appear as a yellowish, rather deeply-seated haze, on which a shadow will be cast by the iris on the side from which the light comes (3, Fig. 29). On now using the mirror this same opacity will appear as a dull blur in the area of the red pupil, darkest at the centre, and gradually thinning off on all sides, so that, at the margin of the pupil, the red choroidal reflex will be

quite bright (2, Fig. 29); when the opacity is very dense and large only a faint dull redness will be visible quite at the border of the pupil. If the fundus can be seen it will be

Fig. 29.

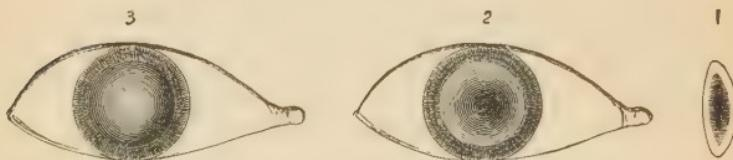

Nuclear cataract. 1. Section of lens; opacity densest at centre. 2. Opacity seen by transmitted light (ophthalmoscope mirror) with dilated pupil. 3. Opacity as seen by reflected light (focal illumination).

through a fog, but a fog thickest in the axis of vision, so that by looking through the more lateral parts the details will be better seen.

*Cortical opacities*, if small and confined to the equator (or edge) of the lens, do not interfere with sight; they are easily detected with a dilated pupil by throwing light very obliquely behind the iris. When large and encroaching on the pupil they are visible in ordinary daylight. They are in the form of dots, streaks, or bars; seen by focal light they are white

Fig. 30.



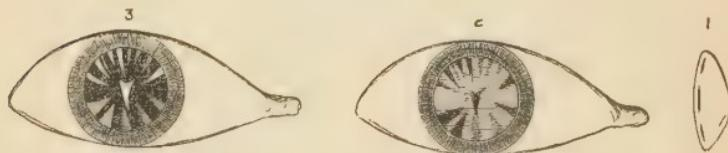

Cortical cataract. References as in preceding figure.

or grayish, and appear more or less sharply defined, according as they are in the anterior or posterior layers (3, Fig. 30). With the mirror they appear black or grayish, and of rather smaller size (2, Fig. 30), and if the intervening substance is clear, the details of the fundus can be seen sharply between the bars of opacity.

*Posterior polar opacities* are seldom visible without careful focal illumination, when we find a patchy or stellate figure very deeply seated in the axis of the lens (3, Fig. 31);

Fig. 31.



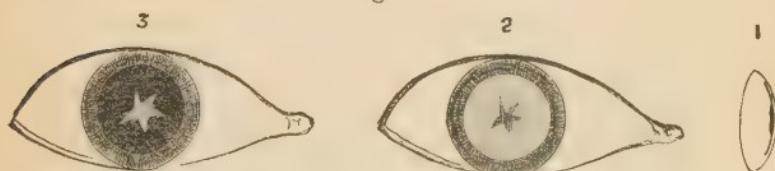

Posterior polar cataract. References as before.

if large it will look concave like the bottom of a shallow cup. With the mirror it will be seen as a dark star (2, Fig. 31), or network, or irregular patch, rather smaller than when seen by focal light.

The diagnosis of *lamellar cataract* is easy when its nature is understood, but otherwise it may be readily diagnosed as "nuclear." The patients are generally children or young adults; they complain of "near sight" rather than of "cataract" or "blindness;" for the opacity is not usually very dense, and whether the refraction of their eyes be really myopic or not (and it is often so), they (like other cataractous patients) compensate for dull retinal images by holding the object nearer, and so increasing the size of the images. The acuteness of vision is always defective, and cannot be fully remedied by any glasses. Varying brightness of the light affects their sight but little, for not only is the cataract uniformly dense in all parts, but its diameter is usually greater than that of the pupil, even in dull light, and they, therefore, can make no use of the clear margin. The pupil presents a deeply-seated slight grayness (4, Fig. 32), and when dilated with atropine the outline of the shell of opacity is exposed within it. It is sharply defined and circular, and by focal light is whitish, interposed, in many cases, with white specks, which at its equator appear as little projections

(3, Fig. 32). By this examination we easily make out that the opacity consists of two distinct layers, that there is a layer of clear lens substance (cortex) in front of the anterior layer, and that the margin (equator) of the lens is clear. By

Fig. 32.



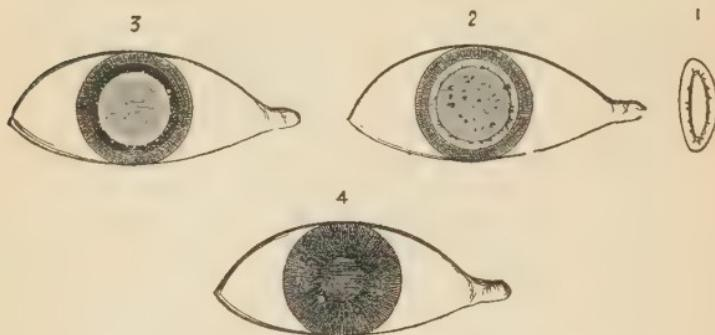

Lamellar cataract. Figs. 1, 2, 3, as before. Fig. 4 shows slight grayness of the undilated pupil owing to the layers of opacity being deeply seated.

the mirror the opacity appears as a disk of nearly uniform grayish or dark color, with or without projections, and darker dots, and surrounded by a zone of bright red reflexion from the fundus corresponding to the clear margin of the lens (2, Fig. 32). The opacity often appears rather more dense just at its boundary, a sort of ring being formed there.

In some cases quite large spicules or patches project from the margin of the opacity. Not only does the size of the opaque lamella, and, therefore, its depth from the surface of the lens, differ greatly in different cases, but its thickness or degree of opacity varies also. The disease is nearly always exactly symmetrical in the two eyes. Occasionally there are two shells of opacity, one within the other, separated by a certain amount of clear lens substance.

The lens may be cataractic at birth (*congenital cataract*). This form, of which there are many varieties, is nearly always symmetrical, and generally involves the whole lens. Often the development of the eyeball is defective, and

though there are no synechiæ, the iris often acts badly to atropine.

Severe blows on the eye may be followed by opacity of the lens, the suspensory ligament being generally torn in some part of its circle (*concussion cataract*), but I am not aware that cataract ever follows injury to the head without direct injury to the eye.

*Traumatic cataract* proper is the result of wound of the lens capsule; the aqueous passing through the aperture is imbibed by the lens fibres, which swell up, become opaque, and finally disintegrate and are absorbed. The opacity begins within two or three days of the wound and progresses quickly in proportion as the wound is large, and the patient young. The older the patient the more severe are the accompanying symptoms likely to be, and the worse the prognosis. A free wound of the capsule followed by rapid swelling and opacity of the whole lens, in an adult past middle life, may give rise to severe glaucomatous symptoms and iritis. In from three to about six months the wounded lens will generally be absorbed, and nothing but some chalky white detritus remain in connection with the capsule. A very fine puncture of the lens is occasionally followed by nothing more than a small patch or narrow track of opacity, or by very slowly advancing general haze.

The objects of *treatment* are to prevent iritis and posterior synechiæ by atropine, and by ice and leeching if there be severe inflammatory symptoms. We endeavor to wait for the natural absorption of the cataract, being prepared to extract the lens with iridectomy or by suction, at any time, should persistent glaucomatous symptoms arise.

*Prognosis in cataract.*—Cataracts advance with very varying rapidity in different cases. As a rough rule, the progress of a general cataract is rapid in proportion to the youth of the patient. Cataracts in old people commonly take from

one to three years in reaching maturity. If the lens be allowed to remain for long after it is opaque, further degenerative changes may occur, calcareous particles being formed, and the lens substance partially liquefied; finally, after absorption of the fluid it may shrink to a thin, hard, brittle disk. Soft cataract in young adults, whether from diabetes or not, is generally complete in a few months.

The prognosis for sight after operation is good when there is no other deep-seated disease of the eye, and when the patient (although advanced in years) is in fair general health. It is not so good in diabetes, nor when the patient is comparatively young, and in obviously bad health, because the eyes are then less tolerant of operative interference. In lamellar and congenital cases it must be guarded, for the eyes are often defective in other respects, and sometimes very intolerant of operation; the intellect, too, is sometimes defective, rendering the patient less able to make proper use of his eyes.

In traumatic cataract of course everything depends on the details of the injury (*see* Injuries, p. 135, etc.), but in general the younger the patient the better the prospect of a quiet and uncomplicated absorption of the lens.

In every case of immature cataract, the vitreous and fundus should be carefully examined by the ophthalmoscope, and the refraction ascertained. The presence of high myopia is unfavorable, and the same is true of opacities in the vitreous, indicating as they usually do that it is fluid. Any disease of the choroid or retina will, of course, act injuriously in proportion to its position and degree. In every case, whether complete or not, the size and mobility of the pupils to light and atropine and the tension of the eye are to be carefully noted.

*Treatment.*—In the early stages of nuclear cataract sight is improved by keeping the pupil moderately dilated with a weak solution of sulphate of atropine (half a grain to the ounce), used about three times a week. Dark glasses, by

allowing some dilatation of the pupil, sometimes give a little relief in the same way. With these exceptions, nothing except operative treatment is of any use.

The management of lamellar cataract requires separate description.

Operations for the removal of cataract are of three kinds : (1) Extraction of the lens entire through a large wound in the cornea, or at the sclero-corneal junction, the lens-capsule remaining behind. By a few operators (Pagenstecher and Macnamara), the lens is removed entire in its capsule. (2) Gradual absorption of soft cataracts by the action of the aqueous humor, admitted through needle punctures in the capsule, just as after accidental traumatic cataract (needle operations, solution, discussion). The operation needs repetition two or three times, at intervals of a few weeks, and the whole process therefore spreads over three or four months. (3) Removal of soft cataracts *en masse*, by a suction syringe or curette, introduced into the anterior chamber through a small wound near the margin of the cornea, the whole lens having been rendered semifluid by performing a free needle operation a few days before. (For details see Operations.)

Extraction is necessary for cataracts after about the age of forty, the lens from this age onwards being so firm that its absorption by needle operations takes a much longer time than in childhood and youth ; moreover, the swelling of the lens after puncture by the needle is less easily borne as age advances, and solution operations therefore become not only slower but attended by more danger (see Traumatic Cataract). Indeed, extraction is often practised in preference to solution some years earlier than forty. Suction and solution operations are applicable up to about the age of thirty-five.

The suction operation is difficult, and unless well performed is attended by much risk of severe iritis and cyclitis. Its advantage is the saving of time, as compared with needle operations, the whole lens being removed at one sitting.

So long as senile cataract is single, or if double, so long as the second eye is still serviceable, removal of the cataract will seldom be beneficial to the patient unless his health be likely to suffer by waiting till the second eye is ready and his prospect of a good result be thus impaired. Indeed, if one eye be still fairly good, the patient will often be dissatisfied by finding his operated eye less useful than he expected, perhaps even not so useful as the other. The removal of a single cataract in young persons is quite justifiable on the ground of appearance alone, and sometimes expedient when from his occupation it is important that the patient should not have a "blind side." But in such cases the patient must be made to understand that after the operation the two eyes will not work together on account of the extreme difference of refraction (*see Anisometropia*).

Even when both cataracts are mature at the same time it is safer to remove only one at once, because the after treatment is more easily carried out upon one eye than both, and because after double operation any untoward result in one eye adds to the difficulty of managing its fellow; while a bad result after single extraction enables us to take especial precautions for the second eye. Even if the patient be so old or feeble that the second eye may never come to operation, we shall consult his interests better by endeavoring to give him one good eye than by risking a bad result in attempting to give him both at the same time.

The bad results to be feared after extraction are chiefly—

(1.) *Sloughing of the cornea*, a very rare event, except after flap-extraction, and setting in within twenty-four hours of the operation.

(2.) Various degrees of *suppurative inflammation*, beginning in the corneal wound, and in most cases spreading to the whole cornea, to the iris and vitreous, and ending in total loss of the eye. It occasionally takes a less rapid

course, and stops short of a fatal result. The alarm is given about the second or third day by the occurrence of pain, inflammatory œdema of the lids (particularly the free border of the upper lid), and the appearance of some muco-purulent discharge. On raising the lid the eye is found to be greatly congested, and its conjunctiva œdematosus, the edges of the wound yellowish, and the neighboring cornea steamy and hazy. In very rapid cases the pupil, especially near to the wound, may already be occupied by lymph.

The energetic use of hot fomentations for an hour three or four times a day, and the constant employment between times of a firm compressive bandage, are the only local means likely to be useful, while internally full doses of quinine with ammonia, and wine or brandy, should be at once resorted to. But the greater majority go on to suppurative panophthalmitis or to severe plastic irido-cyclitis with opacity of cornea and shrinking of the eyeball.

(3.) *Iritis* (sometimes called "primary" because supposed not to be propagated from the corneal wound) may set in on the fifth day or several days later. As in commencing suppuration, so here, pain, œdema of the eyelids, and chemosis are the earliest symptoms. There is lachrymation, but no muco-purulent discharge, and the cornea and wound remain clear and bright. The iris is discolored (unless it happen to be naturally greenish-brown), and the pupil will not dilate fully or evenly to atropine. Whenever in a case presenting such symptoms a good examination is rendered difficult on account of the photophobia, iritis should be suspected. If the early symptoms are severe, a few leeches to the temple are very useful. Atropine and local warmth are the most important remedial measures. If atropine after a time sets up its characteristic irritation, daturine must be used.

This iritis is plastic, and ends in the formation of more or less dense membrane which occupies the area of the pupil,

and often, by contracting and drawing the iris with it towards the operation scar, diminishes and displaces the pupil.

(4.) The iris may prolapse into the wound at the operation, or a few days afterwards by the reopening or yielding of a weakly united wound. When iridectomy has been done the prolapse appears as a little dark bulging at the angles of the wound, and often causes much irritability for many weeks without actual iritis. The protrusion in the end generally flattens down, but sometimes it needs to be punctured or even removed. The occurrence of prolapse is a reason for keeping the eye tied up longer.

*After operations* are needed, when iritis has ended in more or less occlusion and contraction of the pupil. Nothing should be done until all active symptoms have subsided, and the eye has been quiet for some weeks. In slight cases gently tearing the thin membrane with a fine needle, and treating the case as after other needle operations, will do all that is needed, and often wonderfully improve the sight. When the membrane is thick, and has by its contraction stretched the iris fibres towards the operation scar, we must either make an iridectomy in the opposite direction, or cut the iritic membrane and adjacent iris with a specially designed scissors passed through a wound in the cornea. After the latter operation (iridotom) a clear pupil is formed by the retraction of the cut edges of the tense iris.

*Sight after removal of cataract.*—In accounting for the state of the sight we have to remember that the acuteness of sight naturally decreases in old age, being at sixty about three-quarters, and at eighty little more than half of the standard taken as normal. Again, slight iritis producing a little filmy opacity in the pupil is common after extraction. Lastly, some eyes without positive inflammation remain irritable for long after the operation, so that prolonged use is impossible. So that putting aside the graver complications we find that even of the eyes which do best a large propor-

tion fail to reach anything like normal acuteness of vision. Cases are considered good when the patient can with his glasses read anything between Nos. 1 and 14 Jaeger and  $\frac{2}{7}^0$  Snellen; but a much less satisfactory result than this is a great gain both to the patient and his friends.

The eye is rendered extremely hypermetropic by removal of the lens, and strong convex glasses are necessary for clear vision. They should not be allowed until three months after the operation, and at first they must not be continuously worn. Two pairs are needed, one making the eye emmetropic, and giving clear vision of distant objects (about  $+3''$  or  $3\frac{3}{4}''$  focal length), the other (about  $+2\frac{1}{2}''$  focal length) making the eye myopic, and giving clear vision of objects at a specified short distance ( $8''$  or  $10''$ ). As all accommodation is lost, the patient has scarcely any *range* of distinct vision.

*Lamellar cataract*.—If the patient can see enough to get on fairly well at school or in his occupation, it is best not to destroy the lenses. When the opacity is dense enough to interfere seriously with the patient's prospects, something must always be done. The choice lies between artificial pupil when the margin of clear lens is wide, and solution or extraction when it is narrow, or when large spicules of opacity project into it from the opaque lamella. It is very difficult to say which of the two gives, on the whole, the better results, and each case must be judged on its own merits based particularly on whether or not atropine, by dilating the pupil, improves the sight; if it does so an artificial pupil will generally be beneficial. A very good rule is to operate on only one eye first, thus allowing the choice of a different operation on its fellow.

Secondary cataracts with complete blindness, from deep-seated disease, should never be operated on.

## CHAPTER XIII.

## DISEASES OF THE CHOROID.

THE choroid is, next to the ciliary processes, the most vascular part of the eyeball, and from it the outer layers of the retina, and probably the vitreous humor also, mainly derive their nourishment. Inflammatory and degenerative changes often occur, some of them entirely local, as in myopia, others symptomatic of constitutional or of generalized disease, such as syphilis and tuberculosis. Disease of the choroid, unlike disease of its continuations, the ciliary body and iris, is seldom attended by congestion, heat, or pain. Its diagnosis rests almost entirely on ophthalmoscopic evidence, the subjective symptoms not being pathognomonic.

Blemishes or scars, permanent and easily seen, nearly always follow disease of the choroid, and such spots and patches are often as useful for diagnosis as cicatrices on the skin, and deserve as careful study. In certain cases, the retina lying over an inflamed choroid takes part in the changes, or becomes atrophied afterwards; whilst in others, apparently as severe, it is uninjured. Indeed it is sometimes far from easy to say in which of these two structures the disease has begun, especially as changes in the pigment epithelium, which is really part of the retina, are as often the result of deep-seated retinitis or hemorrhage as of superficial choroiditis. Lastly, patches of accumulated pigment may represent either spots of former choroiditis or extravasations of blood into the retina, and some skill is needed in drawing correct conclusions from such changes.

*Appearances in health.*—The choroid is composed chiefly of bloodvessels and of cells containing dark brown pigment. The quantity of pigment varies much in different eyes, and to some degree in different parts of the same eye; it is very scanty in early childhood, and in persons of fair complexion; more abundant in persons with dark hair and brown irides; more plentiful in the region of the yellow spot than elsewhere. In old age the pigment epithelium becomes paler. When examining the choroid we need to think of four parts: (1) the retinal pigment epithelium (which is for ophthalmoscopic purposes choroidal), recognized in the erect image as a fine darkish stippling; (2) the capillary layer (*chorio-capillaris*), just beneath the epithelium, forming a very close meshwork, the separate vessels of which are not visible in life; (3) the larger bloodvessels often easily visible; (4) the pigmented connective-tissue cells of the choroid proper, which lie amongst the larger vessels.

In the majority of eyes these four structures are so toned as to give a pretty uniform full red color by the ophthalmoscope, blood color predominating. In very dark races the pigment is so excessive as to give an uniform slaty color to the fundus of the eye; in very fair persons (and young children) the deep pigment (4) is so scanty that the large vessels are separated by spaces of lighter color than themselves; whilst in dark individuals these intervacular spaces are of a deeper hue than the vessels, the latter appearing like light streams separated by dark islands. Near to the disk and yellow spot the vessels are extremely abundant and very tortuous, the interspaces (whether light or dark) being small and irregular; but towards and in front of the equator the veins take an approximately parallel course, converging to their exits at the *venæ vorticoseæ*, and the islands (whether light or dark) are larger and elongated. The veins are much more numerous and larger than the arteries (Fig. 34), but no distinction can be made between them in life.

The pigment epithelium and the capillary layer tone down the above contrasts, and so in old age, when the pigment of the epithelium is atrophied, and again when the capillary layer is atrophied after superficial choroiditis, the distinctions described are particularly marked. Fig. 33 shows a vertical section of naturally injected human choroid: the uppermost dark line is the pigment epithelium (1); next are seen the capillary vessels, cut across (2); then the more deeply-seated large vessels (3), and the deep layer of stellate pigment-cells of the choroid proper (4). Fig. 34 is from an artificially injected human choroid seen from the inner surface. The shaded portion is intended to represent the general effect produced by all the vessels and the pigment epithelium. The lower part shows the large vessels with their elongated interspaces, as may be seen in the eye of a blonde with atrophy of the pigment epithelium and chorio-capillaris; in a dark eye these interspaces would be darker than the vessels; the arteries are cross-shaded. The middle part shows the capillaries without the pigment epithelium; the capillaries are engraved rather too small. Both figures are magnified twenty diameters, about four times as much as the image in the indirect ophthalmoscopic examination.

Fig. 33.



*Ophthalmoscopic signs of disease of choroid.*—The changes most usually met with are indicative of atrophy. This may be partial or complete, primary or following inflammation or hemorrhage, in circumscribed spots or patches, or in large and less abruptly bounded areas; and there are very often secondary changes in the corresponding parts of the retina. The chief signs of atrophy of the choroid are—(1) the substitution of a paler color (varying from a pale

red to a full paper white), for the full red of health, the subjacent white sclerotic being more or less visible where the atrophic changes have occurred; (2) pigment in the form of spots, patches, or rings in varying quantity upon, or around

Fig. 34.

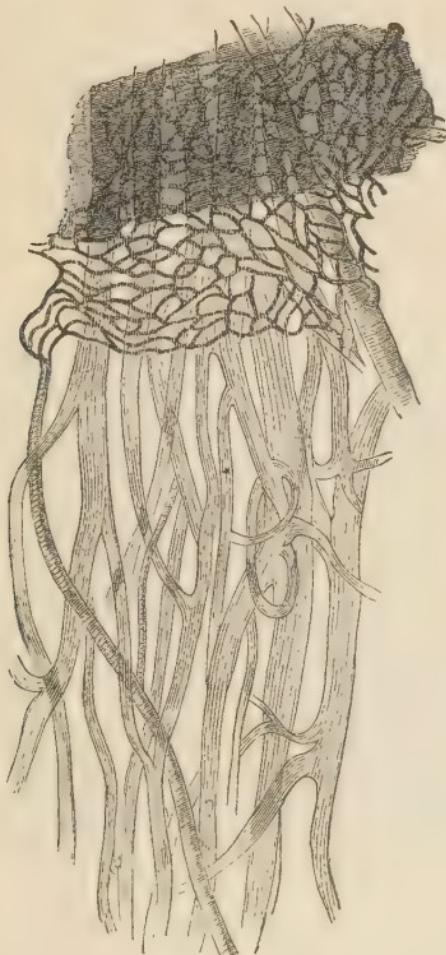

the pale patches. These pigmentations result, 1st, from disturbance and heaping together of the normal pigment; 2d, from increase in its quantity; 3d, from coloring matter imperfectly absorbed after extravasations of blood. Patches of

primary atrophy (*e. g.*, in myopia) are never much pigmented unless bleeding have taken place. The amount of pigmentation in atrophy following choroiditis is closely related to that of the healthy choroid, *i. e.*, to the complexion of the person.

Pigment in the fundus may lie in the retina as well as in or on the choroid, and this is true whatever may have been its origin, for in choroiditis with secondary retinitis the chorioidal pigment often passes forwards into the retina. When a spot of pigment is distinctly seen to cover over a retinal vessel that spot must, of course, be not only in the retina, but very near to its anterior surface; and when the pigment has a linear or moss-like or lace-like pattern (Fig. 41), it is

Fig. 35.



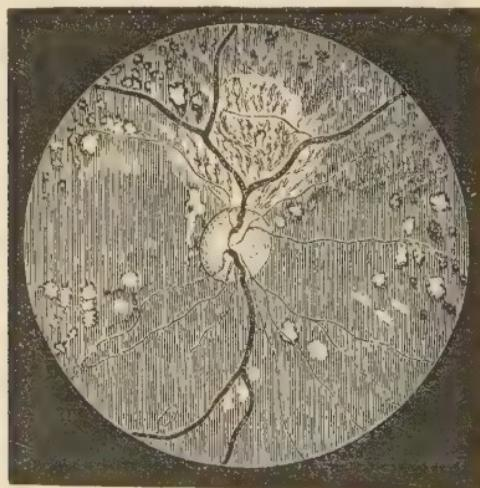

Atrophy after syphilitic choroiditis, showing various degrees of partial atrophy at the upper part and patches of more advanced atrophy in other parts (Hutchinson).

always in the retina. These are the only conclusive evidences of its position.

It is important and usually easy to distinguish between partial and complete atrophy of the choroid. In superficial

atrophy affecting the pigment epithelium and capillary layer the large vessels are peculiarly distinct (Fig. 35, upper part). Such "capillary" or "epithelial" choroiditis often covers a large surface, the boundaries of which are sometimes well defined and sinuous or map-like, but are as often ill marked. In badly marked cases a careful comparison between different parts of the fundus, taken with the patient's age and complexion, may be needful to establish a conclusion. Complete atrophy is shown by the presence of patches of white or yellowish-white color of all possible variations in size, with sharply cut, circular, or undulating borders, and with or without pigment accumulations (Figs. 35 and 36). The retinal

Fig. 36.



Atrophy after choroiditis (Magnus).

vessels which run over such patches are unobscured, proving that the appearance is caused by some change deeper than the surface of the retina.

In recent choroiditis we may also often see patches of palish color, but they are less sharply bounded and frequently of a grayer, or bluer, or whiter (less yellow) color than patches of atrophy; their edges are softened, the tex-

ture of the choroid being at those parts dimly visible because only partly veiled by exudation. If the overlying retina is unaffected its vessels are clearly seen on the part diseased, but often the retina itself shows hazy or opaque patches, and the exact seat of the exudation cannot then be at once settled. In recent cases the vitreous too is often hazy or full of flocc-

Fig. 37.

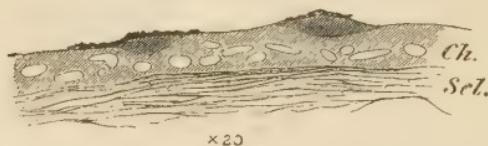

Minute exudations into inner layer of choroid in syphilitic choroiditis. Pigment epithelium adherent over the exudations, but elsewhere has been washed off. *Ch.* Choroid; *Scl.* Sclerotic.

culi. Patients, however, do not often come to us until the exudation stage of choroiditis has passed into atrophy.

Syphilitic choroiditis generally begins in, and is often confined to, the inner (capillary) layer of the choroid (Fig. 37), and hence it often affects the retina. In miliary tuberculosis of the choroid the overlying retina is clear, and the growth is, for the most part, deeply seated around an artery (Fig. 38). After very severe choroiditis, or extensive hemorrhage,

Fig. 38.



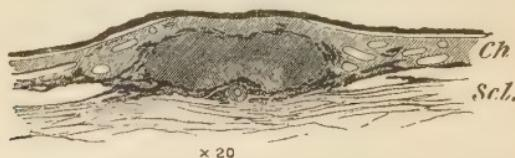

Section of miliary tubercle. Inner layers of choroid comparatively unaffected. The lighter shading in the deepest part of the tubercle represents the oldest part which is caseating; it surrounds an artery which is seen in section.

the absorption may be incomplete; in addition to atrophy, we then see gray or white patches, or lines which in texture and pattern remind us of scars in the skin, or of patches and lines of old thickening on serous membranes.

Very characteristic changes are seen after rupture of the choroid from sudden stretching caused by blows on the front of the eye. These ruptures are never situated far from the disk and yellow spot, and occur in the form of long, tapering lines, fissures of atrophy, usually curved slightly towards the disk, and sometimes branched; their borders are often pigmented. If seen soon after the blow the rent is more or less hidden by blood, and the retina over it is hazy.

The pathological condition known as "colloid disease" of the choroid consists in the growth of very small protuberances from the thin *lamina elastica*, which underlies the pigment epithelium. It is common in eyes excised for old inflammatory mischief, and in partial atrophy after choroiditis (Fig. 39). But little is known of its ophthalmoscopic equivalent,

Fig. 39.



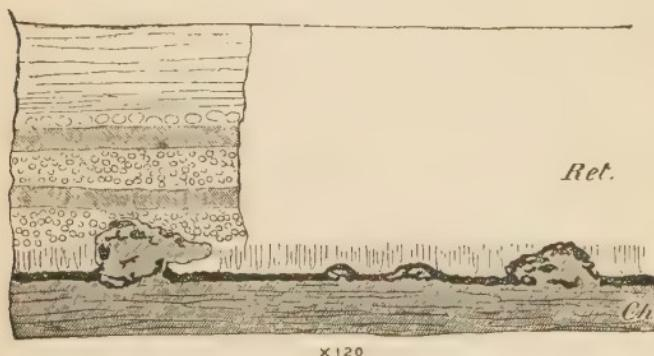

Partial atrophy after syphilitic choroiditis. Minute growths from inner surface of choroid, showing how they disturb the outer layers of the retina.

or its clinical characters. Probably it may result from various forms of choroiditis, and may also be a natural senile change.

Hemorrhages from the choroidal are not so often recognized as those from the retinal vessels, but may be seen sometimes, especially in old people and in highly myopic eyes. They are more abruptly defined and more rounded than retinal hemorrhages, and it is generally possible to recognize the

striation of the overlying retina. Occasionally they are of immense size.

In old persons a form of choroidal disease is met with in which, along with superficial atrophy, the large deep vessels are much narrowed or even converted into white lines quite devoid of blood column, by thickening of their coats (atheroma). This change is seen oftenest near the disk.

#### *Clinical forms of choroidal disease.*

(1.) Numerous discrete patches of choroidal atrophy (sometimes complete, as if a round bit had been punched out; in others incomplete, though equally round and well defined) are scattered about in different parts of the fundus, but are most abundant towards the periphery; or, if scanty, are found only there. They are more or less pigmented, unless the patient's complexion is extremely fair (Fig. 36).

(2.) The disease has the same distribution, but the patches are confluent; or large areas of incomplete atrophy, passing by not very well-defined boundaries into the healthy choroid around, are interspersed with a certain number of separate patches; or there may be no separate patches, but a widely-spread superficial atrophy with pigmentation may occupy a large part of the fundus (Fig. 35, upper part).

These two types of *choroiditis disseminata* run into one another, several different names being used by authors to indicate topographical varieties. Generally both eyes are affected, though not quite equally, and in some cases only one. The retina and disk often, but not always, participate in the inflammation.

Syphilis is almost invariably the cause of symmetrical disseminated choroiditis. The choroiditis generally occurs from one to three years after the primary disease, whether this be acquired or inherited, and seldom later than five years. In a few cases it sets in later.

The discrete variety (Fig. 35, lower part), where the patches, though usually involving the whole thickness of the choroid, are not connected together by areas of superficial change, is the less serious form, unless very large patches are affected. A moderate number of such patches confined to the periphery cause no appreciable damage to sight.

The more superficial and widely-spread varieties, in which the retina and disk are implicated from the first, are far more serious. The capillary layer of the choroid seldom again becomes healthy, and with its atrophy, even if the deeper vessels are not much changed, the nutrition of the retina suffers. The retina passes into a condition of slowly progressive atrophy, often with pigmentation in lace-like patterns and spots (Fig. 41), with a peculiar yellowish and slightly hazy atrophy of the disk ("choroiditic atrophy,"—Gowers), and great shrinkage of the retinal bloodvessels. The state of the retina often finally becomes very like that in true retinitis pigmentosa, and the patient, as in that disease, suffers from marked night blindness. Such cases continue to get worse for many years, and in the end may become practically blind.

Syphilitic choroiditis generally gives rise, at an early date, to opacities in the vitreous; they are either of large size, and easily seen as slowly floating ill-defined clouds, or so minute and so numerous as to cause a diffuse and somewhat dense haziness, no opacities being separately visible. Some of the larger ones may be permanent. In the advanced stages, as in true retinitis pigmentosa, posterior polar cataract is sometimes developed.

There are no constant differences between choroiditis in acquired and in inherited syphilis; in many cases it would be impossible to guess, from the ophthalmoscopic changes, with which form of the disease we had to do. But there is, on the whole, a greater tendency towards pigmentation in the choroiditis of hereditary than in that of acquired syphilis,

and this applies both to the choroidal patches and to the subsequent retinal pigmentation.

In the treatment of syphilitic choroiditis we rely almost entirely on the constitutional remedies for syphilis—mercury and iodide of potassium. Cases which are treated early in the exudation stage are very much benefited in sight by mercury, and the visible exudations melt away very quickly; but I believe that even in these, complete restitution seldom takes place, the nutrition and arrangement of the pigment epithelium and bacillary layer of the retina being quickly and permanently damaged by exudations into or upon the chorio-capillaries (as in Fig. 37). In the later periods, when the choroid is thinned by atrophy, or its inner surface roughened by little out-growths into the retina (Fig. 39), or adhesions and cicatricial contractions have occurred between the two membranes, nothing can be done. A long mercurial course should, however, always be tried if the sight is still failing rather quickly, even if the changes all look old; for in some cases exacerbations of failure take place from time to time, and internal treatment has a marked influence for good. It is well to prescribe, in addition to internal remedies, rest of the eyes in a dark room, and the employment of the artificial leech or of dry cupping at intervals of a few days, for some weeks. But in many cases it is difficult to insure such functional rest, for the patients seldom have pain or other discomfort.

(3.) The choroidal disease is limited to the region of the disk and yellow spot, the central region. There are many varieties of these localized changes.

In *myopia* the elongation which occurs at the posterior pole of the eye very often causes atrophy of the choroid contiguous to the disk, and usually only on the side next the yellow spot. The term posterior staphyloma is used for this form of disease when the eye is myopic, because the atrophy is a sign of posterior bulging of the sclerotic. The term

"sclerotico-choroiditis posterior" is also used. A similar, but narrow and less conspicuous, crescent or zone of atrophy around the disk is seen in some other states without myopia, notably in old persons, and in glaucoma. Separate round patches of complete atrophy ("punched-out" patches), at the central region, occasionally accompany the common myopic changes; they are due to the myopia, and not to syphilitic choroiditis. More commonly in myopia ill-defined partial atrophy is seen about the yellow spot, sometimes with splits or lines running horizontally towards this part from the disk.

Large patches of disease at the yellow spot itself, with much accumulation of pigment, are seen in a few cases, and are, no doubt, generally signs of former choroidal hemorrhage. They cause great central defect of vision. They are commonest in old people. Less marked changes, chiefly of the epithelium, but obvious enough, may follow the absorption of large retinal hemorrhages, and of the white patches in albuminuric retinitis.

In another form of disease we find the central region occupied by a number of very small white or yellowish-white dots, sometimes visible only in the erect image. This form, which in typical cases is very peculiar, is seldom seen excepting in old people, and appears to be almost stationary. The disks are often decidedly pale. When very abundant the spots coalesce, and a certain amount of pigmentation is found. The pathological anatomy and general relations of this disease are incompletely known; it has been clinically described by Hutchinson and Tay, and I have seen many examples of it. It is symmetrical, and the changes may sometimes be mistaken for a slight albuminuric retinitis (see p. 181). There is often incipient cataract, and every cataract case should, when possible, be examined for these choroidal changes. No treatment seems to have any influence.

Single spots of choroidal atrophy of small size, and especially towards the periphery, should, no less than abundant

changes, always excite grave suspicion of former syphilis, and often furnish valuable corroborative evidence of that disease. The periphery cannot be fully examined unless the pupil be widely dilated.

A few small scattered spots of black pigment on the choroid or in the retina, without evidence of atrophy of the choroid, often indicate former hemorrhages. They are seen after recovery from albuminuric retinitis with hemorrhages, and occasionally after blows on the eye; such spots may perhaps sometimes be the result of hemorrhages from violent retching.

(4.) *Anomalous forms of choroidal disease.*—Single, large patches of complete atrophy, with pigmentation and not located in any particular part, are occasionally met with. There is reason to believe that some of them have followed the absorption of tubercular growths in the choroid, while others are the result of single large hemorrhages (p. 164). Single large patches of exudation are also met with, and are perhaps tubercular. *Generalized choroidal disease* in patches sometimes occurs in persons who have certainly not had syphilis. I believe that in most of these the disease is due to numerous scattered hemorrhages into the choroid, sometimes occurring repeatedly at different dates, and leading to patches of partial atrophy with pigmentation. The local cause of the hemorrhage is obscure and the disease often affects only one eye; the cases are generally seen in young adults, and are not peculiar to either sex. They may perhaps be called hemorrhagic choroiditis. Although the changes produced are very gross, some of these patients regain almost perfect sight, a fact, perhaps, pointing to the deep layers of the choroid as the seat of disease. External signs of inflammation are sometimes present, the onset of the disease, or its exacerbations, being sometimes accompanied by considerable pain of a neuralgic kind and by some

redness of the eyeball; but these same symptoms may also be met with in syphilitic choroiditis.

Congestion of the choroid is sometimes spoken of as a condition recognizable by the ophthalmoscope, but unless variations of tint or shade are proved to occur at different times in the same patient, the term as an ophthalmoscopic one is worthless. That active congestion does occur is certain, and it would seem that myopic eyes are especially liable to it, particularly when exposed to bright light and great heat. Serious hemorrhage may undoubtedly be excited under such circumstances. In conditions of extreme anaemia the whole choroid becomes unmistakably pale.

*Coloboma* of the choroid (congenital deficiency of the lower part, from the optic nerve to the ciliary body) is shown ophthalmoscopically by a large surface of exposed sclerotic embracing the disk (which is much altered in form, and may be hardly recognizable), and extending downwards quite to the periphery, where it often narrows to a mere line or chink. The surface of the sclerotic, as judged by the course of the retinal vessels, is often very irregular, from bulging of its floor backwards. The coloboma is occasionally quite small, and limited to the part around the nerve. Coloboma of the choroid is seldom, if ever, seen without coloboma of the iris, though the two are not always of proportionate size.

*Albinism* is accompanied by congenital absence of pigment in the cells of the pigment epithelium and stroma of the whole uveal tract (choroid, ciliary processes, and iris). The pupil looks pink because the fundus is lighted to a great extent indirectly through the sclerotic. Sight is always defective, and the eye photophobic and usually oscillating. Many almost albinotic children become moderately pigmented as they grow up.

## CHAPTER XIV.

## DISEASES OF THE RETINA.

OF the many morbid changes to which the retina is subject, some begin and end in this membrane, such as albuminuric retinitis, and many forms of retinal hemorrhage; in others, the retina takes part in changes which begin in the optic nerve (neuro-retinitis), or in the choroid (choroido-retinitis); very serious lesions also occur from embolism or thrombosis of the central retinal vessels. The retina may be separated ("detached") by blood or other fluids from its attachment to the choroid; and it may also be the seat of malignant growth (glioma) and probably of tubercular inflammation.

In health the human retina is so nearly transparent as to be almost invisible by the ophthalmoscope during life, or to the naked eye if examined immediately after excision. We see the retinal bloodvessels, but the retina, itself, as a rule, we do not see. The main bloodvessels are smaller and much less abundant than those of the choroid; the veins and arteries in general terms form pairs, the veins not being more numerous than the arteries. All the vessels come from or to the optic disk. At the disk capillary anastomoses are formed between the vessels of the retina and those of the choroid and sclerotic. But as no other anastomoses are formed by the vessels of the retina, the retinal circulation beyond the disk is terminal; and, further, as the vessels branch dichotomously and the branches anastomose only by means of their capillaries, the circulation of each consider-

able branch is terminal also. The retinal vessels are derived from the arteria and vena centralis, which run in the trunk of the optic nerve; it is, however, quite common for one or more small branches to be derived from choroidal or scleral vessels which run into the disk and then turn forwards and pass into the retina; but these, like the rest, are terminal. The capillaries, which are not visible by the ophthalmoscope, are narrower and much less abundant (excepting just at the yellow-spot region) than those of the choroid (compare Figs. 34 and 40), their meshes becoming wider and wider towards the anterior and less important parts of the retina. They are most abundant at the yellow-spot region, the only part used for accurate vision; the very centre of this region (*fovea centralis*), however, where all the layers excepting the cones and outer granules are excessively thin, contains no vessels, the capillaries forming fine close loops just around it (Fig. 40).

Fig. 40.



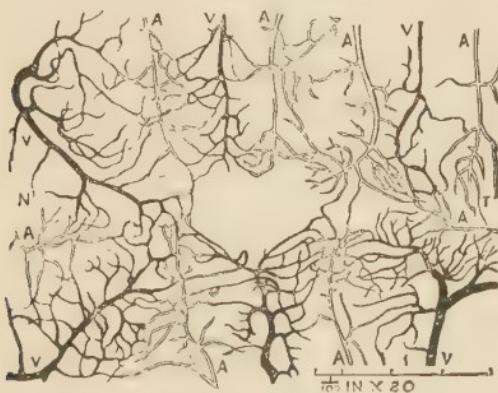

Blood vessels of human retina at the yellow spot. The central gap corresponds to the *fovea centralis*. A. Arteries; V. Veins; N. Nasal side (towards disk); T. Temporal side.

In children, especially those of dark complexion, a peculiar and striking whitish shifting reflexion, or shimmer, is often seen at the yellow-spot region and along the course of the principal vessels. It changes with every movement of

the mirror, and reminds one of the shifting reflection from "watered" and "shot," silk. Around the yellow spot it takes the form of a ring or zone, and is known as the "halo round the macula" (p. 45).

When the choroid is highly pigmented, even if this shifting reflexion is absent, the retina is visible as a faint haze over the choroid like the "bloom" on a plum. Under the high magnifying power of the erect image the nerve-fibre layer of the retina is often visible near the disk, as a faintly marked radiating striation; whilst the sheaths of the large central vessels at their emergence from the physiological pit (p. 44) show many variations in thickness and opacity.

In rare cases the medullary sheath of the optic nerve-fibres, which should cease at the lamina cribrosa, is continued up to, or reproduced at the disk, especially at its margin, and causes the ophthalmoscopic appearance known as "opaque nerve-fibres." This congenital peculiarity may affect the whole circumference of the disk or only a patch or tuft of the fibres; it may only just overleap the edge of the disk, or may extend far into the retina, where even separate islands of it are sometimes seen. It is to be particularly noted that the central part (physiological pit) of the disk is never affected, because it contains no nerve-fibres. The parts affected are pure white, and quite opaque; at the margin of the patch, where the change ceases rather gradually, a fine striation is visible, radiating from the disk like finely-carded cotton-wool; the retinal vessels are sometimes buried in the opacity, sometimes run unobserved on its surface. The deep layers of the affected part of the retina being observed by the opacity, an enlargement of the normal "blind-spot" is the result. It may affect one or both eyes. There is seldom any difficulty in distinguishing this condition from opacity due to neuro-retinitis.

*Ophthalmoscopic signs of retinal disease.*

*Congestion.*—No amount of capillary congestion whether passive or active alters the appearance of the retina; and as to the large vessels, it is better to speak of the arteries as unusually large or tortuous, or of the veins as turgid, or tortuous, than to use so vague a term as congestion. Capillary congestion of the optic disk may undoubtedly be recognized; but even here great caution is needed, and much allowance must be made for differences of contrast depending on the depth of tint of the choroid, for the patient's health and age, and for the brightness of the light used, or, what is the same thing, for the size of the pupil. Caution is also needed against drawing hasty inferences from such slight haziness of the outline of the disk, as may often be seen in cases of hypermetropia, and which is due to accentuation of that natural streakiness caused by the nerve-fibres which has been already referred to.

The only ophthalmoscopic evidence of *active retinitis* is loss of transparency of the retina, and two chief types are soon recognized according as the opacity is diffused, or consists chiefly of abrupt spots and patches. Hemorrhages are present in many cases of retinitis; but they are also common in cases where there is no true inflammation. The state of the disk is subject to much variation, but it seldom escapes entirely in extensive or prolonged retinitis. In a large majority of cases of recent retinitis the visible changes are limited to the central region where the retina is thickest and most vascular.

(1.) The lessened transparency which accompanies diffused retinitis simply dulls the red choroidal reflex, and the term "smoky" is fairly descriptive of it. The same effect is given by slight haziness of any of the anterior media, but a mistake is excusable only when there is diffused mistiness

of the vitreous from opacities which are too small to be seen separately, and the difficulty is then increased because this very condition of the vitreous often coexists with retinitis. A comparison of the erect and inverted images is often useful. If the vitreous is foggy the details of the fundus will be obscured as much or more by the erect image as by indirect examination, because the illumination is often less in the erect image; but if the diffused haze noticed by indirect examination is caused by retinitis, then the erect image will often give a different impression, because the parts are now much more highly magnified, and what before seemed a uniform haze may now show well-marked spotting, or stippling, or streaking. When the change is pronounced enough to cause a decidedly white haze of the retina there is no longer any doubt. The retinal arteries and veins may be decidedly enlarged and tortuous in retinitis, and in severe cases they are generally obscured in some part of their course. These diffused forms are usually caused either by syphilis or embolism.

(2.) The retina generally is clear, but near the yellow spot a number of small, intensely white rounded spots are seen, either quite discrete or partly confluent. When very abundant and confluent they form large, pure white, abruptly outlined patches, often with crenated borders; or some parts may be striated and others stippled.

(3.) A number of separate white patches are scattered about the central region, but without special reference to the yellow spot. They are of irregular shape, quite white, but perhaps striated in parts; they are easily distinguished from patches of choroidal atrophy (p. 161) by their color, the comparative softness of their outlines, and the absence of pigmentation.

In the last two forms, hemorrhages are usually present also. Both are generally associated with albuminuria, but

in rare cases similar changes are caused by cerebral disease. The changes are almost always symmetrical.

(4.) There are numerous hemorrhages with general haziness intensified at places into distinct patches of white or yellowish-white, but not abruptly defined; the retinal vessels are extremely tortuous, and the veins dilated.

(5.) Rarely a single large patch or area of white opacity is seen with softened, ill-defined edges, any retinal vessels that may cross it being obscured. In most cases such a patch of retinitis is caused by choroidal exudation beneath (p. 162).

*Hemorrhage* may take place into any of the retinal layers, and the shape of the blood patches is in great part determined by their position. When blood is effused into the nerve-fibre layer, or is confined by the sheath of a large vessel, it takes a linear or streaked form and structure, following the direction of the nerve fibres; extravasations in the deeper layers are generally rounded or irregular. Very large hemorrhages, many times as large as the disk, sometimes occur near the yellow spot, and probably all the layers then become infiltrated, while sometimes the blood ruptures the anterior limiting membrane and passes into the vitreous.

Retinal hemorrhages may be large or small, single or multiple; limited to the central region or scattered in all parts; linear, streaky or flame-shaped, punctate or blotchy; they may lay alongside of large vessels, or be in no apparent relation to visible vessels. The hemorrhage may, as already mentioned, be the primary change or may only form part of a retinitis or neuro-retinitis. A hemorrhage which is mottled and of dark dull color is generally old. The rate of absorption varies very greatly; hemorrhages after blows are very quickly absorbed, while those depending on rupture of diseased vessels in old people or accompanying albuminuric

retinitis, generally last for months, and leave permanent traces (*see below*).

*Pigmentation of the retina* has been referred to in connection with choroiditis (p. 160). Whenever pigment in the fundus forms long, sharply-defined lines, or is arranged in a mossy or lace-like or reticulated pattern, we may always safely infer that it is situated in the retina, and generally that it is distributed along the sheaths of the retinal vessels (compare Figs. 41 and 40). Pigment in or on the choroid

Fig. 41.



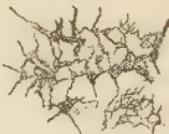

Study of pigment in the retina in a specimen of secondary retinitis pigmentosa, seen from the front (vitreous) surface.

never takes such a pattern; but pigment so arranged is often mingled with round spots or blotches, particularly in cases of choroiditis with secondary affection of the retina. It is true that rounded pigment spots are often situated in the retina, even when no linear or branched figures are present; but such rounded spots in the retina are indistinguishable during life from similar spots on the choroid. In every case where we decide that the retina is pigmented the choroid must be carefully examined for evidences of former choroiditis.

Spots of pigment are not unfrequently left after the absorption of retinal hemorrhages. It is not often difficult to distinguish these spots from the results of choroiditis; they are uniformly black or dark brown, and though sometimes surrounded by a little collar of pale choroid or by some disturbance of the pigment epithelium they are not associated

with any other indications of choroidal disease (compare Choroidal Hemorrhages, pp. 163 and 167).

*Atrophy of the retina*, of which pigmentation, when present, is always a sign, has for its most constant indication a marked shrinking of the retinal bloodvessels and thickening of their coats. When the atrophy follows a retinitis or choroido-retinitis (retinitis pigmentosa, syphilitic choroido-retinitis, &c.) all the layers are involved, and the outer layers (those nearest the choroid) before the inner; but when it is secondary to disease of the optic nerve (optic neuritis, progressive atrophy, and glaucoma) only the layers of nerve-fibres and ganglion cells are atrophied, the outer layers remaining perfect even after many years. A retina atrophied after retinitis often does not regain its full transparency, and if there have been choroiditis the retina remains especially hazy in the parts where this has been most severe.

The disk in atrophy following retinitis or choroido-retinitis always passes into atrophy, but its appearance is often peculiar; pale, hazy, but homogeneous looking, with a yellowish or brownish tint, sometimes described as "waxy" (Hutchinson. See also p. 165).

*Detachment (separation) of the retina*.—As there is no continuity of structure between the choroid and retina, the two may be easily separated by hemorrhage, effusion of fluid, and morbid growths. This result is very seldom caused by primary changes in the retina, but nearly always depends upon disease of the choroid or vitreous. The retina is raised up from the choroid (at the expense of the vitreous, which is proportionately absorbed) like a blister, but always remains attached at the disk and ora serrata, unless as the result of wound or great violence. The depth and area of the separation are subject to great variety. Fig. 42 shows a diagram

matic section of an eye in which the lower section of the retina is separated.

The separated portion is usually far within the focal length of the eye, and is, therefore, visible with great ease in the

Fig. 42.



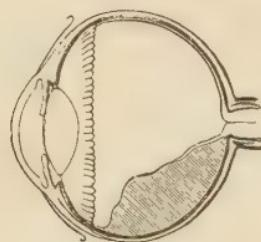

Section of eye with partial detachment of retina.

erect image (p. 46), when it appears as a dark, or gray, or whitish reflexion in some part of the field, the remainder being of the proper red color; the detached part is gray or whitish, because either the retina or the underlying fluid is opaque. With care we are able accurately to focus the surface of the gray reflection, to see that it is folded and to see

Fig. 43.



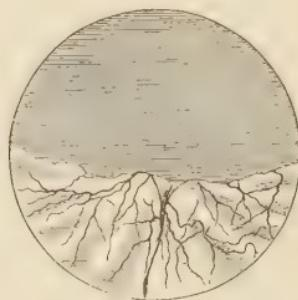

Ophthalmoscopic appearance of detached retina (erect image)  
(after Wecker and Jaeger).

one or more retinal vessels meandering upon it in a tortuous course, and appearing of small size and dark color. If the separation is deep the outline of its more prominent folds

(Fig. 43) can be seen standing out sharply against the red background, and in many cases the folds will flap about when the eye is quickly moved. In extreme cases we can see the detachment by focal light. When the detachment is shallow, the red reflex of the choroid is still seen, and the diagnosis then rests on the observation of whether the vessels become darker, smaller, and more tortuous at any part of the fundus, and upon ophthalmoscopic estimate of the refraction of the retinal vessels (p. 49) at different parts of the fundus, for the detached part will be much more hypermetropic than the rest. It should be added that in very high myopia, a shallow detachment may still lie behind the principal focus, and therefore not yield an erect image without a suitable concave lens. In such cases, and in others where minute rucks or folds of detachment are present, examination by the indirect method will always lead to a right diagnosis, the image of the detached portion not being in focus at the same moment as its surrounding parts, and the vessels always being tortuous.

Deep and extensive detachment is often associated with opacities in the vitreous or lens, or with iritic adhesions, all or any of which conditions militate very much against the conclusive application of the above tests, for the full use of which a dilated pupil is often essential. (For the causes of detachment, *see* Injuries, Myopia, Tumors.)

#### *Clinical forms of retinal disease.*

The symptoms of the different forms of retinal disease relate only to the failure of sight which they cause, and this may be either general or confined to a part of the field, according to the nature of the case. Neither photophobia nor pain occurs in uncomplicated retinitis.

*Syphilitic retinitis* is generally associated with and secondary to choroiditis (p. 165), but in some cases no change

can be demonstrated in the choroid, and the retinitis, though apparently quite the same, is assumed to be primary. The vitreous in this disease, as in syphilitic choroiditis, is often hazy, and the opacities are sometimes seated very deeply, just in front of the retina. The changes are those of diffuse retinitis ( (1) p. 173), with slight "smoky" haze, often confined to the yellow spot or disk region, but in bad cases passing into a whiter mistiness, and extending over a much larger region ; sometimes long branching streaks or bands of dense opacity are met with, and hemorrhages may occur. The disk is always hazy, and at first decidedly too red, while the retinal vessels, both arteries and veins, are somewhat turgid and tortuous. In a few the disk becomes opaque and swollen (neuritis). At a late period in unfavorable cases the vessels shrink slowly, almost to threads, and the retina often becomes pigmented at the periphery.

Syphilitic retinitis is one of the secondary symptoms, seldom setting in earlier than six, or later than eighteen, months after the primary disease. It occurs in congenital as well as acquired syphilis. It generally attacks both eyes, though often with a short interval. Its onset is often rapid, as judged by its chief symptom, failure of sight, and it may be stated that, as a rule, the degree of amblyopia is much greater than would be expected from the comparatively slight visible changes. It is essentially a protracted disease, always lasting for months, and showing a remarkable tendency for many months to repeated and rapid exacerbations after temporary recoveries, but with a tendency to get worse rather than towards spontaneous cure. Its onset is sometimes attended by pain. One of the early symptoms is often a "flickering" before the sight, and this with the history of variations lasting for a few days, and in later stages the presence of marked night-blindness, often lead to a correct surmise before ophthalmoscopic examination. There is, however, nothing pathognomonic in any of the symptoms.

Mercury produces most marked benefit, and when used early it permanently cures a large proportion of the cases; but in a number of cases, perhaps in those where there is most choroiditis, the disease grows slowly from bad to worse for several years, in spite of very prolonged mercurial treatment. Of the efficacy of prolonged disuse of the eyes, and of local counter-irritation or depletion, strongly recommended by many authors, I have had but little experience. In the rebellious cases it might be worth while to try the subcutaneous administration of mercury.

*Albuminuric retinitis (neuro-retinitis).*—The changes are strongly marked, and so characteristic that it is possible, in most cases, to say from an ophthalmoscopic examination alone that the patient is suffering from chronic kidney disease.

The earliest change (the stage of œdema and exudation) is a general haze of a dull or grayish tint in the central region of the retina, generally with some retinal hemorrhages, and with or without haze and swelling of the disk. In this stage there is nothing quite characteristic; the sight is often unimpaired, and so the cases are seldom seen by ophthalmic surgeons till a few weeks later, when the translucent, probably albuminous exudations into the swollen retina have passed into fatty or fibrinous degeneration, affecting both the nerve-fibres and connective tissue of the retina.

In this condition, the second stage, we find a number of pure white dots, spots, or patches, in the hazy region, and especially grouped around the yellow spot; their peculiarity is their pure opaque white color, which is almost glistening when the spots are small and round. When not very numerous they are almost confined to the yellow spot region, from which they show a tendency to radiate in lines; when very small and scanty they may be overlooked, unless we employ the erect image; but in most cases large easily seen patches are formed by the confluence of small spots, and

the borders of these patches are striated, crenated or spotted. Again, in a few we find none of the small, round, bright dots, nor any large confluent areas, but a number of separate white patches, of moderate size (perhaps a quarter as large as the disk) and irregular shape ((3), p. 174). In this stage the disk is generally hazy and somewhat swollen, especially just at its margin, and the retina, as judged by the undulations of its vessels, and confirmed by post-mortem examinations, is much thickened. Hemorrhages are generally present in greater or less number, and occasionally constitute the most marked feature of the case; they are usually striated. Sometimes an artery is seen sheathed by a dense white coating.<sup>1</sup> In another group neuritis (p. 220) is the most marked change, though some bright white retinal spots are always to be found by careful examination.

The natural tendency is towards absorption of the fatty deposits and extravasations, and return to a more or less healthy state with improvement of sight—the third stage, or stage of absorption and atrophy. In the course of several months the white spots diminish in size and number until only a few very small ones are left near the yellow spot, with, perhaps, some residual haze; the blood-patches are slowly absorbed, often leaving pigment spots, and the retinal arteries may be shrunken. In cases of moderate severity almost perfect sight is restored. But when the optic nerve suffers severely (severe neuritis), or if the retinal disease is excessive and attended by great œdema, sight either improves very little, or, as the disk and retina pass into atrophy and the retinal vessels shrink, almost total blindness comes on. Such a condition may easily be mistaken for atrophy after cerebral neuritis; but the presence of a few minute bright dots at the yellow spot, or of some scattered pigment spots

<sup>1</sup> An excellent illustration of this is given in Dr. Gowers's 'Medical Ophthalmoscopy,' pl. xii, fig. 1.

left by extravasations, or of some superficial disturbance of the choroid near the yellow spot, will generally lead to a correct inference (p. 176).

In the cases attended by the greatest swelling and opacity of retina and disk ("inflammatory form") death often occurs before retrogressive changes have taken place (Gowers).

Albuminuric neuro-retinitis is always symmetrical, but seldom quite equal in degree or in final result in the two eyes. In extreme cases it causes detachment of the retina. In rare cases the renal disease causes choroiditis and iritis.

The kidney disease in the malady under consideration is always chronic. The retinitis may occur in any chronic nephritis, and in the albuminuria of pregnancy. Whatever be the form of the kidney disease, the retinitis seldom occurs without other signs of active kidney mischief, such as headache, vomiting, and loss of appetite, and often anasarca. The quantity of albumen varies very much. In the absence of anasarca the symptoms are often put down to "biliousness," and such persons seek advice first on account of their failing sight, when the ophthalmoscope leads to the correct diagnosis. Many of the best marked cases of albuminuric retinitis occur in the albuminuria of pregnancy, and the prognosis for sight is good in many of these if the symptoms come on late in the pregnancy. On the other hand, some of them (probably cases of old kidney disease) do very badly, and pass into atrophy of the nerves. A second attack of retinitis sometimes occurs in connection with a relapse of renal symptoms.

(For the changes which occur in the retina in some other chronic general diseases, diabetes, pernicious anaemia, and leucocythaemia, see Chapter on Etiology.)

The term *Retinitis hemorrhagica* has been given to certain rare cases, where very numerous small linear or flame-shaped hemorrhages, situated, therefore, in the nerve-fibre layer, are found all over the fundus, usually in only one eye, and

with rapid onset. The patients are often gouty. Thrombosis of the trunk of the vena centralis retinae has been suggested as the determining cause of the bleeding.<sup>1</sup>

Other cases are seen where extravasations, varying much in size, number, and shape, are scattered in different parts of the fundus of one or both eyes. Some of them are probably allied to the above, but often the nature of the case is obscure, or the hemorrhages are related to senile degeneration of vessels. Such cases are often called *retinitis apoplectica*.

Lastly, in an important group a single very large extravasation occurs from rupture of a large retinal vessel, probably an artery. The hemorrhage generally occupies the yellow spot region; in process of absorption it becomes mottled, the densest parts remaining longest, and, if seen in that condition for the first time, the case may be taken for one of multiple hemorrhages. These large hemorrhages cause great defect of sight, which comes on in an hour or two, but not with absolute suddenness. Absorption, in all the groups of cases just mentioned, is very slow.

Hemorrhages may occur from blows on the eye. They are usually small, and quickly absorbed, differing in the latter respect very much from the cases before described.

*Embolism of the central artery* of the retina, or of one or more of its main divisions, gives rise to a retinitis so peculiar that its cause can in most cases be recognized at once if it be recent; whilst in old cases the appearances, taken with the history, always lead to a right diagnosis.

The leading symptom is the occurrence of an instantaneous defect of sight, which the patient finds on trial to be seated in one eye, or sometimes he thinks that one eye has suddenly become "shut," the blindness being as sudden as that from quickly closing the lids; but whether the defect

<sup>1</sup> Hutchinson.

amounts to absolute blindness or not, depends on the position and size of the plug, and on other circumstances. In any case, owing to the temporary establishment of collateral circulation by the capillary anastomoses at the disk (p. 170), the patient often notices an improvement of sight a few hours after the occurrence. But this improvement is only very slight, for the collateral channels are utterly insufficient to meet the demand quickly; nor is it often permanent, because the retina suffers very quickly from the almost complete stasis, oedema and inflammation rapidly setting in, and leading to permanent damage. The changes are always greatest in the thickest, most vascular, and functionally most important part, viz., around the yellow spot and near the disk.

If the case is seen within a few days of the occurrence the red reflex of the choroid around the yellow spot and disk is quite obscured, or partially dulled, by a diffused and uniform white mist. The opacity is greatest just around the centre of the yellow spot, where the retina is very vascular (Fig. 40), and where its cellular elements (ganglion and granule layers) are more abundant than anywhere else; but at the very centre of the white mist a small, round, red spot is seen, so well defined that it may be mistaken for a hemorrhage; it is really the *fovea centralis*, where the retinal layers are so thin that the choroid continues to shine through it when the surrounding parts are opaque; it is spoken of by authors as the "cherry-red spot at the macula lutea." This appearance is never seen except after sudden arrest of arterial blood supply, as by embolism or thrombosis of the arteria centralis, or perhaps sudden hemorrhage into the optic nerve compressing the vessels, and of these causes embolism appears to be the commonest. The haze surrounds and generally affects the disk also, the latter being too red if seen within a day or so of the occurrence, but soon becoming pale. The small veins in the yellow-spot region often stand out with great distinctness, partly because enlarged by stasis, and partly

from contrast with the white retina on which they lie. Small hemorrhages are often present in the hazy retina. The larger retinal vessels, both arteries and veins, are more or less diminished at and near the disk, the arteries in the most typical cases being reduced to mere threads, while both arteries and veins are sometimes observed to increase in size as they recede from the disk. The retinal arteries are not always extremely shrunken in cases of embolism, the variations depending upon the position and size of the plug, upon whether it causes complete occlusion or not. The sudden and complete failure of supply to a retinal arterial branch is sometimes followed by its emptying and shrinking to a white cord almost immediately, whilst in other cases a large artery may be little, if at all, altered in size, although its blood column is quite stagnant, as is proved by the impossibility of producing pulsation in it by the firmest pressure on the globe, whilst the other branches respond perfectly to this test. In other cases, again, this pressure test, which showed blockage of some or all branches shortly after the onset, indicates perfectly restored communication a few days later, without any visible evidence of collateral circulation.

In from one to about four weeks the cloudiness clears off, and the disk passes into moderately white atrophy. The arteries, or some of them (according to the position of the plugging), will perhaps be easily seen as white lines instead of blood columns; or they may be only considerably reduced in size, but still pulsating easily on pressure.

Sight is always extinguished, or only perception of large objects remains, whatever be the final state of the blood-vessels. In the rare cases, where a single embolus passes beyond the disk, and is arrested in a branch at some distance from it, the changes are confined to the corresponding section of the retina, and a limited defect of the field is the only result.

It is scarcely necessary to say that no treatment can be of any use in cases of lasting occlusion of the retinal arteries.

In certain rare cases where instantaneous blindness of both eyes has been associated with extremely diminished arteries ("ischæmia retinæ"), iridectomy has been followed by return of sight; lower tension causing re-establishment of circulation. These cases generally occur after whooping-cough.

*Retinitis pigmentosa* is a very slowly progressive symmetrical disease, leading to atrophy of the retina with great contraction of its vessels, and accompanied by the collection of black pigment in its layers and around the blood-vessels, and by secondary atrophy of the disk. Slowly progressive deafness sometimes accompanies the disease.

The earliest symptom is inability to see well at night, or by artificial light (night-blindness, hemeralopia) and contraction of the visual field; and these defects may reach a high degree, whilst central vision remains excellent in bright daylight. The symptoms are noticed at an earlier stage by patients in whom the choroid is dark and absorbs much light.

Ophthalmoscopic examination in a case where these symptoms have been present for some years shows the following changes:—(1) At the equator or periphery a greater or less quantity of pigment arranged in a reticulated or linear manner (Fig. 41), often mingled with small dots; (2) in advanced cases there is evidence of removal of the pigment epithelium, but never any patches of choroidal atrophy; (3) the pigment is always arranged in a belt, which is in general terms uniform, the pigment being most crowded at its centre and thinning out towards its anterior and posterior borders; (4) the changes are always symmetrical, and the symmetry is very precise. These appearances are quite characteristic of true retinitis pigmentosa. In addition we find (5) diminution in size of the retinal blood-vessels, the arteries in advanced cases being mere threads; (6) a peculiar hazy, yellowish, "waxy" pallor of the optic disk (p. 177); (7) sometimes the pig-

mented parts of the retina are very decidedly hazy. These later changes, however, are found in many cases of late retinitis consecutive to choroiditis, and are peculiar to the present malady ; (8) posterior polar cataract and disease of the vitreous are often present in the later stages.

The disease generally progresses slowly to almost complete blindness ; but it may come to a standstill after progressing to a certain point. The quantity of pigment visible by the ophthalmoscope is very different in different cases of about equal duration, and is not in direct relation to the defect of sight. Cases occur which certainly belong to the same category in which no pigment is visible during life, the retina being merely hazy, and in one such case microscopical examination revealed abundance of minutely divided pigment (Poncelet).

The pathogenesis of the disease is not finally settled ; it is at present doubtful whether there is from the first a slow sclerosis of the connective-tissue elements of the retina, with passage inwards of pigment from the pigment epithelium, or whether the disease begins in the superficial layer of the choroid and the pigment epithelium.

It generally begins in childhood or adolescence ; but a few cases of apparently recent origin are seen in quite aged persons, and a few are considered to be truly congenital. Its cause is obscure. It is undoubtedly strongly heritable, and many excellent observers believe that it is really produced by consanguinity of marriage, either between the parents, or between near ancestors, of the affected person. Many of its subjects are of full mental and bodily vigor ; but others are badly grown and intellectually defective. Although want of education, as a consequence of defective sight and hearing, may sometimes account for this result, we cannot thus explain the various defects and diseases of the nervous system which are not unfrequently noticed in kinsmen. That the subjects of this disease should be discouraged from marry-

ing is sufficiently evident, for there is no doubt that it is strongly heritable.

No treatment has any influence on its course.

Complications such as cataract and myopia are not uncommon and must be treated on general principles, but it is very rarely that we have to extract a cataract.

There are cases in which great difficulty is experienced in distinguishing widely-diffused and superficial choroiditis, with secondary pigmentation of retina and waxy atrophy of the disk, from true retinitis pigmentosa. The question will generally relate to cause, as between retinitis pigmentosa proper and choroido-retinitis from syphilis (especially inherited syphilis) (p. 165). But other cases of choroido-retinal disease occur, which though easily distinguishable from retinitis pigmentosa are, like it, related to some general disease of the nervous system in the patient or his parents, and are not due to syphilis.

#### FUNCTIONAL DISEASES OF THE RETINA.

*Functional night blindness* (endemic hemeralopia, moon-blindness) is caused by temporary exhaustion (partial anaesthesia) of the retina from prolonged exposure to diffused bright light.

The circumstances under which it comes on are always such as imply not only great exposure to light, but lowered nutrition of the system. Possibly its actual cause may be some constant defect in diet, such as want of fresh meat or vegetables. Sleeping with the face exposed to bright moonlight is believed to help in its production. Thus it is commonest in sailors after a long voyage with hardships in the tropics, and in soldiers after long marching in hot countries (bright sun), and is occasionally seen in large schools and poorhouses even in our own country. In some countries it is prevalent every year in Lent, when no meat is eaten, and

again in harvest time. The disease is rare in our country, the sporadic cases that come under notice being generally in sailors just returned from sea, often with a history of scurvy; but scattered cases occur in the resident population, usually in children. A peculiar change is sometimes seen in the presence of two little dry patches on the conjunctiva, at the inner and outer border of the cornea. They consist of a film of fatty or sebaceous matter, with epithelial scales, and are said sometimes to contain air-bubbles. Whatever may be the mode of their production, they are not essential to this disease, being seen occasionally in other conditions. This form of night blindness causes no ophthalmoscopic changes. It is always quickly cured by protection from bright light and by improvement of the general health. The efficacy of protecting the retina from the exhausting effect of light is shown by the fact that bandaging one eye during the daytime has been found to restore its function sufficiently for useful sight during the ensuing night's watch, the unprotected fellow-eye remaining as defective as ever.

*Snow-blindness* (or *ice-blindness*) appears to be essentially the same disease, with the superaddition of conjunctival congestion, throbbing pain, and photophobia, and sometimes of ecchymoses into the conjunctiva. These changes are thought to depend, in some measure at any rate, on the effect of the rarefied atmosphere in which, in mountaineering cases, the exposure occurs. It may be suggested that the local effect of the intense cold on the conjunctiva may take a large share in the result by paralyzing the vessels, and leading to their over-distension as soon as a warmer climate or warm room is reached. Snow-blindness is effectually prevented by wearing dark-colored glasses.

Under the name of *Hyperæsthesia of the retina*, or of the optic nerve, cases are described in which, together with a varying degree of intolerance of light, there is irritability and want of endurance of the ciliary muscle (accommodative

asthenopia), with some conjunctival irritability; lastly, in some cases there is a degree of weakness of the internal recti (muscular asthenopia). It must be added that this assemblage of symptoms is often independent of any considerable error of refraction.

Of the three principal factors, undue sensitiveness of the retina, irritability of conjunctiva and cornea (hyperæsthesia of fifth nerve), and deficient endurance of the ciliary muscle, any one may be more pronounced than the others, although all three are distinctly present in every case. The rather vague term *asthenopia*, meaning weakness of the eyes under various circumstances, is, with few exceptions, less misleading than any more precise term. The mutual relations of the optic nerve, the fifth nerve, and the motor nerves of the ciliary muscle to each other are complex, and we cannot go into greater detail here than to say that, given a certain state of nervous system, which we may describe as impressionable or irritable or hyperæsthetic, over-stimulation of any one of the three will set up a hyperæsthetic state of the other two.

The symptoms complained of are most commonly a certain degree of photophobia and irritability of the eyes from exposure to wind, dust, heat, and other local irritants, with inability to continue their use for long together at any near work (sewing, reading, etc.).

To these are often added a sense of "dazzling" and the presence of muscæ, also pain at the back of the eyes, frontal headache, and sometimes neuralgic pain in other parts supplied by the first division of the fifth nerve. The symptoms are generally worse on first waking in the morning, and again after the day's work, and are liable to vary much with the state of the patient's health. Such symptoms, often lasting for months, give rise to great discomfort, and often to serious apprehensions on the part of the patient and his friends that he will become blind, or that he must give up his occupation.

*Causation.*—A morbid sensitiveness of the nervous system is always present. The patients are seldom either children or old people. The majority are women, either young or not much past middle life, often markedly hysterical, and at the same time of feeble circulation. If men they are emotional, apt to attach great importance to minute symptoms of all kinds, and often somewhat hypochondriacal. To such predispositions some local cause is generally added, and the commonest is close application either at needle-work, reading, or writing; sometimes working on bright colors, or at glittering or moving objects, is thought to be especially injurious. In other cases we find only a very moderate use of the eyes, but get a history of some ophthalmia (generally phlyctenulae or superficial ulcers) years ago, which seems to have left the fifth nerve in an unstable condition.

*Treatment.*—The refraction should always be carefully tested, and any error corrected by suitable spectacles, which may often with advantage be smoke-colored; plain colored glasses are generally useful if no error of refraction exists. Glasses, however, will not cure the disease, and we must be on our guard against promising too much benefit from their use. The next thing is to assure the patient that there is no ground for serious alarm, and that the symptoms, if not immediately curable, will gradually lessen in severity, and finally cease; that in the mean time he must follow such general directions as will alleviate him most, must abstain from thinking about his eyes, but that he need not be idle. The next local measures will be to have a good steady artificial light (not flickering), and shade it so as to keep the light and heat from striking directly on the eyes, for it seems that heat is often as efficient as light in bringing on the symptoms in the evening. The free use of cold water to the eyes, or the more sparing employment of various weak astringent lotions are often useful. The patient will always tell us that he is much better after resting the eyes for a day

or two, and this fact must be utilized by encouraging out-of-door exercise, and only moderate use of the eyes. General measures must be taken according to the indications, especially in reference to any ovarian, uterine, or digestive troubles, or to sexual exhaustion in men.

*Color-blindness* may be congenital or acquired. In the latter case it is symptomatic of some disease of the optic nerve. It also occurs as one of the symptoms in certain functional disorders (*hysterical amblyopia*).

Congenital color-blindness is not often identified unless specially looked for. According to recent and extended researches in various countries a proportion varying from about 3 to 5 per cent. of the males are color-blind in greater or less degree. There is reason to believe that it is commoner in the lower classes than amongst those who are better educated. These facts show the importance of carefully testing all men whose employment renders good perception of color indispensable, such as railway signalmen and sailors. Color-blindness is usually partial, *i. e.*, for only one color, but is occasionally total. The commonest form is that in which green is confused with various shades of gray and of red (*green-blindness, red green-blindness*) ; blindness for blue and yellow is very rare. The blindness may be incomplete, perception of red, *e. g.*, being merely enfeebled, and bright reds being recognized; or it may be complete for all shades and tints of that color. Congenital color-blindness is very often hereditary, but nothing further is known of its cause. It is scarcely ever seen in women. The acuteness of vision (*i. e.*, perception of form) is normal; it always affects both eyes.

The detection of color-blindness, either congenital or acquired, is easy, if, in making the examination, we bear in mind the two following points already referred to at p. 33. Many persons with perfect color *perception* have a very imperfect knowledge of the *names* of the various colors, and

appear color-blind if asked to name them. Secondly, the really color-blind are often ignorant of the fact, having learnt to compensate for their defect by attending to other properties commonly associated with the color of the objects which most concern them, more particularly differences of *shade*. Thus a signalman may be color-blind for red and green, and yet may, as a rule, correctly distinguish the green from the red light, because one appears to him "brighter" than the other. The quickest and best way of avoiding these fallacies has been mentioned at p. 33. Certain standard colored wools are given to the patient without being named, and he is asked to choose from the whole mass of skeins of wool all that appear to him of nearly the same color and shade (no two being in reality exactly alike). If, for example, he cannot distinguish green from red he will place the green test skein side by side with various shades of gray and red. Wilful concealment of color-blindness is impossible under this test if a sufficient number of shades be used.

It may here be noted that the normal visual field is not of the same size for all colors, violet, green, and red having the smallest field, and blue the largest; next, that with diminished intensity of light, some colors are less easily perceived than others, red being the first to become indistinguishable, and therefore requiring for perception the strongest light, blue persisting longest, *i. e.*, being perceived under the lowest illumination. In congenital color-blindness, as we have seen, red green-blindness is the commonest form; and in cases of amblyopia from commencing atrophy of the optic nerve green and red are almost always the first colors to fail, blue remaining last.

## CHAPTER XV.

## DISEASES OF THE VITREOUS.

THE vitreous humor is nourished by the vessels of the ciliary body, of the retina, and of the optic disk, and probably is indirectly influenced by the state of the choroid also. In many cases disease of the vitreous can be proved during life to be associated with (and dependent on) disease of one or other of the structures named; it is seldom if ever primary except as a senile change.

Thus, in connection with various surrounding morbid processes, the vitreous may be the seat of inflammation acute or chronic, general or local, and of hemorrhage. It may also degenerate, especially in old age; its cells and solid parts, undergoing fatty degeneration, become visible as opacities, whilst its general bulk becomes too fluid. The only change which we can directly prove in the vitreous during life is loss of transparency from the presence of opacities moving, or more rarely fixed, in it; but from the freedom and quickness of their movements, some idea may be formed of the consistence or degree of fluidity of the main bulk.

Opacities in the vitreous may take the form of large dense masses, as from abundant recent bleeding, or of membranes like muslin, crape, "bee's wings" of wine, bands, knotted strings, or isolated dots; and they may be either recent, or the remains of long antecedent exudations or hemorrhages. Again, the vitreous may become more uniformly misty, owing to the diffusion of numberless small points of opacity, sometimes too minute to be separately visible.

Opacities in the vitreous are usually detected, with great ease, by direct ophthalmoscopic examination at from 10" to 18" from the patient, but are generally situated too far forward (*i. e.*, too far within the focus of the lens-system) to be seen clearly at a very short distance (p. 47). By asking the patient to move his eye sharply and fully from side to side and up and down, the opacities will be seen against the red ground as dark figures, which continue to move after the eye has come to rest; they are thus at once distinguished from opacities in the cornea or lens, or from dimly-seen pigment spots at the fundus, which move only whilst the eye moves. The opacities in the vitreous move just as solid particles and films move in a bottle after the bottle has been shaken, and the quickness and freedom of their movement in the one case as in the other depends very much on the limpidness or the viscosity of the fluid. Whenever opacities in the vitreous pass across the field quickly and make wide movements we may be sure that the humor is too fluid; and the contrary may be concluded when they move very lazily. In some cases only one or two opacities may be present, and may only come into view now and then. Such movable opacities obscure the fundus both by direct and indirect ophthalmoscopic examination, in proportion to their size, density, and position; a few isolated dots scarcely affect the brightness of the ophthalmoscopic image.

Opacities may also lie quite in the cortex of the vitreous, and be so attached to the retina or disk as to have no independent movement. These are generally single, are found lying either over or near to the disk, and may be the result either of inflammation or of hemorrhage; they are often membranous, more rarely globular, and not perfectly opaque. Such an opacity should be suspected when by indirect ophthalmoscopic examination, a localized haze or blurring is seen over some part of the disk or its neighborhood. It is to be looked for by the direct method with the eye at rest,

when by carefully focussing (accommodating) for the particular part which appeared hazy, the opacity will come sharply into view without a correcting lens, the observer being at a greater or less distance according to its depth. If the eye be hypermetropic a convex correcting lens may be necessary, and if considerably myopic a concave. The kind of refraction must therefore be known in order to make this examination properly (pp. 39 and 47). Densely opaque white membranes may also form over the disk or upon the retina, whose nature and situation is diagnosed in the same way.

Diffused haziness of the vitreous causes, in a corresponding degree, dimness of outline and darkening of all the details of the fundus, which look as if they were seen through a thin smoke. The disk, in particular, appears red, without really being so. Very much the same appearances may be due to diffused haze of cornea or of the lens, the presence of which will, of course, have been excluded by focal illumination. There are cases, however, where the quantity of light which reaches and returns from the fundus is but little diminished, and where, nevertheless, no details whatever can be seen, even indistinctly, by the most careful examination. Probably, in such a case, the light is scattered by innumerable little particles, each of which is transparent, so that though very little light is absorbed, it is all distorted and broken up, as in passing through ground glass or white fog, or a partial mixture of fluids of different densities, such as glycerin and water. This appearance is found chiefly in syphilitic choroido-retinitis, in which diffuse inflammation of the vitreous (infiltration with cells) is known to occur. It is not always easy, nor indeed possible, to distinguish with absolute certainty between diffuse haze of the vitreous and diffuse haze of the retina (p. 173).

Crystals of cholesterine sometimes form in a fluid vitreous, and are seen with bright illumination as minute dancing

golden spangles when the eye moves about (*sparkling synchysis*). They proportionately obscure the fundus. Large opacities just behind the lens may be seen by focal light in their natural colors, and hemorrhage may be detected in this way. In rare cases minute growths consisting chiefly of bloodvessels form on the retina and project into the vitreous; they are rather curiosities than of practical importance.

*Parasites (cysticercus)* occasionally come to rest in the eye, and in development penetrate into the vitreous; they are rarely seen in England, but are commoner on the Continent. Very rarely a foreign body may be visible in the vitreous.

The following are the conditions with which disease of the vitreous is most commonly associated:—

(1.) Myopia of high degree and old standing; the opacities move very freely, showing fluidity of vitreous, and are sharply defined. They are often the result of former hemorrhage.

(2.) After severe blows, causing rupture of the choroid or of some vessels in the ciliary body. When recent the blood can often be seen by focal light, and if very abundant it so darkens the interior of the eye, that nothing whatever can be seen with the mirror.

(3.) After perforating wounds the opacity will be blood if the case be quite recent. Lymph or pus in the vitreous at the inner surface of the wound gives a yellow or greenish-yellow color, easily seen by focal light or even by daylight (p. 121).

(4.) In rare cases large dense opacities from hemorrhage, occur spontaneously in eyes not myopic. Such cases are serious because relapses occur, and detachment of retina may come on. The subjects are generally young adults, and the cause obscure (compare Choroiditis, p. 168).

In all of the above cases detachment of the retina is likely

to occur sooner or later, and if present the difficulty of diagnosis as between the two conditions may be considerable (p. 179).

(5.) Syphilitic choroiditis and retinitis. There is often diffuse haze, in addition to large slowly floating opacities. The change here is due to inflammation, and the opacities may entirely disappear under treatment.

(6.) Some cases of cyclitis and cyclo-iritis (p. 119).

(7.) In the early stage of sympathetic ophthalmitis. The opacities are inflammatory.

(8.) In various cases of old disease of choroid, usually in old persons and without proof of syphilis. No doubt many of these indicate former choroidal hemorrhages.

(9.) The vitreous is believed to become repeatedly and quickly hazy in the active stages of glaucoma. The point is difficult to settle clinically, because the cornea and aqueous are nearly always, and the lens often, hazy at the same time : and the opportunity of making pathological examination of specimens of uncomplicated, recent glaucoma, with active symptoms, scarcely occurs. The vitreous, however, is known to be more viscid than normal in some glaucomatous specimens, and to be partially liquefied in others ; a change of transparency is, therefore, highly probable.

---

## CHAPTER XVI.

### GLAUCOMA.

GLAUCOMA is a peculiar and very serious disease, of which the pathognomonic objective symptom is increased tightness of the eye capsule (sclerotic and cornea), "increased ten-

sion ;" all the other phenomena peculiar to the disease, depend upon this change. The disease is much commoner after middle life, when the sclerotic begins to get less distensible, than before that period ; and it is commoner in hypermetropic eyes, where the sclerotic is thicker, than in myopic eyes, where it is thinned by elongation of the globe.

Glaucoma may be primary, coming on in an eye apparently healthy, or the subject of some disease, such as simple senile cataract, which has no influence whatever on the glaucoma. It may also be secondary, caused by some still active disease of the eye, or by conditions which have been left from some previous disease, such as iritis. It is always important and seldom difficult to distinguish between primary and secondary glaucoma, but now and then it is not easy to say whether some other concurrent process, such as iritis, is its cause or its consequence.

Glaucoma differs in severity and rate of progress from the most acute to the most chronic and insidious form. But in every form it is always a progressive disease, and unless checked by treatment always goes on to permanent blindness. It generally attacks both eyes, though not simultaneously, the interval varying from a few days to several years.

It is customary to speak of primary glaucoma as either acute, subacute, or chronic ; and this division, though arbitrary, is useful in practice. But we must remember that many intermediate forms are found, and that the same eye may, at different parts of its history, pass through each of the three conditions. It may, indeed, be here observed that acute and subacute outbursts are generally preceded by a so-called "premonitory" stage, in which the symptoms are not only chronic and mild, but remitting ; the intervals between these little attacks becoming shorter and shorter, till at length they become continuous, and the glaucomatous state is fully

established. Rapid increase of presbyopia, shown by the need for a frequent change of spectacles, is said to be a common premonitory sign ; it is probably often overlooked.

*Chronic glaucoma* sets in with a cloudiness of sight, a "fog" liable to variations, and often quite clearing off for days, or even weeks ("premonitory stage"). But in some cases, so far as the patient knows, the failure is steady, with no variations or remissions, from first to last. During the attacks of "fog" artificial lights seem surrounded by colored rings ("rainbows" or "halos"), which are to be distinguished from those due to mucus on the cornea in chronic conjunctivitis. The attacks of fog are often noticed only after long use of the eyes, as in the evening, the sight being much better in the early part of the day. The defect of sight is to be distinguished from that caused by incipient nuclear cataract, or by disease of the optic nerve, syphilitic retinitis, or attacks of megrim. Even when the sight has become permanently cloudy, complete recovery no longer occurring between the attacks, variations still take place and form a marked feature. Usually there is neither pain nor congestion at any time.

If we see the patient during one of the brief early fits of cloudy sight, or after the fog has settled down permanently, the following changes will be found. A greater or less defect of sight in only one eye or unequal in the two and not remedied by glasses ; the pupil a little larger and less active than its fellow. The anterior chamber is sometimes shallower, and there may be a slight dulness of the front of the eye from steaminess of the cornea, or more often from haze of the aqueous, and some engorgement of the vessels which perforate the sclerotic at a little distance from the cornea. The tension will be increased (usually about + 1) and the field of vision may be contracted, especially on the nasal side.

The optic disk will be found normal, pale, or sometimes congested, in early cases ; pale and cupped (pp. 204-5) at

a later stage. The cupping usually occupies the whole surface, but sometimes takes the form of a central depression, indistinguishable from a large steep-sided physiological cup (p. 44). There may be spontaneous pulsation of the arteries on the disk or of the veins ; or arterial pulsation, if not spontaneous, will be produced by very slight pressure on the eyeball. If the case, although quite painless and free from congestion, is of old standing, there will often be greater increase of tension, the cornea will be more dim, the pupil considerably dilated, the lens often hazy, the field of vision greatly contracted, and acuteness of vision extremely defective. In nearly all cases of glaucoma the temporal part of the field (nasal part of the retina) retains its function last ; and in advanced cases the patient will often himself say, or show by the position in which he places things, that he sees only in this direction.

An eye in which the above symptoms have set in may progress to total blindness in the course of months or one to two years without a single "inflammatory" symptom, without either pain or redness—*chronic painless glaucoma (glaucoma simplex)* ; and since the lens often becomes partially opaque, assuming a grayish or greenish hue, cases of chronic glaucoma are sometimes mistaken for senile cataract.

But more commonly, in the course of a chronic case, we find periods of pain and congestion, with more rapid failure of sight ; or the disease sets in with "inflammatory" symptoms at once. Indeed, the commonest cases are those of *subacute glaucoma*, where, in addition to the symptoms enumerated above, we find dusky reticulated congestion of the small and large episcleral vessels in the ciliary region, with pain referred to the eye, to the side of the head, or down the nose, and rapid failure of sight. The increase of tension, steaminess of cornea, dilatation and sluggishness of pupil, and shallowing of the anterior chamber, are all more

marked than is usual in chronic cases; and the haze of the media is too great to allow a good ophthalmoscopic examination.

These symptoms, ending after a few weeks in complete blindness, may keep at about the same height for months afterwards with slight variations, the eye gradually settling down into a permanent state of severe but chronic non-inflammatory glaucomatous tension. In other cases a subacute attack passes off only to return in greater severity a few weeks or days later.

*Acute glaucoma* differs from the other forms only in suddenness of onset, rapidity of loss of sight, and severity of congestion and pain. The congestion, both arterial and venous, is intense; in extreme cases the lids and conjunctiva are swollen, and there is photophobia, so that the case may be mistaken for an acute ophthalmia. All the signs of glaucoma are intensified; the pupil considerably dilated, often oval upwards, and quite motionless to light; the cornea very steamy, the anterior chamber very shallow, and tension + 2 or 3. Sight will fall in a day or two down to the power of only counting fingers, or to mere perception of light, and if the case have lasted a week or two all p. l. may be abolished. The pain is usually very severe in the eye, temple, and back of head, and down the nose; not unfrequently it is so bad as to cause vomiting, and the case is often mistaken, even by medical men, for a "bilious attack" with a "cold in the eye," for "neuralgia in the head," or "rheumatic ophthalmia." Some cases, however, whilst inflammatory and very acute, are mild in degree, and undergo spontaneous remissions; but such cases often pass on into the severely acute type just described.

Glaucoma of any variety, which has led to permanent blindness, is called "*absolute glaucoma*." Such an eye continues to display the tension and other signs of glaucoma, and remains liable to relapses of acute symptoms for varying

periods, but in many "absolute" cases, especially those which follow the acute forms of glaucoma, changes occur sooner or later, leading to staphylomata, cataract, atrophy of iris, and finally to softening and shrinking of the globe.

"*Glaucoma fulminans*" means extremely severe and acute glaucoma, in which sight is abolished in a few hours.

As a rule glaucoma runs the same course in the second eye as in the first, but sometimes it will be chronic in one and acute or subacute in the other.

*Explanation of the symptoms.*—The increased tightness of the eye-capsule impedes the flow of arterial blood to, and of venous blood from, the retina, and thus lowers its functional activity. When the retinal vessels can be seen in glaucoma, the arteries are somewhat narrowed, and often exhibit spontaneous pulsation, whilst the veins are always engorged, though much less so than in neuritis. This deprivation of blood will first affect the peripheral parts, because more resistance has to be overcome in reaching them, and this probably explains the contraction of the visual field. The nutrition of the inner retinal layers suffers if the pressure is kept up (1) from the insufficiency of arterial blood, and the changes, including hemorrhage, which follow impeded venous outflow; (2) from stretching and atrophy of the nerve-fibres on the disk. The floor of the disk (*lamina cribrosa*), being the weakest part of the ocular capsule, slowly yields in glaucoma, and is pressed backwards, the nerve-fibres being proportionately dragged upon, displaced, and ultimately atrophied; the direct pressure on the nerve-fibres, as they bend over the edge of the disk, also helps in the same process. The result is that the disk becomes not only atrophied, but depressed or hollowed out (Fig. 44). This hollow is the well-known "glaucomatous cup" which, when deep, has an overhanging circumference, because the border of the disk is smaller at the level of the

choroid than at the level of the *lamina cribrosa*; even when shallow its sides are still quite steep (Fig. 45).

Fig. 44.



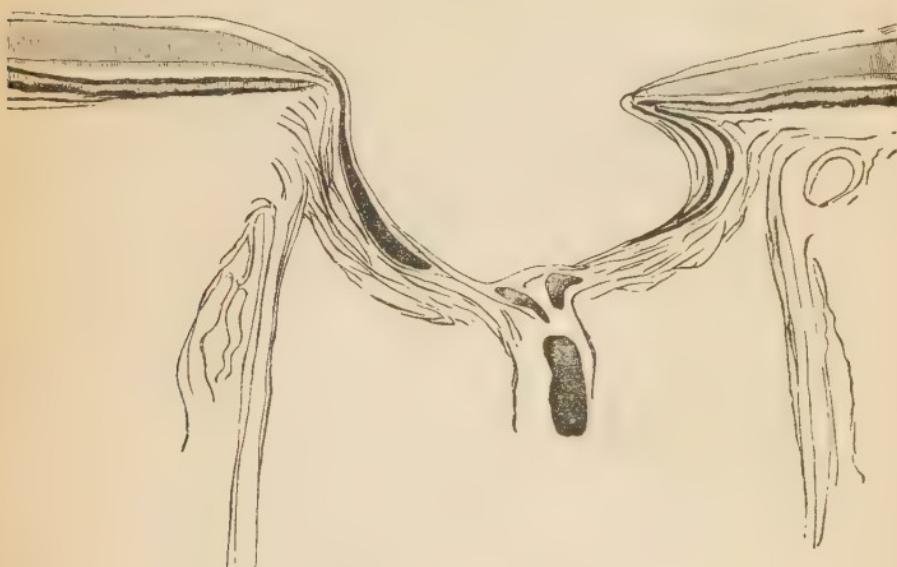

Section of very deep glaucoma cup. (Compare Fig. 9.)

With the ophthalmoscope this change is shown by a sudden bending of the vessels just within the border of the disk, where they look darker because foreshortened; if the cup be deep they may disappear beneath its edge to reappear on its floor, where they have a lighter shade (Fig. 46).

The vessels, as a rule, do not all bend with equal abruptness, some parts of the disk being more deeply hollowed than others, or some of the vessels spanning over the interval instead of hugging the wall of the cup. It is probable that several months of continuous increased tension are needed to produce cupping recognizable by the ophthalmoscope.

Although in many cases the excavation extends from the first over the whole surface of the disk, it is certain that this is not always so; the depression starts, in some of the most chronic cases, at the part naturally thinnest (the physiological

pit or cup), and enlarges towards the periphery (p. 202). A deep cup is sometimes partly filled up by fibrous tissue,

Fig. 45.



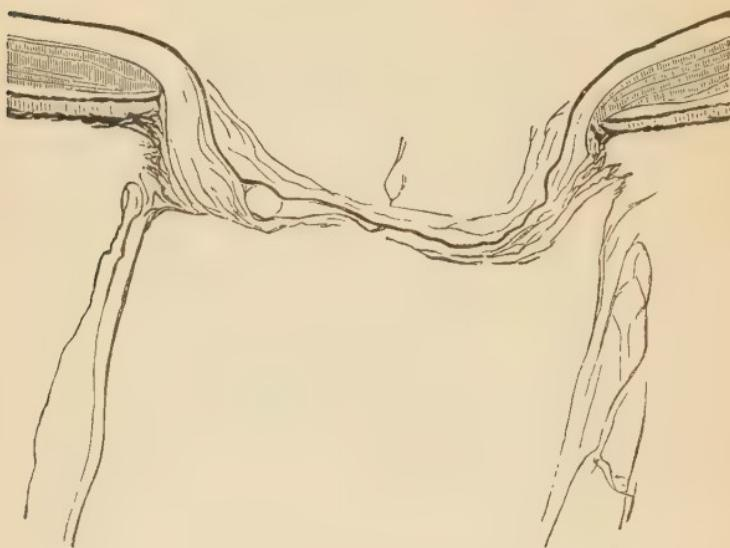

Section of less advanced glaucoma cup.

Fig. 46.

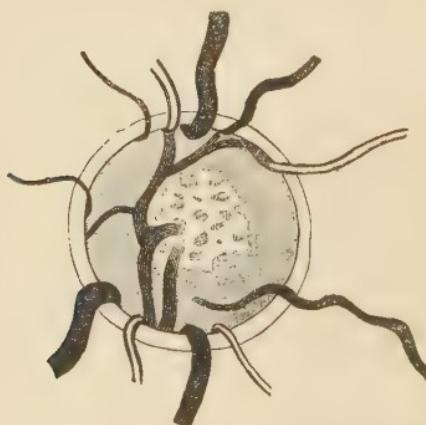

Ophthalmoscopic appearance of deep cupping of the disk in glaucoma  
(altered from Liebreich).

the result of chronic inflammation, its true dimensions not being then appreciable by the ophthalmoscope.

The shallowness of the anterior chamber is due to the protrusion of the lens; it is not a constant symptom. The pressure on the ciliary nerves accounts for the somewhat dilated and immovable pupil and for the anaesthesia of the cornea. In old-standing cases the iris is atrophied and discolored, and may be shrunken to a narrow rim, but in uncomplicated glaucoma iritic adhesions are never seen. The corneal changes depend at first on mere "steaminess" of the epithelium, but in old cases the corneal tissue may be hazy. In recent cases the aqueous humor is somewhat turbid. The lens appears to lose some transparency even in fresh cases, if severe; in old cases, as already stated, it often becomes slowly opalescent, and finally quite opaque. It is generally stated that the vitreous humor becomes hazy during the attacks, especially in severe cases, but since it is just in these very cases that the cornea and aqueous are most dull, the statements about the vitreous are conjectural (p. 199). The internal pressure tends in acute cases to make the globe spherical, by reducing the curvature of the cornea to that of the sclerotic; it also in all cases weakens the accommodation by pressing on the ciliary nerves, and perhaps by causing atrophy of the ciliary muscle and preternatural flattening of the lens; these facts together explain the rapid decrease of refractive power (*i. e.*, rapid onset or increase of presbyopia) which is sometimes noticed by the patient (see p. 201).

The choroidal circulation is obstructed by the increase of pressure, whilst, on the other hand, its primary disturbance is believed to be often the starting-point of that increase, and in the following manner. The greater part of the venous blood of the choroid, ciliary body, and iris, leaves the eye by a few large trunks (*venæ vorticosæ*, Fig. 1), which pass very obliquely through the sclerotic at the equator; only a small part passes out through the numerous small twigs which perforate less obliquely near the cornea (*anterior ciliary veins* forming the episcleral plexus, p. 24). Increased tension once

started will tend to close the oblique channels of the *venæ vorticosæ*, and this retention of blood will increase the pressure still more, a "vicious circle" being thus established. It can readily be understood that thrombosis or disease of these vessels might itself be the first factor in the obstruction. Obstruction, whether primary or secondary, of the *venæ vorticosæ* throws the blood into the anterior ciliary veins, the enlargement of which accounts for much of the dusky reticulated congestion of the ciliary region spoken of at p. 202. This imperfect collateral circulation, however, probably could not of itself restore normal tension, even if obstruction to the escape of venous blood from the choroid were the only cause for the rise of pressure.

*Etiology.*—The local cause of the increased tension might conceivably be—(1) active contraction of the sclerotic, but there is no evidence that this occurs; (2) excess of the contents of the eye from increased supply of fluids; (3) the same from defective removal; and each of the latter two causes would be aided by the loss of distensibility which the sclerotic always undergoes with advancing age. There are differences in the thickness and distensibility of the sclerotic in different persons, and it is thicker in hypermetropic eyes, which are known to be particularly subject to glaucoma, than in myopic eyes. Many facts appear to tell in favor of the last hypothesis, that of defective removal. Recent pathological work has shown that changes are generally present near the attachment of the iris, ciliary muscle, and Schlemm's canal, which may with much probability be assumed to impede the escape of fluid from the anterior chamber, and perhaps from the vitreous. The openings in the fenestrated tissue of the *ligament. pectinatum iridis* are found to be obliterated either by adhesion between the iris and the cornea at their receiving angle, or by inflammatory exudation in the tissues around Schlemm's canal; and as it is by way of this angle between iris and cornea that much of the fluid trans-

udes from the interior of the eye in health (whether into bloodvessels or lymphatics seems uncertain), the stoppage of this porous outlet would be expected to increase the tension. Slight increase of T. thus started might readily be kept up, and, by causing obstruction to venous outflow, be made the basis of severe acute attacks. The production of glaucoma by the retention of fluid in the posterior chamber, when iritis has left a circular synechia, seems also to support this view. Defective absorption by capillaries and veins probably causes increase of tension in certain morbid states of the blood, particularly if, as is common in glaucoma, the small vessels are diseased. Obstructive disease of the coats of the venæ vorticosæ might, as already explained, be a cause; and that such disease does occur in some cases seems highly probable from the obvious thickening of the walls of choroidal vessels which is sometimes seen in old people (p. 164). Secondary glaucoma following wound of the lens with traumatic cataract is due to pressure on the periphery of the iris by the swollen lens. Glaucoma is very common in some cases of irido-cyclitis, especially the sympathetic form, when the parts above specified are the seat of structural changes, and in some of which there is believed to be also hypersecretion of aqueous.

*Effect of over-supply of fluids.*—Functional hyperæmia and active inflammation of the retina and choroid are not among the recognized causes of glaucoma. Dilatation of the arteries by vaso-motor paralysis is said to diminish the tension. Tumors in and even upon the eye often give rise to attacks of secondary glaucoma, and probably the initial factor in these is the occurrence of sudden attacks of congestion, or rapid increase of growth; certainly the glaucoma stands in no definite relation either to the size or position of the tumor. It is obvious that all these factors would be most potent if the sclerotic were too rigid.

A relation is observed in some cases between glaucoma

and a previous, often a chronic liability to neuralgia of the fifth; and T. is said to be lowered in paralysis of this nerve. It is at present uncertain whether any affection of the fifth nerve has a direct influence upon the nutritive processes of the eye, or only acts indirectly by causing associated congestion, and thus setting up glaucoma in an eye predisposed to it.

*General and diathetic causes.*—In an eye predisposed by rigidity of sclerotic or by chronic changes in the tissues at the rim of the anterior chamber, or by disease of choroidal bloodvessels, any cause of congestion may precipitate an acute attack. A liability to congestion of the eyes in connection with digestive disturbances, gout or neuralgia, or the same result brought on by over-use of the eyes, especially of presbyopic and hypermetropic eyes when under-corrected by glasses, or a blow, or prolonged ophthalmoscopic examination, may all bring it about. Atropine, which has the power of increasing the eye-tension, has sometimes caused an attack, though other factors have been at work in some of the cases attributed to its influence. Iridectomy in one eye occasionally has the effect of precipitating the disease in the other, but its mode of action is unexplained. Glaucoma is commoner in women than in men, and after than before the age of forty-five. It is very rare in young adults and children, and is then generally chronic and often gives rise to or is associated with other changes in the eyes. Acute cases are often dated from a period of overwork of the eyes, or of want of sleep, as from sitting up nursing, &c. There is often a history of gout and of neuralgia of the fifth nerve. Hence, patients who have had glaucoma in one eye should be strongly warned as to the danger of over-using the eyes, of working without proper glasses, and against dietetic errors.

*Treatment.*—Until quite lately no treatment except iridectomy or an equivalent operation was thought admissible. It is now known that eserine (the active principle of Calabar

bean) used locally diminishes the tension in glaucoma, and some few cases of acute glaucoma have been permanently cured by its means alone. The severity of the pain in recent acute cases may be much relieved by leeching, warmth to the eye, and opium, with derivative treatment, such as purgation, and hot foot-baths. If to these we add eserine there is hope that a cure may be effected in certain cases without operation. The question, however, is as yet unsettled, and iridectomy must still be considered the orthodox treatment for all cases of remediable glaucoma.

Iridectomy cures glaucoma by permanently reducing the tension to the normal or nearly normal pitch, but its mode of action is not fully known. It is found, however, that to insure success: (1) the path of the incision must lie partly in the sclerotic instead of wholly in the cornea, being at about  $\frac{1}{2}$  to  $\frac{1}{2}$  inch from the apparent corneal border; (2) the wound must be large, allowing removal of about a fifth of the circumference of the iris; (3) the iris should be removed quite up to its ciliary attachment, a result attained better by first cutting one end of the loop of protruding iris, then tearing it off from its ciliary attachment quite up to the other end of the wound, and cutting the other end of the iris separately, than by cutting across the loop at one stroke (*see Operations*). In some cases of quite recent and acute glaucoma the mere evacuation of the aqueous by paracentesis of the anterior chamber has been followed by permanent cure, probably by allowing the balance of the choroidal circulation to be restored. But when the disease is of longer standing this proceeding only gives temporary relief.

A mere wound in the sclerotic, differing but little in position and extent from that made for iridectomy, is sufficient to relieve + T., and to cure many cases of glaucoma permanently, and this novel operation (*sclerotomy*) is practised extensively by a few operators. But even if the removal of a piece of iris should be shown to be seldom necessary, iridec-

tomy (performed as above) will probably always remain the best operation. Sclerotomy is objectionable on the following practical grounds: (1st) from the mode of operation the exact position and extent of the incision are not perfectly under control; if too far forward and too short the incision is insufficient, if too far back and too long there is risk of wounding the ciliary processes and getting hemorrhage into the vitreous; even shrinking of the operated eye and sympathetic mischief in the other have occurred; (2d) because although the wound is in great part sub-conjunctival the iris may prolapse so far into it as to need removal, and the operation then becomes an iridectomy.

Still more recently an operation for trephining a circular piece out of the sclerotic, behind the ciliary region, has been introduced by Argyll Robertson, in preference to iridectomy, but appears open to grave objections. Moreover, since it is known that the periphery (ciliary part) of the iris often adheres more or less to the cornea in glaucoma, it is quite probable that, apart from any objections on the ground of danger, sclerotomy, and allied procedure may be really insufficient, and that removal of a sector of the iris is necessary in many cases.

But whichever operation be employed the formation of the scar of the operation wound in the sclerotic is certainly a most important factor in the operations for glaucoma. This scleral wound, whether in iridectomy or sclerotomy, heals, unlike a corneal wound, with the interposition of a thin layer of new tissue, not by the immediate cohesion of the cut edges; and the most probable theory of the mode of action of iridectomy and sclerotomy appears to be that which refers its effect to the interposition of a layer of tissue, more permeable to the eye fluids than the natural coats (*filtration-scar theory*). The scar may also act as a sort of safety valve by yielding to pressure; and its efficacy has also been attributed to the formation of new vessels which, by communica-

ting between the outer and inner surfaces of the globe, are supposed to allow a freer escape of blood. The practical fact that an iridectomy for glaucoma, which heals rather slowly, is thought to be more favorable than one which heals immediately, *i. e.*, without new tissue, and that a slight bulging of the scar is believed by some surgeons to be rather a good thing than otherwise, are probably expressions of the real value of the new tissue formed during somewhat slow healing.

Scleral iridectomy is to be done in all cases of acute and subacute glaucoma, where some sight already remains, and whether there be great pain or not, and even if all p. l. be abolished, provided this be only of a few days' duration (*see Operations*). Even if the eye be permanently quite blind, iridectomy or sclerotomy may be done for the relief of pain in preference to excision of the globe (*see Secondary Glaucoma and Tumors*).

In very chronic glaucoma, when well developed, the rule is less clear, for it is well known that the effect of operation in such cases is far less constant. As no other treatment is of use, and iridectomy is certainly often beneficial, the operation should, as a rule, be done in confirmed cases, the patient's judgment being allowed a fair weight in the decision. The same difficulty occurs in some of the so-called "premonitory attacks," which are really early transient attacks of slight glaucoma. When once it is clear that such attacks of temporary mistiness and rainbows are glaucomatous, and that they are getting more frequent, the operation should, as a rule, not be deferred. An exception is, however, to be made if the patient can be seen at short intervals; eserine should then have a fair trial before operation is resorted to. It is to be remembered that iridectomy done when sight is still nearly perfect may, by allowing light to pass through the margin of the lens, and thus to undergo "spherical aberration," cause an increase of the defect; and this, though not

of necessity a contra-indication, must be carefully taken into account. The patient's prospect of life must also be allowed for in chronic glaucoma; if he be old and feeble, life may end before the disease has in its natural course caused blindness.

*The prognosis* after iridectomy is, in general terms, better in proportion as the disease is acute and recent. If operated on within about a fortnight of the onset of acute symptoms, and provided there be at least good p. l. at the time of operation, sight is usually restored to the state in which it was at the onset. If the attack be recent nearly perfect sight will be restored; if an acute be engrafted on a chronic attack sight will be improved more or less; if the case be chronic it will be prevented from getting worse. The prognosis in acute cases, however, varies a good deal with the severity as well as the acuteness. In cases combining the maximum of acuteness and severity (*glaucoma fulminans*) the operation may be successful, even if for a day or two all p. l. has been abolished.

The full benefit of the operation is not seen for several weeks, though a marked immediate effect is produced in acute cases. A slight degree of + T. sometimes remains permanently after iridectomy in cases of old standing, and does not appear deleterious, provided it be very much less than before the operation; the eye tissues can in some degree adapt themselves to increased pressure.

A second iridectomy in the opposite direction, or a sclerotomy, should be done if the T., having been reduced to normal, or very slightly +, after the first operation, rises definitely, and is accompanied by a return of other symptoms, but two or three weeks should generally elapse, for slight waves of glaucomatous tension may occur during states of temporary congestion or irritation before the eye has fully recovered from the first operation, and such symptoms may generally be relieved by other means. Cases which relapse

definitely or which progress steadily after the first operation are always unfavorable, and the second operation must not be very confidently expected to succeed. If after iridectomy in acute glaucoma the symptoms are not relieved for a time, or become even worse, some deep-seated disease is to be suspected, such as hemorrhage into the retina, or from the choroid, or a tumor (*see Secondary Glaucoma*).

*Other treatment.*—If for any reason we are obliged to delay the iridectomy against our judgment, the other means mentioned at p. 211 should be prescribed, including eserine drops used many times a day, and, if possible, a paracentesis of the anterior chamber. Stimulants should be forbidden or much reduced. After iridectomy, and until the eye has settled down to a permanently quiet state, all causes likely to induce congestion of the eyes must be carefully avoided, such as use of the eyes, stooping and straining, prolonged ophthalmoscopic examination, and the use of atropine. We should be on the alert for the earliest symptoms in the second eye after operation on the first (*see p. 210*), and the use of eserine and a few leeches may occasionally be advisable as prophylactics.

In a few cases of very chronic or subacute character, where high increase of T. is present, iridectomy seems to aggravate, instead of arresting, the disease, not being followed by even temporary benefit, but, by persistence of + T., increased irritability, and still further deterioration of sight ("glaucoma maligna"). It is believed that the forward tilting of the lens, which sometimes follows iridectomy, may help to account for these symptoms.

Glaucoma may occur independently in cataractous eyes; and in eyes from which the lens has been extracted, with or without iridectomy.

*Secondary glaucoma* may also be acute or chronic according as it is a consequence of active disease or of sequelæ.

Thus, chronic glaucoma is often a consequence of circular iritic synechia with bulging of the iris (p. 110), and various forms of chronic irido-keratitis and irido-cyclitis, especially the sympathetic form, are liable to be accompanied by it. It may follow perforating ulceration of the cornea with large anterior synechia. The eye often becomes temporarily glaucomatous in the course of traumatic cataract especially in patients past middle life (p. 149). In none of these cases is there much danger of mistaking secondary for idiopathic glaucoma.

But secondary glaucoma may result from various deeper changes. When the lens is dislocated, either behind or in front of the iris, it often sets up glaucoma, and sometimes of a very severe type, apparently by pressing on the ciliary processes, or iris. There is generally the history of a blow; and in posterior dislocation, even if the edge of the displaced lens cannot be seen, the iris is usually tremulous and its surface often bulging at one part and concave or flat at another. If we are sure that a dislocated lens is causing the symptoms it should be extracted by a spoon operation (*see Operations for Cataract*), and if lying in the anterior chamber should always be removed. But in the glaucomatous state of the eye after a severe blow it may be impossible to feel sure of the condition of the lens, and then an iridectomy must be done and the eye be watched; vitreous is very likely to escape at the operation if there be dislocation of the lens, for the latter condition implies rupture of the suspensory ligament. Hemorrhage into an eye whose retina is detached (*e. g.*, in high degrees of myopia) may give rise to acute glaucoma with severe pain. A glaucomatous attack generally occurs during the growth of an intraocular tumor. There will often be nothing in the appearance of such an eye to distinguish the case from an idiopathic glaucoma of the same severity and of long standing, for, even if the lens be not opaque, and it often is so, the other media

will probably be too hazy to allow an ophthalmoscopic examination. In almost every case, however, the eye will be quite blind, and will be known to have been so for weeks or months, and there will also be the negative fact that the fellow-eye shows no signs of glaucoma. A glaucomatous eye, which having been absolutely blind for several months, remains painful and inflamed, and the media of which are too opaque for ophthalmoscopic examination, should usually be excised as likely to contain a tumor; and especially if there be no premonitory signs of glaucoma in the other eye. Tumors in the eyes of children may cause secondary glaucoma, but in these cases there is seldom any difficulty in assigning the glaucoma to its right cause. Secondary glaucoma now and then supervenes in cases of albuminuric retinitis, and of embolism of the retinal artery, and more commonly in some forms of retinal and choroidal hemorrhage. In the last-named cases the diagnosis can sometimes be completed only after an unsuccessful iridectomy has shown that the case is not a simple one (p. 215).

---

## CHAPTER XVII.

### DISEASES OF THE OPTIC NERVE.

THE optic nerve is often diseased in some part of its course, either within the skull, in the orbit, or at its intra-ocular end. The change may begin in the nerve, or pass to it from surrounding parts in the orbit or the eyeball, or be the consequence of disease in a distant part of the brain.

The relation between disease of the optic nerve and ophthalmoscopic changes in its visible portion, the optic disk

(papilla optica), as well as the degree of affection of sight, varies greatly according to the seat, nature, and duration of the disease. The appearance of the disk may be entirely altered by oedema and inflammation, without the nerve fibres losing their conductivity, and, therefore, without loss or even defect of sight; on the other hand, morbid changes of inflammatory or atrophic character, causing destruction of the nerve fibres, may take place in the nerve trunk and produce great defect of sight, with little or no immediate change in the appearance of the disk. The three factors—visible changes in the disk, affection of sight, and nature of the morbid process—are very differently related in different cases. Although we are here concerned chiefly with the two former, a few words of explanation are needed as to the third.

The pathological changes to which the optic nerve is liable include those which affect other nerve tissues. Inflammation varying in seat, cause, and rapidity, and resulting in recovery or atrophy, may originate in the nerve itself, or may pass down the nerve from the brain (descending neuritis), or may extend into it from parts around; atrophy may occur from pressure, either by tumors or by distension of neighboring cavities (*e. g.*, the third ventricle); and the optic nerve is very liable to the change known as "gray degeneration," "sclerosis," or "parenchymatous neuritis."

Lastly, the optic nerve being surrounded by a lymphatic space (the "subvaginal space" of the optic nerve), which is continuous, through the optic foramen, with the meningeal spaces in the skull, and is inclosed in a tough fibrous tube (the "outer sheath" of the optic nerve), is liable to compression by fluid, and by inflammatory products formed in that space. Such accumulation, either by retention or secretion, in the subvaginal space is believed by many observers to frequently furnish the true explanation of the "optic neuritis" about to be described, which is so commonly associated with intracranial disease. The nerve at its entrance into the eye

is inclosed by a non-distensible collar of sclerotic, and any compression of the nerve just behind the eye, as by fluid collected in the sheath, will proportionately retard the exit of venous blood. A slight degree of œdema of the optic disk so produced will tend to increase itself, so long as the compression continues, by pressing the veins as they leave the eye against the unyielding scleral ring of the disk; and if the process be intense and last long enough, secondary inflammation, degenerative changes, and atrophy, may come on in the disk. The early part of the process may be compared to the effect of a string tied round the finger. The trunk of the nerve is believed to be healthy in very many of these cases. But our knowledge of the changes in the optic nerve, in optic neuritis, and of their relation to the various intracranial diseases, which so often cause it, is as yet very incomplete, and some observers, whose opinions are entitled to great weight, believe that true descending neuritis is much commoner than has been supposed, and that it supplies the explanation of many cases which have been attributed to compression by the distended sheath.<sup>1</sup>

Inflammation may extend into the disk from the retina or choroid near to it, and it may occur in consequence of the sudden arrest of the blood-current in embolism and thrombosis of the central retinal vessels in their course through the nerve (pp. 165, 173, *et seq.*).

*Ophthalmoscopic appearances of inflammation of the optic disk.*—The changes caused by mere œdema of the disk are so mixed up with those of congestion and inflammation that it is for clinical purposes useless to attempt any sharp distinction between “swollen disk,” “choked disk,” or “ischaemic

<sup>1</sup> For a full and masterly statement of this difficult subject, enriched with many new facts, the reader is referred to Dr. Gowers's recent ‘Manual and Atlas of Medical Ophthalmoscopy’ (p. 63).

mia papillæ," attributed to strangulation of the disk at the scleral ring, and "optic neuritis" caused by inflammation descending the trunk or sheath of the nerve. The terms "neuritis," "optic neuritis," and "papillitis,"<sup>1</sup> will be used indifferently for these conditions.

The earliest changes in ordinary optic neuritis (papillitis) are reddening of the disk, blurring of its border by a grayish opalescent haze, distension of the large retinal veins, and swelling of the disk above the surrounding retina, as

Fig. 47.



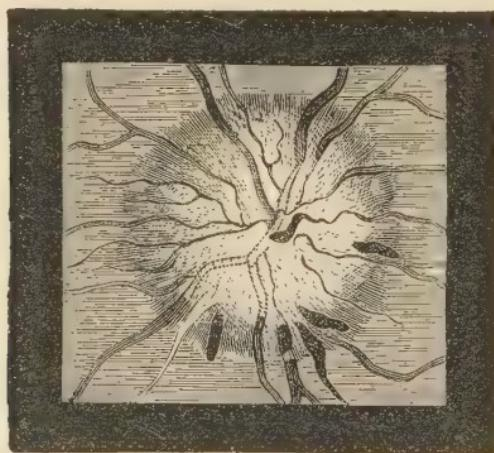

Ophthalmoscopic appearance of severe papillitis. Several elongated patches of hemorrhage near border of disk. (After Hughlings Jackson.) Compare with Fig. 48.

shown by the abrupt bending of the vessels just outside its margin. The patient may die or the disease may recede at this stage. But generally more decided changes occur; the haziness becomes decided opacity, more or less obscuring the central vessels, covering and extending beyond the border

<sup>1</sup> "Papillitis" has been proposed by Leber as designating the ophthalmoscopic appearances of the inflamed or swollen optic disk, without implying any theory of causation.

(Fig. 47), so that the disk appears considerably increased in diameter; its color becomes a mixture of yellow, and pink with gray or white, and it looks striated or fibrous, appearances due to a whitish opacity of the nerve fibres mingled with numerous small bloodvessels and hemorrhages. The veins often become larger and more tortuous, even kinked or knuckled; the arteries are either normal or somewhat contracted; there may be blood patches. Further increase in the swelling of the disk is shown by sudden bending and foreshortening of the large retinal vessels at the border of the hazy area, the foreshortening being proved by the darker color and altered surface reflection at the bends. The prominence is realized chiefly by attention to the above changes in the course of the vessels, for with the monocular ophthalmoscope the fundus is not seen stereoscopically.<sup>1</sup>

Such changes may disappear, leaving scarcely a trace; or a certain degree of atrophic paleness of the disk, with some narrowing of the retinal vessels and thickening of their sheaths, or other slight changes, may remain. But in many cases the disk gradually, in the course of weeks or months, passes into a state of atrophy; the opacity first becomes whiter and smoother looking ("woolly disk"); then it slowly clears off, generally first at the side next the yellow spot, and the retinal vessels simultaneously shrink to a smaller size, though they often remain tortuous at the disk for a long time. As the mist lifts, the sharp edge, and finally the whole surface of the disk, now of a staring-white color, again comes into view. A slight haziness often remains, and the boundary of the disk is often notched and irregular; but these are not signs upon which too much reliance must be placed. The degree to which the central vessels are shrunken is one of the best signs of the degree of atrophy of the nerve.

<sup>1</sup> For good illustrations of the appearances in different stages see Gowers, Pl. I, 5 and 6, and Pl. II, 1.

Sight is seldom much affected until marked papillitis has existed some little time; if the morbid process quickly

Fig. 48.



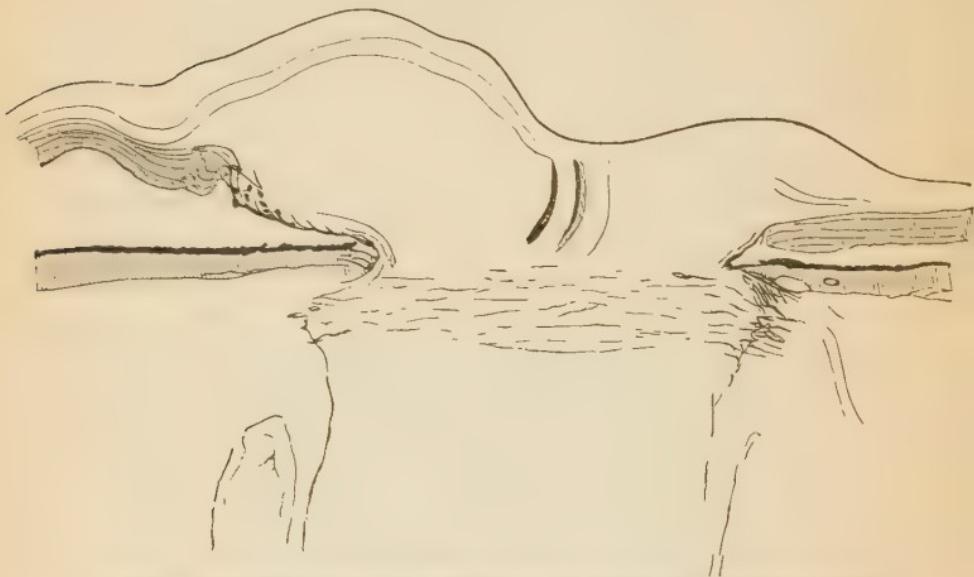

Section of the swollen disk in papillitis, showing that the swelling is limited to the layer of nerve-fibres (unshaded). The other (shaded) retinal layers are not altered in thickness. (Compare with Fig. 9.)

ceases no failure may take place, or sight may fail, may even sink almost to blindness for a short time, and more or less complete recovery take place if the changes cease before compression of the nerve-fibres has given rise to atrophy. Gradual failure late in the case, when retrogressive changes are already visible at the disk, is a bad sign. The sight does not change, either for better or worse, after the ophthalmoscopic signs of papillitis have passed off, and though the relations between sight and final ophthalmoscopic appearances vary, it is true in general (1) that great shrinking of the principal retinal vessels indicates great defect of sight, and generally accompanies extreme pallor with some permanent residual haziness of the disk (advanced post-neuritic atrophy); (2) that considerable pallor, and other slight

changes, such as white lines bounding the vessels and caused by increase of the interstitial connective tissue of the disk, after papillitis, are compatible with fairly good sight, if the central vessels are not much shrunken.

White atrophy, with blindness following undoubted papillitis, does not always show signs of the past violent inflammation; the appearances may indeed be indistinguishable from those caused by primary atrophy.

Papillitis is double in the great majority of cases; occasionally one-sided only, and then generally indicative of disease in the orbit. In the double cases, however, there are often inequalities, in time, in degree, and in final result, between the two eyes.

*Etiology.*—Besides the two explanations of papillitis already offered (p. 218, descending neuritis and distension of the nerve sheath), the process has been attributed to compression of the ophthalmic vein in the cavernous sinus, as the result of increased intracranial pressure, and to some change in the vaso-motor nerves of the optic nerve vessels, caused by the irritation of the intracranial disease. The former theory is quite inadequate, unless in a few cases where the nerve is compressed in the orbit, and the latter is entirely hypothetical. What is now most wanted is careful microscopical examination of the optic nerve in its whole length in the early stages of papillitis. At present it can only be said that the sheath is often found distended at the post-mortem in cases of papillitis; and that papillitis occurs chiefly in cases of irritative intracranial disease, viz., in meningitis, both acute and chronic, and in intracranial new growths of all kinds, whether inflammatory (syphilitic gum-mata), or neoplastic; and that the chiasma and optic tracts, although often appearing, macroscopically at least, quite healthy, in other cases are obviously inflamed or softened. It is rare in cases where there is neither inflammation nor tissue growth, as in cerebral hemorrhage and intracranial

aneurism. Further, it must be stated that no constant relation has been proved between papillitis and the seat or extent of the intracranial disease. Papillitis has occasionally been found without coarse disease, but with widely diffused minute changes, in the brain.

Thus, the occurrence of papillitis, although pointing very strongly to organic disease within the skull, and especially to intracranial tumor, is not of itself either a localizing or a differentiating symptom. It is probable that in some cases both distension of the optic sheath behind the eye and descending inflammation of the optic nerve within the skull, may co-operate. Localized intracranial disease, *e. g.*, thrombosis of the cavernous sinus or inflammation about the sphenoidal fissure, as well as tumors and inflammations in the orbit, are occasional causes of papillitis and of descending neuritis, which may then be one-sided. In some of these there will be protrusion of the eye and affection of other orbital nerves, and the exact seat of disease may be very difficult to diagnose.

The eye changes are not always limited so strictly to the disk and its border (pure papillitis), for in some cases a wide space of surrounding retina is hazy and swollen, exhibiting hemorrhages, white-plaques, or even lustrous white dots at the yellow spots, very like what is seen in renal retinitis (papillo-retinitis, neuro-retinitis, p. 170). It is not always easy, if possible, to distinguish between such changes and renal retinitis, especially as in the latter there is sometimes great swelling of the disk (p. 182). In renal cases there is always albuminuria, the patient is seldom a young child, and it is said that the cases with most neuritis occur in an advanced stage of the kidney disease;<sup>1</sup> in the cases of neuro-retinitis, most closely resembling renal cases, but caused by

<sup>1</sup> Gowers.

cerebral disease, there will be no albumen, and the changes will seldom closely resemble those of albuminuria until they have existed for long and caused very great defect of sight.

In a few cases well-marked double papillitis occurs without other symptoms and without assignable cause. Other occasional causes of double papillitis, with or without retinitis, are lead poisoning, the various exanthemata, sudden suppression of menstruation, and, perhaps, exposure to cold.

Certain cases of failure of sight, often in only one eye, with slight neuritic changes at the disk, followed by recovery or by atrophy, are probably to be referred to chronic neuritis behind the eye (*retro-bulbar neuritis*). The changes are clinically very different from any of those above described. Some of these cases are, perhaps, comparable with the so-called rheumatic paralysis, *e. g.*, of the facial nerve; others are accompanied by severe headache and other symptoms of intracranial disease.

Syphilitic disease within the skull is a common cause of papillitis, but the eye changes alone furnish no clue to the cause, which may operate as follows; (1) by giving rise to intracranial gumma not in connection with the optic nerves, but acting as any other tumor acts; (2) by implication of the chiasma or optic tracts in gummatus inflammation, which causes descending neuritis; (3) in rare cases neuritis ending in atrophy and blindness occurs, in secondary syphilis, with severe head symptoms pointing to acute meningitis.

The condition of the pupil in neuritic affections depends partly on the state of sight and partly on the rapidity of failure. As a rule, in amaurosis from atrophy of the disks after papillitis the pupils are for a time rather widely dilated and motionless; after a time they often become smaller, and regain a certain amount of mobility to light.

## ATROPHY OF THE OPTIC DISK.

By this is meant atrophy of the nerve-fibres of the disk, and of the capillary vessels which feed it. It is shown by change of color, and in most cases by a preternatural sharpness of outline. The central retinal vessels may or may not be shrunken. The disk is too white; milk-white, bluish, grayish, or yellowish in different cases. Its color may be quite uniform, dead or opaque looking; or some one part may be whiter than another; the stippling of the *lamina cribrosa* (p. 43) may be more visible than in health, or, on the other hand, entirely absent, as if covered or filled up by white paint. The choroidal boundary is too sharply defined; it may be even and circular, or irregular and notched. Within it the sclerotic ring (p. 44) is often seen with unnatural clearness as a ring of even whiter color than the nerve which it encircles. Mere pallor of the disk, as is present in extreme general anaemia, must not be mistaken for atrophy; the change is then one of color only; there is neither morbid distinctness of parts, nor disturbance of outline. The large retinal vessels are to be carefully noted as to size and tortuosity, both of which points are important for diagnosis of cause and for prognosis.

*Local causes.*—(1.) The nerve-fibres undergo atrophy in the process of absorption and shrinkage of newly-formed connective tissue, after severe neuritis affecting either the disk alone or the whole length of the nerve (see p. 221). This is known as "atrophy after neuritis," "consecutive" or "post-papillitic" atrophy.

(2.) When the disk participates secondarily in inflammation of the retina or choroid it also participates in the succeeding atrophy (pp. 165, 173, etc.).

(3.) Atrophy of any part of the optic nerve trunk or tract, whether from pressure, as by a tumor or by distension of the

third ventricle in hydrocephalus, from injury, or localized inflammation, leads to secondary atrophy, which sooner or later becomes evident at the disk. Such cases often show the conditions of pure atrophy, without complication, either by adventitious opacity or disturbance of outline, and often without change in the retinal vessels. They are not common.

(4.) The optic nerves are liable to chronic sclerotic changes, chronic inflammation of neuroglia ("parenchymatous neuritis"), and of the connective-tissue framework ("interstitial neuritis") ending in atrophy without the occurrence of papillitis. The change in these cases appears to begin at the disk, but the exact order of events is not fully known in this large and important group. One or other of these changes is the pathological equivalent of the appearances known clinically as "primary" or "progressive" atrophy.

*Clinical aspects of atrophy of the disks.*—As in optic neuritis, so in atrophy and pallor of the disk, there is no invariable relation between the appearance (especially the color) of the disk and the patient's sight. A considerable degree of pallor, which it may be impossible to distinguish from true atrophy, is sometimes seen with excellent central vision (p. 222), though usually accompanied by some defect of the visual field. Again, it is often the case that the disks will look just alike, although the sight is much better in one eye than the other.

Patients with atrophy of the disk come to us because they cannot see well or are completely amaurotic. There are usually no other local symptoms except such as are furnished by the pupils, and in this respect cases of double optic atrophy present many variations. In post-papillitic atrophy the pupils are generally partly dilated and sluggish or motionless; in most cases of primary progressive atrophy they are of ordinary size, or actually smaller than usual, and act very

imperfectly. When only one eye is affected, the other being quite healthy, the pupil of the amaurotic eye may be a little larger than its fellow, and is found to act only in association with it (p. 26).

The visual field, in cases of atrophy, is generally contracted, or shows irregular invasions or sector-like defects. Color-blindness is a marked symptom in nearly all cases of atrophy, but is not always proportionate to the loss of vision, being in some much greater and in others much less than the acuteness of vision would lead us to expect (*see also Amblyopia*). Green is the color lost soonest in nearly all cases, and red next, but in this respect variations are occasionally observed.

**A.** Cases in which both eyes are affected may be conveniently classified as follows in regard to diagnosis and prognosis.

(1.) If the atrophic changes point decidedly to previous papillitis (p. 221) we may say that sight will certainly not improve; if the case is recent it may for a time get worse. The case must, of course, be investigated most carefully as to the cause of the neuritis.

(2.) Whenever, with atrophy of the disk, the retinal arteries are much shrunken, whether neuritis or retinitis have occurred or not, the prognosis is bad (p. 222).

(3.) The most careful examination leaves it uncertain whether previous papillitis have occurred. Still as consecutive cannot always be distinguished from primary atrophy (p. 223), inquiry should be made for previous symptoms of intracranial disease. But in a large number of the cases, which present no ophthalmoscopic evidences of previous papillitis, the history will also be quite negative as to cerebral symptoms; and these will, for the most part, fall into the two following groups.

(4.) Cases in which there are symptoms of chronic disease

of the spinal cord, usually of locomotor ataxy; or, much more rarely, symptoms of general paralysis.

(5.) Cases in which no spinal symptoms can be made out and no cause assigned for the atrophy; these form a majority of all the cases of progressive atrophy that come under care.

The sclerosis leading to atrophy of the disks in locomotor ataxy has been held to come on at a comparatively late stage of the disease, when well-marked spinal symptoms have appeared. In such cases the optic atrophy always becomes symmetrical, though it generally begins some months sooner in one eye than in the other; it always progresses, though sometimes very slowly, to complete or all but absolute blindness; and the disks are usually characterized by a uniformly opaque, gray-white color, the lamina cribrosa being concealed, although neither the central vessels nor the disk margin are obscured in the least. The central vessels are often not materially lessened in size, even when the patient is quite blind.

Numerous cases of progressive atrophy are seen which agree in every respect with the above, but where no signs of spinal-cord disease are present, even though the patient has been long blind. It is now known that in many of these patients ataxic symptoms come on sooner or later, and it is in the highest degree probable that could the cases be followed up for a sufficient number of years this result would be found to be the rule. Indeed, preataxic optic atrophy is now a recognized method of onset of the disease; and though our information is incomplete, and we do not yet know in what proportion of cases of optic atrophy the eye-disease remains uncomplicated, enough is known to justify the assertion that the optic atrophy of ataxy is very often an early, and seldom a late, symptom of the disease. Cases of this class (5) are far commoner in men than in women.

In making the prognosis of cases of slowly progressive

uncomplicated amblyopia or amaurosis, with more or less atrophy of disks, special attention is to be paid to whether or not the failure was synchronous, and whether it is now equal in the two eyes (compare p. 232). The examination of the field of vision in early cases is also of much importance, though more difficult to make; peripheral contraction, as distinguished from central defect, is a bad sign. Cases of gradual uncomplicated failure of sight, in which the symptoms have from the beginning been equally symmetrical, will generally be found to show but slight atrophic changes in proportion to the defect of sight, and their consideration is best deferred to the subject of amblyopia.

**B.** Single amaurosis with atrophy of the disk, in a majority of cases indicates former embolism of the central artery (p. 184), or some transient local affection of the optic nerve (pp. 224 and 231). The latter cases are often accompanied by severe, localized headache or neuralgia. But in cases of progressive atrophy, accompanying or preceding spinal disease, a very long interval occasionally separates the onset of the disease in the two eyes, and we may see the first before the commencement of disease in the second.

#### AMBLYOPIA.

The term means dulness of sight, but its use is generally restricted to cases of defective sight, short of blindness, in which the visible changes are disproportionately slight. The word amaurosis is used for more advanced cases of the same kind, complete blindness without apparent cause. These terms are essentially clinical ones, as distinguished from papillitis and atrophy, which imply easily recognized pathological changes in the disk. The amblyopia may depend upon disease in the retina, or in any part of the optic nerve or tract, or in the optic centres; and it may be a temporary

or a permanent condition. In the investigation it is always most important to distinguish single from symmetrical cases.

Two groups of unsymmetrical amblyopia may be considered first, because they are common, and negatively important.

(1.) *Amblyopia from suppression of the image* in one eye in cases of squint. A squinting person, in order to avoid the difficulties attending double vision, suppresses the consciousness of the image formed in the squinting eye. If this suppression is continued the sensorium permanently loses the power of perceiving images in this eye, and we say that the eye becomes amblyopic when we ought to say that the corresponding centre loses perception. It is seldom worth while to treat this defect, although oft-repeated separate practice of the squinting eye, the sound eye being closed, leads to some improvement of sight. Sight generally remains best in the temporal part of the field in this amblyopia. The suppression is much more easily effected by some persons than others, and early in life than in later years; hence, children who have squinted constantly since an early age often do not have diplopia, while in adults diplopia often continues for a very long time. When the suppression is temporary, even though often repeated, as in cases of alternating and of periodic squint in hypermetropia, no harm results.

(2.) *Amblyopia from defective retinal images.* In cases of high hypermetropia or astigmatism, when clear images have never been formed, the correction of the optical defect by glasses at the earliest practicable age fails in a large number of cases, at any rate for a time, to give full acuteness of sight. The defect is presumably due chiefly to want of education in the appreciation of clear images. Probably the same explanation applies to the numerous cases in which, with anisometropia, the sight of the more ametropic (p. 249) eye even when corrected by the proper glasses remains defective, although no squint have ever existed; and in some

degree at least to the defect so often observed after perfectly successful operations for infantile and lamellar cataract. When discovered late in life such defect is seldom altered by correcting the optical error, but in children the sight improves when the suitable glasses are constantly worn.

In cases of amblyopia not belonging to either of these categories a definite history of onset can generally be elicited. Two principal divisions may be formed according as the defect is single or double. In regard to the former we must remember that it is very common for defect or even total blindness of one eye to remain unnoticed for a long time, even many years, until accidentally discovered by closing the good eye. In such cases the patient is often alarmed and naturally believes, until undeceived, that the failure is recent.

(3.) Cases of recent failure of one eye with little or no visible change occur, but are rare. They are generally seen in young adults; the onset is often rather rapid, and accompanied by neuralgic pains in the same side of the head. There may be pain in moving the eye or tenderness when it is pressed back into the orbit. Sight may be very defective, especially at the centre of the field. There are usually slight differences between the two disks, that of the affected eye being often hazy and congested. The attack is often attributed to exposure to cold. The majority of these cases recover under the use of blisters and iodide of potassium, but I believe that in a certain number the defect is permanent, and that the disk becomes atrophied. A slight and transient peripheral neuritis near the eye supplies the most likely explanation, and these cases may perhaps be analogous to peripheral paralysis of the facial nerve (p. 225).

(4.) Much commoner is a progressive and equal failure of sight in both eyes, amounting in a few weeks or months to great defect (14, 16, or 20 Jaeger), with no other local symptoms except perhaps a little frontal headache, but often

with general want of tone, nervousness, and loss of sleep and appetite. The ophthalmoscopic changes are never pronounced, and sometimes quite absent. At an early period the disk is often decidedly congested, and, together with the surrounding retina, slightly swollen and hazy, but all these changes are so ill-marked that competent observers may give different accounts of the same case. Later the side of the disk next the yellow spot becomes pale, and later still, in bad cases, the pallor extends to the whole papilla, and the diagnosis of incomplete atrophy is given. The defect of sight is usually greatest in bright light, being less apparent early in the morning and towards evening. The pupils are normal in all respects, or at most rather sluggish. The defect is limited to, or at least is greatest at, the central part of the field (causing a central scotoma), or more strictly occupies an oval patch extending from the fixation point (corresponding to the yellow spot) outwards to the blind spot (corresponding to the optic disk), and there is always a correspondingly defective perception of the central colors, green and red. These points may be detected accurately by the perimeter, and, indeed, in many cases no color defect is apparent if the patient be tested with large masses of color. Often the patient will, by his statements, give us a clue to the character of the defect by saying that he mistakes sovereigns for shillings, that he cannot see the middle of the face of the person he looks at, or that people's faces look pale. The periphery of the field being good, no difficulty is experienced in going about, the large surrounding objects being visible; hence the patient's manner differs from that of one with progressive atrophy, who finds difficulty in walking about, &c., because his visual field is contracted at the periphery (p. 230).

The patients are, almost without exception, males, and almost always at or beyond middle life. With very rare exceptions they are all smokers, and have smoked for many years, and a large number are also intemperate in alcohol.

The exceptions occur chiefly in a very few patients in whom a similar kind of amblyopia is hereditary, is liable to affect the female as well as the male members, and sometimes comes on much earlier in life. The causation of this disease is obscure.

In the common cases all are agreed that tobacco has a large share in the causation, and in the opinion of an increasing number of observers it is the sole exciting cause. The share to be attributed directly to alcohol, and to the various causes of general exhaustion, such as anxiety, under-feeding, and general dissipation, cannot be considered settled so long as many competent observers hold that the disease may be brought on by such influences collectively without the influence of tobacco. My own opinion, based on the examination of a considerable number of cases, is that tobacco is the essential agent, and that the disuse or diminished use of tobacco is the one essential measure of treatment. It is important to remember that the disease may come on either when the quantity or strength of the tobacco is increased, or when the general health fails and a quantity which was formerly well borne becomes excessive. Hence, excepting the rare form above mentioned, the cases in this group may correctly be named "Tobacco Amblyopia."

The prognosis is good if the case come to treatment early, and if the failure have been comparatively quick. In such cases really perfect recovery may occur; and an improvement so striking that the patient considers his recovery perfect is the rule. In the more chronic cases, or cases where already the whole disk is pale, a moderate improvement, or even an arrest of progress is all we can expect. If smoking be persisted in no improvement takes place, and the amblyopia increases up to a certain point, but complete blindness very seldom if ever occurs. In the treatment disuse of tobacco is the one essential. If the man drinks too much, he should, of course, lessen the amount. It is customary to administer

moderate doses of *nux vomica*, or to inject strychnia subcutaneously for a considerable period, but whether any medicine acts otherwise than indirectly, by improving the general tone, is quite doubtful. The pathology of the disease is obscure, but it is believed to depend on a mild and chronic inflammatory affection of the ocular end of the optic nerve.

Cases of double and equal amblyopia with little or no ophthalmoscopic change are occasionally seen, in which there is no reason to suspect tobacco, alcohol, intracranial disease, nor inheritance. These are always obscure and difficult cases.

*Malingering*.—Patients now and then pretend defect or blindness of one or both eyes, or exaggerate an existing defect; or, again, sometimes secretly use atropine to paralyze the accommodation. In most cases the imposture is evident from other circumstances, but sometimes great difficulty is found in detecting it.

The pretended defect of sight is usually confined to one eye. If the patient is in reality using both eyes, a prism held before one (by preference the "blind" one) will produce double vision; a prism of  $6^{\circ}$  or  $8^{\circ}$ , held base upwards or downwards, is best (p. 34). Another test, when only moderate defect is asserted, is to try the eye with various weak glasses, and note whether the replies are consistent; very probably a flat glass or a weak concave will be said to "improve" or "magnify" very much. Again, atropine may be put into the *sound* eye, and when it has fully acted the patient be asked to read small print with both eyes; if he reads easily the imposture is clear, for he must be reading with the so-called "blind" eye. If absolute blindness of one be asserted the state of the pupil will be of much help (unless the patient have used atropine); if it acts independently of its fellow, and freely, the retina and nerve cannot be very defective (p. 26).

Asserted defect of both eyes is more difficult to expose,

and indeed, it may be impossible to absolutely convict the patient if he is intelligent and has had access to means of information. The state of the pupils, of the visual fields, and of color perception, are the most reliable tests.

---

## CHAPTER XVIII.

### TUMORS AND NEW GROWTHS.

**A. FOR TUMORS AND GROWTHS OF THE EYELIDS see pp. 56—59.**

The following may here be added.

*Nævus* may occur on the eyelids, and implicate the conjunctiva, both of the lids and eyeball. Deep nævi may degenerate and become partly cystic.

*Dermoid tumors (cystic)* are not uncommon, being generally situated at the outer end of the eyebrow, much more rarely near the inner canthus. They lie beneath the orbicularis, the subjacent bone being sometimes superficially hollowed, and differ from sebaceous cysts by their greater depth and by the absence of adhesion to the skin. They often grow faster than the surrounding parts, and may then need extirpation, the thin cyst wall being carefully and completely removed through an incision parallel with and situated in the eyebrow. They contain, besides sebaceous matter, some short hairs.

A small *marginal fleshy wart* is sometimes seen on the free border of the lid. It is red, moist, and attached by a broad pedicle, and moulded both against the border of the lid and against the cornea. It is not definitely papillary, and some-

times seems to arise from the orifice of a meibomian canal. It causes some irritation, and is best snipped off.

#### B. TUMORS AND GROWTHS OF THE CONJUNCTIVA AND FRONT OF THE EYEBALL.

*Cauliflower warts*, exactly like those on the glans penis, are sometimes seen on the ocular and palpebral conjunctiva and caruncle. They have narrow pedicles, and the body of the wart is flattened by pressure like a cock's-comb. They should be snipped off, but fresh ones are apt to spring up.

*Lupus of the conjunctiva* is generally accompanied by lupus of the skin, and sometimes of the oral mucous membrane. The conjunctiva is thickened, irregularly tubercular, and very vascular. The disease very seldom attacks the ocular conjunctiva, and is usually confined to a part of one eyelid. It is much benefited by repeated carefully localized cauterizations with pure nitrate of silver or the actual cautery.

The eyelid is now and then the seat of diffused gummatous inflammation in the tertiary stage of syphilis. The tarsus is especially affected, and its infiltration gives rise to a hard, indolent swelling of the whole lid.

Chancres and tertiary syphilitic ulcers on the lids have been referred to at p. 59.

*Pinguecula* is a little spot of yellowish color, looking like adipose tissue in the conjunctiva, close to the inner or outer edge of the cornea. It consists of thickened conjunctiva and subconjunctival tissue, and contains no fat. It is commonest in old people, and in those whose eyes are much exposed to local irritants. It is sometimes a cause of apprehension to its possessor, but is not in reality of the slightest consequence.

*Pterygium* is a triangular patch of thickened conjunctiva, generally placed in the palpebral fissure, its apex pointing

towards, or encroaching upon, the cornea. Pterygia vary much in thickness, vascularity, and size. The disease is to be distinguished from opacity of the cornea following ulceration, and from the cicatricial bands (symblepharon) which often form between lid and globe after burns or wounds of the conjunctiva. Pterygium is rare in English practice, being seldom seen except in those who have at some time lived in hot countries. It is often progressive. The best treatment is to dissect it up from its apex and transplant it into a cleft in the conjunctiva below the cornea; this is more effectual than excision or ligature.

*Cysts* of minute size with thin walls and clear watery contents are not uncommonly seen in the ocular conjunctiva near the inner or outer canthus; sometimes they are elongated and beaded. They are probably formed by distension of the valved lymphatic trunks running from the neighborhood of the cornea towards the canthi.

*Dermoid tumors (solid)* of the eyeball are much scarcer than the cystic dermoids of the eyebrow (p. 236). They are whitish, smooth, hemispherical and firm, and generally placed in the palpebral fissure. They may be wholly on the conjunctiva and movable, or partly on the cornea and fixed. They are solid, and hairs may grow from their surface. They are often combined with other congenital anomalies of the eye or lids. When seated on the cornea they cannot be entirely removed.

In some cases of *episcleritis*, quite a considerable swelling may form, and be mistaken for a tumor (see p. 116).

*Malignant tumors* arise much less commonly on the front of the eye than in the choroid or retina. They may be either epithelial or sarcomatous. An injury is often stated to be the cause of the growth.

*Epithelioma* may begin on the ocular conjunctiva, in which

case it remains movable, or at the sclero-corneal junction, when it quickly encroaches on the cornea, infiltrates its superficial layers and becomes fixed. It may be pigmented. When such a growth is not seen until late it will perhaps be as large as a walnut, cover, or surround the cornea, and present a papillary or lobulated surface, and the glands in front of the ear may be enlarged.

*Sarcoma* in this region may be either pale or pigmented. It generally arises at the sclero-corneal junction, and when small the conjunctiva is traceable over it. But in advanced cases it may be impossible from the clinical features, to diagnose the nature of a tumor in this part.

Movable tumors (*epithelioma*) not involving the cornea may be cut off, but are very likely to recur ; and recurrence is still more likely in the case of growths fixed to the cornea or sclerotic. Removal of the eyeball at an early date, especially in the case of sarcomata, is the best course in the majority of cases.

The lachrymal sac is sometimes the seat of morbid growths, which may be at first mistaken for chronic thickened mucocele (p. 63).

*Fibro-fatty growth*, in the form of a yellowish, lobulated, or tongue-like protrusion from between the lid and the globe, is rather a curiosity than of much importance. It generally lies in front of the lachrymal gland. It is believed to be congenital, but is apt in after-life to grow more in proportion than the surrounding parts.

*Cystic tumors* may be met with beneath the palpebral conjunctiva. Some are caused by occlusion and distension of a duct of the lachrymal gland (p. 61), but others cannot be so explained (*see Nævus*). Fibrous, and even bony tumors are occasionally seen in the substance of the upper lid, perhaps starting from the tarsus; and soft, pedunculated (polypoid) growths have been met with in the sulcus between lid and globe.

**C. TUMORS IN THE ORBIT.**

Protrusion of the eye (*proptosis*), with or without lateral displacement and limitation of its movement, is always the result of a tumor of any notable size in the orbit. As a rule, there are no inflammatory symptoms (see exceptions below). It is obvious that the diagnosis of the size, attachments, and nature of growths in the orbit, must often be doubtful even for the most experienced surgeon, since the deep parts of the orbit cannot be explored.

A tumor in the orbit may have originated in one of the proper orbital tissues or in the lachrymal gland, in the periosteum, upon or within the eyeball, from the optic nerve; or it may have encroached upon the orbit from one of the neighboring cavities. Tumors in the orbit when fluctuating may be either cystic or ill-defined: they may be pulsating or solid, and either movable or fixed by broad attachments to the wall of the cavity. Sight is very often damaged or destroyed in the corresponding eye by pressure on the optic nerve, or by its implication in the orbital growth (see also *Intraocular Tumors*, p. 246).

(1.) *Distension of the frontal sinus* by retained mucus causes a well-marked, fixed, usually very chronic swelling, not adherent to the skin, at the upper-inner angle of the orbit. At first it is bony, but when advanced it fluctuates. Its course is usually slow, but acute suppuration may supervene, and the swelling may be then mistaken for a lachrymal abscess (p. 64). There is generally a history of injury. The aim of treatment is to re-establish a permanent opening between the floor of the sinus and the nose. The most prominent part of the swelling is freely opened; a finger is passed up the nostril, and the floor of the distended sinus perforated on the finger by a trocar introduced from above through the incision. A thick seton or small drainage-tube

is then passed through the hole so made and brought out at the nostril; it must be worn for several weeks or months.

(2.) *Ivory exostoses* sometimes grow from the walls of the same sinus or from neighboring parts, beginning comparatively early in life, increasing very slowly and causing absorption of some portions of their containing walls. In thinking of removing these tumors the serious danger of fracturing the cranial walls of their containing cavity, and wounding the dura mater, must be taken into account.

(3.) Tumors encroaching on one or both orbits from the base of the skull, the antrum, the nasal cavity, or the temporal fossa generally admit of correct diagnosis, but their treatment does not belong to the ophthalmic surgeon. The suspicion of tumor on the inner or lower wall of the orbit should always lead the ophthalmic surgeon to an examination of the palate, pharynx, and teeth, of the permeability of each nostril, of the functions of the cranial nerves, of the state of the glands behind the jaw on both sides, and to an inquiry as to epistaxis or discharge from the nose.

(4.) *Pulsating and fluctuating tumors of the orbit and cases of proptosis with pulsation* may be due to:—(a.) True aneurism of the ophthalmic artery or one of its branches (but this is very rare). (b.) False aneurism from rupture of an artery (or rarely of a true aneurism). Most of these cases are the result of injury to the head or orbit; they vary much in the rapidity of onset of the symptoms and the presence or absence of inflammatory changes in the skin and conjunctiva. (c.) In some cases presenting all the symptoms of aneurismal tumor of the orbit, post-mortem examination has disclosed only some cause of compression of the ophthalmic vein at its exit from the cavity, *e. g.*, by an aneurism of the internal carotid or phlebitis of the cavernous sinus. (d.) Pulsating and erectile tumors well-defined and easily separable have also been met with.

The difficulty of diagnosis in cases of orbital pulsating tumors is thus very great. In examining a case we must note the effect of:—(1) compression of the common carotid on the same side; (2) steady pressure on the eyeball through the closed lids, whether on removing the pressure the former state is *slowly* or *quickly* reproduced; (3) the seat of greatest pulsation, whether the pulsation is strong or weak, the effect of posture, the presence of a bruit heard by the stethoscope or at a distance through the air, and the character of any sound heard by the patient in his own head; (4) pain and inflammatory symptoms and history of injury; pain is often severe in cases of traumatic aneurism with extravasation and orbital inflammation.

Ligation of the common carotid has been practised with good results in a considerable number of cases of pulsating orbital tumor; but the treatment of these cases does not belong to the ophthalmic surgeon.

(5.) A tumor which fluctuates freely, does not pulsate, is free from inflammatory symptoms, and not connected with the frontal sinus, may be a chronic orbital abscess (see also p. 61), a hydatid, or a cyst containing bloody or other fluid and of uncertain origin. An exploratory puncture should be made after sufficiently watching the case, and the further treatment must be conditional. Perfectly clear, thin fluid probably indicates hydatid, and in this case the swelling is likely to return after puncture and the cysts to need removal through a freer opening. The echinococcus hydatid (the only large one infesting man) often contains daughter-cysts, some of which escape puncture. Suppuration may take place around any hydatid.

(6.) Examination leads to the diagnosis of a *solid tumor limited to the orbit*. We have next to determine, if possible, in what part of the cavity the growth began, whether in the eyeball or optic nerve, or in some of the surrounding tissues.

We therefore examine the globe for symptoms of intraocular tumor, particularly detachment of retina, cataract and glaucoma (p. 246).

Solid growths independent of the eyeball may arise (*a*) from the *periosteum*; these are firmly attached by a broad base, are generally malignant, and seldom admit of successful removal. (*b*) The *lachrymal gland* is the seat of various morbid growths, including carcinoma (compare p. 61); the diagnosis is often easy, since the chief portion of the growth will be in the position of the gland, and a large part of it can be explored by the finger. Although such a growth is often attached firmly to the orbital wall, its position, lobulated outline, and well-defined boundary will often lead to a correct conclusion. Tumors of the lachrymal gland should always be removed if they are increasing; for we can never feel sure that they are innocent. (*c*) Solid tumors originating in some of the softer orbital tissues, especially the form known as cylindroma, or plexiform sarcoma, occur more rarely. (*d*) Tumors of the optic nerve are rare; they have occasionally been extirpated without removing the globe; they usually cause blindness and neuro-retinitis, but no absolutely pathognomonic symptoms.

When the orbital tumor is found during operation to be adherent to the wall or to infiltrate the tissues around it, chloride of zinc paste should be applied on strips of lint, either at once, or the day after the operation, when oozing has ceased and suppuration has not yet begun. If the periosteum is affected it is to be stripped off and the paste applied to the bare bone. Hemorrhage from the apex of the orbit, after removal of the globe and tumor, can always be controlled by perchloride of iron and a firm compress.

In every case of suspected primary orbital tumor (unless the growth be quite clearly limited to the lachrymal gland), the question of syphilis must be very carefully gone into.

Neither periosteal nor cellular nodes are common in the orbit, but both varieties occur sometimes, and disappear under proper treatment.

#### D. INTRAOCULAR TUMORS.

By far the commonest forms are glioma of the retina and sarcoma of the choroid.

*Glioma of the retina* is always a disease of infancy or early childhood, the patients being generally under two years old when first brought for treatment; it may, however, be present at birth, and may begin as late as the eleventh or twelfth year. It is a very soft small round-celled growth from the granule layers of the retina, and either grows outwards causing detachment of the retina, or inwards into the vitreous; often several, more or less separate, lobules are present. It runs a comparatively quick course, filling the eyeball in a few months, spreading by contact to the choroid, and thence to the sclerotic and orbit. It has an especially great tendency to travel back along the optic nerve to the brain; it may cause secondary deposits, in the brain and in the scalp, and more rarely in distant parts. If the eye be removed before either the optic nerve or the orbital tissues are infiltrated, the cure is radical, but in the more numerous cases, where the patient is not seen till what may be called, clinically, the second stage (see below), a fatal return occurs in the orbit or within the skull. Glioma sometimes occurs in both eyes one after the other, and in several children of the same parents.

The earliest symptom is a shining whitish appearance deep in the eye, and the child's mother then soon finds that the eye is blind. As neither pain nor redness is present the case is often not brought for advice until several months after this discovery is made. When the eye begins to protrude, or becomes red and painful, the child is brought. In this (the

second) stage there is generally some congestion of the scleral vessels, and a white, pink, or yellowish reflection from behind the lens (which remains clear), some steaminess of the cornea, dilatation of the pupil and increase of tension ; and there may be enlargement or prominence of the eyeball. On focal examination some vessels can generally be seen on the whitish background, and white specks of calcareous degeneration are sometimes present.

Cases are not very uncommon in young children, in which the above appearances are closely simulated by inflammatory changes in the vitreous, often with detachment of the retina, and the differential diagnosis is sometimes impossible. The presence of iritic adhesions, the history of a definite inflammatory attack preceding the white or yellow appearance in the pupil, and the fact that the tension is normal or subnormal are the points in which these cases differ most from glioma ; but when there is any doubt the eye should be excised.

*Sarcoma of the choroid* (including the ciliary body) is a growth of late or middle life, being rarely seen below the age of 35. The majority of these tumors are pigmented (melanotic), some being quite black, others colored to different degrees in different parts, a few are quite free from pigment. Some are spindle-celled or mixed, others composed of round cells; some are truly alveolar, but in many specimens there is very little connective-tissue stroma, and no very defined arrangement of the cells. These tumors are moderately firm but friable; some are very vascular, and hemorrhages often occur. The tumor generally grows from a broad base, and forms a well-defined rounded prominence, pushing the retina before it ; and hemorrhage or fluid effusion generally takes place round the base of the growth, so that the retinal detachment is usually much more extensive than the tumor. These tumors often grow slowly so long as they are wholly contained within the eye ; two, three, or more

years may pass before the growth passes out of the eye and invades the orbit. Though this does not usually occur till the globe is filled to distension by the growth, it may happen much earlier, the cells passing out along the sheaths of the perforating bloodvessels, and producing large extraocular growths, while the intraocular primary tumor is still quite small. The lymphatic glands do not enlarge, but there is great danger of secondary growths in distant organs and tissues, especially the liver, and this risk is not entirely absent even when the eye tumor is quite small. Hence early removal is of the utmost importance, and a good, though not too confident, prognosis may be given when the optic nerve and tissues of the orbit show no signs of disease.

*Symptoms and course.*—If the case is seen early, when defect of sight is the only symptom, the tumor can often be seen and recognized by its well-defined rounded outline, some folds of detached retina often being visible near it. There will seldom be either pain or redness, and the pupil, cornea, and eye-tension may be quite natural. But sooner or later the tumor in its growth sets up symptoms of acute or subacute glaucoma with much pain, and causes secondary cataract, and it is now that relief is usually sought (second stage). Unless some part of the tumor happen to be visible outside the sclerotic or project into the anterior chamber, a positive diagnosis cannot now be given on account of the opacity of the lens, although by exclusion we may often arrive at great probability. If the eye be left alone, or iridectomy be performed, glaucomatous attacks and pain will recur and the eye will either enlarge and gradually be disorganized by the increasing growth, which will then quickly fill the orbit and fungate, or a deceptive period of quiet may follow, and perhaps even some shrinking and reduction of tension may occur, after which the growth will make a fresh start and become apparent. It is chiefly in very old patients that this slow course is noticed. Sarcoma is especially likely to form

in eyes previously injured, or in eyes already shrunken from previous disease.

Thus it is apparent that in a majority of cases the diagnosis of choroidal tumor can only be made conjecturally. We suspect tumor and urge excision in the following cases. (1) When an eye that has been blind for some months or years becomes painful, congested, and glaucomatous (there being no glaucoma of the other eye), and particularly if there be secondary cataract. If both be glaucomatous the question of tumor will hardly arise, for the case will then usually be one of primary glaucoma. (2) Similar eyes with normal or diminished tension are best excised as possibly containing tumor. (3) In extensive detachment of retina confined to one eye, without history of injury or evidence of myopia, the patient should be warned, or the eye excised, according to circumstances. The operation of puncturing the sclerotic, used in some cases of detachment, has lately been proposed (Hirschberg) as a means of distinguishing detachment by tumor from separation by fluid only; if a tumor were present the detachment would not subside.

In all suspicious cases the cut end of the optic nerve of the excised eye should be carefully looked at, and if it be pigmented or thickened another piece should be at once removed, and the orbit searched by the finger for evidence of growth; the surface of the eye should also be carefully examined for external growths. When infection of the nerve or orbit is suspected chloride of zinc should be applied as already directed.

In a few rare cases tubercular growths of large size occur in the choroid. The diagnosis is uncertain till after excision, and the treatment differs in no way from that of malignant growths. The patients are generally young.

*Tumors of the iris* are rare. Melanotic as well as unpigmented sarcomata are occasionally met with, and have been extirpated by removing the affected part through a corneal

incision. Sebaceous or epithelial tumors are also seen ; they are nearly always the result of transplantation of epithelium or even of a hair, into the iris through a perforating wound of the cornea.

In rare cases cystic tumors with thin walls are formed in connection with the iris, particularly in eyes operated on for cataract.

Iritis and keratitis punctata may occur in the early stage of a sarcoma of the iris ; and there may for a time be difficulty in distinguishing between such a case and syphilitic iritis accompanied by a large nodule (p. 110).

---

## CHAPTER XIX.

### ERRORS OF REFRACTION AND ACCOMMODATION.

WHEN the length of the eye is normal and the accommodation relaxed, the percipient or rod and cone layer of the retina is situated exactly at the principal focus of the lens

Fig. 49.

system (*i. e.*, of the cornea and crystalline lens) ; only parallel rays are focussed on the retina, and conversely pencils of rays emerging from this retina are parallel on leaving the

eye (Fig. 49). This, the condition of the normal eye in distant vision, is called emmetropia (Em.); and the same eye ceases to be emmetropic when accommodating for a near object. All permanent departures from the condition in which the retina lies at the principal focus are known collectively as ametropia.

In the normal eye the yellow spot of the retina is situated 15 mm. (neglecting fractions) from the posterior pole of the lens, and the posterior focal length of the refractive media (lens system), measured from a certain point in the anterior chamber, is nearly 20 mm. The focal length of the cornea is 31 mm.; that of the lens varies from 43 mm. in Em., to 33 mm. when the eye is accommodated for near objects. The optical centre, or crossing point for the axial rays of light, practically coincides with the posterior surface of the lens, and is, therefore, about 15 mm. from the retina. The length of the visual axis (a line joining the y. s. with a point close to, but usually a little to the inner side of, the centre<sup>1</sup>) is about 23 mm.; the centre of movement of the eyeball is placed somewhat behind the middle of this axis, and about 6 mm. behind the posterior surface of the lens.

Fig. 50.

In emmetropia rays from any near object, *e. g.*, divergent rays from *Ob*, Fig. 50, will be focussed behind the retina (at *CF*), because every conjugate focus of a lens is further

<sup>1</sup> The *optic axis* does not quite coincide with the *visual axis* or *visual line*, but passes from the centre of the cornea through the optical centre of the eye to a point lying between the y. s. and o. d.

from it than its principal focus. Reaching the retina before focussing, such rays will form a blurred image, and the object *Ob* will therefore be seen dimly. But by using accommodation the convexity of the crystalline lens can be increased and its focal length shortened, so as to make the conjugate focus of *Ob* coincide exactly with the retina (cf, Fig. 51).

Fig. 51.



Under this condition the object *Ob* will be clearly seen, whilst at the same time the image of a distant object, which in the emmetropic state was formed on the retina, will now lie in front of it (*f*, Fig. 51), and the distant object will appear indistinct.

In Fig. 50, if the retina, instead of being situated at *f*, were put back to *c f*, a clear image would be formed of an object at *Ob*, without any effort of accommodation, whilst objects farther off would be focussed in front of the retina. This state, in which the posterior part of the eyeball is too long, so that, with the accommodation at rest, the retina lies at the conjugate focus of an object at a finite distance, is called Short sight or Myopia (M.).

In Fig. 52 the inner line at *R* is the retina, and *f* the principal focus of the lens system. Pencils of rays emerging from *R* will, on leaving the eye, be convergent, and meeting at the conjugate focus *R'* will form a clear image in the air. Conversely, an object at *R'* will form a clear image on the retina (*R*). The image of every object at a greater distance than *R'* will be formed more or less in front of *R*, and every such object must, therefore, be seen indistinctly. By exert-

ing accommodation, however, objects nearer than  $r'$  will be seen clearly, just as in the normal eye (compare Figs. 50 and 51; see p. 30).

The furthest distance of distinct vision, whether in myopia or other conditions, is called *punctum remotum* ( $r$ ); the nearest point, *i. e.*, with full action of accommodation, is *punctum proximum* ( $p$ ) (p. 30 (13)).

Fig. 52.



In Myopia the indistinctness of objects beyond the far point ( $r$ ) is lessened by partly closing the eyelids. This habit is often noticed in short-sighted people who do not wear glasses, and from it the word myopia is derived.

The distance of  $r$  ( $r'$ , Fig. 52), from the eye will, of course, depend on the distance of its conjugate focus  $R$ , *i. e.*, upon the amount of elongation of the eye. The greater this elongation, the greater the distance of  $R$  from the crystalline lens, the less will be the distance of its conjugate focus  $r'$  ( $= r$ ), the higher will be the myopia, and the greater the indistinctness of distant objects. If the elongation of the eye be very slight,  $R$  nearly coinciding with  $F$ ,  $r'$  ( $= r$ ) will be at a much greater distance, and distant objects will be less indistinct. The retinal image formed in a myopic eye is larger than that of the same object formed in a normal eye at the same distance, and so a myopic person can distinguish smaller objects at the same distance than one with normal eyes.

*Symptoms of myopia.*—In low degrees the patient complains that he cannot see distant objects so well as other

people ; in moderate and high degrees his complaint is often rather that he can only see distinctly when things are held very close, for objects a few feet off are so indistinct that many such patients neglect them. On inquiry we shall generally find that distant sight was good till from about eight to twelve years of age, that it has been getting shorter since then, and that the defect is either still increasing or has become stationary.

In many cases, no other complaint is made ; but in a certain number complications are present. There is often intolerance of bright light, an additional cause for the half-closed lids and frowning expression so often noticed. Aching of the eyes is a very common and troublesome symptom, and frequently shows that the myopia is increasing ; it is often brought on and always made worse by over use of the eyes, but sometimes is very troublesome when quite at rest, and even in bed at night. One or both internal recti frequently become weakened in myopia, so that convergence of the optic axes for near vision becomes difficult, painful, or impossible, and various degrees of divergent strabismus result ; this occurs oftenest, but by no means only, in the higher degrees of M., where  $r$  is so near that binocular vision involves a strong effort of convergence. Double vision is often complained of when this "muscular asthenopia" or "insufficiency of the internal recti" is slight or only occasional, but is seldom present when a constant divergent squint has been established. The lower degrees of M. are sometimes accompanied by excessive but involuntary contraction of the ciliary muscle ("spasm of accommodation") by which M. is apparently increased, and the habitual approximation of objects which thus becomes necessary is one cause of still further elongation of the eye and increase of the structural M. Floating specks (*muscœ volitantes*) are especially common and troublesome in myopia.

*Objective signs and complications.*—In high degrees of M. the sclerotic is enlarged in all directions (Fig. 53), the

Fig. 53.



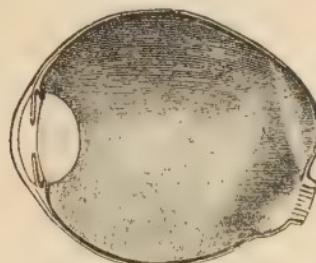

Section of a highly myopic eyeball. The retina has been removed.

eye often looks too prominent or too large, and its movements are somewhat impeded. But the apparent prominence and size of the eye depend on too many other factors to be safely relied upon as guides to the diagnosis of myopia (p. 21).

The existence of myopia is made certain by the ophthalmoscope in three different ways. (1) By direct examination (p. 47 (2.)), the image of the fundus formed in the air (Fig. 52) is clearly visible to the observer, provided he is not nearer to it than his own near point, *p*. It is an inverted image and magnified, the enlargement being greater the further it is formed from the patient's eye, *i. e.*, the lower the myopia. For very low degrees this test is not easy to use, because of the great distance (3' or 4' *e. g.*), that must intervene between observer and patient. It is easily applied, however, if the image be not more than about 18" in front of the patient. When with the mirror alone, some of the retinal vessels or a part of the disk are clearly seen at a distance of 2' or less from the patient, the image is known to be inverted and the eye therefore myopic, if when the observer slightly moves his head from side to side the image seems to move in the opposite direction. The formation of

this image may be studied by looking through a convex lens at an object placed a little beyond its principal focus; at a certain distance from the lens a clear inverted image of the object will be seen, which when the observer's head is moved, will move in the opposite direction (compare pp. 47 and 37).

(2.) By indirect examination the disk in M. appears smaller than usual. If, now, the large lens be gradually withdrawn from the patient's eye, the disk will seem to increase in size. This test like the former is less applicable in low degrees of M.

(3.) By direct examination no clear view of the fundus is obtained if the distance between patient and observer be less than that at which the inverted aerial image ( $r'$ , Fig. 52) is formed; and as  $r'$  is necessarily formed at some distance in front of the myopic eye it will be invisible if the observer go close to the patient. Hence, if on going close to the patient the observer cannot, either by relaxing or using his accommodation (see p. 47-9), see any details of the fundus clearly, the patient is myopic (opacities of the media being, of course, excluded). This test is applicable to all degrees of M., but the complete voluntary relaxation of accommodation, which is necessary for success, requires some practice. The tests (1) and (2) are on the whole most generally useful for beginners.

In a large proportion of cases the elongation of the eye causes atrophy of the choroid on the side of the optic disk next to the yellow spot (the apparent inner side in indirect examination). This change occurs in the form of a crescentic patch (Fig. 54) of yellowish-white or grayish color, whose concavity is formed by the border of the disk, whilst its convex side curves towards the yellow spot, and it is commonly known as the "myopic crescent." It is also called a "posterior staphyloma" because it indicates a localized bulging of the sclerotic (compare Fig. 53). It varies in size

from the narrowest rim to an area several times that of the disk, and may form a zone entirely surrounding the disk (Fig. 55) instead of a crescent; there may also be separate spots of atrophy or diffused thinning of the choroid beyond

Fig. 54.



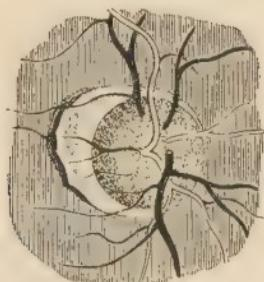

Myopic crescent or small posterior staphyloma (Wecker and Jaeger).

the bounds of the crescent, especially in a horizontal direction towards the yellow spot. As a rule the higher the myopia the more extensive are these choroidal changes, but the relation is by no means a constant one, and occasionally even in high degrees we find no crescent. Hemorrhages may occur from the choroid in the same region, and leave some residual pigment (pp. 160 and 163). Owing to the steepness of the bulging of some cases of M. the disk is tilted and appears oval because seen at "three-quarter face" instead of "full face" (Fig. 55). The disk is sometimes markedly pale on the side next the yellow spot when the staphyloma is large.

There is in myopia a great liability to liquefaction of, and the formation of hemorrhagic opacities in, the vitreous, and, still worse, to detachment of the retina. A very large proportion of all the retinal detachments occur in myopic eyes. A blow on the eye often appears to have caused the detachment, though often not until after a considerable interval. In high degrees of M. the lens frequently becomes cataractous, the cataract generally being cortical and complicated with disease of the vitreous (p. 150).

Thus we arrive at a sum total of serious difficulties and risks to which myopic persons are subject, especially when the myopia is of high degree. It is only when the degree is low (less than  $\frac{1}{20}$ th), and the condition stationary that the

Fig. 55.



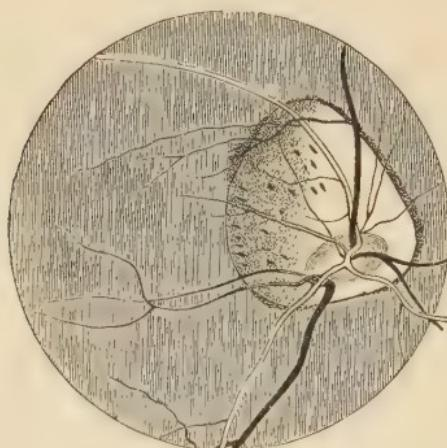

Large posterior staphyoma (Liebreich).

popular idea of "short sight" being "strong sight" is at all borne out, or that the later onset of presbyopia counterbalances the disadvantages of bad distant vision.

*Causes.*—The tendency to M. is often hereditary, several near relatives often being affected. But in most cases it is acquired by the prolonged use of the eyes in looking at objects held at a very short distance; the strain on the internal recti counterbalanced, it may be, by a corresponding tension on the external recti, is believed to act by slightly bulging out the unprotected posterior pole of the sclerotic. The concomitant tension of the accommodation probably aids by bringing on congestion of the uveal tract (as it certainly appears to do of the disk), and thus predisposes to softening and yielding of the tunics; to this congestion the habit of stooping over the book or work also contributes by retarding the return of blood. It is evident that if the disease be once

started by such causes they will tend powerfully to increase it. Myopia is a disease of childhood and early adult life, seldom increasing after about twenty-five, unless under special circumstances ; but general enfeeblement of health, as after severe illness or prolonged suckling, seriously increases the risk of its increase. Any condition of imperfect sight in childhood in which better sight is gained by holding all objects very close is likely to bring on M.; and so we find it disproportionately common amongst those who from childhood have suffered from corneal nebulae, partial (especially lamellar) cataract, heredito-syphilitico choroiditis, or a high degree of astigmatism (p. 272).

The *treatment* is divisible into (1) prophylactic and (2) remedial. 1. Much may be done to prevent M., or to check its increase when it has begun, by regulating the light, the books, and the desks used by children, so as to remove the temptations to stooping. Children should not be allowed to read or work by flickering or dull light; and as we write and read from L. to R., it is best, whenever possible, to sit so that the light comes from the left, and throws the shadow of the pen towards the right and away from the object looked at. A myopic child should be prevented from fully indulging his bent, which is generally strong, for excessive reading.

2. Suitable glasses are to be worn (*a*) to give clear vision of distant objects, *i. e.*, for making the eye emmetropic ; (*b*) to allow of reading and working at a greater distance. The former is important only for educational purposes, that the patient may see what is about him as clearly as other people; as the strain on the internal recti in near vision ceases when the gaze is directed in the distance, whether vision be distinct or not, glasses for distant vision have no effect on the progress of the myopia, and we do not insist upon them on medical grounds. But by somewhat increasing the distance of the natural far point (*r*), from the eyes

we lessen the tension on the internal recti in near vision, and diminish the temptations to stooping and to reading by bad light, and so help to check the progress of the disease; hence glasses for near work are important in the higher degrees of myopia (from  $\frac{1}{2}$  upwards) in early life. When the disease has been stationary for years, however, we may generally leave this point to the patient's own choice.

For either purpose we must first measure accurately the degree of M. (a) In Fig. 56 let  $r$  be the far point, and let it be 10" in front of the patient's eye, so that he can see nothing clearly at a greater distance than 10". He is required to see distant objects (objects seen under approximately parallel rays) clearly. A concave lens is interposed of strength sufficient to give to parallel rays a degree of divergence, as if they came from  $r$ . The focal length of this lens will be the same as its distance from  $r$ ; and, as it is placed close to the eye, its focal length will be very nearly the same as (a little shorter than) the patient's far point.

Fig. 56.



Therefore, if we measure the distance of  $r$  from the patient's eye a lens of nearly the same (usually rather shorter) focal length<sup>1</sup> will fully neutralize his myopia. In practice he will

<sup>1</sup> It is sometimes stated that the glass chosen for distance is rather *weaker* than is indicated by the distance of  $r$  from the crystalline lens, the accommodation causing an apparent increase of M. This is true only in low degrees of M., and not always even in them; a large number of the patients choose a somewhat *stronger*

choose a rather higher lens if the  $M.$  be uncomplicated ; whilst, if owing to complications (p. 255) there be considerable defect of vision,  $M.$  will often prove to be less than, judged by this test, we should expect. Hence the rule is to begin the trial with a lens considerably weaker than the one which, judging by the greatest distance of distinct vision, we expect the patient to choose, and to try successively stronger ones till the best result is reached. The weakest concave glass which gives the best attainable sight for the distant test types (p. 30) is the measure of the  $M.$ , and this glass, *but not a stronger one*, may be safely worn for distant vision.

(b) Often a glass is needed with which the patient will be able to read or sew at a greater distance than his natural far point. Theoretically the fully correcting glass (*a*) would suit, since it gives to all rays a course which, in relation to the retina, is the same as that of the rays entering a normal eye. But this glass cannot safely be given in the higher degrees of  $M.$ . The lens which fully corrects the myopia diminishes the size of the retinal images so much that the patient is tempted to increase them again by approaching the object nearer ; again, the accommodation is defective, at least in the higher degrees of  $M.$ , and, as the fully correcting lens requires full accommodation, it will lead to over-straining if the function be weakened, and so cause discomfort, if nothing worse. For these two reasons the rule is to give, for near work, a glass which will diminish the myopia, but not fully correct it.

Let  $M.$  be  $\frac{1}{5}$ , then  $r$  will be at (nearly)  $5''$  from the eye. A glass is required with which the patient shall be able to read at  $12''$ , or which shall remove  $r$  from  $5''$  to  $12''$ , *i. e.*, shall leave the patient with  $M. \frac{1}{12}$ . We must, therefore, correct the difference between  $\frac{1}{5}$  and  $\frac{1}{12}$  ( $\frac{1}{5} - \frac{1}{12} = \frac{1}{8}$ ) ; and

lens than is indicated by  $r$ , a glass stronger, by the distance between its own central point and the optical centre of the eye.

a concave lens of  $8\frac{1}{2}''$  focal length will make rays from  $12''$  diverge as if they came from  $5''$ . But even this partially correcting lens may diminish the images so much that, if vision is imperfect from extensive choroidal changes, reading at the prescribed distance will be impossible or so difficult to learn that the patient will give it up and bring the object nearer again ; it is, therefore, often advisable, even for partial correction, to order a weaker lens that is optically correct.

Aching from preponderance of the external over the internal recti (insufficiency of the internal recti, pp. 191 and 252), if not cured by partially correcting glasses, is often best treated by division of the external rectus of one or both eyes. This operation may always be done when there is a marked divergent squint even if the squint be variable.

Prismatic spectacles (p. 34), the bases of the prisms being towards the nose, are found by some practitioners to be very serviceable for reading, in cases of muscular insufficiency. By deflecting the entering light towards their bases the prisms give to rays from a certain near point a direction as if they came from a greater distance, and thus lessen the need for convergence of the optic axes. The prisms may be combined with concave lenses.

Myopia may be caused not only by elongation of the eye, but by increase of the refractive power of the cornea or lens. Thus, in conical cornea (p. 94) the curvature of the central part of the cornea is increased (*i. e.*, its focal length shortened), and though there be no posterior elongation of the eye the principal focus lies in front of the retina, often very far in front, and the eye is consequently myopic. In commencing cataract, the lens sometimes becomes either more convex by swelling, or more highly refractive, and the result is a certain degree of myopia. M. is sometimes simulated

in H., and actual M. increased by needless and uncontrollable action of the ciliary muscle (see p. 252).

## HYPERMETROPIA.

Hypermetropia (H.) is optically the reverse of myopia. It is one of the commonest conditions we have to treat. The eyeball is too short, so that when the accommodation is relaxed the retina lies within the principal focus of the lens-system. As rays from an object within the principal focus of a convex lens emerge from the lens divergent, so pencils of rays leaving a hypermetropic eye are divergent; and, conversely, only rays already convergent can be focussed on the retina. H. always dates from birth and does not afterwards increase, except slightly in old age (p. 262). But it may diminish and if neglected even give place to M. by the elongation of the eye. In Fig. 57 the curved line represent-

Fig. 57.



ing the retina is in front of F. (compare Fig. 49). Consequently, parallel rays will, after passing through the lens, meet the retina before focussing and form a blurred image, whilst divergent rays, meeting the retina still further from their focus, will form an even worse image (Fig. 50); and hence, neither distant nor near objects will be seen clearly. But by using accommodation the focal length can be shortened until the focus lies exactly upon the retina (Fig. 58), and distant objects are clearly seen; and additional accommodation will give also distinct vision of near objects (com-

pare Fig. 51). A little consideration will show that the competence of the ciliary muscle to give these results will

Fig. 58.



depend in any given case, 1st, on the degree of advancement of the retina in front of  $F$ , *i. e.*, on the degree of shortening of the eye; and 2d, on the strength of  $A.$ , *i. e.*, on the extent to which the focal length of the lens can be shortened.

Fig. 59 may be taken for a section of a highly hypermetropic eye, the rays emerging from which are divergent.

Fig. 59.



The shortening here shown (about 5 mm.) would give a degree of  $H.$ , which for its correction would need accommodation equal to more than a  $2''$  lens; such a high degree is never seen, except when the crystalline lens is absent, as after operations for cataract (p. 154). The image formed on the retina of a hypermetropic eye is smaller than the retinal image of the same object placed at the same distance from a normal eye (compare p. 252).

In old age the crystalline lens becomes flatter and less refractive, and, therefore, an eye originally emmetropic is now

unable to focus parallel rays, on the retina, and becomes slightly hypermetropic ; this is termed acquired hypermetropia.

*Symptoms and results of hypermetropia.*—The *direct* symptoms are due to the insufficiency of the accommodation ; distinct vision of all objects whatsoever, not only near, but distant, requires accommodation proportionate to the degree of shortening of the eye. In a given case, A. being relaxed, let the rays on leaving the eye diverge, as if they proceeded from a point, 10" behind it (strictly 10" behind the crystalline lens). If parallel rays be passed through a convex lens of 10" focal length before entering the eye, they will receive such a degree of convergence as would focus them 10" behind it, and the additional refraction of the lens-system of the eye will focus them upon the retina ; this end can be equally gained by using A., so as to shorten the focal length of the crystalline lens to a corresponding extent.

If H. is slight or moderate and A. vigorous, no inconvenience will be felt either for near or distant vision. But if A. have been weakened by disease or ill health, or have failed with age, the patient will complain that he can no longer see near objects clearly for long together ; that the eyes ache or water, or that everything "swims" or becomes "dim," after reading or sewing for a short time (accommodative asthenopia). In children, the complaint will sometimes be of watering and blinking rather than of dimness, because they are not old enough to describe their symptoms. There is not usually much complaint or defect for distant objects. Many slight or moderately H. patients find no inconvenience till 25 or 30 years of age when accommodation has naturally declined by nearly one half (p. 279). Women are often first troubled after a long lactation, and men when they have had to work hard for examinations or in the office, or are suffering from chronic exhausting diseases.

But in the higher degrees of H. the greater part of the

accommodation is always needed from childhood upwards for distant sight ; and even the strongest effort does not suffice to give good vision of near objects, which consequently such a person never sees clearly. Such patients often partly compensate for the incurable dimness of near objects by bringing them still nearer, and so increasing the size of the retinal images. This symptom may be mistaken for myopia, but can be distinguished by the want of certainty in the patient's manner of placing his book, and by the fact that he often cannot at any distance whatever see the print easily nor read fluently. In these high degrees of H. even distinct distant vision is not constantly maintained, the patient often being content to let his accommodation go and see surrounding things dimly, except when his attention is roused.

In considerable H., as age advances, a point is reached at which the accommodation no longer suffices even for distant, and much less for near, vision. Such patients will tell us that they took to glasses for near work comparatively early, but will add that lately the glasses have not suited, and that they are unable to see clearly either at long or short distances. Ophthalmoscopic examination shows no change excepting H., and suitable convex glasses at once raise distant vision to the normal. Occasionally photophobia, slight conjunctival irritation and redness are present in H., but the former symptom is less common than in myopia (see also p. 191.)

The most important *indirect result* of H. is convergent strabismus. To understand how this arises we must remember that there is a certain constant relation between the action of the ciliary muscles and of the internal recti, that the accommodation can be exerted only to a very limited degree without convergence of the optic axes, and that for every degree of accommodation there is in the normal state a constant amount of convergence (p. 31). In H. accurate near sight needs, as we have seen, an excess of accommoda-

tion, *e. g.*, with H. of  $\frac{1}{16}$ , clear vision of an object at 16" will require as much A. as vision at 8" by a normal eye, and this A. cannot be exerted without converging for 8" (or nearly so). Such a person, therefore, has to do two things at once—to look at an object distant 16", and to make his optic axes meet at 8". The former object is gained by accommodating for the object 16" off, the second by converging the visual axis of one eye so as to meet that of the other at a distance of 8"; the converging eye will, therefore, not look at the object of regard, but will squint inwards, its axis cutting that of the first eye at 8" instead of at 16".

This convergent strabismus generally comes on early in childhood, as soon as the child begins to look attentively and use its accommodation vigorously in regarding near things. It is called *concomitant squint*, since it arises in companionship with the accommodation. In examining cases we shall be struck by finding that, (1) in some the squint is noticed only when A. is in full use, that it appears and disappears under observation according as the child fixes its gaze on a near object or looks into space; (2) in others the squint is constant, but is more marked during strong A.; (3) it is constant, invariable, and of high degree. The first variety is known as *periodic squint*. In most cases the squint always affects the same eye, but some patients squint with either eye indifferently (*alternating squint*). The constancy of the squint to one eye which is noticed in most cases, is generally accounted for by some original defect of the eye itself (such as a higher degree of H. or As., or a corneal opacity), which leads to its fellow being chosen for distinct sight. The squint causes diplopia, which is homonymous (p. 284), and to avoid this inconvenience, patients for the most part soon learn to ignore (or "suppress") the image formed in the squinting eye, the result usually being that this eye becomes defective and often almost blind (p. 231). This power of suppressing the false image is learnt most

easily in very early life. In alternating squint no permanent suppression occurs, and consequently both eyes remain good.

It will soon be noticed that squint is not present in every case of H. In very low degrees the necessary extra accommodation can be used without any extra convergence (relative accommodation, p. 31). In very high degrees, on the other hand, the effort needed for distinct vision, even of distant things, and *à fortiori* of near objects, is so great, that the child often sacrifices distinctness to comfort and binocular vision, using only so much accommodation as can be employed without over-convergence, and hence he does not squint. In a few cases a concomitant squint spontaneously disappears as the child grows up, a fact, perhaps, explained by an increased power of dissociating A. from convergence, or, perhaps, by a diminution of H. or even actual onset of M. from the elongation of the eye.

The *treatment* of H. consists in removing the necessity for overuse of A. by prescribing convex spectacles which, in proportion to their strength, supply the place of the increased convexity of the crystalline lens induced by A. In theory, the whole H. ought to be corrected by glasses in every case, and the eye be rendered emmetropic when its accommodation is at rest. But in practice we find it often better to give a weaker glass, at least, for a time.

If the accommodation be in abeyance (paralyzed by atropia) parallel rays being no longer focussed on the retina, but behind it, distant objects (and *à fortiori* near objects) will be indistinct. If, now, the patient look at distant objects through a convex lens of strength just sufficient to shorten the focus until it falls on the retina, distant objects will be seen clearly (Fig. 58). The focal length of this lens is the measure of the H.; the patient has H.  $\frac{1}{10}$  if a convex lens of 10" focal length is necessary for this purpose.

But if the accommodation be intact, the patient having constantly to use it for distant sight, is often unable to relax

it fully when a corresponding convex lens is placed in front of the eye; he will relax only a part, and this part will be measured by the strongest convex lens with which he can see the distant types clearly. The part of the H. which can be detected by this is called "manifest" (H. m.). The part remaining undetected, because corrected by the involuntary use of accommodation, is latent (H. l.). The sum of the H. m. and H. l. is the total (H.).

Now, most people can habitually use some A. for distance (and a corresponding excess for near vision) without inconvenience, and hence the full correction of H. is by no means always needful nor even agreeable to the patient. In many cases the correction of the H. m. is enough to relieve the asthenopic symptoms, at any rate, for a considerable time; but we often find that after wearing these glasses for some weeks or months the symptoms return, and a fresh trial will then show a larger amount of H. m., which must then again be corrected by a corresponding increase in the strength of the glasses. This process may have to be repeated several times until after a few months the total H. becomes manifest, and may be corrected. This method is most suitable for adults to whom the use of atropine for paralyzing A. and allowing the immediate estimation of the total H. is inconvenient or impossible; or from whom the glasses which correct the total H., as estimated by the ophthalmoscope (p. 49), without atropization, are found, if ordered at once, to be inconveniently strong. But for children there is seldom any gain and often no little inconvenience from following this gradual plan; with them the better way is to estimate the total H. either by the ophthalmoscope, or by glasses after the full use of atropine, and to correct nearly the whole of it.

*To examine for H.—(1.)* For H. m. Note the patient's vision for distant types at 20', then hold in front of his eye a very weak convex lens ( $+ \frac{1}{8}0$  or  $+ \frac{1}{4}0$ ), and if he sees as

well or better with it go to the next stronger lens, and so on until the strongest has been found which allows the best attainable distant vision ; this lens is the measure of the H. m.

(2.) For H. (total) —The easiest and most certain plan is to direct the patient to use strong atropine drops (sulphate of atropine gr. iv to  $\frac{3}{4}$ j) three times a day for at least two days, and then to test his distant vision with convex glasses. As in 1, the strongest lens which gives the best attainable sight is the measure of H.

If the observer be skilled enough he may, as stated at p. 49, estimate H. with almost as great accuracy by a refraction ophthalmoscope as by trial lenses, and this plan is often almost indispensable with children who are too young to give good answers, or are backward on account of their defective eyes. The total, or nearly the total, may often be found in this way without atropine if the examination be made in a very dark room, for then A. is generally quite relaxed, however persistently it may have acted when the patient was able to look attentively at objects in the light. But it is often better in practice to use atropine before making this estimation.

The next question is, whether the glasses are to be worn always, or only when the accommodation is specially strained (in near work). They are to be worn constantly (1) whenever we are attempting to cure a squint by their means ; (2) in all cases of high H. in children, whether with or without strabismus. They may be worn only for near work by most of the patients who come under care for the first time as young adults, in whom the H. is, as a rule, of moderate or low degree. Elderly persons require two pairs—one neutralizing the H. m. for distant vision—the other a stronger pair, neutralizing the presbyopia also (see p. 278).

*Treatment of hypermetropic (concomitant) squint.*

(1.) If the squint be only present during accommodation for near objects (periodic squint), it can be cured by the constant use of spectacles which correct the total H.

(2.) The same may be done in some cases where the squint, though constant, varies in degree, being greater during accommodation for near than for distant objects. It is best to atropize fully all such cases, and if then the squint disappears, or is much lessened, glasses will cure it. We shall, however, often be disappointed to find the squint as marked as ever, even with complete paralysis of accommodation, and operation is then, as a rule, advisable without delay.

(3.) If the squint be constant in amount and of long standing, operation is always necessary. As the squinting eye is often very defective (p. 265), binocular vision is by no means always obtained after operation, and the removal of the deformity is then often all that can be expected. Only one internal rectus should be divided at a sitting. At the end of a fortnight, if the squint still be considerable, but not otherwise, the operation is performed on the other eye.

## ASTIGMATISM.

In the preceding cases (M. and H.), each of the refracting surfaces of the eye (the front of the cornea and the two surfaces of the lens) has been regarded as a segment of a sphere. All the rays of a cone of light which issue from a circular spot and pass through such a system are (neglecting "spherical aberration") equally refracted, and meet one another at a single point—the *focus* of the lens.

For if such a cone of incident light be looked upon as composed of a number of different planes of rays situated radially around the axis of the cone, the rays situated in any plane (say the vertical) will, after passing through the

lens-system, meet behind it at its focus ; those forming any other plane (as the horizontal) will meet at the same point, and the same will be true of all the intermediate planes.

But if the curvature, and, therefore, the refractive power, of any of the surfaces (as, for instance, of the cornea) be greater in one meridian, say the vertical, than in the horizontal, the vertical-plane rays will meet at their focus, whilst the horizontal-plane rays at the same distance will not yet have met, and if received on a screen will form a horizontal line of light. If the intermediate meridians had regularly intermediate focal lengths they would form, at the same place, lines of intermediate lengths, and the image of the spot of light, if caught on a screen at this distance, would form a horizontal oval. To a retina receiving such an image the round point of light would appear drawn out horizontally. Such an eye is called astigmatic, because unable to see a point as such, all points appearing drawn out more or less into lines.

A little reflection will show that in the same case, at the focal point of the horizontal-plane rays, the rays of the vertical plane will already have met and crossed, and that the image at this point will form a vertical oval.

If the screen be placed midway between these two extreme points the image will be circular but blurred, because the vertical plane rays will have crossed, and begun to separate, while the horizontal ones will not yet have met, and both will be equally distant from the axis. The distance between the foci of two planes at right angles to one another (or the difference between their focal lengths) is called the *focal interval*, and represents the degree of astigmatism.

The astigmatism of the eye may be *regular* or *irregular*. In *regular astigmatism* the meridians of greatest and least refractive power, which are called the principal meridians, are always at right angles to each other; the intermediate meridians are of regularly intermediate focal lengths; and

every meridian is nearly a segment of a circle. Of the principal meridians the most refractive (the one with shortest focal length) is, as a rule, vertical or nearly so, and the least refractive, therefore, horizontal or nearly so. The cornea is the principal seat of this asymmetry, but the crystalline lens is also astigmatic, though to a much less degree, and its meridians of greatest and least curvature are usually so arranged as in some degree to neutralize those of the cornea, so that it partially corrects the corneal error.

Regular astigmatism is remedied by supplying a lens which equalizes the refraction in the two principal meridians. Such a lens must be a segment of a cylinder instead of, like an ordinary lens, a segment of a sphere. Rays traversing a cylindrical lens in the plane of the axis of the cylinder are not refracted, since the surfaces of the lens in this direction are parallel; but rays traversing it in all other places are refracted more or less, and most in the plane or meridian at a right angle with the axis.

*Irregular astigmatism* may be caused either by irregularities of the cornea, arising from ulceration or conical cornea (p. 94), or by various conditions of the crystalline lens, such as differences of refraction in its various sectors, tilting or lateral dislocation of the entire lens, so that its axis no longer corresponds, as it should do, with the centre of the cornea. Irregular astigmatism is seldom much benefited by glasses.

Returning to regular astigmatism, it will be seen that the optical condition of the eye will depend upon the position of the retina in respect to the focal interval. In the following diagram (Fig. 60) let the most refracting meridian be vertical and its focus be called *a*, the least refracting meridian horizontal and its focus, *b*. The astigmatism is necessarily represented as caused by altered *position of the retina* in different planes, instead of by altered *curvature of the cornea*.

in different planes; the diagram is, of course, only intended to aid the comprehension of the principle. (1) Let *a* fall on the retina (1, Fig. 60), and *b*, therefore, behind it. There is Em. in the vertical meridian, and therefore H. in the

Fig. 60.

horizontal meridian. This is simple hypermetropic astigmatism. (2) Let *b* fall on the retina (2, Fig. 60), and *a* in front of it. The horizontal meridian is, therefore, Em., and the vertical meridian M. Simple myopic astigmatism. (3) Let *a* and *b* both lie behind the retina (3, Fig. 60). There is H. in both meridians, but more in the horizontal than the vertical meridian. Compound hypermetropic astigmatism. (4) *a* and *b* are both in front of the retina (4, Fig. 60). There is M. in both meridians, but more in the vertical than the horizontal. Compound myopic astigmatism. (5) *a* is in front of the retina, and *b* behind it (5, Fig. 60). There is M. in the vertical and H. in the horizontal meridian. Mixed astigmatism.

The general symptoms of astigmatism are of the same order as those caused by the simpler defects of refraction, but attention to the patient's complaints or observation of the manner in which he uses his eyes will in the higher degrees often give the clue to its presence. Low degrees, especially of simple hypermetropic astigmatism, often give rise to no inconvenience till rather late in life. As. is most commonly met with in connection with H., because H. is so much commoner than M. But it is said to occur with

greater *relative* frequency in M., when for various reasons it may, if not of high degree, be readily overlooked unless specially sought for. The higher grades of As. cause much difficulty to the patient, since no objects can be seen clearly; and ordinary glasses, though of some use if the As. be compound, are useless if it be simple. As. is always to be suspected if, with the best attainable spherical glasses, distant vision is less improved than it ought to be (supposing, of course, that no other changes are present to account for the defect). No definite rule can be laid down as to the degree of defect which should raise the suspicion of As.; indeed, in the higher degrees of even simple M. and H., acuteness of vision is often below normal (pp. 255, and 231 (2.)).

Fig. 61.



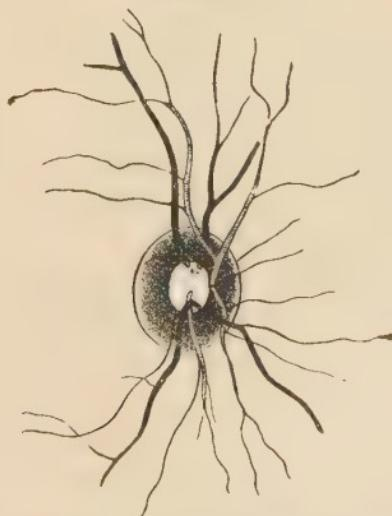

Erect image of disk in Astigmatism with meridian of greatest refraction nearly vertical (Wecker and Jaeger).

Astigmatism may be measured either by trial with glasses, or by ophthalmoscopic estimation (p. 50) of the refraction of the retinal vessels in the two chief meridians. The latter is the more difficult. A comparatively easy qualitative test is found in the apparent shape of the disk, which, instead of

being round, is more or less oval. In the erect image the long axis of the oval corresponds to the meridian of greatest refraction, and is, therefore, as a rule, nearly vertical (Fig. 61, and p. 271).

In the inverted image (Fig. 62) the direction of the oval is at right angle to the above, provided that the ocular lens (object glass) be nearer than its own focal length to the eye.

Fig. 62.



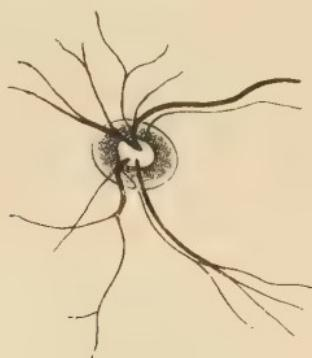

The same disk, seen by the indirect method (Wecker and Jaeger).

Astigmatism is suspected when, in the erect image, an undulating retinal vessel appears clear in some parts, and indistinct in others, an appearance which may be taken for retinitis if the examination be confined to the erect image. It may be imitated by looking at a wavy line through a cylindrical lens.

In the indirect examination the shape of the disk changes on withdrawing the lens from the patient's eye. It will be remembered that in M. the image increases as the lens is withdrawn (p. 254), and that in Em. its size remains the same. In a case of simple myopic astigmatism in the vertical meridian, therefore, that dimension of the disk which is seen through the vertical meridian will enlarge on distancing the lens; from having been oval horizontally, when the lens was close to the eye, it becomes first round

and then oval vertically on withdrawing the lens. In the other forms of astigmatism the same holds true; the image enlarges, either absolutely or relatively, in the direction of the most refracting meridian.

The subjective tests for As. are very numerous, but all depend on the fact, that if an astigmatic eye looks at a number of lines drawn in different directions, some will be seen more clearly than others. The form of this test is not a matter of great consequence, provided that the lines are clear, not too fine, and easily visible with about half the normal V. at from 10' to 20'. The forms resembling a clock face with bold Roman figures at the end of the radii are most convenient, and I prefer the pattern<sup>1</sup> recommended by Mr. Brudenell Carter to any other that I have used. On this face is a broad white "hand," painted with three parallel black lines, which can be turned round into the positions of best and worst vision.

The easiest case for estimation is one of simple H. As., in which the eye is atropized. Many cases of simple M. As. are quite as easy to test. In a given case let the eye be Em. in the vertical meridian, and H. in the horizontal. With the accommodation paralyzed, rays refracted by the vertical meridian will be accurately focussed on the retina, whilst the focus of those refracted by the horizontal meridian will be behind the retina (Fig. 60, 1), and will consequently form on the retina a blurred image. Now the rays which strike in the plane of the vertical meridian are those which come from the borders of horizontal lines; hence the patient under consideration will see the lines at a distance of 20' quite clearly when the hand is horizontal, except their ends, which will be blurred. The rays which strike in the plane of the horizontal meridian are those which proceed from the sides of vertical lines, and as this meridian is hyper-metropic

<sup>1</sup> Made by Carpenter and Westley.

the lines in the hand, when placed vertically, will be seen indistinctly, except their ends, which will be sharply defined. We now leave the "hand" vertical, and test the refraction for the lines in this position, *i. e.*, for the horizontal meridian, in the ordinary way (p. 267), and find, *e. g.*, that with + 16 they are seen most clearly, though not perfectly. On substituting for the spherical glass + 16 cylinder with its curvature horizontal (*i. e.*, its axis vertical) the lines of the hand and all the figures on the clock will be seen perfectly: the vertical lines and figures being seen through the horizontal meridian corrected by the cylinder lens; the horizontal figures through the vertical meridian, since the rays which pass through the cylinder in this direction are not refracted.

In a case of simple M. As. in the vertical meridian the lines of the hand will be dull or invisible when horizontal, whilst when vertical they will be clear. On trial a concave cylinder will be found, which, with its curvature vertical (axis horizontal), makes the lines of the hand quite clear when horizontal, and all the figures quite plain.

The cases of compound and mixed astigmatism are less easily detected and dealt with. It is generally best to test them first with spherical glasses for the distant types, and having found the glass which gives the best result, to test the astigmatism in the same way as in the simple cases just described, but with the addition of the chosen spherical lens.

We may use, instead of a cylindrical glass, a narrow slit in a round plate of metal, which can be placed in the direction of either of the chief meridians, and we then find the spherical glass with which in each meridian the patient sees best. One chief meridian may be ascertained by finding the position of the slit in which sight is best with the spherical glass chosen in the preliminary examination, and the other meridian by finding the glass which gives the best result with the slit at a right angle to the former direction.

Another method (that of Javal) consists in making the patient highly myopic for the time being, by means of a convex lens (unless he be myopic already), then accurately finding his far point for the least myopic meridian, and lastly, finding the concave cylinder which is needed to reduce the opposite meridian to the same refraction. A special apparatus is needed.

Whatever means be employed, the degree of astigmatism is expressed by the difference between the glasses chosen for the two opposite lines, or by the cylinder chosen as giving the best result for the lines or for the distant types; and when cylindrical glasses are ordered the whole of the astigmatism should be corrected.

Vision is, however, often defective in astigmatism and in the high degrees we are often obliged to be content with a very moderate improvement at the time of examination. This is to a great extent due to the retina never having received clear images, in fact to want of practice in accurate perception (p. 231); and the sight often improves markedly after proper glasses have been worn for some months. Very much also depends, in the trial, on the general intelligence of the patient; some persons are far more appreciative of slight changes in the power of the glass or in the direction of the axis of the cylinder than others, and this quite apart from the absolute acuteness of sight.

It is not usually necessary to correct astigmatism to less than  $\frac{1}{4}\delta$ ; but exceptions to this rule are not uncommon, some patients deriving marked relief and benefit from the correction of much lower grades.

*Unequal refraction in the two eyes (an-iso-metropia).* It is extremely common to find a difference between the two eyes, one being more hypermetropic, more myopic, or more astigmatic than its fellow, or one being normal, while the other is ametropic. When the difference is small and

acuteness of vision good in both (see p. 231), the refraction may with advantage be equalized by giving a different glass to each eye; but equalization is seldom possible if the difference is more than will be neutralized by a glass of 36" focal length. In higher degrees, however, especially of myopia, advantage is sometimes gained by partial equalization. When no attempt is made to harmonize the eyes the spectacles ordered should be those which suit the *less* ametropic eye.

#### PRESBYOPIA.

Presbyopia (Pr.) (old sight, often called "long sight") is the result of the gradual recession of *p* which takes place as life advances, and which causes curtailment of the range or amplitude of A. From the age of ten (or earlier) onwards, *p* is constantly receding from the eye. When it has reached 8" (when clear vision is no longer possible at a shorter distance than 8") presbyopia is said to have begun. The standard is arbitrary, 8" having been fixed by general agreement as the point beyond which *p* cannot be removed without some inconvenience, the point where age begins to tell on the practical efficiency of the eyes unless glasses are worn.

In the normal eye this point is reached soon after forty, and the rate of diminution is so uniform in most cases that the glasses required may often, if necessary, be determined merely from the patient's age.

Thus, at 45, the glass required to bring <i>p</i> . to 8"	is about $\frac{1}{3}\frac{1}{5}$	(1 D.)
" 50	"	$\frac{1}{18}$ (2 D.)
" 55	"	$\frac{1}{12}$ (3 D.)
" 60	"	$\frac{1}{9}$ (4 D.)
" 65	"	$\frac{1}{8}$ (4.5 D.)
" 70	"	$\frac{1}{6\frac{1}{4}}$ (5.5 D.)
" 75	"	$\frac{1}{6}$ (6 D.)
" 80	"	$\frac{1}{5}$ (7 D.)

But as allowance has to be made for any error of refraction (H. or M.), and as there are exceptions to the rule even for normal eyes, it is unsafe in practice to rely on age as anything more than a general guide.

The slow failure of accommodation causing Pr. depends upon senile changes in the lens, by which it becomes firm  $r$  and less elastic, and therefore less responsive to the action of the ciliary muscle. There can be little doubt, however, that failure of the ciliary muscle itself, or of its motor nerves, also forms an important factor in some cases, particularly when Pr. comes on comparatively early and very quickly (pp. 201 and 207).

As Pr. depends on a natural recession of the near point it occurs in all eyes whether their refraction be Em., M., or H. In M., however, Pr. sets in later than in a normal eye, because for the same amount of accommodation  $p$  is always nearer than in the normal eye. In H., on the contrary, Pr. is reached sooner than is normal because H. has to be neutralized before any A. is available for near vision, and therefore, for the same amount of A.,  $p$  is always further than in the normal eye. The only cases in which Pr. cannot occur are in M. of more than  $\frac{1}{8}$ . If a patient has M.  $\frac{1}{7}$ , his far point  $r$  is at 7", and though, with advancing years,  $p$  will recede to 7", it cannot go further, and the patient therefore never becomes presbyopic; the only change for him will be the loss of power to see clearly at less than 7"; he will be able to see clearly at 7", but neither nearer nor further.

*Treatment.*—Convex spectacles are given, with which the patient can read at 8". The lens required can be approximately found by measuring the distance of  $p$  when unaided by glasses, and finding the difference between this and the required  $p$  (8"); or, to put it in another way, by measuring the existing A., and taking the difference between it and the required A. Thus in a given case  $p$  unaided lies at 16"; the patient has  $\frac{1}{16}$  of A., or A. is equal to a convex lens

of 16" focal length. It requires to be  $\frac{1}{8}$ , or equal to a lens of 8" focal length. The lens needed will be  $\frac{1}{8} - \frac{1}{16} = \frac{1}{16}$ ; a lens of 16" focal length will bring  $p$  from 16" to 8".

In practice it is always proper to examine for H. or M., by taking the distant vision and trying the patient for Hm. (p. 267) and M. (p. 258). If Hm. be found, arm the patient with the glasses which neutralize it and make him Em., and then add to them the glasses required to bring  $p$  to 8".

In prescribing for Pr. we must often be content with rather less than full correction. For instance, if A. be almost entirely lost,  $p$  is practically removed to  $r$ , and the glass which will bring  $p$  to 8" will also bring  $r$  to the same, or nearly the same point, and the patient will be able to see clearly only just at 8". Now 8" is too near for convenient sustained vision, and such patients will prefer a glass which gives them  $p = 10"$ , 12", or 15", though in choosing it they sacrifice some degree of sharpness of sight. The difficulty experienced by these patients in reading with glasses which give  $p = 8"$  or 10", depends on the unaccustomed strain which is thereby thrown on the internal recti; and it may be removed or lessened by adding to the convex glasses prisms, the bases of which are toward the nose. Since rays passing through a prism are bent towards its base (p. 34), the rays from a point distant, say 8", after traversing two prisms with bases towards each other will be less divergent, and on entering the eyes will be referred to the point from which they would have come, had they originally held their present (altered) direction. To this point the eyes will be directed, and as it lies further off than 8", less convergence will be needed. The same result can be partly gained by putting ordinary convex spectacle lenses so near together that the patient looks through the outer part of the glass, which then acts as a prism with its base towards the nose.

## CHAPTER XX.

## STRABISMUS AND OCULAR PARALYSIS.

STRABISMUS exists whenever the two eyes are not (as they ought to be) directed towards the same object. The eye is "directed towards" an object when the image is formed on the most sensitive part of the retina (the yellow spot); the straight line joining the centre of this image with the centre of the object is the "visual line," a prolongation of the "visual axis" (compare p. 249). In health the action of the ocular muscles is such as to keep both visual lines always directed to the object under regard, and binocular but single vision is the result. Although each eye receives its own image, only one object is perceived by the sensorium, because the images are formed on parts of the retinæ which "correspond" or are "identical" in function, *i. e.*, which are so placed that they always receive identical and simultaneous stimuli.

But if, owing to faulty action of one or more of the muscles, one eye deviates and the visual lines cease to be directed towards the same object, the image will no longer be formed on the yellow spot in both eyes. In one of them it must fall on some other and non-identical part of the retina, and the result will be that two images of the same object will be seen. In Fig. 63 *y* is the yellow spot in each eye, and the visual line of the R. eye (the thick dotted line) deviates inwards; hence the image of the object, *ob.*, which is formed at *y* in the L. eye, will in the R. eye fall on a non-identical part to the inner side of *y*. *Ob.* will be seen in its true position by the L. eye. To the R. eye, however,

it will appear to be at *F. ob.*, because the part of the R. retina which now receives the image of *ob.* was accustomed, when the eye was normally directed, to receive images from objects in the position of *F. ob.*; and in consequence of this early habit *F. ob.* is the position to which every image formed on this part of the retina is referred. Since the

Fig. 63.

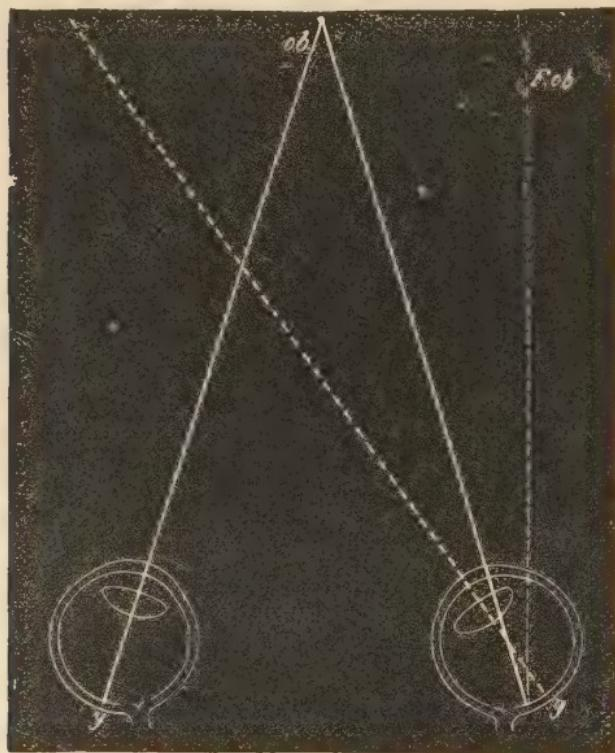

Shows the position of the double images in diplopia from convergent or crossed strabismus. The images are homonymous, or correspond in position to the eye.

image of *ob.* in the squinting eye is formed on an eccentric part of the retina more or less distant from the central and most perfect part (the y. s.), it will not appear so clear nor so bright as the image formed in the sound eye; it is called the "false" image, that formed in the sound eye being the "true" one. The greater the deviation of the visual line

(*i. e.*, the greater the squint), the wider apart will the two images appear and the less distinct will the "false" image be.

Fig. 64.



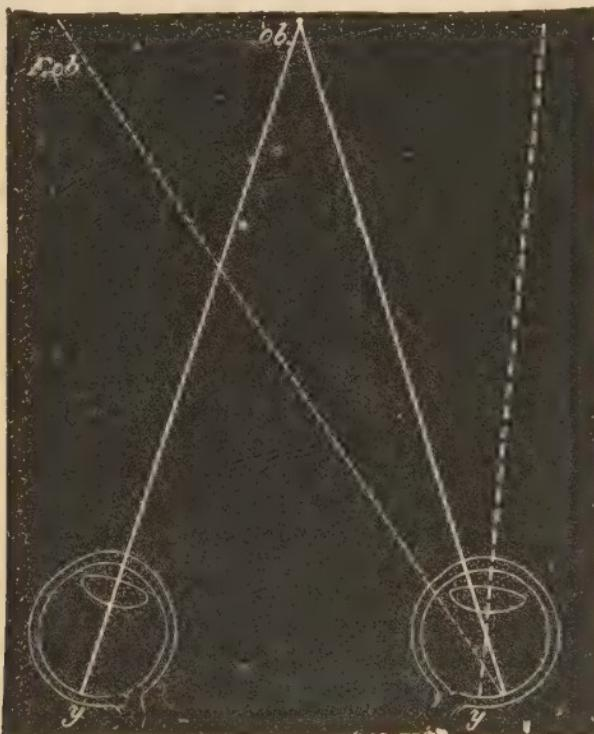

Position of double images in divergent strabismus. The images are crossed.

[The *y. s.* (*y*) of the right eye will receive an image of some different object lying in its visual line (shown by the thick dotted line); this image, if sufficiently marked to attract attention, will be seen, and will appear to lie upon the image of *ob.* seen by the sound (left) eye. Two equally clear objects will be seen superimposed; but, as a rule, only one of them is attended to, the perception of the other being habitually suppressed or neglected (p. 231), and the neglected image always belongs to the squinting eye.]

If the eye deviate towards its fellow convergent squint

(Fig. 63, where the R. eye deviates towards the L.), the object of attention will seem to the squinting eye to be in the opposite direction ; the image belonging to the R. eye being referred to the patient's R., and that belonging to the L. eye to his L. Hence in convergent or crossed strabismus the double images correspond in position to the eyes, or are *homonymous*. Similar reasoning will show that if the eye deviate from its fellow (as in Fig. 64, divergent squint), the position of the double images must be reversed, and the image belonging to the R. eye appear to be to the left of the other. Hence in divergent squint the double images are *crossed*.

Squinting is not always accompanied by double vision. (1.) If the deviation is extreme, the false image is formed on a very peripheral part of the retina, and is so dim as not to be noticed. (2.) As already mentioned, after a time the consciousness both of the "false image," and of the image formed on the y. s. of the squinting eye, is suppressed in order to avoid confusion. The result usually is that the eye, or rather its brain-centre, becomes permanently amblyopic, and in time almost blind. It must be stated, however, that this, the usually received, explanation of the amblyopia so often observed in eyes which have been squinting for a long time, has been assumed on the theory of congenital (rather than acquired) "correspondence" between the retinæ, and that it is doubted by some high authorities.

For the method of examining for strabismus and diplopia see pp. 19 and 20.

Strabismus may arise from any one of the following muscular conditions—(1) over-action ; (2) weakness following over-use ; (3) disuse in an eye whose sight is defective ; (4) stretching and weakening of the tendon after tenotomy ; (5) from paralysis of one or more muscles.

(1.) Over-action of the internal recti gives rise to the concomitant squint of hypermetropia (p. 265). Occasion-

ally convergent squint occurs in high degrees of myopia. In both forms the external recti retain full power and nearly full range of movement.

(2.) Strabismus from weakness following overuse (muscular asthenopia, pp. 252 and 191) always depends on weakening of the internal rectus, and is consequently divergent. It is commonest in M., but is also occasionally seen in H., and in a less marked degree, without any error of refraction. The eye can usually be moved into the inner canthus, even in extreme cases, by making the patient look sideways, though not by efforts at convergence; and it is thus but rarely that these cases simulate paralysis. "Advancement" of the weakened muscle and tenotomy of its antagonist are often useful.

(3.) Strabismus from disuse is also nearly always divergent, depending, as it does, on relaxation of the internal rectus. It occurs in cases where convergence is no longer of service, as when one eye is blind from opacity of the cornea or other cause, or where the refraction of the two eyes is very different (p. 231). Treatment is seldom useful, but tenotomy of the external rectus may be called for.

(4.) Stretching and weakening of the internal rectus after division of its tendon for convergent squint, may give rise to divergent squint simulating paralysis of the internal rectus. The caruncle in these cases is generally much retracted, and this, together with the history of a former operation, will prevent any mistake in diagnosis. The squint can always be lessened, and often quite removed, by an operation for "readjustment" or "advancement" of the defective muscle.

(5.) *Paralytic squint.*—The deviation is caused by the unopposed action of the sound muscles. When the palsied muscle tries to act the eye fails, in proportion to the weakness, to move in the required direction. In many cases there is only slight paresis, and the resulting deviation is

too little to be objectively noticeable ; but in such cases the diplopia is very troublesome, and it is for this symptom that the patient comes under care (p. 20). Further, in these slight cases the symptoms often vary in a marked degree, according to the effort made by the patient. In paralysis of the third nerve the several branches are often affected in different degrees, and the resulting strabismus and diplopia are then complex. When paralysis is of long standing secondary contraction of the opponent seems sometimes to occur, still further complicating the symptoms. Lastly, the sound yoke-fellow<sup>1</sup> of the paralyzed muscle sometimes acts too much in obedience to efforts made by the latter, and in this way the squint may, even when both eyes are uncovered, affect the *sound* instead of the paralyzed eye ; but such cases are rare (compare Secondary Squint, p. 19).

The commonest forms of paralytic squint are due to affection, separately, of the external rectus (sixth nerve), superior oblique (fourth nerve), or of one or all of the muscles supplied by the third nerve (internal, superior, and inferior recti, inferior oblique, levator palpebrae).

*Paralysis of the external rectus (sixth nerve)* causes a convergent squint from preponderance of the internal rectus, which, except in the slightest cases, is very noticeable. Movement straight outwards is impaired, and if the paralysis be complete the eye cannot be moved outwards beyond the middle line of the palpebral fissure. There is homonymous diplopia (p. 284) ; the two images, when in the horizontal plane, are upright and on the same level ; the distance between them increases as the object is moved towards the paralyzed side, but it diminishes, or the images even coalesce, in the opposite direction. Thus, in paralysis of the left

<sup>1</sup> Yoked or conjugate muscles are the muscles of opposite eyes which act together in producing lateral and vertical movements ; e. g., the internal rectus of one eye acts with the external rectus of the other in movement of the eyes to the R. or L.

external rectus (Fig. 65, the uppermost figure), the images separate more as the object is moved to the patient's left, but approach one another, and finally coalesce as it is moved over to his right. In slight cases the diplopia ceases during convergence for a near object, but reappears when gazing straight forwards at a distant object. In the upper part of the field the false image is also lower than the true one, and in the lower part of the field it is higher.

In *paralysis of the superior oblique (fourth nerve)* there is often no visible squint, or a slight convergent and upward deviation may be noticeable. But when the eyes are directed below the horizontal, very troublesome diplopia arises from the defective downward and outward movement, and loss of rotation of the vertical meridian inwards, to which the lesion gives rise. In downward movements, especially downwards and towards the paralyzed side, the eye remains a little higher than its fellow; in trying to look straight down (inferior rectus and superior oblique) the unopposed action of the inferior rectus carries the cornea somewhat inwards (convergent squint), and at the same time rotates the vertical axis outwards, whilst the cornea remains on a rather higher level than its fellow; in following an object from the horizontal middle line down-outwards it will be seen that the vertical meridian of the cornea does not, as it should, rotate inwards.

In many cases, however, the slight defects of movement caused by paralysis of the superior oblique are not clearly marked, and the diagnosis has to be based on the characters of the diplopia (compare p. 20). In all positions below the horizontal line the false image will be below the true one, and displaced towards the paralyzed side (*homonymous*); thus, if the R. muscle be at fault the false image will be below and to the patient's R. (Fig. 65, arrow-head figure); further, it will not be upright, but will lean towards the true image. The difference in height between the images is

greatest in movements towards the sound side; the lateral separation is greater the further the object is moved downwards; the leaning of the false image is greatest in movements towards the paralyzed side. When the patient looks on the floor, *i. e.*, projects the images on to a horizontal surface, the false image seems nearer to him than the true one.

Fig. 65.

Chart showing position of double images, as seen by the patient in paralysis of L. external rectus, and R. superior oblique.

The images are always near enough together to cause inconvenience, and as the diplopia is confined to, or is worst in, the lower half of the field, the half most used in daily life, paralysis of the superior oblique is very annoying, especially in going up or down stairs, in looking at the floor, counting money, and similar acts.

*Paralysis of the third nerve* when complete, causes ptosis, loss of inward, upward, and downward movements, loss of accommodation, and partial mydriasis. There is well-marked divergent strabismus from unopposed action of the external rectus. The slight downward and outward movement effected by the superior oblique remains. The diplopia is

crossed (p. 284). The mydriasis is never so great as that produced by atropine. But, in the majority of cases, paralysis of the third is incomplete, affecting some branches (and muscles) more than others, and the result is a less typical condition than the above. Complete isolated paralysis of a single third nerve muscle is very rare.

#### PECULIARITIES OF PARALYTIC STRABISMUS.

(1.) If the patient look at an object (say a pen handle held at the ordinary distance of distinct vision), and the sound eye be then covered by holding a card (or better, a piece of ground glass) before it, the paralyzed eye will make an attempt (more or less successful according to the degree of the palsy) to look at the object. The absolute movement effected will call for a greater effort than if the nerve were healthy, and as the eye muscles always work in pairs, the same effort will be transmitted to the companion muscle of the healthy eye, which will, in consequence, describe a larger absolute movement than the paralyzed eye, *i. e.* the secondary squint will be greater than the primary (p. 20). This test is sometimes of use in distinguishing which is the faulty eye, in cases where the squint is slight and the patient unable to distinguish between the false and true images (p. 21). (2.) Giddiness when the sound eye is closed. This symptom varies much in severity in different cases. It depends on the erroneous judgment of the position of objects, which is the result of the weakened muscle not being able to achieve a movement of the eye, corresponding in magnitude to the effort which it makes. It is absent when both eyes are open, and when the paralyzed eye is covered. Like the former test it sometimes helps us in doubtful cases to determine which is the faulty eye.

Paralysis of the ocular muscles is seldom symmetrical; in the rare cases where it is so, the disease is always intra-  
cra-

nial, and probably in most cases nuclear, though symmetrical disease of nerve trunks has been found in some cases. In certain cases of symmetrical paralysis of all the ocular muscles (ophthalmoplegia externa), which are believed to depend on nuclear disease, other cranial nerves (especially the optic and fifth) are also often involved, and spinal symptoms often present.

#### PARALYSIS OF THE INTERNAL MUSCLES OF THE EYEBALL.

The three internal muscles are supplied by two nerves; the ciliary muscle and sphincter of the pupil by the third nerve (short root of lenticular ganglion), the dilator of the pupil by the sympathetic, but whether from the lenticular ganglion or by branches independent of that structure is uncertain. The following paralytic states of these three muscles are to be distinguished.

A. *Iris affected alone*.—(1.) Paralysis of the dilator. The pupil in ordinary light is equal to or rather smaller than the other; in a bright light it contracts a little, but when shaded does not dilate beyond the size it had in full light, and hence, if the eyes be examined in a dull light, the paralyzed pupil will be much smaller than its fellow (paralytic myosis); accommodation is not affected. The condition is seen as a part of paralysis of the cervical sympathetic, and probably under other conditions; in a certain degree it is common, perhaps natural, in old age. (2.) Paralysis of the sphincter alone (paralytic mydriasis) causes moderate dilatation; the pupil remains of the same size in the brightest light, and accommodation is unaffected. It is very rare. (3.) Paralysis of both iridal muscles without affection of accommodation (iridoplegia). The pupil is of medium size and quite uninfluenced by variations of light. But in many, perhaps in all, cases it still acts in association with the ciliary muscle, becoming, as in health (p. 26), smaller when a near

object is looked at, and larger when the patient gazes into the distance, even though the distant object (*e. g.*, the sky) be much brighter than the near one.

b. *The ciliary muscle paralyzed alone (Cycloplegia).*—Accommodation is lost without any change in the activity of the pupil. The term is applied only to cases of nervous origin, not to presbyopia. The condition is very rare except after diphtheria, when paralysis (often only paresis) of accommodation, with little or no affection of iris, is common.

c. *Ciliary muscle and iris both affected.*—(1.) Mydriasis and cycloplegia; partial dilatation of the pupil (to about four or five mm.), with loss of accommodation. This is the common condition in complete paralysis of the third nerve, and in rare cases it is seen without failure of any other part of the nerve. (2.) Paralysis of all the three internal muscles ("ophthalmoplegia interna," Hutchinson); loss of accommodation with absolute immobility of the iris to light, the pupil being of about medium size.

*Causes of ocular paralysis.*—It is convenient to separate the external and mixed forms, from those in which only the internal muscles are involved, since the local causes are, as a rule, different in the two groups.

Paralysis of the third, fourth, or sixth nerve may be the result of tumors or other growths in the orbit, but in such cases, as a rule, the paralysis forms only one amongst other well-marked local symptoms. In the vast majority of uncomplicated ocular palsies there is nothing in the state either of the eye or the orbital parts, to guide us in determining whether the disease is seated in the orbit or within the cranium. Meningitis, morbid growths, and syphilitic periostitis at the base of the skull or involving the sphenoidal fissure, and aneurism of the internal carotid in the cavernous sinus, often cause ocular palsy, usually not confined to a single nerve. Syphilitic gumma of the nerve trunk is probably

the commonest cause of single paralysis; the intracranial portion of the nerves is known to be often the seat of such growths, but neural gummata probably occur also on the orbital part of the nerves where they are too small to cause proptosis or signs of inflammation. Fractures of the skull often lead to ocular paralysis by compression of a nerve, either by displacement of bone or by inflammatory exudation afterwards thrown out. Paralysis of the third nerve, coming on simultaneously with hemiplegia of the opposite side, may indicate a lesion in the crus cerebri on the side of the paralyzed third. In certain cases there are neither symptoms nor facts enabling us to locate the seat or prove the cause of the paralysis. The term "rheumatic" is often applied to these cases on the assumption that the palsy is peripheral and caused by cold, that it is, in fact, to be compared to peripheral paralysis of the facial nerve; no doubt some of them are in reality syphilitic cases. Paralysis, usually of short duration and affecting only one nerve, is not uncommon at an early stage of locomotor ataxy. Ophthalmoplegia externa is believed by Mr. Hutchinson to be indicative of disease of the nerve centres, and to be very frequently caused by syphilis.

In respect to the causation of the internal paralysis we have but little positive knowledge. Paralysis of the three internal muscles without any affection of the external muscles (*ophthalmoplegia interna*) is believed by Mr. Hutchinson to indicate disease of the lenticular ganglion. Mydriasis, with cycloplegia and no other paralysis, could be best accounted for by the supposition of disease of the short (third nerve) root of the lenticular ganglion. Iridoplegia without cycloplegia is difficult to explain; but it has been suggested that in these cases, where the iris is paralyzed to light but acts with accommodation, there is an interruption in the nerve circuit between the optic and third nerve-centres, the centres themselves and their peripheral branches being intact. This

hypothesis, however, does not appear to explain the cases, which are by no means rare, in which a paralysis at first limited to the iris and related only to light and shade, later on affects the ciliary muscle and the accommodation-action of the iris; nor for the fact that when such cases recover the action of the iris to light is the last to return.

*Treatment.*—In estimating the results of treatment it is well to remember, first, that some cases of ocular palsy recover spontaneously, and, next, that in many the defect is a paresis rather than paralysis, and that in such the symptoms often vary in severity from day to day or even whilst under observation at a single visit, according as the patient devotes more or less attention and effort to the test movements called for. The questions of syphilis and of injury to the head are always to be carefully inquired into, especially when only one nerve is paralyzed. When several nerves are involved, tumor, aneurism, or syphilis (either gummatous inflammation at the base, or nuclear disease) are to be suspected; in the last-named affection there is usually bilateral symmetry. Iodide of potassium and mercury are the only internal remedies likely to be beneficial, and unless syphilis be quite out of the question they should have a full trial; many cases recover quickly under moderate doses of iodide. Localized electrization of the paralyzed muscles is valuable in some cases.

*Nystagmus* (involuntary oscillating movements of the eyes) is generally associated with serious defect of sight, dating from very early life, such as opacity of cornea after ophthalmia neonatorum, congenital cataract, and choroido-retinitis. It is, however, also seen in cases of infantile amblyopia without apparent cause, and in albinos. Nystagmus is occasionally developed during adult life, in miners who work in cramped positions, looking upwards, and with a bad

light; and it forms a symptom in some cases of disseminated sclerosis.

In most cases both eyes are affected, but when the defect of sight is monocular, the nystagmus is sometimes unsymmetrical. The movements in nystagmus vary much in rapidity, amplitude, and direction in different cases, and even in the same case at different times; they are generally worse when the patient is frightened or nervous. In many cases the nystagmus becomes much less marked as life advances. No treatment is of any use.

---

## CHAPTER XXI.

### OPERATIONS.

#### A. OPERATIONS ON THE EYELIDS.

1. *Epilation* in ophthalmia tarsi.—Position: patient seated; surgeon standing behind. The forceps used should be broad-ended, with smooth or very finely roughened blades which meet accurately in their whole width. Stretch the lid tightly by a finger placed over each end. Pull out the lashes at first quickly in bundles, and finish by carefully picking out the separate ones that are left.

2. *Eversion of upper lid*.—Position as for 1, or the surgeon may stand in front. The patient looks down, a probe is laid along the lid above the upper edge of the cartilage, and the lashes, or the edge of the lid, seized by a finger and thumb of the other hand, and turned up over the probe, which is simultaneously pushed down. After a little practice the probe can be dispensed with, and the lid everted by

the forefinger and thumb of one hand alone, one serving to fix and depress the lid, the other to turn it upwards.

3. *Removal of meibomian cyst.*—Position as for 1. Instruments: a small scalpel or a Beer's knife, such as was formerly used for extraction of cataract (Fig. 88), and a curette, or equivalent instrument (Fig. 85). (1) Evert the lid; (2) make a free crucial incision into the tumor from the conjunctival surface; (3) remove the growth either by squeezing the lid between finger- and thumb-nail, or by freely stirring up the cavity with the curette. After treatment, cold bathing. The cavity fills with blood, and may thus for a few days be larger than before. These tumors have no distinct cyst-wall.

4. *Inspection of cornea* in purulent ophthalmia. Position: if the patient be a baby or child, the back of its head is to be held between the surgeon's knees, its body and legs being on the nurse's lap; if an adult, the same as for 1. If the lids cannot be easily separated enough by a finger of each hand to allow a view of the cornea, one or both fingers should be replaced by some form of elevator (a convenient pattern is shown in Fig. 66), by which the lid can be raised and

Fig. 66.



Desmarres' lid elevator.

held away from the globe. If this instrument be gently used we avoid all risk of causing perforation of the cornea should a deep ulcer be present, an accident which may happen in cases attended by much swelling or spasm of the lids if the fingers are used.

5. *Entropion.*—*Spasmodic entropion of the lower lids,* with relaxed skin, in old people. Position as for 1. Instru-

ments:—T forceps (Fig. 67), straight strabismus scissors (Fig. 73), toothed forceps. (1.) With the T forceps pinch up a fold of skin as close as possible to the edge of the lid and of width proportioned to the degree of inversion, and

Fig. 67.



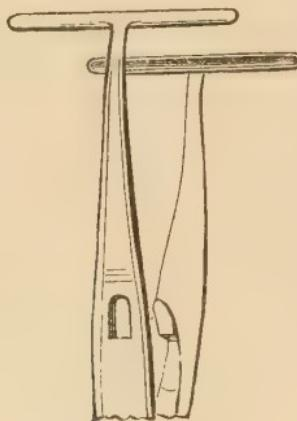

Entropion Forceps.

cut it off close to the forceps; (2) with the toothed forceps pinch up the orbicularis muscle now exposed, and cut out a small piece. Sutures need not be used.

6. *Organic entropion and trichiasis.*—(1.) When the whole row of lashes is turned inwards, and the inner surface of the lid much shortened by scarring, the radical extirpation of all the lashes is the quickest and most certain means of giving permanent relief, but it leaves, of course, an unsightly baldness. Position: recumbent; the surgeon stands behind the patient. Anæsthesia seldom necessary. Instruments: a horn or bone lid-spatula, or a lid clamp (Fig. 68 shows the clamp for the right eye), a small scalpel or Beer's knife, and forceps. Make an incision from end to end (leaving the punctum) between the hair-follicles and meibomian ducts, as if about to split the lid into two layers. Then make a second incision through the skin and tissues, about one-twelfth of an inch beyond the border of the lid in a plane

at right angles to the former incision. The strip of skin and cartilage included between these two cuts will now be almost free, except at its ends, which are to be united by a cross cut, and the strip dissected off. The strip removed should

Fig. 68.



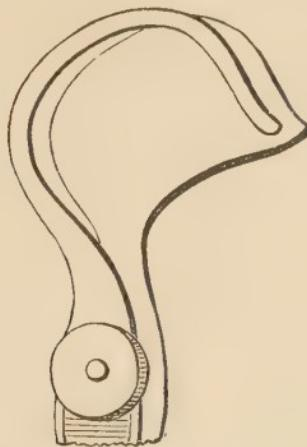

Snellen's lid clamp (for the R. upper lid).

include the hair-follicles in their whole depth. Lastly, examine the white edge of the cartilage, now exposed, for any hair-follicles accidentally left behind; they will appear as black dots, which are to be carefully removed, or they may produce fresh hairs.

In the same or slighter cases, the inversion of the border of the lid may be much lessened by division of the scar from the conjunctival surface (Burow's operation). The wound gapes, and the inverted border of the lid falls forwards and is kept in its natural place by the cornea. The only instrument needed is a scalpel and no anaesthetic is necessary. Position as for 1, or recumbent. The lid is kept well everted whilst the incision is being made, and the knife held *perpendicular* to the surface of the lid, and parallel to its border; the whole thickness of the cartilage is to be divided from end to end, the test being the appearance of a bluish hue seen

through the skin on replacing the lid. This operation gives complete relief for the time, but may need repetition in a few months.

Various operations are performed for transplantation of the displaced lashes forwards and upwards, so as to restore their natural direction. *Arlt's operation*.—The free border of the lid is split from end to end (leaving the punctum) as for extirpation of the lashes, but more deeply. A second straight incision is now made through the skin parallel to and about two lines from the border of the lid, down to, but not through, the cartilage; thirdly, a semilunar incision is made, joining the last at each end and including, therefore, a semicircular flap of skin, of greater or less width, according to the effect desired. This flap is now dissected off without injury to the orbicularis, and the edges of the wound are brought together with sutures. The anterior layer of the lid-border, which contains the lashes, is thus tilted forwards and drawn upwards.

If a greater effect is wanted, a wedge-shaped strip of the tarsal cartilage may be removed parallel with and about a line from the border of the top lid, by cutting through or separating the fibres of the orbicularis after the skin flap has been removed. A wedge-shaped groove is thus made in the tarsus, and more complete eversion of the border is gained (Soelberg Wells' combination of Arlt's and Streatfeild's operations).

A third operation, that of Streatfeild, consists in the removal of the wedge-shaped strip (with its superjacent skin and muscle) at a distance of about a line or two from the lid border, and without splitting the cartilage. No sutures are used.

7. *Ptosis* (chiefly the congenital form) may be treated by the removal of an oval of skin from the upper lid parallel to its length, the muscle not being touched. Sutures are to be

carefully inserted, and every effort made to get immediate union, so as to avoid a scar.

8. *Division of outer canthus* for spasm of the lids in children or to diminish pressure on the eye in severe purulent ophthalmia. Position as for inspection of cornea. The division is made down to the bony rim of the orbit by one bold stroke of a strong scissors, or with a bistoury or scalpel. There is free bleeding for a few minutes. The wound heals in a few days unless purposely kept open.

9. *Canthoplasty*.—An operation for lengthening the palpebral fissure at the outer canthus. The canthus is divided, as in 8, but with more care as to smoothness of incision, a bistoury and director being used. The contiguous ocular conjunctiva is then attached by sutures to the cut edges of the skin so as to prevent reunion, one suture being placed in the angle of the wound, one above, and one below.

## B. OPERATIONS ON THE LACHRYMAL APPARATUS.

1. *Lachrymal abscess* (suppuration in and around the lachrymal sac) is generally opened through the skin over the lower part of the sac where it points, the line of incision being down and out. Some prefer to open it from the canaliculus.

2. *Abscess or mucocele of the frontal sinus*.—Make a free incision into the swelling through the skin with a scalpel. Explore the cavity with the finger; then passing a finger up the corresponding nostril introduce a trocar, into the opening made by the scalpel, and with it perforate the floor of the cavity on to the finger in the nostril. Now pass a drainage tube or thick seton along the same course by means of a probe, bring it out at the nostril and tie the two ends together. It is to be worn for several weeks at least.

3. *Slitting up the lower canaliculus*.—This is done either by running a Beer's knife (Fig. 88) or a small scalpel along

a fine grooved director (Fig. 69) introduced into the whole length of the canaliculus ; or by a knife with a blunt or probe point, and blade narrow enough to enter the punctum. The best forms of these knives are Weber's knife with a probe end, Bowman's, shaped like a miniature dinner-knife, with nearly parallel borders and a rounded end (Fig. 70) and Liebreich's (Fig. 71). Position as for 1.

Fig. 69.



Fig. 70.



Bowman's canaliculus knife.

Fig. 71.



Liebreich's knife for canaliculus and nasal duct.

(1.) The lower lid is drawn tightly outwards and everted a little ; this is done by the thumb if a canaliculus knife is used, by the third or ring finger if the director is used, the thumb and index holding the director when in position. (2.) The director or canaliculus knife is passed *vertically* into the punctum, and then turned horizontally and passed on through the neck of the canaliculus till it reaches the bony (inner) wall of the lachrymal sac. (3.) If the director is used, the Beer's knife is now slid along it quite to the inner wall of the sac, thus making sure that the whole length of the canaliculus is divided. If Weber's or Bowman's knife be used, it is pushed on into the sac in the same way as the director, and then raised up from

heel towards point, and thus made to divide the canaliculus, care being taken that the neck is freely divided. Liebreich's knife cuts its own way, like Beer's cataract knife, without being raised. In cases of mucocelle it is best to divide the wall of the sac very freely. Some surgeons divide the upper canaliculus.

4. *Catheterism of the nasal duct.*—After dividing the canaliculus pass a No. 6 Bowman's lachrymal probe horizontally along its floor into the sac till it strike the inner bony wall. Then raise it to the vertical and push it down the duct (downwards and a little outwards and backwards) till the floor of the nose is reached. The probe is  $\frac{1}{2}\sigma$  inch in diameter, and is the largest of Bowman's set of six. Try smaller numbers if an impassable stricture be found. Larger probes, and of various patterns, are often used.

5. *A stricture of the duct* may be incised with any of the canaliculus knives, although Weber's and Bowman's are too slender to be used with safety. Liebreich's is intended to be so used, and a special knife for the purpose had previously been introduced by Stilling. The knife in any case is used as a probe, being pushed quite down the duct, then partly withdrawn and turned in other directions, and pushed down again. There is generally bleeding from the nose.

In all these procedures it is essential to be certain that the probe or knife rests against the bony (nasal) wall of the lachrymal sac before it is turned into the vertical direction. If the probe be stopped at the entrance of the canaliculus into the sac (as may easily happen if the canal be not thoroughly slit in its whole length), the lid will be pulled upon and puckered whenever the instrument is pushed towards the nose; but if the instrument has reached the sac, backward and forward movements will not usually cause puckering of the lid. If in the former case the instrument be turned up, and an attempt made to pass it down the duct, a false passage will be made.

The direction of the nasal ducts is such that if prolonged upwards they would converge and meet in the middle line three or more inches above the sac. If the upper end of the probe takes a direction different from this (*e. g.*, parallel to the middle line or diverging from it), a false passage is generally indicated. Slight variations in direction, however, are met with.

6. *Abscess of the lachrymal gland* or of the orbit is generally to be opened through the skin, though a conjunctival opening is sometimes satisfactory. The abscess generally points to the skin. All incisions should be parallel to the eyebrow. Drainage tube is usually needed.

The rarely needed operations for the removal of the lachrymal gland, and for the obliteration of the lachrymal sac for the cure of intractable mucocele, need not be described here.

### C. OPERATIONS FOR STRABISMUS.

*Tenotomy*.—The object is to divide the tendon subconjunctivally and close to its insertion into the sclerotic. The

Fig. 72.



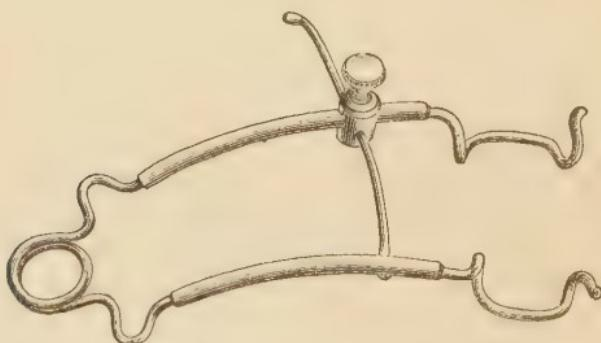

Stop spring speculum.

internal and external recti are the only tendons commonly divided, and the internal by far the more frequently. Anæsthesia is seldom necessary except for children. Position

recumbent.—The operator usually stands on the patient's right side for whichever eye is to be operated on, but some prefer to stand behind, and use curved scissors. Instruments:

Fig. 73.

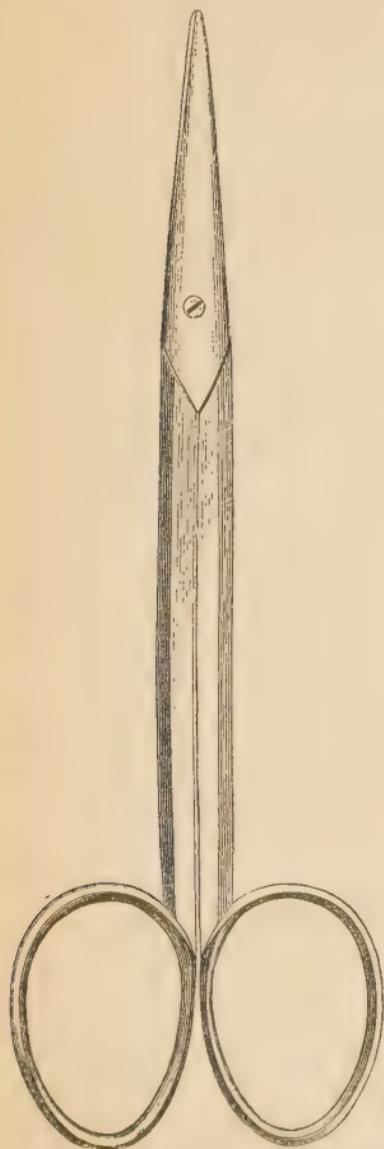

Fig. 74.

Fig. 75.



Fig. 73.—Strabismus Scissors.

Fig. 74.—Fixation forceps; the teeth shown in section at the end.

Fig. 75.—Strabismus hook (the bent part is drawn rather too thin).

Stop speculum (Fig. 72 shows a convenient and common pattern); scissors, most operators preferring them straight, and more or less blunted at the points (Fig. 73); toothed fixation forceps (Fig. 74); strabismus hook (Fig. 75). There are several patterns of hooks, differing in the length and sharpness of the curve, and in the form of the tip, some having it slightly bulbous, others flattened but not enlarged at the end. I prefer the hook to be flattened sideways.

*Operations.*—*Critchett's operation.*—Taking the fixation forceps in the left hand, pinch up a fold of conjunctiva over the lower border of the tendon at its insertion (say of the right internal rectus). With the scissors make a small opening in this fold close to the forceps end, the cut being made in the direction of the caruncle. The capsule of Tenon is now identified as a layer of fascia, which can be moved over the sclerotic, and pinched up separately; in this capsule an opening is to be made corresponding to the conjunctival wound. By taking deep hold with the forceps both conjunctiva and capsule may often be divided at one stroke, but with less certainty than in separate stages. There are great differences in the thickness, both of conjunctiva and Tenon's capsule, in different persons.

Now take the hook in the right hand (retaining the lip of the wound with the forceps in the left), and pass it, concavity downwards and point backwards, through the opening in the capsule as far as its elbow, keeping its end always flat against the sclerotic. Next turn the end of the hook upwards by sweeping it, still guided by the sclerotic, between the tendon and the globe until its end is seen projecting beneath the conjunctiva above the upper border of the tendon. On now attempting to draw the hook towards the cornea it will be stopped by the tendon. If Tenon's capsule have not been well opened the hook will not sweep round, nor can it be passed beneath the tendon.

Next lay down the forceps, transfer the hook to the left

hand, holding its handle parallel with the side of the nose, and tightening the tendon by traction forwards and outwards; pass the scissors, with the blades slightly opened, into the wound, and push them straight up between the hook and the eye. The tendon being included between the blades, is divided at two or three snips, with a crisp sound and feeling. When the whole breadth of the tendon is divided the hook slips forwards beneath the conjunctiva up to the edge of the cornea. It is always best to withdraw the hook partly or wholly, and by reintroducing it, to make sure that no small strands of the tendon have escaped division, for the operation does not succeed unless the division be quite complete.

No after-treatment is needed, but the patient is more comfortable if the eye be tied up for a few hours. If there be much conjunctival bleeding (as is common when no anaesthetic is used) a second small hole may be cut in the conjunctiva over the upper border of the tendon, to let the blood escape.

The effect of the tenotomy may, if necessary, be increased by tying the eye out; a stout suture is passed through the conjunctiva, embracing about a quarter of an inch, close to the outer border of the cornea, and the eye being drawn outwards, the two ends of the thread are firmly attached by strapping to the skin of the temple. It may be left in for three or four days when it will usually have cut out.

The difficulties for beginners are—(1) to be sure of opening Tenon's capsule; (2) to avoid pushing the tendon in front of the scissors, especially when only the upper part remains undivided.

Division of one internal rectus by this operation diminishes the squint by about two lines.

The tendon, in retracting, draws with it, to a varying extent, the neighboring parts of Tenon's capsule, and the superjacent conjunctiva. Two consequences follow:—1st.

The tendon, owing to these indirect but wide attachments, cannot retract fully, and hence the maximum effect of its division is not obtained. 2d. The caruncle is drawn back by the retreating tendon, and some deformity results; this, however, will be very slight if the operation wound be made small, and as near as possible to the cornea.

*Liebreich's operation.*—After making the conjunctival wound as above, the scissors are passed between the conjunctiva and Tenon's capsule, and by repeated horizontal snips are made to separate these membranes freely from one another over the tendon, as far as the caruncle. The capsule is then opened and the tendon divided as in the former operation. The conjunctival wound is closed by a suture. When well performed, this operation gives a greater effect with less retraction of the caruncle than Critchett's operation, but it is more tedious and painful than the latter. The eye may be tied out if we wish the maximum effect.

The immediate effect of the tenotomy of a rectus muscle is somewhat lessened after a few days by the reunion of the tendon with the sclerotic, but after a few weeks or months it is again increased by the stretching of this new tissue (final stage).

*Readjustment or Advancement* consists in bringing forwards to a new attachment the tendon of a rectus (generally the internal, occasionally the external), which has become attached too far back after a previous tenotomy or has become weakened in myopia. There are several different operations, but in all of them the tendon is held in its new position by sutures. The operation is tedious and painful, and the patient must always be under an anaesthetic. The instruments are the same as for tenotomy.

The following operation (Critchett's) is a convenient and efficient one. (1) Make a vertical opening in the conjunctiva in length equal to, or rather longer than, the width of the tendon, and about one-eighth of an inch from the corneal

border; make a short horizontal cut from each end of the incision towards the canthus, thus forming a short rectangular flap. (2) Divide the subconjunctival fascia at the lower border of the tendon, pass the hook under the tendon in the usual way and bring its point out at the upper edge of the wound. (3) Carry three fine sutures (on curved needles by means of a needle holder) through the conjunctiva and tendon, entering them about a quarter of an inch to the canthal side of the wound and bringing them out in the wound between hook and sclerotic. By this means the whole tendon is more certain to be included than if it be divided before the sutures are passed; the inclusion of the conjunctiva and fascia in the sutures gives a much better hold than if they be passed through the muscle alone. (4) The assistant takes the hook, and by it keeps the tendon on the stretch; the operator takes hold of both ends of the sutures in a bunch and drawing them tightly away from the globe carefully snips the tendon from the sclerotic without cutting the sutures; the hook which is thus freed is now withdrawn. (5) The sutures are now passed through the corneal flap of conjunctiva, care being taken to include as much tissue as possible for fear that the threads should cut too soon. On now tightening up the sutures, the tendon (and its overlying parts) are brought forwards, and an idea can be formed of the effect that will be gained. It is generally necessary at this stage to shorten the flap containing the tendon, care being taken, however, to leave a good hold for the sutures. (6) Pass a stout suture through the conjunctiva close to the opposite edge of the cornea; by fastening this suture with strapping to the bridge of the nose, the eye will be drawn inwards and all tension taken off from the stitches of the readjusted tendon. Many operators divide the external rectus at this stage, but it is by no means always necessary, and sometimes is followed by disfiguring prominence of the eyeball; enough effect can often

be obtained without it, whilst if necessary, it can be done afterwards. (7) While the assistant draws the eye straight inwards by the traction suture, the three wound sutures are tied, and, finally, the traction suture strapped to the nose and the eye lightly dressed with a wet bandage. In passing and tying the sutures, care is needed to ensure their all having an equal effect, so that the eye may be drawn straight inwards; the tendon may otherwise be implanted so as to draw the eye a little up or down as well as in, and an upward or downward squint and troublesome diplopia may result. The traction suture cuts out in three or four days; the tendon sutures should be left in a week. The pain and swelling, which for a few days are sometimes considerable, are best relieved by application of ice or a spirit lotion to the lids. The final result is not reached for several weeks.

#### D. EXCISION OF THE EYE.

Instruments as for squint, but the scissors should be curved on the flat. The operator may stand either behind or in front. (1.) Divide the ocular conjunctiva all round close to the cornea, but leave, at one side, enough to hold by with the forceps. (2.) Open Tenon's capsule and divide each rectus tendon and the neighboring fascia on the hook except the two obliques, which are seldom divided on the hook. (3.) Make the eye start forwards by pressing the speculum backwards, so as to get behind the equator. (4.) Pass the scissors backwards along the side of the globe till their opened blades can be felt to embrace the optic nerve (recognized by its toughness and thickness) and divide it by a single cut while steadyng the globe with a finger of the other hand. Finish by dividing the oblique muscles and remaining soft parts close to the globe. Apply pressure for a minute or two, and then tie up tightly with an elastic pad or small sponges overlaid by cotton-wool for six or eight hours.

There is scarcely ever serious bleeding. The artificial eye may be fitted in from two to three weeks.

After some weeks or months a button of granulation tissue sometimes grows from the scar at the bottom of the conjunctival sac, and should be snipped off.

The operation is more difficult when the eye is ruptured or shrunken, or the surrounding parts much inflamed and adherent. The order of division of the muscles is quite immaterial. The important points are to leave as much conjunctiva as possible, so as to form a deep bed for the glass eye, and by keeping the scissors close to the globe during the whole operation, to avoid unnecessary laceration of the tissues.

When, as in some cases of intraocular tumor, it is desired to remove another piece of the optic nerve, the nerve should be felt for with the finger, seized and drawn forward with the forceps, and cut off further back with the scissors.

*Abscission* is the removal of a staphylomatous cornea with the front part of the sclerotic, leaving the hinder part of the globe with the muscles attached, to serve as a movable stump for carrying the artificial eye.

Four or five semicircular needles carrying sutures are made to puncture and counter-puncture the sclerotic just in front of the attachments of the recti; the part of the globe in front of the needles is then cut off, the needles drawn through, and the sutures tied. The operation is admissible only in cases when the ciliary region is free from disease, the eye being lost by the results of corneal disease only. Such cases are not frequent, and the operation has, therefore, a very limited application; even in the most favorable cases the stump is not entirely free from the risk of setting up sympathetic inflammation. Modifications have been introduced in which the sutures are passed only through the conjunctiva or the muscles, and the risk is said then to be less than when they are passed through the sclerotic.

### E. OPERATIONS ON THE CORNEA.

*Removal of foreign bodies* from the cornea.—Position as for 1. Instruments: a steel or platinum spud (Fig. 76) or a broad needle with double cutting edge (Fig. 77). The eyelids are held open by the index and ring fingers, and the

Fig. 76.



Corneal spud.

Fig. 77.



Broad needle.

eyeball steadied by the intermediate finger placed against the temporal side of the globe. The chip of metal or stone is gently picked or tilted off by placing the edge of the spud beneath it, or, if firmly imbedded, a certain amount of scraping may be necessary. The first few touches, by which the epithelium is removed, cause more pain than the after picking or scraping. When barely imbedded in the epithelium, a touch with a little roll of blotting-paper is sometimes enough to detach the chip. When a fragment of iron has been present for more than a couple of days, its corneal bed is usually stained by rust, and a little plate or ring of brown corneal slough can often be picked off after the removal of the chip; but, as a rule, this minute slough will separate spontaneously.

When a splinter is deeply and firmly imbedded, especially if it have penetrated the cornea and be projecting into the anterior chamber, the operation is much more difficult, and is in fact no longer a “minor” one. Unless great care be taken the splinter in such a case may be pushed on into the chamber, and the iris or lens be wounded. This may sometimes be prevented by passing a broad needle through the cornea at another part and laying it against the inner aspect of the perforation, so as to form a guard or foil to the foreign

body, the latter being removed by spud or forceps from the front.

*After-treatment.*—The protection of the corneal surface from friction and irritation by keeping the eye tied up is generally sufficient; a drop or two of castor oil placed in the conjunctival sac lubricates the cornea and lessens the irritation. Atropine is to be used if iritis be threatened.

A foreign body on the iris should, if recent, always be removed. In old cases we may judge by the symptoms whether to operate or not. The piece of iris on which it lies must generally be excised.

*Paracentesis* of the anterior chamber.—Position as for 1 or recumbent; anaesthesia seldom necessary. Instruments: a paracentesis needle (Fig. 78) with a very small, short,

Fig. 78.



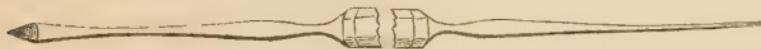

Paracentesis needle and probe mounted on same handle.

triangular blade bent at an obtuse angle (like a minute bent keratome), or a broad needle (Fig. 77).

The former is the safer, as the blade is too short to reach the iris or lens, even if the patient should jerk his head. One lip of the wound is depressed by a fine probe (Fig. 78), or similar instrument to allow the contents of the chamber to escape. In cases where the operation needs repetition every day or two the original wound can be reopened with the fine probe, but if several days elapse a fresh puncture is necessary. Speculum and fixation forceps should be used unless the patient has good self-control.

*Corneal section* for Hypopyon ulcer.—Position recumbent. Anaesthesia not usually needed. Instruments: a Graefe's or Beer's cataract knife (Figs. 83 and 88), speculum and fixation forceps. The incision is carried through the whole thickness of the cornea from one side of the ulcer to the

other, being both begun and finished in sound tissue; or it may be placed entirely in sound cornea leaving the ulcer untouched; the object being to make a free opening into the anterior chamber without prolapse of the iris. .

The knife is entered at an angle with the plane of the iris and with its edge straight forwards; when its point is seen or judged to have perforated the cornea, the handle is depressed until the back of the knife lies parallel with the iris, and the blade then pushed straight across the ulcer to the point chosen for counter puncture, or more often in practice is just pushed on till it cuts its way out. The aqueous ought not to escape until the point of the knife is engaged in its counter puncture, but an earlier escape cannot always be avoided. Notwithstanding the apparent risk to the iris and lens, accidents very seldom happen if the back of the knife is carefully kept parallel to them, or the point even directed a little forwards. Of course the incision is considerably shorter at its inner than at its outer surface. If it is desired to keep the wound open, its edges are to be separated by a probe every second or third day. The wound closes quickly at first, unless kept open, but after having been opened a few times, it sometimes remains patent for longer.

*Operations for conical cornea.*—The object is to produce a scar at the apex of the protrusion, which by its contraction shall reduce the curvature of the cornea, and so diminish the high degree of irregular myopic astigmatism to which the condition gives rise. Sight is often finally much improved, even though the scar remains nebulous, and an artificial pupil may be needed before the full advantage is gained.

There are two methods. Graefe's operation consists in first carefully shaving off the apex of the cone without entering the anterior chamber, and then applying solid mitigated nitrate of silver to the raw surface, the resulting ulceration being followed by some scarring. The application needs great care, and the after-treatment is troublesome, as there

is the risk that more inflammation than is wished for may set in.

In another operation the apex of the cone is cut off with a cataract knife, the anterior chamber being entered, and the wound either left to close or unite by sutures. There are several different modes of removing the little piece of cornea.

*After-treatment.*—Atropine and compressive bandage until the wound has closed ; antiphlogistic treatment should inflammatory symptoms arise.

All operations for conical cornea are difficult and somewhat uncertain in result, but in many cases very great improvement is gained provided the vision was very bad at the time of operation. An artificial pupil is often necessary after a sufficient interval, if the corneal opacity be too large.

#### F. OPERATIONS ON THE IRIS.

A portion of the iris is very often removed by operation (iridectomy), and with various objects. The principal of these are—(1) the direct improvement of sight by altering the position and size of the pupil (artificial pupil) ; (2) to influence the course of an active disease—glaucoma, iritis, ulcer of cornea with hypopyon ; (3) to remove the risks attending exclusion and occlusion of the pupil, by restoring communication between the anterior and posterior chambers ; (4) as a stage in the extraction of cataract.

*Artificial pupil.*—The object is to remove the portion of iris in the position best adapted to sight, thus in cases of leucoma the iridectomy is made opposite the clearest part of the cornea. When the state of the cornea allows it, the new pupil should be made down and inwards or straight downwards ; the next best place is outward or out-upward, and straight upwards is, of course, least useful, because the new pupil will be covered by the lid. The iridectomy should generally be small, and in many cases only the inner

(pupillary) part of the chosen portion is to be removed, the outer (ciliary) part being left so as to prevent the light from passing through the margin of the lens. After such an operation the pupil will be oval or pear-shaped, and widest towards the centre. The incision should lie in the corneal tissue, if only the pupillary part of the iris is to be removed ; but if only a narrow zone of cornea remains clear the incision must lie a little outside the sclero-corneal junction, lest its scar should interfere with the transparency of the remaining clear cornea. The little loop of iris should be cut off with a single snip.

*In glaucoma* the iridectomy is to be large (about one-fifth of the circumference); the iris must be removed quite up to its ciliary attachment, and the incision be made as far back in the sclerotic as possible. The sides of the coloboma (the gap in the iris) should be parallel, or even wider towards the incision than towards the natural pupil. The loop of iris, when drawn out, is usually cut first in one angle of the wound, then torn from its ciliary attachment by carefully drawing it over to the other angle of the wound, and its other end then cut, the points of the scissors being pushed just within the lips of the wound to ensure removal of the largest possible portion.

The difficulties in making an artificial pupil (for optical purposes) of the best shape, *i. e.*, broad towards the natural pupil and narrow towards the circumference, are much greater than would be at first supposed, and several devices have been invented for ensuring this result. In Mr. Critchett's *iridodesis* the loop of iris is withdrawn through a small opening, and included in a fine ligature placed over the incision. The little bit shrivels and soon drops off, and the result is a pear-shaped pupil, with its broad end towards the centre. The inclusion of iris in the track of the wound has sometimes set up severe irritation, and even destructive irido-cyclitis, and on this account the operation is now but

seldom performed. Another plan is to draw out a small loop of iris with a blunt silver or platinum hook, and to cut off only the pupillary portion. The objection to this method is its uncertainty; the hook may bring out too much or may tear or perforate the iris in the act of withdrawal; on the whole, however, it gives good results. Mr. Carter cuts out a V-shaped bit of iris by introducing a small pair of blunted-ended scissors (Wecker's iridotomy scissors) into the anterior chamber, opening the blades and cutting out just as much as intrudes between them when the aqueous escapes. This operation requires much nicety, but when well performed it gives an excellent artificial pupil. The same iridotomy scissors may be used for simply cutting a notch in the iris, one blade being introduced with great care between the iris and the lens, and the other in front of the iris; the notch made in the iris by closing the blades will gape enough for the purpose required. The principal use of *iridotomy*, however, is in cases where extraction of cataract has been followed by severe iritis with thick and dense false membrane; in such cases a free incision, through the membrane or the iris, or both, will gape widely enough to give a good pupil and good sight.

The operation of iridectomy.—Position recumbent; the operator usually stands behind. Anaesthesia is always strongly advisable, though in urgent cases iridectomy can be successfully performed by an adept without it. Instruments: stop speculum (Fig. 72), fixation forceps, bent keratome (Fig. 79), iris forceps (Fig. 81) bent at various angles, according to the position of the iridectomy, iris scissors with elbow bend (Fig. 80), of which some patterns have one or both blades probe pointed, a curette (Fig. 85) for replacing the cut ends of the iris and preventing their incarceration in the angles of the wound. The iridotomy scissors (really shears) are very convenient, especially for downward and inward operations, and for the left hand. A

bent or straight broad needle (Fig. 77) may be used instead of the keratome if the iridectomy is to be small.

The conjunctiva is held by the fixation forceps near the cornea at a point opposite to the place selected for puncture.

Fig. 79.

Fig. 80.

Fig. 81.



Fig. 79.—Iris forceps.

Fig. 80.—Iridectomy scissors.

Fig. 81.—Bent triangular keratome.

The keratome is to be entered slowly, and steadily pushed on across the anterior chamber till the wound is of the desired

size; the knife is then slowly withdrawn, and in its course it may be carefully rotated from side to side so as to make the length of the internal and external wounds equal; or this object may be more certainly gained by using a keratome whose sides become parallel at a certain distance from the point. Two points need attention in making the incision: as soon as the point of the knife is visible in the anterior chamber it must be tilted slightly forwards to avoid wounding the iris and lens, and care must be taken not to tilt it sideways, for by so doing the wound instead of lying parallel with the border of the cornea will lie more or less across it. The incision is made almost as much by pushing the eye against the knife by the fixation forceps, as by pushing the knife against the eye. The fixation forceps are now laid down, or if fixation be still necessary, they are given to an assistant, who is to gently draw the eye in the required direction for facilitating the next step; in so doing he must take care to draw away from the eye, not to push the ends of the forceps against the sclerotic. The iris forceps are now introduced closed into the wound and passed very nearly to the pupillary border of the iris, before being opened and made to grasp the piece to be excised. By seizing the pupillary part of the iris its inner circle is certain to be brought outside the wound, and removed when the forceps are now withdrawn; if the iris be seized in the middle of its breadth a button-hole may be cut out and the pupillary part left standing. Often the iris is carried into the wound by the gush of aqueous as the keratome is withdrawn, and it is then seized without passing the forceps so far into the chamber. The loop of iris having been cut off, either at a single snip, or by cutting first one end and then the other, as in glaucoma (p. 314), the tip of the curette is gently introduced into each angle of the wound to free the iris, should it be entangled; this little precaution is of importance in order to prevent occlusion of the iris in the track of the

wound. The speculum is now removed and both eyes bandaged with a pad of cotton-wool. We may use either a four-tailed bandage of knitted cotton, or two or three turns of a soft calico or flannel roller.

The anterior chamber is often refilled in twenty-four hours, excepting in cases of glaucoma, when the wound frequently leaks more or less for several days. It is better in all cases to keep the eye bandaged for a week, the wound being but weakly united, and likely to give way from a slight blow or other accident. In cases where the incision lies in the white tissue outside the cornea, some bleeding is apt to occur; when the eye is much congested, the hemorrhage is considerable, and the blood may run into the anterior chamber either during or after the excision of the iris; the blood can be drawn out by depressing the lip of the wound with the curette, but if the chamber again fills, no prolonged efforts need be made, since it will be absorbed without trouble in a few days. In diseased, especially glaucomatous, eyes secondary hemorrhage sometimes occurs from the iris several days after the operation, and the absorption of this blood is often slow. When the incision is made with a broad needle it is enlarged by a sawing motion sideways.

*Sclerotomy* is an operation for dividing the sclerotic near to the margin of the cornea. It is employed by some operators instead of iridectomy in glaucoma, or after a previous iridectomy has failed to stay the progress of this malady. It is performed subconjunctivally, a Graefe's cataract knife (Fig. 83) being entered about a twelfth of an inch (2 mm.) from the apparent margin of the cornea, passed in front of the iris and brought out at a corresponding point on the other side so as to include about one-third of the circumference; the knife is then made to cut its way through the sclerotic by slight to-and-fro movements, the bridge of conjunctiva not being divided, excepting at the puncture and counter-puncture, and the knife is then withdrawn. The

central third or less of the sclerotic flap is usually left undivided. A bluish line is the immediate result, and this often gapes considerably in the next few days. The iris is usually prolapsed more or less into the wound, sometimes so

Fig. 82.



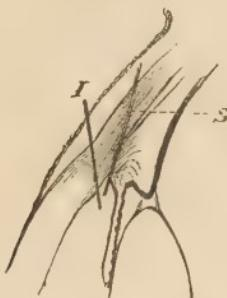

Diagrammatic section of ciliary region, showing path of wound in iridectomy for glaucoma (*I*) and in sclerotomy (*S*.)

much as to make its removal necessary, when the operation becomes a very peripheral iridectomy. A moderate degree of bulging and separation of the lips of the wound takes place for a week or two, when the scar flattens down, and finally a mere bluish line is left. Sclerotomy is difficult to perform well; if the incision be too long and too far back there is danger of hemorrhage into the vitreous, and even of puckering and inflammation of the scar and sympathetic ophthalmitis of the other eye; in other cases it may be too short or too far forward, when it is merely equivalent to a partial incision for iridectomy or perhaps even to a paracentesis. In Fig. 82, *I* shows the line of incision in iridectomy for glaucoma, and *S* the line in sclerotomy.

#### G. OPERATIONS FOR CATARACT.

*Extraction of cataract* has been systematically practised for about a hundred years. The operation has passed through many important changes, and many different pro-

Fig. 85.



Cystotome (upper end), and currette (lower end).

cedures are still in use. There is also much diversity of practice in regard to anaesthesia, but a large number of the most experienced operators frequently dispense with it. All the operations are difficult to perform well, and much practice is needed to ensure the best prospect of success. Further, the sources

Fig. 83.



Graefe's cataract knife.

of possible failure are numerous, and, since, in avoiding one we are very apt to fall into another, it is scarcely likely that any one precise method of operating will ever become universal. At the present time the majority

Fig. 84.



Cataract spoon.

of surgeons adhere with more or less closeness to the operation known as the "modified linear" method of von Graefe.

All operations for extraction agree in the following points: (1.) An incision is made in the cornea or at the junction of cornea and sclerotic, or even slightly in the sclerotic, just large enough to give passage to the crystalline lens without its being broken or altered in shape (*see Suction Extraction, p. 327*). The knife now almost universally employed is the very narrow, thin, straight

knife of von Graefe (Fig. 83). (2.) The capsule is freely opened with a small, sharp-pointed instrument (cystotome or pricker, Fig. 85), the natural elasticity and brittleness of this membrane causing the rent to gape and spread. (3.) Removal of the lens through the rent in the capsule (the latter structure remaining behind), either by pressure and manipulation outside the eye, or by the introduction of a traction instrument (scoop or spoon, Fig. 84) passed behind the lens. Most operators have abandoned the habitual use of the scoop, reserving it for certain emergencies and special cases. (4.) Iridectomy is very often performed as the second stage, not with the primary object of facilitating the exit of the lens, but to lessen the after-risks of iritis; since it has been found that, where no iridectomy is done, the portion of iris traversed by the lens is often so bruised or stretched as to become the starting-point of severe traumatic iritis. The iridectomy should be small.

The following are the most important types of operation at present practised: (a.) Graefe's "*modified linear*"<sup>1</sup> or "*peripheral linear*" extraction. The incision is slightly beyond the sclero-corneal junction, or partly in the junction and partly beyond it (Fig. 86, 2), and consequently involves the conjunctiva, of which a small flap is made. The incision forms a small arc of a circle much larger than the cornea, and its plane makes a large angle with that of the iris (2, Fig. 87). Iridectomy is performed as the second stage. The incision is made with the long narrow knife of Graefe (Fig. 83), which is so narrow and thin that the direction of its surface can be easily changed during the

<sup>1</sup> In the "*linear operation*," from which the above modification has been developed, a much shorter incision is made with a triangular keratome (Fig. 79) a little within the margin of the cornea, and iridectomy is not properly a part of the operation, though it is often advisable. It is applicable only to comparatively soft cataracts, and is now seldom performed.

progress of the incision. The iridectomy is occasionally made several weeks before the extraction ("preliminary iridectomy"), the parts being allowed to become perfectly quiet in the interval.

A variety of this operation consists in placing the incision rather further down, and at the same time giving it a somewhat sharper curve, so that it forms an arc of a smaller circle than before, but is still not concentric with the cornea (Fig. 86, 3, upper section). The puncture is directed somewhat downwards (as at the right-hand end of the figure), and its plane, which at the puncture and counter-puncture is almost parallel with the iris, alters to nearly a right angle at the summit of the flap. The track of the wound, if shaded, would appear like the upper section of 3, Fig. 86. Other operators, again, make the whole incision exactly at the sclero-corneal junction—a modification of the old flap operation known as the short flap; an iridectomy is usually made.

The disadvantages of the peripheral linear operation are, the frequency of bleeding from the conjunctiva into the anterior chamber, the parts being thus obscured; a greater risk of loss of vitreous, owing to the peripheral position of the wound, and sometimes a difficulty in making the lens present well; a certain risk that the operated eye will set up sympathetic inflammation in its fellow, because a considerable part of the wound lies in the sclerotic, or, short of this, that the operated eye will for long remain irritable from prolapse of the angles of the iris into the corners of the wound and formation of a cystoid scar; lastly, there is a tendency to make the wound rather too short in order to avoid some of these risks, and thus difficulties are introduced in the clean removal of the lens.

(b.) The incision, made with Graefe's knife, has nearly the same curve as in the peripheral linear, but the greater part of the incision lies considerably within the margin of

the cornea (*corneal section*) (3, Fig. 86, lower section); and iridectomy is usually dispensed with. Eserine is sometimes dropped in just before the operation, in order by keeping the pupil contracted for a short time afterwards, to draw

Fig. 86.



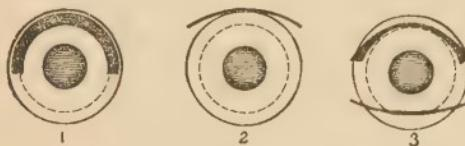

Paths of incisions for extraction of cataract. 1, Old flap; 2, peripheral linear; 3 (upper fig.), a variety of the peripheral linear; (lower fig.) corneal section. The wound appears as a narrow slit (2) or a broad track (1), when seen from the front, according to the inclination of its plane. Compare Fig. 87. The dotted circle shows the outline of the lens.

the edge of the iris away from the wound, and so prevent prolapse. In Liebreich's operation the section is made downwards, and its plane forms an angle of about  $45^\circ$  with that of the iris (3, Fig. 87). In Lebrun's corneal operation

Fig. 87.



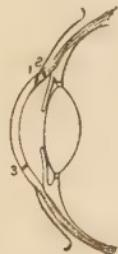

The same sections seen in profile, showing the plane of the incision in 1, 2, and the lower section of 3.

the section is upwards, but is otherwise almost identical with Liebreich's; the plane of the incision, however, varies from about  $20^\circ$  or  $30^\circ$  with the iris at puncture and counter-puncture to a right angle at the centre of the wound. The upper section of 3, Fig. 86, if placed further down in the

cornea would nearly represent Lebrun's incision. It remains to be seen whether these corneal operations without iridectomy, which have been adopted by some operators of great experience, are comparatively easy to perform, and usually do not require anaesthesia, will, in the hands of most surgeons, give so high a percentage of useful eyes as Graefe's peripheral linear operation and the short flap operation.

(c.) *Flap extraction*.—The incision is slightly within the visible margin of the cornea, concentric with it, and equal to at least half its circumference (1, Fig. 86), thus forming a large arc of a small circle; and the plane of the incision is parallel with that of the iris (1, Fig. 87). No iridectomy is made. The incision is made with the triangular knife of Beer (Fig. 88), in which the blade near its heel is some-

Fig. 88.



Beer's cataract knife.

what wider than the height of the flap, and the section completed by simply pushing the knife across the anterior chamber flat with the iris, its back corresponding to the base of the intended flap. The inner length of the wound is less than the outer by the thickness of the obliquely cut cornea at each end (1, Fig. 86).

The after-treatment in flap extraction is troublesome. When everything does well the result is almost perfect, the pupil retaining its natural size, shape, and mobility. The operation is usually done without anaesthetic, and neither speculum nor fixation forceps is needed. The great height of the flap in proportion to its width renders it very liable to gape or even to fall forwards, and this, together with the great extent of the wound in corneal tissue, causes so much

interference with nutrition that in a large proportion of cases the cornea sloughs or passes into rapid suppurative inflammation. The iris often prolapses and becomes adherent to the wound, and, even apart from this, severe iritis is a common occurrence. For these reasons the old flap extraction has been almost abandoned in favor of the peripheral linear, corneal section, and short flap operations, which, though giving perhaps a smaller percentage of results that can be called "perfect," yield a much larger average of useful eyes.

Historically, the flap operation was the earliest; then came the linear operation; thirdly, the modified or peripheral linear operation with iridectomy; and lastly, the modern corneal operations and short flap, the aim of which is to gain the substantial advantages both of the old flap, and the modified linear methods, without the great risks of the former or the imperfections of the latter.

Some other operations in less general use may be named, *e. g.*, Weber's operation, in which the section is made with a very broad keratome of peculiar pattern; Pagenstecher's, in which the lens is removed in its capsule; and Macnamara's, which combines this peculiarity of Pagenstecher's procedure with an incision by a broad keratome and without iridectomy.

*After-treatment of extraction by the modified linear, short flap, and corneal operations.*—The patient is best in bed for a week. The dressing after the operation consists of a piece of soft linen overlaid by a pad of cotton-wool, and kept in place by a four-tailed bandage of knitted cotton; or the operated eye may be closed by a roller of flannel or soft calico carried once and a half round the head, over the occiput, under the ear and up over the eye. Both eyes are to be bandaged. The room should be kept nearly dark for at least a week, all dressings and examinations being made by the light of a candle. The dressings are removed and the lids gently cleansed with warm water twice a day, their edges being just

separated by gently drawing down the lower lid, so as to allow any retained tears to escape; this cleansing is very grateful to the patient. Some surgeons open the lids and look at the eye the day after the operation; others prefer to leave them closed for several days unless there are signs that the case is doing badly (p. 152). It is a good practice to use one drop of atropine daily after the third day, to prevent adhesions should iritis set in. During the first few hours there will be some soreness and smarting, and at the first dressing a little blood-stained fluid, but after this there should be no material pain nor discomfort, and nothing more than a little mucous discharge, such as old people often have. When first examined (from two to seven days after operation) the eye is always rather congested from having been tied up; but there should be no chemosis, the wound should be united so as to retain the aqueous, and its edges clear. The pupil is expected to be black unless it is known that portions of lens matter have been left behind. If all is well the bandage *may* be left off during the daytime at the end of the week, a shade being substituted; but it is far safer for the eye to remain tied up for ten days or a fortnight, unless the bandage is very badly borne. The bandage should at first be reapplied at night to prevent accidents from movements during sleep. At the end of a fortnight, if the weather be fine, the patient may begin to go out, with the eyes carefully protected from the light and wind, and he may be out of the surgeon's hands in from three to four weeks.

*After-operations.*—When iritis occurs (p. 153) the pupil becomes more or less occluded by false membrane, which by contracting draws the iris towards the scar, so that the pupil is at once blocked and displaced. In slight cases it is only necessary to tear across the membrane and capsule in the pupil with a fine needle, and to treat the case for a few days as after needle operations for soft cataract. But if the membrane is dense and tough and the iris drawn towards the

scar, an artificial pupil must be made, either by iridectomy or by simply cutting the iris and membrane with special scissors, and allowing the tightened tissues to relax (iridotomy). The latter gives excellent results.

*Solution and suction operations.*—Removal of the lens by *needle operations*.—(1) The pupil is fully dilated by atropine; (2) an anaesthetic is given unless the patient is old enough to control himself well; for the slightest movement is attended by risk; (3) the lids are open by the fingers, or a stop speculum, and fixation forceps used; (4) a fine cataract needle (Fig. 89) is directed to a point a little within the border of

Fig. 89.



Cataract needle.

the cornea (usually the outer border), and when close to its surface is plunged quickly and rather obliquely through the cornea into the anterior chamber, and its point carried to the centre of the pupil; (5) the point of the needle is dipped back through the lens capsule into the superficial layers of the lens at the centre of the pupil, and a few gentle movements made so as to break up the middle of the front of the lens; (6) the needle is steadily withdrawn. Special care is to be taken not to wound nor even touch the iris, either on entering or withdrawing the needle, and not to stir up the lens too freely.

*After-treatment.*—The pupil to be kept widely dilated with atropine (4 grains of the sulphate to one ounce of distilled water); a drop should be applied after the operation, and at least three times a day afterwards, or much oftener if there be threatening of iritis. The eye is to be lightly bandaged and the patient to remain in bed in a darkened room for a few days. A little ciliary congestion for two or

three days need cause no uneasiness, but the occurrence of pain and increase of congestion, with alteration in the color of the iris (commencing iritis), are indications for the application of leeches near the eye, the more frequent use of atropine, and the vigorous use of either ice or an evaporating lotion to the closed eyelids. Probably iritis would occur much less often than it does if ice were used from the beginning in all cases.<sup>1</sup>

If the cataract were complete, no marked change will be seen for some weeks; if partial (*e. g.*, lamellar), the neighborhood of the needle wound will become opaque in two or three days. In from six to eight weeks the lens will have become notably smaller (flattened or hollowed on the front surface). If the eye be perfectly quiet, but not unless, the operation may now be repeated in exactly the same way, and with the same after-treatment and precautions, but the needle may be used more freely. The bulk of the lens will generally disappear after the second operation, but the needle often needs to be used a third or fourth time for the disintegration of small residual pieces, or in order to tear the capsule if it has not retracted enough to leave a clear central pupil. A small whitish dot often remains in the cornea at the seat of the needle puncture.

*Removal of the lens by suction.*—This operation is applicable to soft cataracts, but unless very skilfully performed, is attended by serious danger. The eye is thoroughly atropized, and an oblique opening made in the cornea with a broad, cutting needle (Fig. 77), between its centre and margin, and the lens capsule freely lacerated. The needle being withdrawn, the nose of the syringe is passed through the wound and gently dipped into the lacerated lens substance.

<sup>1</sup> I have to thank Mr. Gunn, the able house surgeon of the Moorfields Hospital, for this suggestion, which has, I believe, been carried out by him for some time past with the best results.

Very gentle suction is now used, and the semi-fluid lens-matter drawn gradually into the syringe. The instrument is not to be passed behind the iris in search of fragments. When the operation is successful, the whole lens is removed at one sitting. The after-treatment is the same as for needle operations. Two forms of syringe are in use; in the one originally introduced by Mr. Teale, the suction is made by the mouth applied to a piece of flexible India-rubber tubing; in the other, by Mr. Bowman, the suction is obtained by a sliding piston worked by the thumb moving along the length of the syringe. It is often better, and in lamellar cataract necessary, to break up the lens freely with a fine needle a few days before using the syringe, and thus allow it to be thoroughly macerated and softened in the aqueous. When this course is taken the patient must be carefully watched, and kept in a darkened room, and atropine be used freely between the needle operation and the suction; and the surgeon must be prepared to interfere before the day appointed for the suction should inflammatory symptoms be set up by the rapid swelling of the lens.



## PART III.

### DISEASES OF THE EYE IN RELATION TO GENERAL DISEASES.

---

#### CHAPTER XXII.

IN stating very shortly the most important facts bearing on the connection between diseases of the eye and of other parts of the body, it is convenient to distinguish the following groups of cases :—(A) in which the eye changes occur as part of a general disease ; (B) in which the ocular disease is symptomatic of some local malady at a distance ; (C) cases where the eye shares in a local process, affecting the neighboring parts.

(For the clinical details of the various eye diseases referred to in this chapter, *see Part II.*)

##### **A.** General diseases, in which the eye is liable to suffer.

*Syphilis* is, directly or indirectly, the cause of a large proportion of the more serious diseases of the eye.

*Acquired syphilis*.—Primary stage. Hard chancre are occasionally seen on the eyelid. I have once seen one far back on the conjunctiva.

Secondary stage (sore throat, shedding of hair, eruption, and condylomata).—*Iritis* is common between two and eight or nine months, and does not occur later than about eighteen months after the contagion ; in a large proportion (more than half the cases) both eyes suffer ; there is a marked tendency

to exudation of lymph (plastic iritis) shown by keratitis punctata, haze of cornea, and less commonly by lymph-nodules on the iris. In some cases there are symptoms of severe cyclitis with but little iritis ; but the cyclitis of acquired syphilis does not give rise to ciliary staphyloma. Syphilitic iritis, though sometimes protracted, rarely relapses after complete subsidence. *Choroiditis* and *retinitis* generally set in rather later, from six months to about two years after the chancre. The two conditions are most often seen together, but either choroiditis or retinitis may occur singly ; and in either event the vitreous generally becomes inflamed. These conditions are essentially chronic, the retinitis being often, and the choroiditis sometimes, liable to repeated exacerbations or recurrences ; whilst in some cases the secondary atrophic changes progress slowly for years, almost to blindness, often with pigmentation of the retina. Syphilitic choroiditis and retinitis usually affect both eyes, but often in an unequal degree.<sup>1</sup> In a few cases detachment of the retina and secondary cataract occur in secondary syphilis. *Keratitis*, indistinguishable from that of inherited syphilis is amongst the rarest events in the acquired disease, and when seen always forms part of the secondary stage.

Tertiary stage.—Ulceration of the skin and conjunctiva of the lids, gummatous infiltration of the lids, and nodes in the orbit (whether cellular or periosteal) occur but rarely. *Oculo-motor paralysis* is one of the commonest ocular results of syphilis. It may depend upon gumma (syphilitic neuroma) of the affected nerve in the orbit or in the skull, or on gummatous inflammation of the dura mater at the base of the skull, matting the nerves together, or on disease of nerve

<sup>1</sup> Choroiditis sometimes occurs at a later stage, in only one eye, and without retinitis, when it deserves to be classed as a tertiary symptom. But these cases are, I believe, much less common than the symmetrical choroiditis (or chorido-retinitis) of secondary syphilis.

centres, causing ophthalmoplegia externa. The gummatous nerve lesions seldom occur very late in tertiary syphilis.

*Diseases of the optic nerve in relation to syphilis.*—The retinitis of the secondary stage affects the disks, and when atrophy of the retina and choroid occur the disk becomes wasted in proportion; in rare cases the retinitis of secondary syphilis is replaced by well-marked papillitis of local origin. Such cases must not be confused with others, equally rare, in which double papillitis, passing into atrophy, occurs with all the symptoms of severe meningitis in secondary syphilis. Tertiary syphilitic disease, anywhere within the cranium, commonly causes papillitis, in the same way as do other coarse intra-cranial lesions; but gummatous inflammation of the trunk of the optic nerve, or of the chiasma, may also be the cause of descending neuritis. Primary progressive atrophy of the disks occurs in association with syphilitic locomotor ataxy and ophthalmoplegia externa; probably in a few instances it occurs alone, or for a time precedes the other changes, as is known to be the case in the ataxic diseases not caused by syphilis.

*Inherited syphilis.*—Secondary and tertiary stages.—*Iritis* corresponding to that in the acquired disease is seen in a small number of cases, and occurs between two and about fifteen months of age. It often gives rise to much exudation, leading to occlusion of the pupil, and is frequently accompanied by deeper changes. It is very often symmetrical, and is much commoner in girls than boys. *Choroiditis* and *retinitis*, of precisely the same forms as in acquired syphilis, occur at the corresponding period of the disease, *i.e.*, between six months and about three years of age; and they show as much (some observers think more) tendency to the degenerative and atrophic results already described. *Keratitis* is the commonest eye disease caused by inherited syphilis. It seldom comes on before the tertiary period, the great majority of its subjects being between seven and fifteen

years old, but it is sometimes seen as early as two or three years,<sup>1</sup> and may be deferred till about twenty-five. The disease always lasts for months, is frequently complicated with iritis and cyclitis, and, though tending to recovery, shows a considerable liability to relapse. It almost always attacks both eyes, though sometimes at an interval of many months. When occurring unusually early its course is generally short and mild. The *oculo-motor palsies* occur but rarely in inherited syphilis; a case in a young child has been recorded, with post-mortem examination, by Dr. Barlow.

*Smallpox* causes inflammation and ulceration of the cornea, leading, in the worst cases, to total destruction, but in a large number to nothing worse than a chronic vascular ulcer. The corneal disease comes on some days after the eruption (tenth to fourteenth day after its commencement), and after the onset of the secondary fever. Iritis, uncomplicated and showing nothing characteristic of its cause, sometimes occurs some weeks after an attack of smallpox. Only in very rare cases do variolous pustules form on the eye, and even then they are always on the conjunctiva, not on the cornea.

*Scarlet fever, typhus*, and some other exanthemata may be followed by rapid and complete loss of sight, lasting a day or two, showing no ophthalmoscopic changes, and ending in recovery. Such attacks are believed to be uræmic, or at any rate dependent on some toxic condition of the blood. A peculiarity of these cases is the preservation of the action of the pupils to light. Scarlet fever is sometimes accompanied or followed by diphtheritic ophthalmia.

*Diphtheria*.—By far the commonest result is paralysis (oftenest incomplete) of the ciliary muscles (*cycloplegia*); the irides are not affected excepting in very severe cases, when the pupils may be rather large and sluggish. The

<sup>1</sup> I have lately seen a case of severe double diffuse keratitis in a very syphilitic infant of about *three months* old.

symptoms come on from four to six weeks after the commencement of the illness, and generally last about a month, complete recovery ensuing. Diphtheritic cycloplegia is most commonly, but not invariably, accompanied by paralysis of the soft palate. In most of the cases seen by ophthalmic surgeons, the attack of diphtheria has been mild, sometimes extremely so, the case often being described as "ulcerated throat;" but inquiry often yields a history of other and severer cases in the family; and of general depression and weakness in the patient, out of proportion to the throat symptoms. We find that most of the patients who apply with diphtheritic cycloplegia are hypermetropic, doubtless because those with normal (and, *à fortiori*, with myopic) refraction are much less troubled by paresis of accommodation, and often do not find it necessary to seek advice. Concomitant convergent squint is sometimes developed in hypermetropic children during the diphtheritic paresis, owing to the increased efforts at accommodation, and this has probably led to the statement that paralysis of the external rectus is caused by diphtheria; paralysis of the external muscles of the eye, if it ever occur, is certainly very rare.

*Diphtheritic and membranous ophthalmia* are sometimes caused by direct infection of the conjunctiva by diphtheritic material from the throat of another person; while in other cases the diphtheritic process creeps up the nasal duct from the nose, and thus reaches the lining membrane of the eyelids. But in the majority of cases of "diphtheritic" and "membranous" ophthalmia the disease is a local one, in which the inflammation takes on this special form. No doubt there is often something peculiar in the patient's health, or in the state of his eye-tissues, which gives a proclivity to this particular pathological process; these cases are, for instance, seen with particular frequency after measles, and less commonly during or after scarlet fever, and are more likely to occur in children than adults; the existence of old

granular disease of the conjunctiva also gives a strong tendency to a diphtheritic type of inflammation, and the same tendency is seen sometimes in a well-marked degree in ophthalmia neonatorum and in gonorrhœal ophthalmia. As there seems but seldom any reason to look upon these forms of ophthalmia as the local manifestations of a specific blood disease, the term "diphtheria of the conjunctiva" should, I think, seldom be used. Many of the best-marked membranous cases occur sporadically, and without any history suggestive of infection from throat diphtheria or from any other exanthem.

*Measles* is a prolific source of ophthalmia tarsi in all its forms, and of corneal ulcers, particularly of the phlyctenular forms. It also gives rise to a troublesome muco-purulent ophthalmia, and under bad hygienic conditions this appears liable to become aggravated by cultivation and transmission, into destructive disease of purulent, membranous, or diphtheritic type.

*Chicken-pox* is sometimes followed by a transient attack of mild conjunctivitis.

*Whooping-cough* often, like measles, leaves a proneness to corneal ulcers. In a few rare cases the condition known as *ischæmia retinæ* (sudden temporary arterial bloodlessness) has occurred.

*Malarial fevers*, especially the severe forms met with in hot countries, are sometimes the cause of retinal hemorrhages (often large and periarterial), and even of considerable neuro-retinitis; when there is much pigment in the blood, the swollen disk may have a peculiar gray color. When renal albuminuria is caused by malarial disease, albuminuric retinitis may occur.

*Relapsing fever* is sometimes followed during convalescence by choroiditis (evidenced by opacities in the vitreous), with or without iritis; severe inflammatory symptoms are sometimes present, but recovery takes place. The eye changes

seem to be much commoner in some epidemics than in others.

*Epidemic cerebro-spinal meningitis* also, in a few cases, gives rise to acute choroiditis, with pain, chemosis, and great tendency to rapid exudation of lymph into the vitreous and anterior chambers, and often leading to disorganization of the eye and blindness.<sup>1</sup> It is believed that the inflammation may either extend to the eye along the optic nerve or may occur independently in the brain and the eye. Deafness from disease of the internal ear is still commoner than the eye disease.

*Purpura* has been observed in a few cases to be accompanied by retinal or subretinal hemorrhages; they are sometimes perivascular and linear, and in other cases form large blotches. They have also been found in *Scurvy*.

*Lead poisoning* is an occasionally cause of optic neuro-retinitis leading to atrophy, of primary atrophy, and of toxic amblyopia (rapid and usually transient). The two former are the most common; the atrophy, whether primary or consecutive to papillitis, is generally accompanied by very marked shrinking of retinal arteries, and great defect of sight or complete blindness; it is generally symmetrical, but one eye may precede the other. Other symptoms of lead poisoning are present in nearly all cases, usually chronic, but occasionally acute. Care must be taken not to confuse albuminuric retinitis from kidney disease induced by lead, with the changes here alluded to and which are due in some more direct manner to the influence of the metal.

The deposition of lead upon corneal ulcers has been referred to at p. 104.

<sup>1</sup> Possibly some of the rare cases in which similar eye conditions are seen without apparent cause may be the accompaniments of slight and unrecognized meningitis (see p. 245).

*Alcohol.*—There is a widely spread belief amongst ophthalmic surgeons that alcohol, especially in the form of distilled spirit, causes a particular form of symmetrical amblyopia (the so-called *amblyopia potatorum*). The difficulty of arriving at the truth is immensely increased by the fact that most drinkers are also smokers, and that tobacco, whether smoked or chewed, is allowed by all observers to be also one of the causes (or, as some hold, the sole cause) of a similar disease. For the most part, but little trouble is taken to distinguish between the two conditions, or even to treat of them as clinically distinct; Dr. Hirschberg, however, has attempted to show that the defect of the visual field is somewhat different in the two, and that this difference may be utilized in the differential diagnosis. The question of whether alcohol directly causes disease of the optic nerves will not be settled until observers are much more careful than they have hitherto been to record as typical cases of alcoholic amblyopia only those in which the patient has never used tobacco in any shape, nor in the smallest quantity. Magnan thinks alcoholic amblyopia less common than some have supposed.<sup>1</sup>

Failure of one eye only, leading to atrophy of the disk, is described as sometimes the result of chronic alcoholism.

*Tobacco.*—Whatever may be the truth (and it is confessedly difficult to arrive at) as to the direct influence of alcohol, and of the various substances often combined with it, there is no doubt whatever that tobacco, whether smoked or chewed, does act directly on the optic nerves, and in such a manner as to give rise to definite, and usually very characteristic symptoms. The amblyopia seldom comes on until tobacco has been used for many years. The daily quantity needed to cause symptoms is, *cæteris paribus*, a matter of idiosyncrasy, and very small doses will produce

<sup>1</sup> Magnan 'On Alcoholism,' Greenfield's translation, p. 42.

the disease in men who in other respects are able to tolerate large quantities of the drug. Predisposing causes exert a very important influence: amongst these are to be especially noted increasing age; nervous exhaustion from over-work, anxiety, or loss of sleep; chronic dyspepsia, whether from drinking or other causes; and probably sexual excesses and exposure to tropical heat (or light?). A large proportion of the patients drink to excess, and thus make themselves more susceptible to tobacco, both by injuring the nervous system and the stomach. But some remarkable cases are seen in men who have for long been total abstainers, in others who have lately become abstainers without lessening their tobacco, and in yet others who are strictly moderate drinkers and in whom increasing age is the only recognizable predisposing cause. The strong tobaccos produce the disease more readily than the weaker sorts, and chewing is more dangerous than smoking.

*Quinine*, taken in large doses, at short intervals, has in a few cases caused serious failure of sight, with central defect of field (or, according to some, peripheral contraction). Recovery is sometimes rapid, but may be delayed for months. The amblyopia is not always equally symmetrical. There are no ophthalmoscopic changes.

*Kidney disease*.—The common and well-known retinoneuritis, associated with renal albuminuria, and of which several clinical types are found, has been already described. It need only be added that the disease is commonest with chronic granular kidneys and in the kidney disease of pregnancy, but that it is also seen in the chronic forms following acute nephritis and in lardaceous disease; and that it is but rarely seen in children. The disease may relapse. Detachment of the retina is an occasional result in extreme cases.<sup>1</sup> The prognosis as regards vision is best in the cases depending on albuminuria of pregnancy. The retinitis is intimately

<sup>1</sup> I have seen this result in three patients.

associated with the albuminuria, though the nature of the connection is obscure : it is not caused by the cardiae hypertrophy which is so often present. The failure of sight caused by albuminuric retinitis has often led to the correct diagnosis of cases which had been treated for dyspepsia, headache, or "biliaryness."

In some cases of chronic renal disease with high arterial tension the retinal arteries have been observed by Dr. Gowers to be markedly contracted without any retinitis.

*Diabetes* sometimes causes cataract. In young or middle-aged patients the cataract usually forms quickly, and is, like other cataracts at the same ages, soft. As it is always symmetrical, the rapid formation of double complete cataract, at a comparatively early age, should always lead to the suspicion of diabetes. In old persons the progress of diabetic cataract is much slower, and often shows no distinctive characters. The relation of the lenticular opacity to the diabetes has not been satisfactorily explained : the presence of sugar in the lens ; the action of sugar or its derivatives dissolved in the aqueous and vitreous ; the abstraction of water from the lens owing to the increased density of the blood ; and, lastly degeneration of the lens from the general cachexia attending the disease, have all been offered in explanation.

In a few cases retinitis occurs attended by great œdema and copious (probably capillary) hemorrhages into the retina and vitreous.

*Leucocythaemia* is often accompanied by retinal hemorrhages, less commonly by whitish spots bordered by blood, and consisting of white corpuscles ; these spots may be thick enough to project forwards. Occasionally there is general haziness of the retina. These changes are usually symmetrical. In severe cases the whole fundus is remarkably pale, whether there be other changes or not.<sup>1</sup>

<sup>1</sup> For a full account of the changes see Gowers's 'Medical Ophthalmoscopy.' Dr. Sharkey has lately shown me a case with diffuse

*Progressive pernicious anaemia* is marked by a strong tendency to retinal hemorrhages ; these are usually grouped chiefly near the disk, and are striated (Gowers). White patches are also common, and occasionally well-marked neuritis occurs. I have seen hemorrhages of different dates, and in one case, shown to me by Dr. Sharkey, there had evidently been a large extravasation from the choroid at an earlier period. The disk and fundus participate in the general pallor.

*Heart disease* is variously related to changes in the eyes and alterations of sight. Aortic incompetence often produces visible pulsation of the retinal arteries. This pulsation differs from that seen in glaucoma by extending, in many cases, far beyond the disk, and in not being so marked as to cause complete emptying of the larger vessels during the diastole. In glaucoma, the pulsation is confined to the disk, and often amounts to complete emptying of the arteries. The difference is explained by the different mode of production in the two cases ; in the one the incomplete closure of the aortic orifice, by lowering the pressure in the whole blood-column during the diastole, allows a reflux of blood ; in the other increased resistance to the entrance of arterial blood, due to heightened intraocular tension, acts chiefly on the comparatively yielding tissues of the optic disk. Valvular disease of the heart is generally present in the cases of sudden lasting blindness of one eye, clinically diagnosed as embolism of the arteria centralis retina, but in some of which thrombosis of the same artery or its companion, or blocking of the internal carotid<sup>1</sup> and ophthalmic arteries have been found *post-mortem*. Brief temporary failure or loss of sight is not uncommon in the vascular disturbances to which the

retinitis, very numerous punctiform hemorrhages, chiefly peripheral, and dilatation with extreme tortuosity of the veins.

<sup>1</sup> Gowers's 'Medical Ophthalmoscopy,' p. 27, foot-note.

subjects of valvular heart disease are subject. It is probable that high arterial tension predisposes to intraocular hemorrhage in cases where the small vessels are unsound, and that the frequent association of retinal hemorrhage with cardiac disease is thus explained.

*Acute generalized tuberculosis* is in a few cases accompanied by the growth of miliary tubercles in the choroid; they are said not to occur in tubercular meningitis without general tuberculosis. Chronic large growths of confluent tubercles are occasionally seen in the eye, and may simulate malignant tumors. There is reason to suspect that choroidal tubercles sometimes form in cases of tubercular meningitis which recover, and that certain cases of localized choroiditis not accompanied by serious general symptoms may be of tubercular character.

*Rheumatism*.—In acute rheumatism Dr. Barlow informs me that he has more than once seen well-marked congestion of the eyes and photophobia; I believe, however, that neither iritis nor other inflammatory change ever occurs. But the subjects of chronic articular rheumatism are very subject to relapsing iritis. Some of these patients give a history of acute rheumatism as the starting-point of their troubles, others of a prolonged attack of subacute character lasting for many months, whilst in a third group the articular symptoms have never been severe. In yet another series a liability to fascial or muscular rheumatism, or to recurrent neuralgia from exposure to cold or damp, are the only “rheumatic” symptoms of which a history is given; in some of these the neuralgia is probably gouty. It is to be remembered that the eye is now and then the first part to be attacked by an inflammation, which later events show to be clearly related to rheumatism or to gout.

Gonorrhœal rheumatism is not unfrequently the starting-point of relapsing iritis and chronic relapsing rheumatism. Rheumatic iritis occurring for the first time in the primary

attack of gonorrhœal rheumatism is, in my experience, more often symmetrical than other forms of arthritic iritis, or than the later attacks of iritis in the same patient; a fact which sometimes makes the distinction between rheumatic and syphilitic iritis difficult.

It is believed that rheumatism is the cause of some cases of non-suppurating orbital cellulitis, and of relapsing episcleritis. Rheumatism is also believed to cause some of the ocular paralyses.

*Gout.*—Gouty persons are not very unfrequently the subjects of recurrent iritis indistinguishable from that which occurs in rheumatism. Rheumatism and gout seem sometimes so mixed that it is not always possible to assign to each its right share in the causation of iritis; but that the subjects of true “chalk gout” are liable to relapsing iritis is undoubtedly. There is, on the whole, more tendency to insidious forms of iritis in gout than in rheumatism. It is also generally believed, and I think with reason, that the subjects of gout, or persons whose near relatives suffer from it, are particularly subject to glaucoma; acute glaucoma was indeed the “arthritic ophthalmia” of earlier authors. Hemorrhagic retinitis is also commoner in gouty persons than in others; it is usually unsymmetrical, and to be distinguished from double albuminuric retinitis, which may occur in the same subjects.

It has also been observed that the children or descendants of gouty persons, without being themselves subject to gout, are sometimes attacked in early adult life by an insidious form of irido-cyclitis often leading to secondary glaucoma and serious damage to sight;<sup>1</sup> both eyes are attacked sooner or later. The cases in this group probably seem rarer than they are, from the impossibility in many instances of getting a full family history.

<sup>1</sup> Hutchinson, the ‘Lancet,’ Jan. 1873.

Several different clinical types may be recognized in the large group of maladies referred to in this section under the name of "iritis." Besides the purely iritic cases, we may distinguish some as cyclitic, sometimes with increase, in other cases with decrease of tension; in another group the sclerotic and conjunctiva are chiefly affected (true "rheumatic ophthalmia" without iritis); a fourth group, in which the pain is disproportionately severe, may be spoken of as neuralgic. In a large majority, however, the iris is the headquarters of the morbid action. All arthritic eye diseases (excepting hemorrhagic retinitis) are marked by a strong tendency to relapse; they usually attack only one eye at a time, though both suffer sooner or later; and they are all much influenced by conditions of weather, being commonest in spring and autumn.

*The strumous condition* is a fruitful source of superficial eye diseases, which are for the most part tedious and relapsing, are often accompanied by severe irritative symptoms, but, as a rule, do not lead to serious damage. The best types are —(1) the different varieties of ophthalmia tarsi; (2) all forms of phlyctenular ophthalmia ("pustular" or "herpetic" diseases of the cornea and conjunctiva); (3) many superficial relapsing ulcers of cornea in children and adolescents, though not directly phlyctenular in origin, are certainly strumous; (4) many of the less common, but very serious, varieties of cyclo-keratitis in adults occur in connection with lowered health, susceptibility to cold, and sluggish but irritable circulation, if not with decidedly serofulvous manifestations; (5) lupus is, of course, a strumous disease, whether attacking the parts around the eye or other parts.

*Entozoa* sometimes come to rest and develop in the eye or orbit. The commonest intraocular parasite is the *cysticercus cellulosæ*; it is excessively rare in this country, but commoner on the Continent. The cysticercus may be found either beneath the retina, in the vitreous, or upon the iris,

and may sometimes be recognized in each of these positions by its movements. The parasite has been successfully extracted from the vitreous: when situated on the iris its removal involves an iridectomy. Sometimes it develops under the conjunctiva, where it may set up suppurative inflammation. The *echinococcus* hydatid with multiple cysts may develop to a large size in the orbit, and cause much displacement of the eyeball.

**B.** Eye disease, or eye symptoms, indicative of local disease at a distance.

*Megrism* is well known to be sometimes accompanied or even solely manifested by temporary disorder of sight. This generally takes the form of a flickering cloud ("flittering scotoma" of German authors) with serrated borders, which, beginning near the centre of the field, spreads eccentrically so as to produce a large defect in the field, a sort of hemiopia; the borders of the cloud may be brilliantly colored. It affects both eyes, and is visible when the lids are closed. The attack lasts only a short time, and perfect sight returns. In many patients this amblyopia is the precursor of a severe sick headache, but in others it constitutes the whole attack; it never follows the headache. Less definite and characteristic symptoms (dimness, cloudiness, or muscae) are complained of by some patients. Eye symptoms from megrim are said to be commoner in advanced life.<sup>1</sup>

*Neuralgia* of the fifth nerve, especially of its first division, in a few cases precedes or accompanies blindness of the corresponding eye with neuritis or atrophy of the disk. A liability to neuralgia of the face and head is not unfrequently observed in persons who subsequently have glaucoma (compare p. 342 and 344).

<sup>1</sup> Clifford Allbutt, 'British and Foreign Medico-Chirurgical Review,' 1874.

Intense neuralgic pain in the face or head sometimes causes dimness of sight of the same eye, whilst the pain lasts.

I have not hitherto seen any evidence supporting the belief that injury to branches of the fifth nerve can cause amaurosis.

Sympathetic ophthalmitis should be mentioned here as the best known instance in which inflammation of the eyeball is caused by local disease of a distant part.

In cases of *hysterical hemianæsthesia* there is temporary defect or blindness of the eye on the same side, with color blindness. Such cases rarely come to the notice of the ophthalmic surgeon.

Cases of partial symmetrical paralysis of the third nerve are sometimes seen in women without recognizable organic cause. Usually only the upper lids are affected (symmetrical incomplete ptosis), but other muscles may be involved. Its subjects are usually women of susceptible nervous temperament, and there is often a history of long-continued over-work or anxiety. Many of the cases of *accommodative asthenopia*, without apparent cause, occur in women with disordered menstruation.

*Diseases of the central nervous system* may be shown in the eye either at the optic disk (papillitis and atrophy), or in the muscles (strabismus and diplopia).

The diseases which most often cause *papillitis* are intracranial tumors, syphilitic growths, and meningitis. Abscess of the brain and softening from embolism and thrombosis are less common causes of papillitis, and cerebral hemorrhage scarcely ever causes it.

In a very large proportion<sup>1</sup> of all the cases of *cerebral tumor* (excluding syphilitic growths) neuritis occurs at some period. The severity and duration of the neuritis vary

<sup>1</sup> Dr. Gowers thinks in four-fifths.

much, and probably depend in many cases on the rate of progress as well as on the character of the morbid growth. It not uncommonly sets in at no long interval before death, whilst in some cases it is very chronic. There is nothing in the characters or course of the neuritis to help us in the localization of intracranial tumor; and excepting that a very high degree of neuritis, with signs of great obstruction to the retinal circulation, generally indicates cerebral tumor, the pathological character of the intracranial disease, whether tumor, meningitis, or syphilitic disease, is not much elucidated by the mere occurrence of papillitis. Tumors also sometimes cause simple optic atrophy by pressing upon or invading some part of the optic fibres.

*Intracranial syphilitic disease* is a common cause of papillitis, the disease being either a gummatous growth in the brain, or a growth or thickening beginning in the dura mater, or basilar meningitis. The prognosis is much better than in cerebral tumors if vigorous treatment be adopted early, and in all cases of papillitis, where intracranial disease is diagnosed and syphilis even remotely possible, full doses of iodide of potassium should be promptly given.

*Meningitis* often causes papillitis, but in this respect much depends on its position and duration. Meningitis limited to the convexity, whatever its cause, is seldom accompanied by ophthalmoscopic changes; on the other hand, basilar meningitis very often causes neuritis. The neuritis in basilar meningitis is probably proportionate to the duration and intensity of the intracranial mischief, being comparatively slight in acute and rapidly fatal cases, whether they be tubercular or not. In tubercular cases the disease seems especially related to the occurrence of inflammatory changes about the chiasma (Gowers); and the neuritis in cases of cerebral tumor also seems sometimes to be caused by secondary meningitis set up by the growth. When patients recover from meningitis the neuritis may pass into atrophy and cause

amaurosis ; such cases are commonest in children, and form an important group, well known to ophthalmic surgeons ; it is probable that some of them may be instances of recovery from tubercular meningitis.

In rare cases papillitis occurs with severe head symptoms, ending in death, but without microscopic changes in the brain or membranes. Microscopical changes in the brain substance, justifying the term cerebritis, have been found in one such case by Dr. Sutton, and in another by Dr. Stephen Mackenzie. It is to be remembered that optic neuritis may be caused by various altered conditions of the blood, and that it is occasionally seen without any evidence either of central nervous disease or of a morbid state of the blood.

*Hydrocephalus* rarely causes papillitis, but often at a late stage causes atrophy of the optic nerves from the pressure of the distended third ventricle on the chiasma. Dr. Barlow informs me that in several cases he has observed a very gross form of choroiditis ending in immense patches of atrophy, and I have also recorded one such case.

There appears to be an intimate relation between the occurrence of *convulsions* and the formation of lamellar cataract, this form of cataract being scarcely ever seen except in those who have had fits in infancy. A very striking deformity of the teeth is also nearly always present, depending upon an abruptly limited deficiency or absence of the enamel on the upper part of the tooth. The teeth affected are the first molars, incisors, and canines, of the permanent set. The dental changes are quite different from those which are pathognomonic of inherited syphilis, although mixed forms are sometimes seen.<sup>1</sup> The relation between the con-

<sup>1</sup> *The teeth in hereditary syphilis.*—None of the *first set* of teeth are characteristically altered, though the incisors frequently decay early.

In the *permanent set* only two teeth, the central upper incisors, are to be relied upon ; but the other incisors, both upper and lower,

vulsions, the cataract, and the defective dental enamel has not been satisfactorily explained. Mr. Hutchinson has collected many facts in favor of the belief that the dental defect is due to stomatitis interfering with the calcification of the enamel before the eruption of the teeth, and that mercury is the commonest cause of this stomatitis. On this hypothesis the coincidence of the dental defect and the cataract is due to mercury having been usually prescribed for the infantile convulsions from which these cataractous children suffer. There also seems, however, much probability in the supposition that the defect of the crystalline lens and of the enamel, both of them epithelial structures, may be caused by some common influence; although the facts that the peculiar teeth are often seen without the cataract, and the cataract occasionally seen with perfect teeth, appear to weaken this view.

The diseases most commonly causing *atrophy not preceded by papillitis* are the chronic progressive diseases of the spinal cord, especially locomotor ataxy. The atrophy in these cases is slowly progressive, double, though seldom beginning at the same time in both eyes, and it always ends in blindness, although sometimes not until after many years.

and the first molars, are often deformed from the same cause. The characteristic change in the upper central incisors appears to depend upon defective formation of the dentine, and in a less degree of the enamel, of the central lobe of the tooth. Soon after the eruption of the tooth this lobe wears away, leaving at the centre of the cutting edge a vertical notch. If the change have been so great as to prevent the formation of the central lobe, we find instead of the notch, a narrowing and thinning of the cutting edge in comparison with the crown, which, according to its degree, produces a resemblance to a screw-driver, or to a peg. The teeth are also usually too small in every dimension, so that the incisors are often separated from one another by considerable spaces. In extreme cases all the incisors are peggy and much dwarfed.

Similar atrophy sometimes occurs in the early stages of general paralysis of the insane, but in the only two cases of this kind that I have seen ataxic symptoms were also present. It is also, but much more rarely, seen in lateral and in insular sclerosis. In the last-named disease, amblyopia without ophthalmoscopic changes is occasionally seen.

*Motor disorders of the eyes.*—Some of the commoner causes of ocular palsy have been already given. It may be mentioned here that basilar meningitis often causes paralysis of one or more of the ocular nerves with squinting (and double vision if the patient be conscious), and, further, that the palsy in such cases often varies, or appears to vary, from day to day. Locomotor ataxy and general paralysis of the insane are sometimes preceded by temporary paralysis of one or more of the eye muscles, causing diplopia, and there may for some years be nothing else to attract the patient's attention; the same diseases may also be preceded by paralysis of the iris and ciliary muscle. Paralysis of one third nerve coming on at the same time as hemiplegia of the opposite side may point to disease of the crus cerebri on the side of the palsied third. Loss of one of the associated or conjugate movements of the eyes (*e. g.*, loss of power to look to the right or left) is, in most cases, only one among much graver symptoms in recent hemiplegia; but a few such cases have been seen in which, with the exception of headache and vomiting, there were no serious symptoms (Priestley Smith).

Insular (disseminated) sclerosis is often accompanied by nystagmus, characterized by the irregularity, both in amplitude and rapidity, of the movements.

**C.** Cases in which the eye shares in a local process affecting the neighboring parts.

In *herpes zoster* of the first division of the fifth nerve the eye participates. When only the supra-orbital or supra-

trochlear branches are attacked, the eyeball escapes, or is only superficially congested and the lid swollen. But if the eruption occurs on the parts supplied by the nasal or infra-trochlear branches (*i. e.*, if the spots extend down to the tip of the nose), there is commonly inflammation of the proper tissues of the eyeball (ulceration of cornea and iritis); for the sensitive nerves of the cornea, iris, and choroid are derived, through the long root of the ophthalmic ganglion, from the nasal branch. The pain and swelling of the herpetic region are often so great that the attack gets the name of "erysipelas." In rare cases paralysis of the third nerve accompanies the herpes.

In *paralysis of the first division of the fifth* the cornea and conjunctiva are anaesthetic; the cornea may be touched or rubbed without the patient feeling at all. In many cases ulceration of the cornea, usually uncontrollable and destructive in character, takes place. It is doubtful whether this is due directly to paralysis of trophic fibres running in the trunk of the fifth, or indirectly to the anaesthesia. The anaesthesia operates first by allowing injuries and irritations to occur unperceived, and, secondly, by removing the reflex effect of the sensitive nerves on the calibre of the blood-vessels, and thus permitting inflammation to go on uncontrolled.

In *paralysis of the facial nerve* the eyelids cannot be shut, and the cornea remains more or less exposed. When a strong effort is made to close the lids the eyeball rolls upwards beneath the upper lid. Epiphora is a common result of facial palsy. Severe ulceration of the cornea may occur from the exposure.

*Paralysis of the cervical sympathetic* causes some narrowing of the palpebral fissure, apparent recession of the eye into the orbit, and non-dilatability (rather than contraction) of the pupil. No changes are observed in the calibre of the bloodvessels of the eye. The pupil is said to be less con-

tracted after division of the sympathetic trunk than when the trunk of the fifth (and with it the oculo-sympathetic fibres) is cut, and knowledge of this may be now and then useful in diagnosis.

In *exophthalmic goitre* the eyeballs are too prominent, and the protrusion, though not always quite equal, is almost invariably bilateral. It is often apparently increased in slight cases by an involuntary and excessive retraction of the upper lids, especially when the patient looks down. In severe cases the proptosis may be so great as to prevent full closure of the lids, and in these, ulceration of the cornea is to be feared. In such cases it is beneficial to shorten the palpebral fissure by uniting the borders of the lids at the outer canthus, or to divide the tendon of the levator palpebræ. No changes are present in the fundus, excepting sometimes dilatation of arteries and spontaneous arterial pulsation.

*Erysipelas* of the face sometimes invades the deep tissues of the orbit and causes blindness by affecting the optic nerve and retina. On recovering from the erysipelas in such a case, the eye is found to be blind, and the ophthalmoscope shows either simple atrophy of the disk, or signs of past retinitis also. Other forms of orbital cellulitis may lead to the same result.

## FORMULÆ, ETC.

### NITRATE OF SILVER.

Mitigated Solid Nitrate of Silver :

Nitrate of Silver 1,

Nitrate of Potash 2.

Fused together and run into moulds to form short, pointed sticks.

Used for granular lids and purulent ophthalmia.

The strength above given is known as No. 1, and is that which I generally use; three weaker forms are made, known as Nos. 2, 3, and 4, containing respectively 3,  $3\frac{1}{2}$ , and 4 parts of Nitrate of Potash to 1 of Nitrate of Silver.

Pure Nitrate of Silver is never to be used to the conjunctiva.

*Solutions of Nitrate of Silver:*

(1) Nitrate of Silver gr. x,

Distilled Water  $\frac{2}{3}$ j.

Used by the surgeon for purulent ophthalmia, recent granular lids, and some ulcers of cornea.

(2) Nitrate of Silver gr. j or ij,

Distilled Water  $\frac{2}{3}$ j.

Used by the patient in various forms of acute ophthalmia; only a few drops to be used at a time, and not more than three times a day.

All Solutions of Nitrate of Silver should be kept either in a deep blue bottle, or in a dark place.

### SULPHATE OF COPPER.

A crystal of *Pure Sulphate of Copper*, smoothly pointed, may be used for touching granular lids of old standing.

*Lapis Divinus:*

Sulphate of Copper 1,

Alum 1,

Nitrate of Potash 1.

Fused together, and Camphor equal to  $\frac{1}{6}$  of the whole added.

The preparation is run into moulds to form sticks. It should be kept in a stoppered bottle.

Largely used for the treatment of chronic granular lids.

#### LEAD.

##### *Lead Lotion:*

Liquor Plumbi Subacetatis (B. P.) 3j,  
Distilled Water Oj.—(1 in 160.)

Used in chronic conjunctivitis *when the cornea is sound*, and in inflammations of the eyelids and lachrymal sac.

##### *Spirit Lotion:*

Rectified (or Methylated) Spirit 3iv,  
Water 3xvj.

Used as an evaporating lotion to allay or prevent inflammation of the wound after operations on the eyelids.

##### *Lead and Spirit Lotion:*

Spirit Lotion Oj,  
Liquor Plumbi Subacetatis (B. P.) 3ij.

Used in the same cases when there is no fear that the cornea is abraded or ulcerated. A better antiphlogistic than spirit alone.

#### MERCURY.

##### *Calomel Powder:*

Used for dusting on the cornea in some cases of ulceration. Flicked into the eye from a dry camel-hair brush filled with the powder.

##### *Yellow Oxide of Mercury (Yellow Ointment):*

(1) Unguentum Hydrargyri Oxidi Flavi (B. P.) (1 in 20),

or Yellow Oxide of Mercury gr. iij,

Vaseline 3j (1 in 20).

(2) A weaker preparation, containing gr. j of the Yellow Oxide to 3j (1 in 60), is sometimes useful.

Used in many cases of corneal ulceration and recent corneal nebulæ, a morsel as large as a hemp-seed being inserted within the lower lid once a day. It is also suitable for ophthalmia tarsi.

##### *Red Oxide of Mercury (Pink Ointment):*

Red Oxide of Mercury gr. iij,

Vaseline 3j.

Used for ophthalmia tarsi, etc. Was formerly used for corneal ulcers and nebulæ; but the Yellow Oxide, which being made by

precipitation is not crystalline, is now generally preferred because less irritating.

*Nitrate of Mercury (Citrine Ointment) :*

Unguentum Hydrargyri Nitratis (B. P.) ʒj,  
Vaseline or Prepared Lard ʒvij.

Used in the same case as the Red Oxide.

**SULPHATE OF ZINC :**

Sulphate of Zinc gr. j or ij,  
Water or Rose Water ʒj.

**CHLORIDE OF ZINC :**

Chloride of Zinc gr. ij,  
Water ʒj,  
Dilute Hydrochloric Acid, just enough to make a  
clear solution.

**ALUM :**

Alum gr. iv to gr. x,  
Water ʒj.

The above lotions are in common use in the milder forms of acute and chronic ophthalmia. The Chloride occasionally irritates ; it is especially used in purulent and severe catarrhal ophthalmia instead of the weak Nitrate of Silver lotions. The stronger Alum lotion is often used in the same cases. The Alum and Sulphate of Zinc lotions may be used unsparingly to the conjunctiva ; the Chloride, even in severe cases, not more than six times a day.

**CARBONATE OF SODA :**

Carbonate of Soda gr. x,  
Water ʒj.

Used for softening the crusts in severe ophthalmia tarsi. A small quantity of the lotion, diluted with its own bulk of hot water, to be used for soaking the edges of the eyelids for ten or fifteen minutes night and morning.

**TAR AND SODA :**

Carbonate of Soda ʒiss,  
Liquor Carbonis Detergens ʒj to ʒss,  
Water to Oj.

Used in the same cases as the last.

## BORAX:

Biborate of Soda gr. x,  
Water  $\frac{3}{2}$ j.

Used in the same cases as the last.

## ATROPINE:

(1) *Strong Atropine Drops:*

Liquor Atropiæ Sulphatis (B. P.),  
(Sulphate of Atropia gr. iv,  
Distilled water  $\frac{3}{2}$ j.)

Used in all cases where the rapid and full mydriatic action of the drug is required. The ciliary muscle and iris do not thoroughly recover from the effect of complete atropization for about ten days.

(2) *Weak Atropine Drops:*

Sulphate of Atropia gr.  $\frac{1}{2}$ ,  
Distilled water  $\frac{3}{2}$ j.

Used when for optical purposes it is desired to keep the pupil partially dilated for a long time, as in immature nuclear cataract. A single drop about three times a week will generally suffice.

Solutions of Sulphate of Atropine will keep for an indefinite time; the flocculent sediment which often forms does not impair their efficiency.

The Liquor Atropiæ (B. P.) which contains rectified spirit is irritating to the eye and should never be used.

## DATURINE:

Sulphate of Daturia gr. iv,  
Distilled water  $\frac{3}{2}$ j.

Used as a mydriatic in cases where Atropine causes conjunctival irritation.

## DUBOISINE:

Sulphate of Duboisia gr. iv,  
Distilled water  $\frac{3}{2}$ j.

A new mydriatic, acting more quickly and powerfully, and passing off in a shorter time than Atropine. Said to be tolerated in cases where Atropine causes conjunctivitis. To be used with great caution, as well-marked toxic symptoms are often caused even by two or three drops to the eye. A weaker solution (gr. j to  $\frac{3}{2}$ j) is

safer. It is not yet certain that Duboisine has any advantages over Atropine.

#### ESERINE (the Alkaloid of Calabar Bean) :

Sulphate of Eseria gr. ij,  
Distilled water  $\frac{3}{j}$ .

Used in mydriasis and paralysis of the accommodation whether caused by Atropine or by nerve lesions, in some forms of corneal ulcer, and in acute glaucoma. Its effect only lasts an hour or two at first; after several weeks' use it remains considerably longer, but never nearly so long as that of Atropine.

All the mydriatics and myotics may be obtained in the form of small gelatine disks of known strength, which are sometimes more convenient than the solutions.

#### BELLADONNA FOMENTATION :

Extract of Belladonna  $\frac{3}{j}$  to  $\frac{3}{ij}$ ,  
Water Oj.

Warmed in a cup or small basin and used as a hot fomentation in suppurating and serpiginous ulcers of cornea.

BANDAGES for the eyes may be of thin flannel or soft calico. A linen or knitted cotton bandage, about ten inches long, with four tails of tape, or a loop of tape embracing the back of the head (Liebreich's bandage), is very convenient after the more serious operations.

When absolute exclusion of light is desired it is best to use a bandage made of a double fold of some thin black material.

Fine old linen is better than lint for placing next the skin in dressing after operations.

SHADES may be made of thin cardboard covered with some dark material, or of stout, dark blue paper, like that used for making grocers' sugar bags. Shades of black plaited straw are also very light and convenient.

Shades, to be effectual, should extend to the temple on each side, so as to exclude all side light.

#### PROTECTIVE GLASSES :

Various patterns of glasses are made for the purpose of protecting the eyes from wind, dust, and bright light. The glasses are

flat, or hollow like a watch glass, and colored in various shades of blue or smoke tint. The most effectual are the ones known as "goggles;" in these the space between the glass and the edge of the orbit is filled by a carefully fitting framework of fine wire gauze or black muslin, by which side wind and light are excluded.

Other forms, known as "horseshoe" or "D," and "domed" or "hollow," glasses are also in common use.

#### TEST TYPES:

Snellen's types for testing both near and distant vision under an angle of 5 minutes can be obtained, in several languages, in the form of a small book, from Williams and Norgate, 14 Henrietta Street, Covent Garden.

The types which I generally use for testing near vision are those used at the Moorfields Hospital, where they may be obtained. They can also be bought, conveniently mounted, of Walters and Co., Instrument Makers, Albert Embankment, S. E. These types nearly resemble those of Jaeger, and, though less correct theoretically than the corresponding types of Snellen's scale, are more convenient in practice for testing the reading power.

A convenient set of tests, small enough to be carried in the pocket, has been arranged for me by Mr. Hawksley, 300 Oxford Street. It consists of types for near and distant vision, a pupillometer for measuring the pupil, a set of colored stuffs for color-blindness, and a small series of lenses for testing refraction. This case is intended chiefly for ward work and general medical cases. It may be also bought without the lenses.

The set of COLORED WOOLS recommended by Prof. Holmgren, of Upsala, for testing color-blindness can be obtained for about five and sixpence from P. Dörffel, Unter den Linden 46, Berlin.

# INDEX.

---

---

- A** BSCESS of cornea, 88  
episcleral, 115  
lachrymal gland, 60, 302  
lachrymal sac, 63, 65  
orbital, 127, 242  
Accommodation, examination of, 30  
errors of, 248  
in myopia, 259  
paralysis of, 291  
spasm of, 252  
Accommodative asthenopia, 191, 263, 346  
Albinism, 169  
Albuminuric retinitis, 181, 224  
Alcoholic amblyopia, 234, 338  
Amaurosis (*blindness without visible changes in any part of the eye; also applied to blindness from optic or retinal atrophy*), 230  
Amblyopia (*defective sight without visible changes; also from haze of media and optical defects*), 193, 230, 235  
alcoholic, 338  
from defective images, 231, 277  
suppression, 231  
tobacco, 234, 338  
Ametropia (*any permanent error of refraction of the eye*), 249  
Anisometropia (*unequal refraction of the two eyes*), 277  
Apparent size of objects, 31  
Arcus, inflammatory, 103  
senilis, 103
- Asthenopia (*weakness of eyes; eyes cannot be used for long. See Hypermetropia, Myopia, Diseases of Retina*),  
accommodative, 263, 346  
muscular, 191, 252  
retinal, 190  
Astigmatism, 269  
Atrophy of optic disks (*see also Neuritis*), 225  
clinical forms, 228  
local causes, 222, 226  
one optic disk, 231  
primary, 227  
progressive, 226  
with spinal disease, 229  
choroid, 158  
retina, 177, 187  
Atropine for examination of eye, 36, 41  
effect on tension, 90, 210  
in corneal ulcers, 90  
glaucoma, 210  
iritis, 112  
irritation, 74
- B**ASEDOW'S disease (*see Goitre*).  
Black eye, 127  
Blenorrhœa, 67  
Blepharospasm (*spasmodic closure of eyelids*), 83  
Blindness of one eye, undiscovered, 14, 232  
Bloodvessels of eye, external, 22  
Blows on eyeball, 132

- Brain (*see Cerebral*).  
 Burns of conjunctiva and cornea, 134  
 Burow's operation for entropion, 297
- CATARACT**, 139  
 concussion, 149  
 congenital, 148  
 cortical, 140  
 diagnosis, 145  
 dissection, 151  
 extraction, 151  
 hard, 141  
 lamellar, 142, 155, 348  
 mature, 145  
 myopia caused by, 260  
 nuclear, 140  
 operations, 151  
 over-ripe, 149  
 posterior polar, 143  
 primary, 144  
 pyramidal, 142  
 secondary, 144  
 senile, 141  
 sight after operations for, 154  
 single, operation in, 152  
 solution, 151  
 suction, 151  
 traumatic, 136, 149  
 Catarrhal ophthalmia, 70  
 Caustics, injuries by, 134  
 Cellulitis of orbit, 128, 352  
 Central scotoma, 233  
 Centre of movement of eye, 249  
 Cerebral tumors, neuritis in, 346  
 Cerebral syphilis, 347  
 Cerebritis, neuritis in, 347  
 Chalazion (*meibomian cyst*), 56  
 Chancre on eyelid, 59  
 Chemosis (*œdema of the ocular conjunctiva either passive or inflammatory*), 67  
 Choked disk, 219  
 Cholesterine in vitreous, 197  
 Choroid, appearances in disease, 158  
     health, 45, 157  
     atheroma, 164  
     atrophy, 158
- Choroid, colloid disease, 163  
 coloboma, 169  
 congestion, 169  
 diseases, 156  
 hemorrhage, 160, 167, 168, 169  
 myopic changes, 166  
 rupture, 131, 163  
 sarcoma, 245  
 scars, 156  
 tubercle, 162
- Choroiditis, appearances, 161  
 disseminata, 164  
 in hydrocephalus, 348  
 meningitis, 337  
 syphilitic, 162, 165
- Choroïdo-retinitis, 165, 189
- Ciliary congestion (*see Congestion*).  
 region, 122  
 diseases, 115
- Coloboma of choroid (*congenital cleft in choroid*), 169  
 of iris (*cleft in iris, usually restricted to the congenital form, but sometimes applied to the cleft made by iridectomy*), 114
- Color-blindness, 33, 193, 228  
 defect in amblyopia, 234  
 perception, 193
- Commotio retinæ, 133
- Congenital cataract, 148
- Congenital dermoid cyst, 236  
 tumor (solid) 238  
 fibro-fatty growth, 239  
 irideremia, 114  
 ptosis, 60
- Congestion, ciliary, 22, 84, 106  
 circum-corneal, 22  
 conjunctival, 22  
 episcleral, 24, 202
- Conical cornea, 94, 260
- Conjunctiva, burns and scalds, 134  
 dry patches, 190  
 warts, 236, 237
- Conjunctivitis (*see Ophthalmia*).  
 follicularis, 76
- Convulsions and lamellar cataract, 348
- Coredialysis (*separation of iris from its ciliary attachment*), 131

Cornea, abrasion, 133  
 diseases, 81  
 examination, 17  
 foreign body, 133  
 lead opacity, 104  
 sloughing, 152  
 suppuration, 152  
 ulceration, 82, 84  
 after smallpox, 334  
 Corneal section for ulcer, 94  
 Corresponding points, 281  
 Crescent, myopic, 254  
 Cupping of disk in glaucoma, 201, 204  
 physiological, 44  
 Cutaneous horn, 57  
 Cyclitis, 115, 119  
 traumatic, 121, 125  
 Cyclo-iritis, 117  
 Cyclo-keratitis, 117  
 Cycloplegia (*paralysis of ciliary muscle*), 128, 291  
 Cystic tumors in lids and orbit, 239  
 Cysticercus in eye, 198, 344  
 Cysts of iris, 248  
 Cysts, lymphatic, of conjunctiva, 238  
 orbital, 242

**D**ACRYO-CYSTITIS (*inflammation of the lachrymal sac*), 64  
 Dacryops (*cystic distension of one or more of the ducts of the lachrymal gland*), 61  
 Dangerous region, 137  
 Dermoid cyst of eyebrow, 236  
 tumor of eyeball, 238  
 Detachment of retina, 131, 177, 198, 339  
 Diabetes, diseases from, 340  
 Diabetic cataract, 340  
 Dioptric, 29  
 Diphtheria, diseases from, 335  
 Diphtheritic paralysis of accommodation, 288  
 ophthalmia, 72  
 Diplopia (*double sight; seeing two images of the same object*), 20, 282

Diplopia, crossed, 284  
 homonymous (*images correspond to the eyes*), 284  
 in locomotor ataxy, 350  
 meningitis, 350  
 monocular (*double sight with one eye*), 15, 20  
 Direct examination, 38, 46  
 Dislocation of lens, 131  
 Distichiasis (*double row of eyelashes, lashes displaced and divided into two rows by distortion of edge of lid*), 80

**E**CCHYMOSIS in ophthalmia, 67, 71  
 orbital fracture, 127  
 Echinococcus in orbit, 345  
 Embolism of retinal artery, 184  
 Emmetropia (*the refractive condition of the normal eye with accommodation relaxed; parallel rays focussed upon the retina*), 249  
 Emphysema of lids, 128  
 Endemic night blindness, 189  
 Enlargement of eye as a symptom, 21  
 Entozoa in eye, 344  
 Entropion (*inversion of eyelid; so that its outer surface is in contact with the eyeball*).  
 organic, 80, 296  
 spasmotic, 295  
 Epicanthus, 60  
 Epiphora (*watery eye, tears flowing over edge of lid owing to over-secretion or obstructed outflow*), 61  
 Episcleritis (*inflammation, usually localized, of the tissue between sclerotic and conjunctiva*), 115  
 Epithelial tumor of iris, 247  
 Epithelioma of conjunctiva, 238  
 Erysipelas, conjunctiva in, 72  
 optic atrophy from, 352  
 Eserine in glaucoma, 210, 215  
 Excision of eye in sympathetic affections, 125  
 for injury, 137  
 Exclusion of pupil, 108

Exophthalmic goitre, 351  
 External examination, 17  
 Eyelids, diseases, 53  
     ulcers, 58

**FACIAL** nerve, paralysis, 62, 351  
 False image, 282  
 Far point, 30, 251  
 Fibro-fatty congenital growth, 239  
 Field of vision (*see* Visual field).  
 Fifth nerve, herpes, 350  
     influence on tension, 210  
     injury to, causing amaurosis, 345  
     paralysis, 62, 351  
 Flitting scotoma, 345  
 Fluctuating tumors of orbit, 241  
 Focal illumination, 35  
     interval, 270  
     length of cornea, 248  
     lens, 248  
*Forae centralis*, 45, 171  
 Foreign body in eyeball, 122, 136, 139  
     on conjunctiva, 134  
     cornea, 133  
     orbit, 129  
 Fourth nerve, paralysis, 287  
 Fracture of skull causing ocular palsy, 292  
 Frontal sinus, distension, 240  
 Functional night blindness, 190

**G**ELATINOUS exudation in anterior chamber, 107  
 General diseases causing eye disease, 331  
     paralysis of insane, 349, 350  
 Giddiness from ocular paralysis, 289  
 Glaucoma, 200  
     absolute, 203  
     acute, 200, 203  
     after extraction of cataract, 215  
     cases for operation, 213  
     causes, 208, 209

Glaucoma, chronic, 200, 201  
     from anterior synechia, 216  
     intraocular tumor, 246  
     posterior synechia, 110  
     sympathetic ophthalmitis, 123  
 fulminans, 204  
 hemorrhagic, 215, 217  
 maligna, 215  
 primary, 200  
 premonitory stage, 200  
 Glaucoma, secondary, 110, 200, 215  
     second operations in, 214  
     simplex, 202  
     subacute, 200, 202  
     theory of iridectomy, 211  
 Glaucomatous cup, 201, 204  
 Glioma of retina, 244  
     cases simulating, 245  
 Goitre, exophthalmic, 351  
 Gonorrhœal rheumatism, iritis from, 342  
 Gout, inherited, eye diseases in, 343  
     personal, eye diseases in, 343  
 Gouty cyclitis, 120  
     iritis, 110  
 Granular ophthalmia, 74  
 "Ground-glass" cornea, 82  
 Gun-shot injuries, 135

**H**EMORRHAGE, choroidal, 160, 163, 167, 168, 255  
     into anterior chamber, 106, 131  
     intraocular, from injury and operation, 130, 131  
     retinal, 175, 184  
 Hemorrhagic choroiditis, 168  
     glaucoma, 215, 217  
     retinitis, 183  
 Heart disease, eye disease from, 341  
 Hemeralopia (*day sight; term applied to cases where sight is especially defective at night, night-blindness*), 187  
 Hemiopia (*half-sight; any condition causing loss of one-half of the visual field*).

- Hemiopia in megrim, 345  
 Hereditary amblyopia, 234  
     disease of optic nerves, 234  
     of retina, 188  
     syphilis, eye diseases in, 95,  
         164, 333  
 Herpes zoster, 72, 350  
     corneæ (*see Phlyctenular Ophthalmia*).  
 Homonymous diplopia (*see Diplopia*).  
 Hyalitis (*inflammation of vitreous*),  
     195  
 Hydatid in orbit, 242  
 Hydrocephalus, choroiditis, 348  
     optic atrophy, 348  
 Hyperæsthesia of retina, 190  
 Hypermetropia (*refractive condition in which retina lies in front of principal focus*), 261  
     acquired, 263  
     how to measure, 267  
 Hyphaëma (*blood in lowest part of anterior chamber*), 107  
 Hypopyon (*pus in lowest part of anterior chamber*), 88  
     in iritis, 81, 106  
     serpiginous ulcer of cornea,  
         87  
 Hysteria, amblyopia, 346
- I**CCE-BLINDNESS, 190  
     Identical points, 281  
 Idiopathic phthisis bulbi, 120  
 Indirect ophthalmoscopic examination, 37, 41  
 Inflammatory glaucoma, 203  
 Injuries, 127, 130  
 Injury, excision for, 137  
     to fifth nerve, amaurosis, 346  
 Insufficiency of internal recti,  
     260  
 Intracranial syphilis, neuritis,  
     347  
 Intraocular tumors, 244, 247  
     hemorrhage, 130, 135  
 Iridectomy (*cutting out a piece of the iris*), 313  
     exciting glaucoma in other eye, 210  
     Iridectomy for iritis, 113  
     corneal ulcer, 94  
     glaucoma, 210, 213  
 Irideremia (*absence of iris*), congenital, 114  
 Irido-choroiditis, 119  
     cyclitis, 117  
 Iridoplegia (*paralysis of iris*), 290  
     from injury, 132  
 Iridotomy (*or iritomy, cutting the iris without removing any of it*), 154, 315  
 Iris, congestion of, 26, 134  
     cyst, 248  
     epithelial tumor, 248  
     in health, 25  
     prolapse, 154  
     sarcoma, 247  
     tremulous, 131  
 Iritis adhesion (*see Synechia*).  
 Iritis, chronic, 109  
     gouty, 111  
     plastic, 332  
     rheumatic, 110  
     serous, 109, 119  
     suppurative, 89, 107, 111  
     syphilitic, 110  
     traumatic, 111, 154  
 Ischaëmia of disk, 219  
     retina, 187  
 Ivory exostosis, 240
- K**ERATITIS, diffuse forms, 95  
     marginal, 86, 98  
     punctata, 100, 102, 119, 124  
     secondary forms, 101  
     syphilitic, 95  
     vascular (*see also Pannus and Ulcers*), 96  
 Kidney disease, eye in, 339
- L**ACHRYMAL diseases, 60  
     gland, abscess, 61  
     inflammation, 61  
     sac, abscess, 64  
         disease, 63  
         growth, 239  
         stricture, 64, 301  
 Lachrymation, 62

- Lamellar cataract, 142, 155, 349  
*Lamina cribrosa*, 43  
 Lead, opacity on cornea, 104  
     optic neuritis, 225, 337  
 Lens, dislocation, 131  
     senile changes, 140  
 Lenses, numeration, 29  
 Lenticular ganglion disease, 292  
 Leucocythemic retinitis, 340  
 Leucoma (*a patch of dense opacity of cornea from any cause, but usually employed only for opacities of old date. When the whole cornea is opaque the adjective leucomatous is often used*), 82  
 Lice on eyelashes, 58  
 Lime burn, 134  
 Lippitudo (*eversion with rawness of the edge of the lid, usually the result of severe ophthalmia tarsi*), 54  
 Local irritants causing ophthalmia, 72  
 Locomotor ataxy, cycloplegia, 350  
     diplopia, 350  
     iridoplegia, 350  
     optic atrophy, 228, 350  
 Lupus conjunctiva, 237  
     eyelids, 59  
 Lymphatic cysts of conjunctiva, 238
- M**ACULA, halo round, 172  
     lutea, 45, 171  
 Malarial retinitis, 336  
 Malignant tumors (*see Tumors*).  
 Malingering, 235  
 Measles, disease from, 336  
 Megrim, eye symptoms, 345  
 Meibomian concretion, 57  
     cyst, 56  
     stye, 55  
 Membranous ophthalmia, 72  
 Meningitic choroiditis, 337  
 Meningitis, epidemic cerebro-spinal, disease in, 337  
     neuritis in, 347  
     recovery with optic atrophy, 347
- Meningitis, syphilitic, 333, 347  
     tubercular, 342, 348  
 Metrical scale, 29  
 Milium, 58  
 Mobility of eye, examination, 18  
 Molluscum contagiosum, 57  
 Moon blindness, 189  
 Mucocele (*chronic inflammation and distension of lachrymal sac*), 64  
 Muscæ volitantes (*small moving specks in the visual field, most troublesome when looking at bright objects. Probably indicate minute and varying opacities in the vitreous, and are very seldom of any real importance*), 252  
 Mydriasis (*persistent dilatation of pupil*), 26  
     from blow, 132  
     paralytic, 289, 290  
 Myopia, 250  
     choroidal changes, 166  
     hemorrhage, 224  
     from conical cornea, 260  
     incipient cataract, 260  
 Myopic crescent, 254  
 Myosis (*persistent contraction of pupil*), 26  
     paralytic, 290
- N**ÆVUS of eyelids, 236  
     Near point, 30, 251  
 Nebula (*a faint, localized opacity of cornea, usually employed only for old opacities. If the whole cornea be so affected, it is called nebulous*).  
 Neuralgia preceding glaucoma, 210, 345  
     neuritis, 345  
     dimness of sight in, 346  
 Neuritis, optic, appearances, 220  
     atrophy after, 221, 228  
     causation, 218, 223, 346  
     from cerebritis, 348  
         intracranial tumor, 347  
         lead, 225, 337  
         meningitis, 223, 347  
         orbital disease, 224

- Neuritis from other causes, 224  
 syphilis, 180, 225, 333  
 peripheral, 225, 232  
 recovery from, 221, 222  
 retrobulbar, 225, 232  
 sight in, 222  
 with retinitis, 170, 225
- Neuro-retinitis in intracranial disease, 224  
 in kidney disease, 224
- New growths, 236
- Night-blindness, 187, 189
- Nitrate of silver, in ophthalmia, 69, 70, 74, 77  
 stain of conjunctiva, 104  
 in ulcers of cornea, 91
- Node, orbital, 244
- Nystagmus (*rapid small oscillatory movements of eyeball, involuntary or but slightly under control*), 293  
 disseminated sclerosis, 350  
 miner's, 293
- O**BLIQUE illumination, 35  
 Occlusion of pupil, 109
- Onyx (*accumulation of pus in the layers of the cornea; should be restricted to cases where pus has sunk to lowest part of cornea*), 89
- Opaque nerve fibres, 172
- Operations, 294  
 for artificial pupil, 313, 314  
 abscission of eye, 309  
 canthoplasty, 299  
 conical cornea, 312  
 division of canthus, 299  
 distended frontal sinus, 299  
 entropion, organic, 296  
 spasmodic, 295  
 epilation, 294  
 eversion of eyelid, 294  
 excision of eyeball, 308  
 cataract, 151, 319, 322  
 after treatment, 325  
 extraction, 319  
 iridectomy in, 321  
 needle, 327  
 secondary operations, 154, 326
- Operations for cataract, solution, 327  
 suction, 328  
 on cornea, 310  
 corneal section, 311  
 eyelids, 294  
 for foreign body on cornea, 310  
 inspection of cornea in photophobia, 295  
 for iridectomy, 315  
 iridodesis, 314  
 iridotomy, 315, 327  
 on iris, 313  
 for paracentesis of anterior chamber, 311  
 lachrymal, 299  
 for lachrymal abscess, 299  
 slitting canaliculus, 299  
 lachrymal stricture, 301  
 meibomian cyst, 295  
 ptosis, 298  
 sclerotomy, 318  
 strabismus, 302  
 tenotomy of rectus, 302  
 trichiasis, 296  
 readjustment of rectus, 306  
 Saemisch's, 311
- Ophthalmia, 66  
 catarrhal, 71  
 diphtheritic, 72  
 after exanthems, 71  
 gonorrhœal, 76  
 granular, 74  
 from irritants, 72  
 after measles, 71  
 membranous, 72  
 mucopurulent, 70, 71  
 neonatorum, 67  
 phlyctenular, 85  
 purulent, 67  
 rheumatic, 344  
 tarsi, 53
- Ophthalmitis, sympathetic, 121, 138
- Ophthalmoplegia externa, 290  
 interna, 291
- Ophthalmoscope, 37, 39 (*foot-note*), 50 (*footnote*).
- Ophthalmoscopic examination, 36

- Optic atrophy (*see Atrophy*).  
axis, 249  
disk, in health, 43, 51  
nerve, diseases, 217  
disease from syphilis, 333  
infection by tumor, 247  
pathological changes, 218  
neuritis (*see Neuritis*).  
papilla, 43  
Optical centre of eye, 249  
Orbit, abscess, 128, 242  
cellulitis, 128, 352  
foreign body, 129  
hydatid, 242  
node, 244  
tumors (*see Tumor*).  
wound, 241
- P**ANNUS (*extensive superficial vascularity of cornea*).  
phlyctenular, 86  
from granular lids, 80, 81, 100  
Papillitis (*inflammation of optic disk*), *see Neuritis*.  
Papillo-retinitis (*see Neuro-retinitis*).  
Paracentesis, for corneal ulcer, 94  
glaucoma, 215  
Paralysis of external ocular muscles, 281, 291, 349  
internal ocular muscles, 291  
(*see also Pupil, Cycloplegia, and Iridoplegia*)  
fifth nerve, 210, 351  
fourth nerve (superior oblique), 287  
sixth nerve (external rectus), 286  
third nerve, 288, 350, 346 (*see also Ptosis*).  
facial nerve, 62, 351  
sympathetic nerve, 22, 351  
rheumatic, 292  
of iris (*see Iridoplegia*).  
ciliary muscle (*see Cycloplegia*).  
*Pediculus pubis*, 58  
Perimeter, 28  
Peritomy, 80
- Pernicious anaemia, retinitis, 341  
Phlyctenular ophthalmia, 85  
ulcer, 86  
pannus, 86  
Phlycténule (*a pustule or vesicle on conjunctiva or cornea; applied also to the early (papular) and late (ulcerative) stages of such pustules*), severe forms of, 86  
Photophobia (*intolerance of light*)  
in corneal ulcer, 83, 85 (*see also Blepharospasm and Astenopia*).  
in iritis, 105  
in keratitis, 99, 117  
in retinal hyperesthesia, 190  
Physiological cup, 44  
Pinguecula, 237  
Pigment, choroidal (*see Choroid*).  
in retina, 160, 165, 176, 189  
Plastic iritis, 332  
Polyopia (*seeing several images of the same object*), monocular, 15  
Preliminary iridectomy, 322  
Presbyopia, 278  
symptoms of glaucoma, 207  
Primary optic atrophy (*see Atrophy*).  
Prismatic spectacles, 260, 280  
Prisms, action, 34  
Progressive optic atrophy (*see Atrophy*).  
Prolapse of iris (*protrusion or inclusion of iris in a perforating wound of cornea*), 154  
Proptosis (*protrusion of eyeball*), 21  
in orbital disease, 61, 128, 240, 241  
Pterygium, 237  
Ptosis (*falling of the upper eyelid*),  
congenital, 60  
from below, 128  
paralytic, 288, 346  
Punctum proximum (*see Near point*).  
remotum (*see Far point*).  
Pulsation, retinal, in aortic disease, 341  
glaucoma, 202, 341

Pupil (*see also Iris, Synechia*).  
 why black, 37  
 examination of, 25  
 excluded, 108  
 occluded, 109  
 in optic atrophy, 228  
 neuritis, 225  
 toxic amaurosis, 334  
 spinal disease, 350  
 general paralysis of insane, 350  
 iridoplegia, 290  
 paralysis of third nerve, 290  
 Pupillary membrane, 114  
 Purpura, retinal hemorrhage, 337  
 Purulent ophthalmia, 67  
 Pustular ophthalmia, 85  
 Pyramidal cataract, 142

## Q

**Q**UININE amblyopia, 339

**R**ECURRENT vascular ulcer, 86  
 Refraction of eye, normal, 49, 249  
 ophthalmoscopic measurement, 47, 49  
 errors of, 248  
 Relapsing fever, disease from, 336  
 Retina, atrophy, varieties of, 177  
 bloodvessels, 44, 45, 173  
 congestion, 173  
 diseases of, 170  
 appearances in disease, 173  
 health, 44, 45, 170  
 detachment (separation), 131, 177, 199  
 in disease of choroid, 156  
 disk, 177  
 embolism of, 184  
 functional diseases, 189  
 glioma, 244  
 simulated, 245  
 hyperæsthesia, 124  
 hemorrhage, 175, 184, 337 (*see also Retinitis*).  
 pigmentation, 160, 165, 176, 189  
 concussion, 133

Retinal image, size in hypermetropia, 263  
 in myopia, 251  
 Retinitis (*see Neuro-retinitis*), albuminuric, 181, 339  
*apoplectica*, 184  
*haemorrhagica*, 183  
*pigmentosa*, 187  
*syphilitic*, 179, 332  
 malarial, 336  
 lead, 337  
 renal (*see Albuminuric*).  
 diabetic, 340  
 leucocythaemic, 340  
 in pernicious anaemia, 341  
 Retro-bulbar neuritis, 225, 232  
 Rheumatic eye diseases, 111, 342, 344  
 Rupture of choroid, 131, 163  
 eyeball, 130  
 Rodent cancer, 58

**S**AGO-GRAIN granulations, 75  
 Saemisch's operation, 94, 311  
 Sarcoma, choroid, 245  
 iris, 247  
 sclerotic, 239  
 Scarlet fever, diseases from, 334  
 Scarring from granular ophthalmia, 75  
 purulent ophthalmia, 68  
 Sclerotomy, 211  
 Scotoma (*a defective or blind patch in the field of vision, caused by localized opacity of media, disease of fundus or optic nerve*).  
 central, 233  
 flitting, 345  
 Scurvy, retinal hemorrhage, 337  
 Secondary keratitis, 101  
 cataract, 143  
 operations for cataract, 154, 327  
 glaucoma, 200, 215  
 squint, 19, 289  
 Senile changes in lens, 140  
 choroid, 157, 164, 167  
 cornea, 103  
 Serpiginous ulcer of cornea, 87

- Seton, 90, 92  
 Short sight, 251  
 Sight (*see also Visual field*),  
     acuteness, testing, 30  
     in optic neuritis, 222  
     atrophy, 227  
     after cataract operation, 154  
 Smallpox, eye diseases, 111, 334  
 Snow-blindness, 190  
 Spasm of accommodation, 252  
 Sparkling synchysis, 198  
 Spectacles, numeration, 29  
     in hypermetropia, 266  
     myopia, 257, 259  
     presbyopia, 280  
     astigmatism, 277  
     unequal eyes, 277  
 prismatic, 260  
 Spinal cord eye diseases, 229,  
     349, 350  
 Squint, (*see Strabismus*).  
 Staphyloma (*a localized protru-*  
*sion of any part of the sclerotic*  
*or cornea; not applied to swell-*  
*ings caused by thickening or*  
*tumor*).  
     anterior, 117  
     ciliary, 118  
     posterior, 254  
 Steamy cornea, 82  
*Stillicidium lachrymarum*, 62  
 Strabismus (squint), 19, 264,  
     281, 349 (*see also Paralysis*).  
     alternating, 265  
     concomitant, 265  
     convergent, 264  
     divergent, 284, 285  
     in hypermetropia, 264  
         myopia, 252  
     periodic, 265  
     paralytic, 285  
     causes of, 284  
     examination for, 19  
     primary, 20, 289  
     secondary, 20, 289  
 Stricture of nasal duct, 63  
 Strumous eye diseases, 344  
 Sty, 55  
 Suppression of retinal image,  
     231, 283  
 Swollen disk, 219
- Sycosis tarsi*, 43  
*Symblepharon* (*adhesion of eyelid*  
*to globe; strictly adhesion between*  
*palpebral and ocular conjunctiva*),  
     134  
 Sympathetic iritis, 111 (*see Sym-*  
*pathetic ophthalmitis*).  
 Sympathetic nerve, paralysis,  
     22, 351  
     irritation, 121, 123, 138  
     ophthalmitis or ophthalmia,  
         121, 143  
 Symptoms, leading, in eye dis-  
     ease, 13  
 Syndectomy (*see Peritomy*).  
 Synechia (*adhesion of the iris*).  
     anterior (*iris adherent to cornea*),  
         136, 216  
     causing glaucoma, 110, 216  
     posterior (*iris adherent to cap-*  
*sule of lens*), 105, 108, 110  
         (*see Iritis and Pupil*).  
 Syphilis, acquired, eye diseases,  
     331  
     hereditary, eye diseases, 333  
     optic neuritis, 180, 225, 333  
         atrophy, 333  
 Syphilitic choroiditis, 162, 164,  
     332  
     brain disease, 346  
     cyclitis, 120  
     iritis, 110, 331  
     keratitis, 95, 332  
     ocular paralysis, 292, 332  
     retinitis, 179, 332  
     ulcers of eyelids, 59, 332  
     infiltration of eyelids, 332  
     orbital disease, 243, 332
- T**AY'S choroiditis, 167  
 Teeth, in lamellar cataract,  
     348  
     in hereditary syphilis, 348  
 Tension of eye, 17  
     diminished, 120  
     in glaucoma, 199  
     iritis, 107  
     paralysis of fifth, 210  
 Testing acuteness of sight, 30  
*Tinea tarsi*, 43

- Tobacco amblyopia, 233, 234, 338  
 Toxic amaurosis, 334, 337  
 Trachoma (*granular ophthalmia*), 74  
 Transverse opacity of cornea, 103  
 Traumatic cyclitis, 121  
     iritis, 111  
     cataract, 136, 149  
 Tremulous iris, 131  
 Trephining sclerotic, 212  
 Trichiasis (*irregular growth of eyelashes, some of them rubbing against the cornea*), 80  
 Tubercl<sup>e</sup> of choroid, 162, 247, 342  
 Tuberculosis, disease in, 342  
 Tumors, 236  
     cerebral, disease from, 346  
     intraocular, 244  
     of eyelids, 56, 236  
     of front of eyeball, 237  
     of orbit, solid, 243  
         pulsating, 241  
         fluctuating and cystic, 239, 242  
  
**U**Lcers of cornea, 84  
     of eyelids, 58  
 Undiscovered blindness of one eye, 14, 232  
 Unequal refraction in the two eyes, 277  
 Uræmic amaurosis, 334
- V**ASCULAR cornea (*see Keratitis, Pannus, Ulcers*).  
 Vesicular granulations, 75  
 Vision (*see Sight*).  
 Visual angle, 32  
     axis (*see also Optic axis*), 249, 281  
 field, 27  
     in glaucoma, 202  
     in optic atrophy, 227  
 line, 281  
 Vitreous, cholesterine, 197  
     disease of, 173, 195, 197  
     examination of, 47  
 hemorrhage, traumatic, 198  
     spontaneous, 198  
 inflammation, 165, 198, 199  
 diseased in glaucoma, 199  
     in myopia, 198, 255  
     in choroiditis, 165, 199
- W**ART, conjunctival, 237  
     marginal of lid, 56, 236  
 Waxy disk, 177, 187  
 Woolly disk, 221  
 Wounds of eyeball, 135  
     eyelids, 129  
     orbit, 129  
 Whooping-cough, diseases from, 336
- X**ANTHELASMA, 58
- Y**ELLOW spot, 171



## STUDENTS' TEXT-BOOKS.

FOSTER'S TEXT BOOK OF PHYSIOLOGY. Third and revised edition. In one 12mo. volume. With many illustrations. (*Shortly.*)

BARNES' MANUAL OF MIDWIFERY FOR MIDWIVES. In one neat royal 12mo. volume of 200 pages, with 50 illustrations; cloth, \$1 25. (*Just Ready.*)

FARQUHARSON'S GUIDE TO THERAPEUTICS AND MATERIA MEDICA. Second American edition, revised by the author. Enlarged and adapted to the U. S. Pharmacopœia, by FRANK WOODBURY, M. D., Physician to the German Hospital, Philadelphia. In one handsome 12mo. volume of 498 pages; cloth, \$2 25. (*Now Ready.*)

FINLAYSON'S CLINICAL MANUAL FOR THE STUDY OF MEDICAL CASES. For the use of Students and Practitioners of Medicine. In one handsome 12mo. volume of about 550 pages, with 85 illustrations; cloth, \$2 63. (*Just Issued.*)

FENWICK'S STUDENT'S GUIDE TO MEDICAL DIAGNOSIS. From the third revised and enlarged English edition, with eighty four illustrations on wood. In one very handsome royal 12mo. volume; cloth, \$2 25. (*Just Issued.*)

ATTFIELD'S CHEMISTRY; GENERAL, MEDICAL, AND PHARMACEUTICAL. Including the Chemistry of the U. S. Pharmacopœia. A Manual of the General Principles of the Science, and their applications in Medicine and Pharmacy. Eighth edition, revised by the author. In one very handsome 12mo. volume of over 700 pages, with many illustrations: cloth, \$2 50; leather, \$3. (*Now Ready.*)

STIMSON'S MANUAL OF OPERATIVE SURGERY. In one very handsome royal 12mo. volume of about 500 pages. With 332 illustrations; cloth, \$2 50. (*Now Ready.*)

HARTSHORNE'S ESSENTIALS OF THE PRINCIPLES AND PRACTICE OF MEDICINE. A Handbook for Students and Practitioners. Fourth edition, thoroughly revised. In one handsome royal 12mo. volume of 548 pages, with 100 illustrations; cloth, \$2 63; leather, \$2 88. (*Lately Issued.*)

### BY THE SAME AUTHOR.

HARTSHORNE'S CONSPECTUS OF THE MEDICAL SCIENCES; containing Handbooks on Anatomy, Physiology, Chemistry, Materia Medica, Practical Medicine, Surgery, and Obstetrics. Second edition, thoroughly revised and improved. In one large royal 12mo. volume of more than 1000 closely printed pages, with 477 illustrations on wood. Cloth, \$4 25; leather, \$5. (*Lately Issued.*)

MORRIS ON SKIN DISEASES; INCLUDING THEIR DEFINITION, SYMPTOMS, DIAGNOSIS, PROGNOSIS, MORBID ANATOMY, AND TREATMENT. A Manual for Students and Practitioners. In one 12mo. volume of over 300 pages. (*Shortly.*)

SEILER'S HANDBOOK OF DIAGNOSIS AND TREATMENT OF DISEASES OF THE THROAT AND NASAL CAVITIES. In one handsome royal 12mo. volume of 156 pages, with 35 illustrations. Cloth, \$1. (*Now Ready.*)

FLINT'S MANUAL OF PERCUSSION AND AUSCULTATION, OF THE PHYSICAL DIAGNOSIS OF THE DISEASES OF THE LUNGS AND HEART, AND OF THORACIC ANEURISM. In one handsome royal 12mo. volume of 255 pages; cloth, \$1 75. (*Lately Issued.*)

HENRY C. LEA—Philadelphia.

# THE NATIONAL DISPENSATORY:

CONTAINING THE NATURAL HISTORY, CHEMISTRY, PHARMACY, ACTIONS AND USES OF MEDICINES, including those recognized in the Pharmacopœias of the United States, Great Britain, and Germany, with numerous references to the French Codex. Second edition, thoroughly revised, with numerous additions. By ALFRED STILLE, M.D., LL.D., Prof. of Theory and Practice of Med. and of Clinical Med. in the Univ. of Pennsylvania, etc., and JOHN M. MAISCH, Ph.D., Prof. of Mat Med. and Bot. in the Phil. College of Pharm., Sec. to the Am. Pharm. Association. In one very handsome octavo volume of sixteen hundred and ninety-two closely printed pages, with two hundred and thirty nine illustrations; extra cloth, \$8 75; leather, raised bands, \$7 50.

This evidence of success, seldom paralleled, shows clearly how well the authors have met the existing needs of the pharmaceutical and medical professions. Gratifying as it must be to them, they have embraced the opportunity offered for a thorough revision of the whole work, striving to embrace within it all that might have been omitted in the former edition, and all that has newly appeared of sufficient importance during the time of its collaboration, and the short interval elapsed since the previous publication. After having gone carefully through the volume, we must admit that the authors have labored faithfully, and with success, in maintaining the high character of their work as a compendium meeting the requirements of the day, to which one can safely turn in quest of the latest information concerning everything worthy of notice in connection with Pharmacy, Materia Medica, and Therapeutics.—*Am. Journ. of Pharm.*, Nov. 1879.

This is a great work by two of the ablest writers on Materia Medica in America. The authors have produced a work which, for accuracy and comprehensiveness, is unsurpassed by any work on the subject. There is no book in the English language which contains so much valuable information on the various articles of the materia medica. The work has cost the authors years of laborious study, but they have succeeded in producing a dispensatory which is not only *national*, but will be a lasting memorial of the learning and ability of the authors who produced it.—*Edinburgh Med. Journal*, Nov. 1879.

The general arrangements, the excellent manner in which the individual articles are presented, the eminently practical character, together with the positiveness of expression in the therapeutical indications of special remedies, the adoption of the metric system of doses, and the fact that it is for the most part abreast with the most recent developments of scientific investigation, all tend to make it the best dispensatory extant.—*New York Medical Journal*, Dec. 1879.

## FLINT'S CLINICAL MEDICINE—Just Ready.

CLINICAL MEDICINE: A Systematic Treatise on the Diagnosis and Treatment of Diseases. By AUSTIN FLINT, M.D., Professor of the Principles and Practice of Medicine and of Clinical Medicine in Bellevue Medical College, N. Y. In one large and handsome octavo volume of 795 pages; cloth, \$4 50; leather, \$5 50.

The author of the above work has anticipated a want long felt by those for whom it was especially written—the clinical student during his pilgrimage, and the busy practitioner. He has given to the medical profession a very necessary and useful work, complete in detail, accurate in observation, brief in statement.—*St. Louis Courier of Med.*, Oct. 1879.

There is every reason to believe that this book will be well received. The active practitioner is frequently in need of some work that will enable him to obtain information in the diagnosis and treatment of cases with comparatively little labor. Dr. Flint has the faculty of expressing himself clearly, and at the same time so concisely as to enable the searcher to traverse the entire ground of his search, and at the same time obtain all that is essential, without plodding through an interminable space.—*N. Y. Med. Jour.*, Nov. 1879.

HENRY C. LEA, Philadelphia.

# CATALOGUE OF BOOKS

PUBLISHED BY

## HENRY C. LEA'S SON & CO.

(LATE HENRY C. LEA.)

The books in the annexed list will be sent by mail, post-paid, to any Post Office in the United States, on receipt of the printed prices. No risks of the mail, however, are assumed, either on money or books. Gentlemen will therefore, in most cases, find it more convenient to deal with the nearest bookseller.

*The publishers would call special attention to a new and finer class of binding, in half Russia, which they have recently introduced to meet the growing demand among the profession for libraries that shall possess attractions as well for the eye as for the mind. None but the best materials are employed in the manufacture, and the very small increase in price over that of sheep places them within the means of all.*

Detailed catalogues furnished or sent free by mail on application. An illustrated catalogue of 64 octavo pages, handsomely printed, mailed on receipt of 10 cents. Address,

HENRY C. LEA'S SON & CO.,  
Nos. 706 and 708 Sansom Street, Philadelphia.

### PERIODICALS,

*Free of Postage.*

**A**MERICAN JOURNAL OF THE MEDICAL SCIENCES. } Edited by I. Minis Hays, M.D., published quarterly, 1150 large 8vo. pages per annum, } For five Dollars per annum, **M**EDICAL NEWS AND ABSTRACT, monthly, 768 large 8vo. pages per annum, } in advance.

*Separate subscription to*

**A**MERICAN JOURNAL OF THE MEDICAL SCIENCES, when not paid for in advance, Five Dollars.

**T**HE MEDICAL NEWS AND ABSTRACT, free of postage, in advance, Two Dollars and a half.

**O**STETRICAL JOURNAL OF GREAT BRITAIN AND IRELAND \$3 00 per annum, in advance. Single Numbers, 25 cents. Is published monthly, each number containing sixty-four octavo pages.

**A**LLEN (HARRISON). A SYSTEM OF HUMAN ANATOMY. WITH AN INTRODUCTORY CHAPTER ON HISTOLOGY, by E. O. Shakespeare, M.D. In one large and handsome quarto vol., with numerous wood-cuts, and several hundred original illustrations on lithographic plates. (*Preparing.*)

**A**SHTON (T. J.) ON THE DISEASES, INJURIES, AND MALFORMATIONS OF THE RECTUM AND ANUS. With remarks on Habitual Constipation. Second American from the fourth London edition, with illustrations. 1 vol. Svo. of about 300 pp. Cloth, \$3 25.

- A SHHURST (JOHN, Jr.) THE PRINCIPLES AND PRACTICE OF SURGERY. FOR THE USE OF STUDENTS AND PRACTITIONERS. Second and revised edition. In 1 large 8vo. vol. of over 1000 pages, containing 542 wood-cuts. Cloth, \$6 00 ; leather, \$7 00 ; very handsome half Russia, \$7 50. (*Now ready.*)
- A TTFIELD (JOHN). CHEMISTRY; GENERAL, MEDICAL, AND PHARMACEUTICAL. Eighth edition, revised by the author. In 1 vol 12mo. of 700 pages, with 87 illustrations. Cloth, \$2.50 ; leather, \$3.00. (*Now ready.*)
- A SHWELL (SAMUEL). A PRACTICAL TREATISE ON THE DISEASES OF WOMEN. Third American from the third London edition. In one 8vo. vol. of 528 pages. Cloth, \$3 50.
- B Rowne (LENNOX). THE THROAT AND ITS DISEASES. With one hundred illustrations in color and fifty wood-cuts. In one handsome imp. 8vo. vol., cloth, \$5.00. (*Just issued.*)
- B Rowne (EDGAR A.) HOW TO USE THE OPHTHALMOSCOPE. Elementary instruction in Ophthalmoscopy for the Use of Students. In one small 12mo. vol., many illust. Cloth, \$1. (*Just issued.*)
- B LOXAM (C. L.) CHEMISTRY, INORGANIC AND ORGANIC. With Experiments. In one handsome octavo volume of 700 pages, with 300 illustrations. Cloth, \$4 00 ; leather, \$5 00.
- B RINTON (WILLIAM). LECTURES ON THE DISEASES OF THE STOMACH. From the second London ed. 1 vol. 8vo. Cloth, \$3 25.
- B ASHAM (W. R.) RENAL DISEASES; A CLINICAL GUIDE TO THEIR DIAGNOSIS AND TREATMENT. With illustrations. 1 vol. 12mo. Cloth, \$2 00
- B UMSTEAD (F. J.) THE PATHOLOGY AND TREATMENT OF VENEREAL DISEASES. Fourth edition, revised and enlarged, with the co-operation of R. W. Taylor, M.D. 1 vol. 8vo., of 835 pages, with 138 illustrations. Cloth, \$4 75 ; leather, \$5 75. (*Just ready.*)  
— AND CULLERIER'S ATLAS OF VENEREAL. See "CULLERIER."
- B ARLOW (GEORGE H.) A MANUAL OF THE PRACTICE OF MEDICINE. 1 vol. 8vo., of over 60 pages. Cloth, \$2 50.
- B RISTOWE (JOHN SYER). A TREATISE OF THE PRACTICE OF MEDICINE. Second American edition, revised by the author. Edited with additions by James H. Hutchinson, M.D. In one handsome 8vo. volume of nearly 1200 pages. Cloth, \$5 00 : leather, \$6 00 ; very handsome half Russia, \$6 50. (*Just ready.*)
- B OWMAN (JOHN E.) INTRODUCTION TO PRACTICAL CHEMISTRY, INCLUDING ANALYSIS. Sixth American, from the sixth London edition, with numerous illustrations. 1 vol. 12mo. of 350 pages. Cloth, \$2 25.
- B ELLAMY'S MANUAL OF SURGICAL ANATOMY. With numerous illustrations. In one royal 12mo. vol. Cloth, \$2 25. (*Lately issued.*)
- B AIRD (ROBERT). IMPRESSIONS AND EXPERIENCES OF THE WEST INDIES. 1 vol. royal 12mo. Cloth, 75 cents.
- B RYANT (THOMAS). THE PRACTICE OF SURGERY. Second Am. from Second English Edition. In one handsome 8vo. vol. of over 1000 pp , with 672 illust. Cloth, \$6.00 ; leather, \$7.00. (*Now ready.*)
- B ARNES (ROBERT). A PRACTICAL TREATISE ON THE DISEASES OF WOMEN. Second American, from Second English Edn. In one handsome 8vo. vol. of about 784 pages, with 181 illustrations. cloth, \$4 50 ; leather, \$5 50 ; very handsome half Russia, \$6 00. (*Just issued.*)
- B AKTHOLOW (ROBERTS). A PRACTICAL TREATISE ON ELECTRICITY as applied to the Practice of Medicine. In one 8vo. vol. of about 450 pages. (*In press.*)

- B**ARNES (FANCOURT). A MANUAL OF MIDWIFERY FOR MIDLIVES. In one neat royal 12mo. vol., with numerous illustrations. Cloth, \$1 25. (*Now Ready.*)
- B**URNETT (CHARLES H.). THE EAR: ITS ANATOMY, PHYSIOLOGY, AND DISEASES. A Practical Treatise for the Use of Students and Practitioners. In one handsome 8vo. vol. of 615 pp., with 87 illustrations. Cloth, \$4 50; leather, \$5 50; very handsome half Russia, \$6.
- B**LANDFORD (G. FIELDING). INSANITY AND ITS TREATMENT. With an Appendix of the laws in force in the United States on the Confinement of the Insane, by Dr. Isaac Ray. In one handsome 8vo. vol., of 471 pages. Cloth, \$3 25.
- C**HARCOT (J. M.). LECTURES ON THE NERVOUSSYSTEM. 1 vol. 8vo. of 288 pages, with illustrations. Cloth, \$1 75. (*Now ready.*)
- C**LASSEN'S QUANTITATIVE ANALYSIS. Translated by Edgar F. Smith, Ph.D. In one handsome 12mo. vol. cloth, \$2. (*Just issued.*)
- C**ARTER (R. BRUDENELL). A PRACTICAL TREATISE ON DISEASES OF THE EYE. With additions and test-types, by John Green, M.D. In one handsome 8vo. vol. of about 500 pages, with 124 illustrations. Cloth, \$3 75.
- C**HAMBERS (T. K.). A MANUAL OF DIET IN HEALTH AND DISEASE. In one handsome octavo volume of 310 pages. Cloth, \$2 75.
- C**OOPER (B. B.). LECTURES ON THE PRINCIPLES AND PRACTICE OF SURGERY. In one large 8vo. vol. of 750 pages. Cloth, \$2 00.
- C**ARPENTER (WM. B.). PRINCIPLES OF HUMAN PHYSIOLOGY. A new American, from the Eighth English Edition. In one large vol. 8vo., of 1083 pages. With 373 illustrations. Cloth, \$5 50; leather, raised bands, \$6 50; very handsome half Russia, \$7. (*Lately issued.*)
- PRIZE ESSAY ON THE USE OF ALCOHOLIC LIQUORS IN HEALTH AND DISEASE. New Edition, with a Preface by D. F. Condie, M.D. 1 vol. 12mo. of 178 pages. Cloth, 60 cents.
- C**LELAND (JOHN). A DIRECTORY FOR THE DISSECTION OF THE HUMAN BODY. In one small royal 12mo. vol. Cloth, \$1 25.
- C**ENTURY OF AMERICAN MEDICINE.—A HISTORY OF MEDICINE IN AMERICA, 1776–1876. In one royal 12mo. vol. of 366 pages. Cloth \$2 25.
- C**HURCHILL (FLEETWOOD). ON THE THEORY AND PRACTICE OF MIDWIFERY. With notes and additions by D. Francis Condie, M.D. With about 200 illustrations. In one handsome 8vo. vol. of nearly 700 pages. Cloth, \$4; leather, \$5.
- ESSAYS ON THE PUERPERAL FEVER, AND OTHER DISEASES PECULIAR TO WOMEN. In one neat octavo vol. of about 450 pages. Cloth, \$2 50.
- C**HADWICK (JAMES R.). A MANUAL OF THE DISEASES PECULIAR TO WOMEN. In one neat royal 12mo. vol. With illustrations. (*Preparing.*)
- C**ORNIL (V.), AND RANVIER (L.). MANUAL OF PATHOLOGICAL HISTOLOGY. Translated, with Notes and Additions, by E. O. Shakespeare and Henry C. Simes, M.D. In one vol. 8vo. of 784 pp., with 360 illus. Cloth, \$5 50; leather, \$6 50; very handsome half Russia, \$7. (*Just ready.*)
- C**ONDIE (D. FRANCIS). A PRACTICAL TREATISE ON THE DISEASES OF CHILDREN. Sixth edition, revised and enlarged. In one large 8vo. vol. of 800 pages. Cloth, \$5 25; leather, \$6 25.

- CLOWES (FRANK).** AN ELEMENTARY TREATISE ON PRACTICAL CHEMISTRY AND QUALITATIVE INORGANIC ANALYSIS. From the Second Eng. Ed. In one 12mo. vol. Cloth, \$2 50.
- GULLERIER (A.)** AN ATLAS OF VENEREAL DISEASES. Translated and edited by FREEMAN J. BUMSTEAD, M.D. A large imperial quarto volume, with 26 plates containing about 150 figures, beautifully colored, many of them the size of life. In one vol., strongly bound in cloth, \$17.
- Same work, in five parts, paper covers, for mailing, \$3 per part.
- CYCLOPEDIA OF PRACTICAL MEDICINE.** By Dunglison, Forbes, Tweedie, and Conolly. In four large super-royal octavo volumes, of 3254 double-columned pages, leather, raised bands, \$15. Cloth, \$11.
- CHRISTISON & GRIFFITH'S DISPENSATORY.** 1 vol., cloth, \$4.
- CAMPBELL'S LIVES OF LORDS KENYON, ELLENBOROUGH, AND TENTERDEN.** Being the third volume of "Campbell's Lives of the Chief Justices of England." In one crown octavo vol. Cloth, \$2.
- DALTON (J. C.)** A TREATISE ON HUMAN PHYSIOLOGY. Sixth edition, thoroughly revised, and greatly enlarged and improved, with 316 illustrations. In one very handsome 8vo. vol. of 830 pp. Cloth, \$5 50; leather, \$6 50; very handsome half Russia, \$7.
- DUNCAN (J. MATTHEWS)** CLINICAL LECTURES ON THE DISEASES OF WOMEN. Delivered in St. Bartholomew's Hospital. In one neat 8vo. volume. Cloth, \$1 50. (*Just ready.*)
- DAVIS (F. H.)** LECTURES ON CLINICAL MEDICINE. Second edition, revised and enlarged. In one 12mo. vol. Cloth, \$1 75.
- DON QUIXOTE DE LA MANCHA.** Illustrated edition. In two handsome vols. crown 8vo. Cloth, \$2 50; half morocco, \$3 70.
- DEWEES (W. P.)** A TREATISE ON THE DISEASES OF FEMALES. With illustrations. In one 8vo. vol. of 536 pages. Cloth, \$3.
- DRUITT (ROBERT).** THE PRINCIPLES AND PRACTICE OF MODERN SURGERY. A revised American, from the eighth London edition. Illustrated with 432 wood engravings. In one 8vo. vol. of nearly 700 pages. Cloth, \$4; leather, \$5.
- DUNGLISON (ROBLEY).** MEDICAL LEXICON; a Dictionary of Medical Science. Containing a concise explanation of the various subjects and terms of Anatomy, Physiology, Pathology, Hygiene, Therapeutics, Pharmacology, Pharmacy, Surgery, Obstetrics, Medical Jurisprudence, and Dentistry. Notices of Climate and of Mineral Waters; Formulae for Officinal, Empirical, and Dietetic Preparations, with the accentuation and Etymology of the Terms, and the French and other Synonyms. In one very large royal 8vo. vol. New edition. Cloth, \$6 50; leather, \$7 50; very handsome half Russia, \$8.
- DE LA BECHE'S GEOLOGICAL OBSERVER.** In one large 8vo. vol. of 700 pages, with 300 illustrations. Cloth, \$4.
- DANA (JAMES D.)** THE STRUCTURE AND CLASSIFICATION OF ZOOPHYTES. With illust. on wood. In one imp. 4to. vol. Cloth, \$4.
- ELLIS (GEORGE Viner).** DEMONSTRATIONS IN ANATOMY. Being a Guide to the Knowledge of the Human Body by Dissection. From the eighth and revised English edition. Illustrated by 248 engravings on wood. In one very handsome 8vo. vol. of over 700 pp. Cloth, \$4 25; leather, \$5 25. (*Now Ready.*)
- EMMET (THOMAS ADDIS).** THE PRINCIPLES AND PRACTICE OF GYNÆCOLOGY, for the use of Students and Practitioners. Second edition, enlarged and revised. In one large 8vo. vol. of 875 pp., with 135 original illustrations. Cloth, \$5; leather, \$6; very handsome half Russia, \$6 50. (*Just ready.*)

- E**RICHSEN (JOHN E.). THE SCIENCE AND ART OF SURGERY. A new and improved American, from the Seventh enlarged and revised London edition. Revised by the Author. Illustrated with 863 engravings on wood. In two large 8vo. vols. Cloth, \$8 50; leather, raised bands, \$10 50; very handsome half Russia, \$11 50. (*Just issued.*)
- F**OSTER (MICHAEL). TEXT-BOOK OF PHYSIOLOGY. A new American, from the last English edition. Edited, with notes and additions, by Edward T. Reichart, M.D. In one handsome 12mo. vol. of 1030 pp., with 259 illus. Cloth, \$1 50; leather, \$2 00. (*Just ready.*)
- THE SAME. English Student's Edition, without notes or additions. Latest edition. In one small 12mo. vol. of 804 pages, with 72 illustrations. Cloth, 75 cents.
- F**INLAYSON (JAMES). CLINICAL MANUAL FOR THE STUDY OF MEDICAL CASES. In one handsome 8vo. vol. with numerous illustrations. Cloth, \$2 63. (*Just ready.*)
- F**OATHERGILL'S PRACTITIONER'S HANDBOOK OF TREATMENT. Second edition, revised and enlarged. In one very neat octavo volume of about 650 pp. Cloth, \$4 00; very handsome half Russia, \$5 50. (*Just ready.*)
- ON THE ANTAGONISM OF THERAPEUTIC AGENTS. In one neat 12mo. vol. of about 200 pages. Cloth, \$1. (*Just issued.*)
- F**ARQUHARSON (ROBERT). A GUIDE TO THERAPEUTICS. Second American edition, revised by the author. Edited, with additions, embracing the U. S. Pharmacopœia, by Frank Woodbury, M.D. In one neat royal 12mo. volume. Cloth, \$2 25. (*Now Ready.*)
- F**ENWICK (SAMUEL). THE STUDENTS' GUIDE TO MEDICAL DIAGNOSIS. From the Third Revised and Enlarged London Edition. In one vol. royal 12mo. Cloth, \$2 25.
- F**OX (TILBURY). EPITOME OF SKIN DISEASES, with Formulae for Students and Practitioners. Second Am. Edition, revised by the author. In one small 12mo. vol. Cloth, \$1 38. (*Now ready.*)
- F**LINT (AUSTIN). A TREATISE ON THE PRINCIPLES AND PRACTICE OF MEDICINE. Fifth edition, thoroughly revised and much improved. In one large 8vo. volume of about 1100 pages. (*In press.*)
- CLINICAL MEDICINE. A SYSTEMATIC TREATISE ON THE DIAGNOSIS AND TREATMENT OF DISEASE. Designed for Students and Practitioners of Medicine. In one handsome 8vo. vol. of about 900 pages. Cloth, \$4 50; leather, \$5 50; very handsome half Russia, \$6 00. (*Just ready.*)
- A MANUAL OF PERCUSSION AND AUSCULTATION; of the Physical Diagnosis of Diseases of the Lungs and Heart, and of Thoracic Aneurism. Second edition, revised and enlarged. In one handsome royal 12mo. volume. Cloth, \$1 63.
- MEDICAL ESSAYS. In one neat 12mo. volume. Cloth, \$1 38.
- A PRACTICAL TREATISE ON THE PHYSICAL EXPLORATION OF THE CHEST, AND THE DIAGNOSIS OF DISEASES AFFECTING THE RESPIRATORY ORGANS. Second and revised edition. One 8vo. vol. of 595 pages. Cloth, \$4 50.
- A PRACTICAL TREATISE ON THE DIAGNOSIS AND TREATMENT OF DISEASES OF THE HEART. Second edition, enlarged. In one neat 8vo. vol. of over 500 pages, \$4 00.
- ON PHthisis: ITS MORBID ANATOMY, ETIOLOGY, ETC., in a series of Clinical Lectures. A new work. In one handsome 8vo. volume. Cloth, \$3 50.

- F**OWNES (GEORGE). A MANUAL OF ELEMENTARY CHEMISTRY. A new American, from the enlarged English edition. In one royal 12mo. vol. of over 1000 pages, with 177 illustrations, and one colored plate. Cloth, \$2 75; leather, \$3 25. (*Just issued.*)
- F**ULLER (HENRY). ON DISEASES OF THE LUNGS AND AIR PASSAGES. Their Pathology, Physical Diagnosis, Symptoms, and Treatment. From the second English edition. In one 8vo vol. of about 500 pages. Cloth, \$3 50.
- G**ALLOWAY (ROBERT). A MANUAL OF QUALITATIVE ANALYSIS. In one 12mo. vol., cloth, \$2 75.
- G**LUGE (GOTTLIEB). ATLAS OF PATHOLOGICAL HISTOLOGY. Translated by Joseph Leidy, M.D., Professor of Anatomy in the University of Pennsylvania, &c. In one vol. imperial quarto, with 320 copperplate figures, plain and colored. Cloth, \$4.
- G**REEN (T. HENRY). AN INTRODUCTION TO PATHOLOGY AND MORBID ANATOMY. Tbird Amer., from the fourth Lond. Ed. In one handsome 8vo. vol., with numerous illust. Cloth, \$2 25. (*Now ready.*)
- G**RAY (HENRY). ANATOMY, DESCRIPTIVE AND SURGICAL. A new American, from the eighth and enlarged London edition. To which is added Holden's 'Landmarks, Medical and Surgical.' In one large imperial 8vo. vol. of nearly 1000 pages, with 522 large and elaborate engravings on wood. Cloth, \$6; leather, \$7; very handsome half Russia, \$7 50. (*Just issued.*)
- G**RENE'S (WILLIAM H.). A MANUAL OF MEDICAL CHEMISTRY. For the Use of Students. Based upon Bowman's Medical Chemistry. In one royal 12mo. vol. of 312 pages, with 72 illustrations. Cloth, \$1 75. (*Just ready.*)
- G**RIFFITH (ROBERT E.). A UNIVERSAL FORMULARY, CONTAINING THE METHODS OF PREPARING AND ADMINISTERING OFFICINAL AND OTHER MEDICINES. Third and Enlarged Edition. Edited by John M. Maisch. In one large 8vo. vol. of 800 pages, double columns. Cloth, \$4 50; leather, \$5 50.
- G**ROSS (SAMUEL D.). A SYSTEM OF SURGERY, PATHOLOGICAL, DIAGNOSTIC, THERAPEUTIC, AND OPERATIVE. Illustrated by 1403 engravings. Fifth edition, revised and improved. In two large imperial 8vo. vols. of over 2200 pages, strongly bound in leather, raised bands, \$15; very handsome half Russia, \$16.
- G**ROSS (SAMUEL D.). A PRACTICAL TREATISE ON THE DISEASES, INJURIES, and MALFORMATIONS of the URINARY BLADDER, the PROSTATE GLAND, and the URETHRA. Third Edition, thoroughly Revised and Condensed, by Samuel W. Gross, M.D. In one handsome octavo volume, with about 200 illus. Cloth, \$4 50. (*Lately issued.*)
- A PRACTICAL TREATISE ON FOREIGN BODIES IN THE AIR PASSAGES. In one 8vo. vol. of 468 pages. Cloth, \$2 75.
- G**IBSON'S INSTITUTES AND PRACTICE OF SURGERY. In two 8vo vols. of about 1000 pages, leather, \$6 50
- H**AMILTON (ALLAN McLANE). NERVOUS DISEASES, THEIR DESCRIPTION AND TREATMENT. In one handsome 8vo vol. of 512 pages, with 53 illustrations. Cloth, \$3 50. (*Just issued.*)
- H**ARTSHORNE (HENRY). ESSENTIALS OF THE PRINCIPLES AND PRACTICE OF MEDICINE. Fourth and revised edition. In one 12mo. vol. Cloth, \$2 63; halfbound, \$2 88. (*Lately issued.*)
- CONSPECTUS OF THE MEDICAL SCIENCES. Comprising Manuals of Anatomy, Physiology, Chemistry, Materia Medica, Practice of Medicine, Surgery, and Obstetrics. Second Edition. In one royal 12mo. volume of over 1000 pages, with 477 illustrations. Strongly bound in leather, \$5 00; cloth, \$4 25. (*Lately issued.*)
- A HANDBOOK OF ANATOMY AND PHYSIOLOGY. In one neat royal 12mo. volume, with many illustrations. Cloth, \$1 75.

**H**EATH (CHRISTOPHER). PRACTICAL ANATOMY; A MANUAL OF DISSECTIONS. With additions, by W. W. Keen, M. D. In 1 volume; with 247 illustrations. Cloth, \$3 50; leather, \$4.

**H**ABERSHON (S. O.). ON THE DISEASES OF THE ABDOMEN. Second American, from the third English edition. In one handsome 8vo. volume of over 500 pages, with illustrations. Cloth, \$3.50. (*Now ready.*)

**H**OLMES (TIMOTHY). SURGERY, ITS PRINCIPLES AND PRACTICE. In one handsome 8vo. volume of 1000 pages, with 411 illustrations. Cloth, \$6; leather, with raised bands, \$7; very handsome half Russia, \$7 50. (*Lately issued.*)

**H**AMILTON (FRANK H.). A PRACTICAL TREATISE ON FRACTURES AND DISLOCATIONS. Sixth edition, thoroughly revised. In one handsome 8vo. vol. of over 900 pages, with 352 illustrations. (*Nearly ready.*)

**H**OBLYN (RICHARD D.). A DICTIONARY OF THE TERMS USED IN MEDICINE AND THE COLLATERAL SCIENCES. In one 12mo. volume, of over 500 double-columned pages. Cloth, \$1 50; leather, \$2.

**H**OLDEN (LUTHER). LANDMARKS, MEDICAL AND SURGICAL. From the Second English Edition. In one royal 12mo. vol. of 128 pages. Cloth, 88 cents. (*Lately issued.*)

**H**UDSON (A.). LECTURES ON THE STUDY OF FEVER. 1 vol. 8vo., 316 pages. Cloth, \$2 50.

**H**DODGE (HUGH L.). ON DISEASES PECULIAR TO WOMEN, INCLUDING DISPLACEMENTS OF THE UTERUS. Second and revised edition. In one 8vo. volume. Cloth, \$4 50.

— THE PRINCIPLES AND PRACTICE OF OBSTETRICS. Illustrated with large lithographic plates containing 159 figures from original photographs, and with numerous wood-cuts. In one large quarto vol. of 550 double-columned pages. Strongly bound in cloth, \$14.

**H**OLLAND (SIR HENRY). MEDICAL NOTES AND REFLECTIONS. From the third English edition. In one 8vo. vol. of about 500 pages. Cloth, \$3 50.

**H**HUGHES. SCRIPTURE GEOGRAPHY AND HISTORY, with 12 colored maps. In 1 vol. 12mo. Cloth, \$1.

**H**ORNER (WILLIAM E.). SPECIAL ANATOMY AND HISTOLOGY Eighth edition, revised and modified. In two large 8vo. vols. of over 1000 pages, containing 300 wood-cuts. Cloth, \$6.

**H**ILL (BERKELEY). SYPHILIS AND LOCAL CONTAGIOUS DISORDERS. In one 8vo. volume of 467 pages. Cloth, \$3 25.

**H**ILLIER (THOMAS). HAND-BOOK OF SKIN DISEASES. Second Edition. In one neat royal 12mo. volume of about 300 pp., with two plates. Cloth, \$2 25.

**H**ALL (MRS. M.). LIVES OF THE QUEENS OF ENGLAND BEFORE THE NORMAN CONQUEST. In one handsome 8vo. vol. Cloth, \$2 25; crimson cloth, \$2 50; half morocco, \$3.

**J**ONES (C. HANDFIELD). CLINICAL OBSERVATIONS ON FUNCTIONAL NERVOUS DISORDERS. Second American Edition. In one 8vo. vol. of 348 pages. Cloth, \$3 25.

**K**NAPP (F.). TECHNOLOGY; OR CHEMISTRY, APPLIED TO THE ARTS AND TO MANUFACTURES, with American additions, by Prof. Walter R. Johnson. In two 8vo. vols., with 500 ill. Cloth. \$6.

**L**AURENCE (J. Z.) AND MOON (ROBERT C.). A HANDY-BOOK OF OPHTHALMIC SURGERY. Second edition, revised by Mr. Laurence. With numerous illus. In one 8vo. vol. Cloth, \$2 75.

**L**EE (HENRY) ON SYPHILIS. In one 8vo. vol. Cloth, \$2 25.

**L**EA (HENRY C.) SUPERSTITION AND FORCE; ESSAYS ON THE WAGER OF LAW, THE WAGER OF BATTLE, THE ORDEAL, AND TORTURE. Third edition, thoroughly revised and enlarged. In one handsome royal 12mo. vol. Cloth, \$2 50. (*Just issued.*)

— STUDIES IN CHURCH HISTORY. The Rise of the Temporal Power—Benefit of Clergy—Excommunication. In one handsome 12mo. vol. of 515 pp. Cloth, \$2 75.

— AN HISTORICAL SKETCH OF SACERDOTAL CELIBACY IN THE CHRISTIAN CHURCH. In one handsome octavo volume of 602 pages. Cloth, \$3 75.

**L**A ROCHE (R.) YELLOW FEVER. In two 8vo. vols. of nearly 1500 pages. Cloth, \$7.

— PNEUMONIA. In one 8vo. vol. of 500 pages. Cloth, \$3.

**L**EISHMAN (WILLIAM). A SYSTEM OF MIDWIFERY. Including the Diseases of Pregnancy and the Puerperal State. Third American, from the Third English Edition. With additions, by J. S. Parry, M.D. In one very handsome 8vo. vol. of nearly 800 pages and over 200 illustrations. Cloth, \$4 50; leather, \$5 50; very handsome half Russia, \$6. (*Just ready.*)

**L**EHMANN (C. G.) PHYSIOLOGICAL CHEMISTRY. Translated by George F. Day, M.D. With plates, and nearly 200 illustrations. In two large 8vo. vols., containing 1200 pages. Cloth, \$6.

— A MANUAL OF CHEMICAL PHYSIOLOGY. In one very handsome 8vo. vol. of 336 pages. Cloth, \$2 25.

**L**AWSON (GEORGE). INJURIES OF THE EYE, ORBIT, AND EYELIDS, with about 100 illustrations. From the last English edition. In one handsome 8vo. vol. Cloth, \$3 50.

**L**UDLOW (J. L.) A MANUAL OF EXAMINATIONS UPON ANATOMY, PHYSIOLOGY, SURGERY, PRACTICE OF MEDICINE, OBSTETRICS, MATERIA MEDICA, CHEMISTRY, PHARMACY, AND THERAPEUTICS. To which is added a Medical Formulary. Third edition. In one royal 12mo. vol. of over 800 pages. Cloth, \$3 25; leather, \$3 75.

**L**YNCH (W. F.) A NARRATIVE OF THE UNITED STATES EXPEDITION TO THE DEAD SEA AND RIVER JORDAN. In one large octavo vol., with 28 beautiful plates and two maps. Cloth, \$3.

— Same Work, condensed edition. One vol. royal 12mo. Cloth, \$1.

**L**YONS (ROBERT D.) A TREATISE ON FEVER. In one neat 8vo. vol. of 362 pages. Cloth, \$2 25.

**M**EIGS (CHAS. D.). ON THE NATURE, SIGNS, AND TREATMENT OF CHILDBED FEVER. In one 8vo. vol. of 365 pages. Cloth, \$2.

**M**ILLER (JAMES). PRINCIPLES OF SURGERY. Fourth American, from the third Edinburgh edition. In one large 8vo. vol. of 700 pages, with 240 illustrations. Cloth, \$3 75.

— THE PRACTICE OF SURGERY. Fourth American, from the last Edinburgh edition. In one large 8vo. vol. of 700 pages, with 364 illustrations. Cloth, \$3 75.

**M**ONTGOMERY (W. F.) AN EXPOSITION OF THE SIGNS AND SYMPTOMS OF PREGNANCY. From the second English edition. In one handsome 8vo. vol. of nearly 600 pages. Cloth, \$3 75.

**M**ORRIS (MALCOLM). SKIN DISEASES: Including their Definitions, Symptoms, Diagnosis, Prognosis, Morbid Anatomy, and Treatment. A Manual for Students and Practitioners. In one 12mo. vol. of over 300 pages, with illustrations. Cloth, \$1 75. (*Just ready.*)

**M**ULLER (J.) PRINCIPLES OF PHYSICS AND METEOROLOGY. In one large 8vo. vol. with 550 wood-cuts, and two colored plates. Cloth, \$4 50.

**M**ACFARLAND'S TURKEY AND ITS DESTINY. In 2 vols. royal 12mo. Cloth, \$2.

**M**ARSH (MRS.) A HISTORY OF THE PROTESTANT REFORMATION IN FRANCE. In 2 vols. royal 12mo. Cloth, \$2.

**N**EILL (JOHN) AND SMITH (FRANCIS G.) COMPENDIUM OF THE VARIOUS BRANCHES OF MEDICAL SCIENCE. In one handsome 12mo. vol. of about 1000 pages, with 374 wood-cuts. Cloth, \$4; leather, raised bands, \$4 75.

**N**ETTLESHIP'S MANUAL OF OPHTHALMIC MEDICINE. In one royal 12mo. vol. of over 350 pp., with 89 illustrations. Cloth, \$2. (*Just ready.*)

**P**LAYFAIR (W. S.) A TREATISE ON THE SCIENCE AND PRACTICE OF MIDWIFERY. Third American Edition, revised by the author. Edited, with Additions, by R. P. Harris, M.D. In one handsome octavo vol. of about 700 pages, with nearly 200 illustrations and two plates. Cloth, \$4; leather, \$5; very handsome half Russia, \$5 50. (*Now ready.*)

**P**AVY (F. W.) A TREATISE ON THE FUNCTION OF DIGESTION, ITS DISORDERS AND THEIR TREATMENT. From the second London ed. In one 8vo. vol. of 246 pp. Cloth, \$2.

**P**ARRISH (EDWARD). A TREATISE ON PHARMACY. With many Formulæ and Prescriptions. Fourth edition. Enlarged and thoroughly revised by Thomas S. Wiegand. In one handsome 8vo. vol. of 977 pages, with 280 illus. Cloth, \$5 50; leather, \$6 50; very handsome half Russia, \$7.

**P**IRRIE (WILLIAM). THE PRINCIPLES AND PRACTICE OF SURGERY. In one handsome octavo volume of 780 pages, with 316 illustrations. Cloth, \$3 75.

**P**ULSZKY'S MEMOIRS OF AN HUNGARIAN LADY. In one neat royal 12mo. vol. Cloth, \$1.

**P**AGET'S HUNGARY AND TRANSYLVANIA. In two royal 12mo. vols. Cloth, \$2.

**R**EYNOLDS (J. RUSSELL) A SYSTEM OF MEDICINE, with Notes and Additions, by HENRY HARTSHORNE, M.D. In three large 8vo. vols., containing over 3000 closely printed double-columned pages, with many illustrations. Sold only by subscription. Per vol., in cloth, \$5; in leather, \$6; very handsome half Russia, \$6 50. (*Just ready.*)

**R**EMSEN (IRA). THE PRINCIPLES OF CHEMISTRY. In one handsome 12mo. vol. Cloth, \$1 50. (*Just issued.*)

**R**OBERTS (WILLIAM). A PRACTICAL TREATISE ON URINARY AND RENAL DISEASES. Third American, from the third revised and enlarged London edition. With numerous illustrations and a colored plate. In one very handsome 8vo. vol. of over 600 pages. Cloth, \$4.

**R**AMSBOTHAM (FRANCIS H.) THE PRINCIPLES AND PRACTICE OF OBSTETRIC MEDICINE AND SURGERY. In one imperial 8vo. vol. of 650 pages, with 64 plates, besides numerous wood-cuts in the text. Strongly bound in leather, \$7.

- S**EILER (CARL). HANDBOOK OF DIAGNOSIS AND TREATMENT OF DISEASES OF THE THROAT AND NASAL CAVITIES. In one small 12mo. vol., with illustrations. Cloth, \$1. (*Now Ready.*)
- S**CHAFER (EDWARD ALBERT). A COURSE OF PRACTICAL HISTOLOGY: A Manual of the Microscope for Medical Students. In one handsome octavo vol. With many illust. Cloth, \$2. (*Just Issued.*)
- S**MITH (HENRY H.) AND HORNER (WILLIAM E.) ANATOMICAL ATLAS. Illustrative of the structure of the Human Body. In one large imperial 8vo. vol., with about 650 beautiful figures. Cloth, \$4 50.
- S**TIMSON (LEWIS A.) A MANUAL OF OPERATIVE SURGERY. In one very handsome royal 12mo volume of 488 pages, with 332 illustrations. Cloth, \$2 50. (*Just issued.*)
- S**WAYNE (JOSEPH GRIFFITHS). OBSTETRIC APHORISMS. A new American, from the fifth revised English edition. With additions by E. R. Hutchins, M. D. In one small 12mo. vol. of 177 pp., with illustrations. Cloth, \$1 25.
- S**TURGES (OCTAVIUS). AN INTRODUCTION TO THE STUDY OF CLINICAL MEDICINE. In one 12mo. vol. Cloth, \$1 25.
- S**MITH (EUSTACE). ON THE WASTING DISEASES OF CHILDREN. Second American edition, enlarged. In one 8vo. vol. Cloth, \$2 50.
- S**ARGENT (F. W.) ON BANDAGING AND OTHER OPERATIONS OF MINOR SURGERY. New edition, with an additional chapter on Military Surgery. In one handsome royal 12mo. vol. of nearly 400 pages, with 184 wood-cuts. Cloth, \$1 75.
- S**MITH (J. LEWIS). A TREATISE ON THE DISEASES OF INFANCY AND CHILDHOOD. Fourth Edition, revised and enlarged. In one large 8vo. volume of 758 pages, with illustrations. Cloth, \$4 50; leather, \$5 50; very handsome half Russia, \$6. (*Now ready.*)
- S**HARPEY (WILLIAM) AND QUAIN (JONES AND RICHARD). HUMAN ANATOMY. With notes and additions by Jos. Leidy, M. D., Prof. of Anatomy in the University of Pennsylvania. In two large 8vo. vols. of about 1300 pages, with 511 illustrations. Cloth, \$6.
- S**CHMITZ AND ZUMPT'S CLASSICAL SERIES. In royal 18mo. CORNELII NEPOTIS LIBER DE EXCELLENTIBUS DUCIBUS EXTERARUM GENTIUM, CUM VITIS CATONIS ET ATTICI. With notes, &c. Price in cloth, 60 cents; half bound, 70 cts.
- C. C. SALLUSTII DE BELLO CATILINARIO ET JUGURTHINO With notes, map, &c. Price in cloth, 60 cents; half bound, 70 cents
- Q. CURTII RUFII DE GESTIS ALEXANDRI MAGNI LIBRI VIII. With notes, map, &c. Price in cloth, 80 cents; half bound, 90 cents.
- P. VIRGILII MARONIS CARMINA OMNIA. Price in cloth, 85 cents; half bound, \$1.
- ADVANCED LATIN EXERCISES, WITH SELECTIONS FOR READING. Revised. Cloth, price 60 cents; half bound, 70 cents
- S**KEY (FREDERIC C.) OPERATIVE SURGERY. In one 8vo. vol. of over 650 pages, with about 100 wood-cuts. Cloth, \$3 25.
- S**LADE (D. D.) DIPHTHERIA; ITS NATURE AND TREATMENT. Second edition. In one neat royal 12mo. vol. Cloth, \$1 25.

**S**MITH (EDWARD). CONSUMPTION; ITS EARLY AND REMEDIAL STAGES. In one 8vo. vol. of 254 pp. Cloth, \$2 25.

**S**TILLE (ALFRED). THERAPEUTICS AND MATERIA MEDICA. Fourth edition, revised and enlarged. In two large and handsome volumes 8vo. Cloth, \$10; leather, \$12; very handsome half Russia, \$13. (*Just issued.*)

**S**TILLE (ALFRED) AND MAISCH (JOHN M.) THE NATIONAL DISPENSATORY: Embracing the Chemistry, Botany, Materia Medica, Pharmacy, Pharmacodynamics, and Therapeutics of the Pharmacopœias of the United States and Great Britain. For the Use of Physicians and Pharmacists. Second edition, revised and enlarged. In one handsome 8vo. vol., of 1680 pages, with 239 illustrations. Cloth, \$6 75; leather, \$7 50; very handsome half Russia, \$8 25. (*Now ready.*)

**S**MALL BOOKS ON GREAT SUBJECTS. In 3 vols. Cloth, \$1 50.

**S**CHOEDLER (FREDERICK) AND MEDLOCK (HENRY). WONDERS OF NATURE. An elementary introduction to the Sciences of Physics, Astronomy, Chemistry, Mineralogy, Geology, Botany, Zoology, and Physiology. Translated from the German by H. Medlock. In one neat 8vo. vol., with 679 illustrations. Cloth, \$3.

**S**TOKES (W.) LECTURES ON FEVER. In one 8vo. vol. Cloth, \$2.

**S**TRICKLAND (AGNES). LIVES OF THE QUEENS OF HENRY THE VIII. AND OF HIS MOTHER. In one crown octavo vol., extra cloth, \$1; black cloth, 90 cents.

— MEMOIRS OF ELIZABETH, SECOND QUEEN REGNANT OF ENGLAND AND IRELAND. In one crown octavo vol., extra cloth, \$1 40; black cloth, \$1 30.

**T**ANNER (THOMAS HAWKES). A MANUAL OF CLINICAL MEDICINE AND PHYSICAL DIAGNOSIS. Third American from the second revised English edition. Edited by Tilbury Fox, M. D. In one handsome 12mo. volume of 366 pp. Cloth, \$1 50.

— ON THE SIGNS AND DISEASES OF PREGNANCY. From the second English edition. With four colored plates and numerous illustrations on wood. In one vol. 8vo. of about 500 pages. Cloth, \$4 25.

**T**UKE (DANIEL HACK). INFLUENCE OF THE MIND UPON THE BODY. In one handsome 8vo. vol. of 416 pp. Cloth, \$3 25.

**T**AYLOR (ALFRED S.) MEDICAL JURISPRUDENCE. Seventh American edition. Edited by John J. Reese, M. D. In one large 8vo. volume of 879 pages. Cloth, \$5; leather, \$6. (*Just issued.*)

— PRINCIPLES AND PRACTICE OF MEDICAL JURISPRUDENCE. From the Second English Edition. In two large 8vo. vols. Cloth, \$10; leather, \$12. (*Just issued.*)

— ON POISONS IN RELATION TO MEDICINE AND MEDICAL JURISPRUDENCE. Third American from the Third London Edition. 1 vol. 8vo. of 788 pages, with 104 illustrations. Cloth, \$5 50; leather, \$6 50. (*Just issued.*)

**T**HOMAS (T. GAILLARD). A PRACTICAL TREATISE ON THE DISEASES OF FEMALES. Fifth edition, thoroughly revised and rewritten. In one large and handsome octavo volume of over 850 pages, with about 270 illustrations. (*In press.*)

**T**O DD (ROBERT BENTLEY). CLINICAL LECTURES ON CERTAIN ACUTE DISEASES. In one vol. 8vo. of 320 pp., cloth, \$2 50.

**T**HOMPSON (SIR HENRY). THE PATHOLOGY AND TREATMENT OF STRICTURE OF THE URETHRA AND URINARY FISTULÆ. From the third English edition. In one 8vo. vol. of 359 pp., with illustrations. Cloth, \$3 50.

**T**HOMPSON (SIR HENRY). CLINICAL LECTURES ON DISEASES OF THE URINARY ORGANS. Second and revised edition. In one 8vo. volume, with illustrations. Cloth, \$2 25. (*Just issued.*)

**W**ALSHE (W. H.) PRACTICAL TREATISE ON THE DISEASES OF THE HEART AND GREAT VESSELS. Third American from the third revised London edition. In one 8vo. vol. of 420 pages. Cloth, \$3.

**W**ATSON (THOMAS). LECTURES ON THE PRINCIPLES AND PRACTICE OF PHYSIC. A new American from the fifth and enlarged English edition, with additions by H. Hartshorne, M.D. In two large and handsome octavo volumes. Cloth, \$9; leather, \$11.

**W**OHLER'S OUTLINES OF ORGANIC CHEMISTRY. Translated from the 8th German edition, by Ira Remsen, M.D. In one neat 12mo. vol. Cloth, \$3 00. (*Lately issued.*)

**W**ELLS (J. SOELBERG). A TREATISE ON THE DISEASES OF THE EYE. Third edition, enlarged and thoroughly revised by Chas. S. Bull, A.M., M.D. In one large and handsome octavo vol. of about 900 pages, with 6 colored plates and 250 wood-cuts, also selections from the test-types of Jaeger and Snellen. (*Nearly ready.*)

**W**EST (CHARLES). LECTURES ON THE DISEASES PECULIAR TO WOMEN. Third American from the Third English edition. In one octavo volume of 550 pages. Cloth, \$3 75; leather, \$4 75.

— LECTURES ON THE DISEASES OF INFANCY AND CHILDHOOD. Fifth American from the sixth revised English edition. In one large 8vo. vol. of 670 closely printed pages. Cloth, \$4 50; leather, \$5 50. (*Just issued.*)

— ON SOME DISORDERS OF THE NERVOUS SYSTEM IN CHILDHOOD. From the London Edition. In one small 12mo. volume. Cloth, \$1.

**W**ILLIAMS (CHARLES J. B. and C. T.). PULMONARY CONSUMPTION: ITS NATURE, VARIETIES, AND TREATMENT. In one neat octavo volume. Cloth, \$2 50.

**W**ILSON (ERASMUS). A SYSTEM OF HUMAN ANATOMY. A new and revised American from the last English edition. Illustrated with 397 engravings on wood. In one handsome 8vo. vol. of over 600 pages. Cloth, \$4; leather, \$5.

— THE STUDENT'S BOOK OF CUTANEOUS MEDICINE. In one handsome royal 12mo. vol. Cloth, \$3 50.

**W**INCKEL ON PATHOLOGY AND TREATMENT OF CHILDBED. With Additions by the Author. Translated by Chadwick. In one handsome octavo volume of 484 pages. Cloth, \$4. (*Just issued.*)

**W**OODBURY (FRANK). A HANDBOOK OF THE PRINCIPLES AND PRACTICE OF MEDICINE. In one royal 12mo. volume. (*Preparing.*)













**COLS**

WRIGHT STATE UNIVERSITY  
HEALTH SCIENCES LIBRARY

0 00 13 0605043 4

WW 140 N475d 1880

Nettleship, Edward, 1845-  
1913.

The student's guide to  
diseases of the eye

The  
**Fordham**  
**Library**

**WRIGHT  
STATE**

Wright State University  
Dayton, Ohio 45435



08-BZY-410

